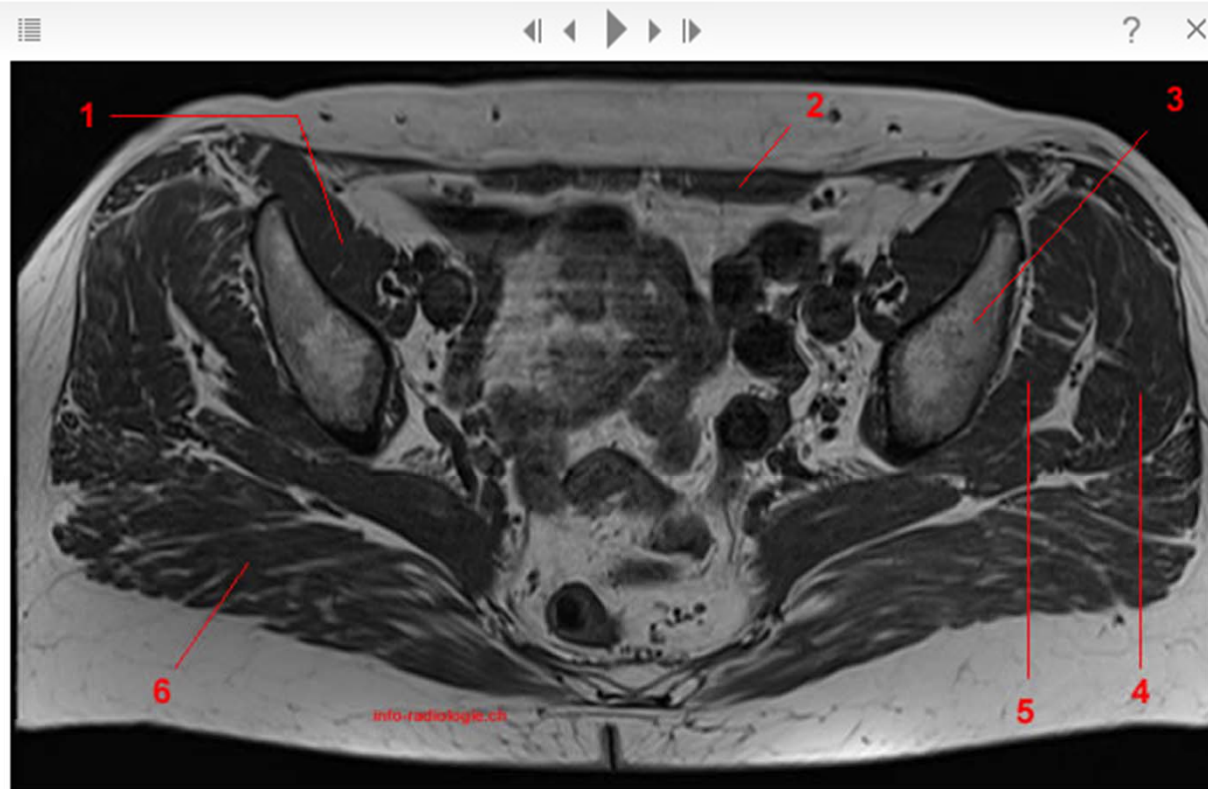
MRI of the hip, axial cut, T1. Image 1

1, Iliacus m. 2, Rectus abdominis m. 3, Ilium. 4, Gluteus medius m. 5, Gluteus minimus m. 6, Gluteus maximus m.



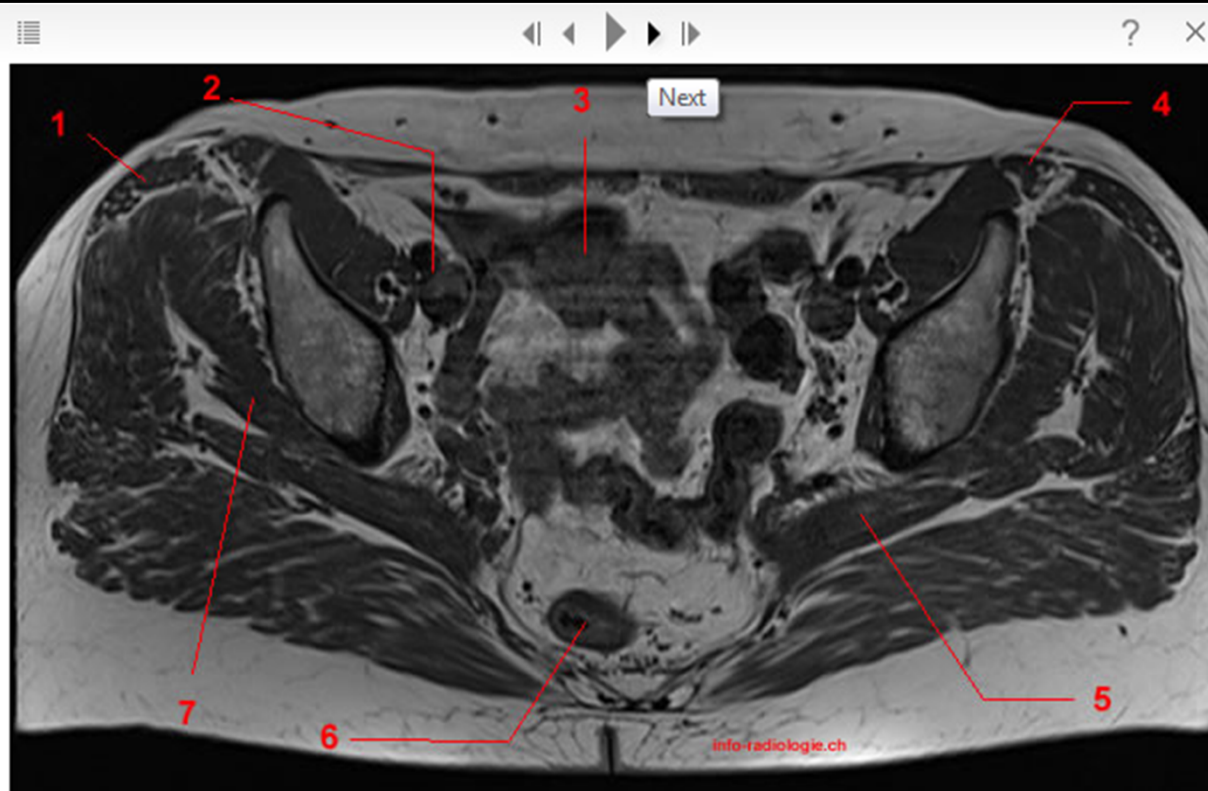

MRI of the hip, axial cut, T1. Image 2

1, Tensor fasciae latae m. 2, Iliac vessels. 3, Small bowel. 4, Sartorius m. 5, Piriformis m.. 6, Rectum. 7, Gluteus minimus m.



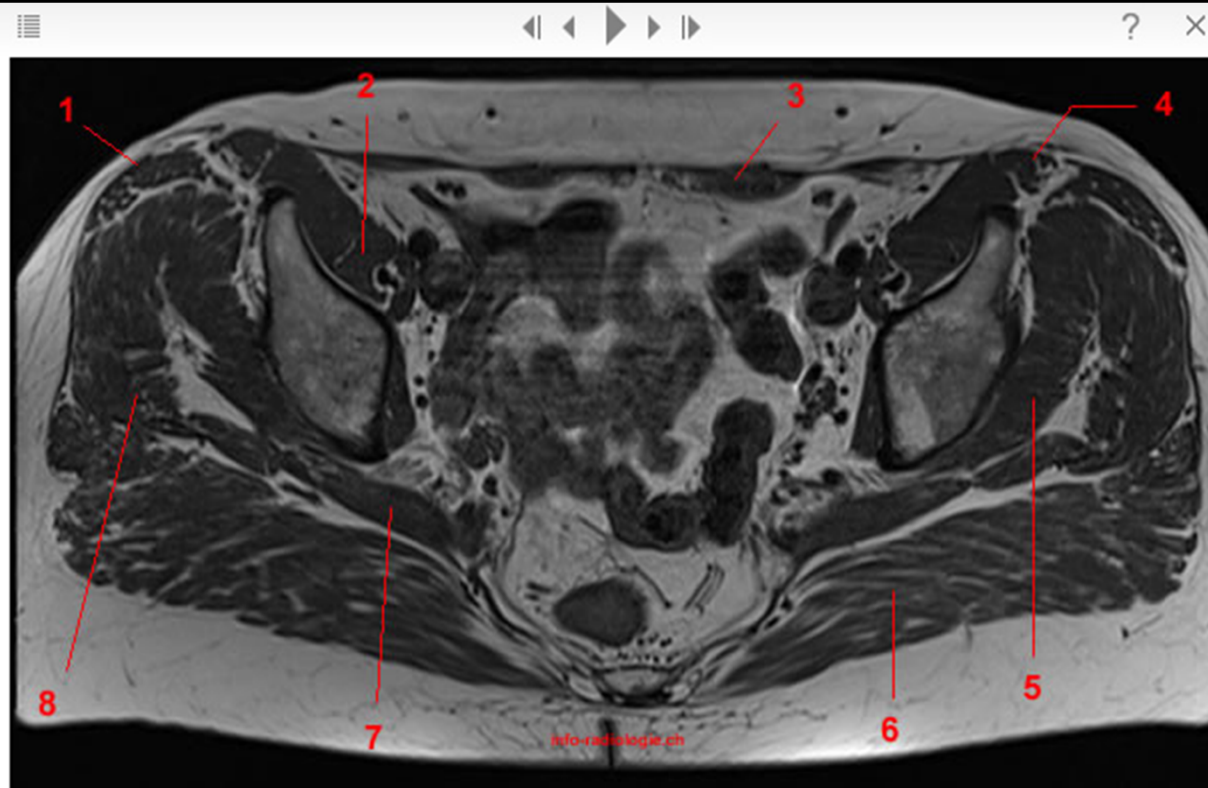

MRI of the hip, axial cut, T1. Image 3

1, Tensor fasciae latae m. 2, Iliacus m. 3, Rectus abdominis m. 4, Sartorius m. 5, Gluteus minimus m.
6, Gluteus maximus m. 7, Piriformis m.. 8, Gluteus medius m.



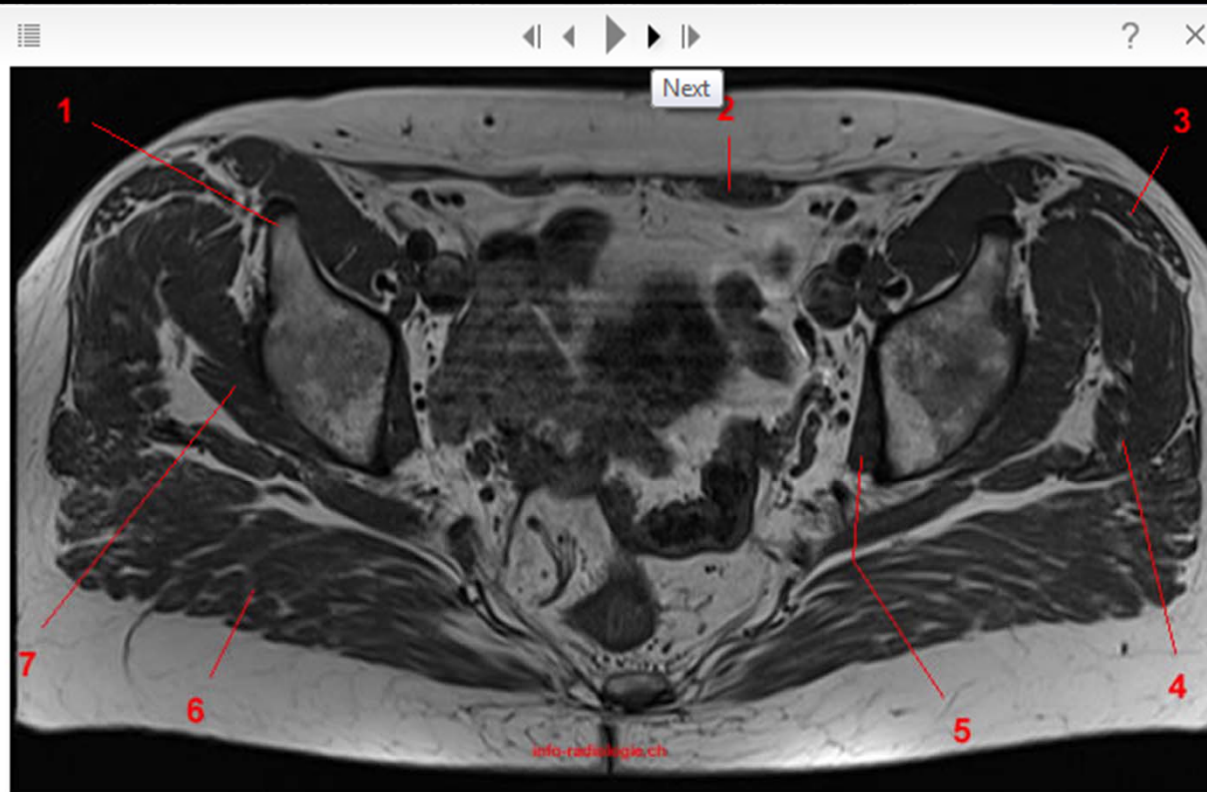

MRI of the hip, axial cut, T1. Image 4

1, Anterior inferior iliac spine. 2, Rectus abdominis m. 3, Tensor fasciae latae m. 4, Gluteus medius m. 5, Obturator internus m. 6, Gluteus maximus m. 7, Gluteus minimus m.



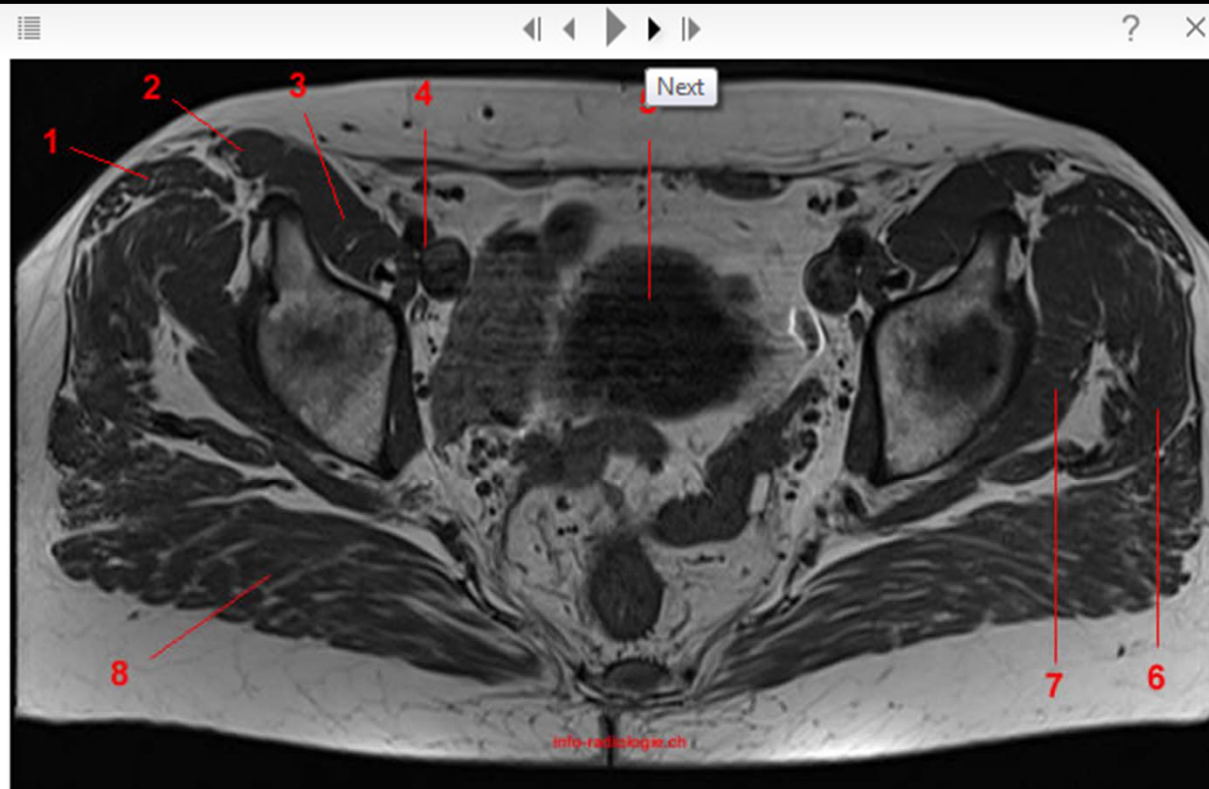

MRI of the hip, axial cut, T1. Image 5

1, Tensor fasciae latae m. 2, Sartorius m. 3, Iliopsoas m. 4, Iliac vessels. 5, Urinary bladder. 6, Gluteus medius m. 7, Gluteus minimus m. 8, Gluteus maximus m.



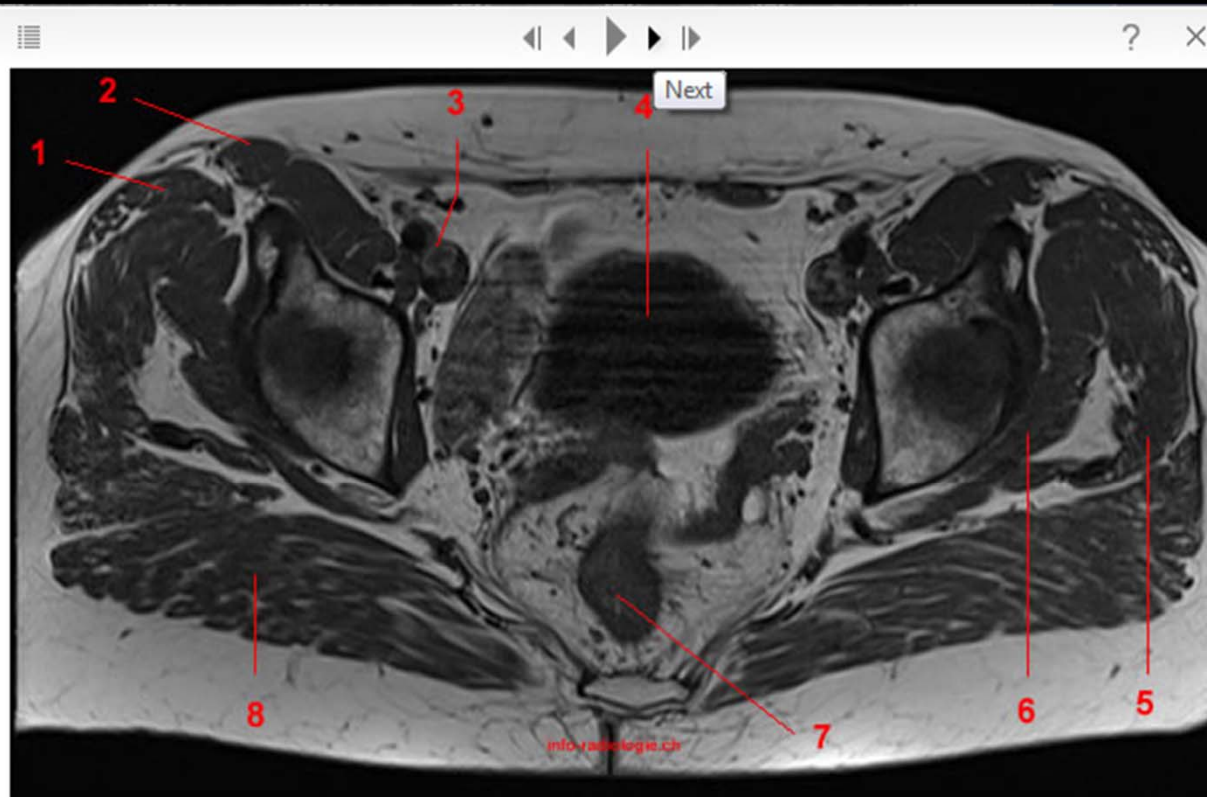

MRI of the hip, axial cut, T1. Image 6

1, Tensor fasciae latae m. 2, Sartorius m. 3, Iliac vessels. 4, Urinary bladder. 5, Gluteus medius m. 6, Gluteus minimus m. 7, Rectum. 8, Gluteus maximus m.



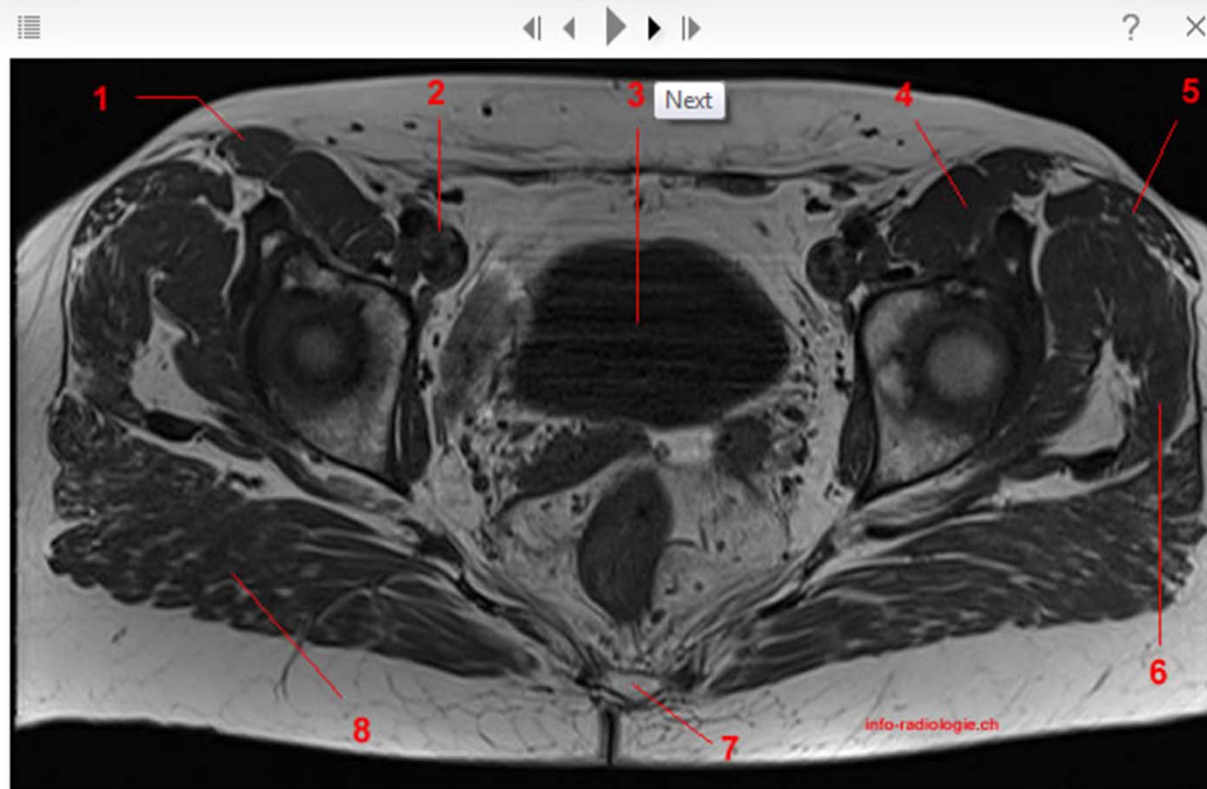

MRI of the hip, axial cut, T1. Image 7

1, Sartorius m. 2, Iliac vessels. 3, Urinary bladder. 4, Iliopsoas m. 5, Tensor fasciae latae m. 6, Gluteus medius m. 7, Sacrum. 8, Gluteus maximus m.



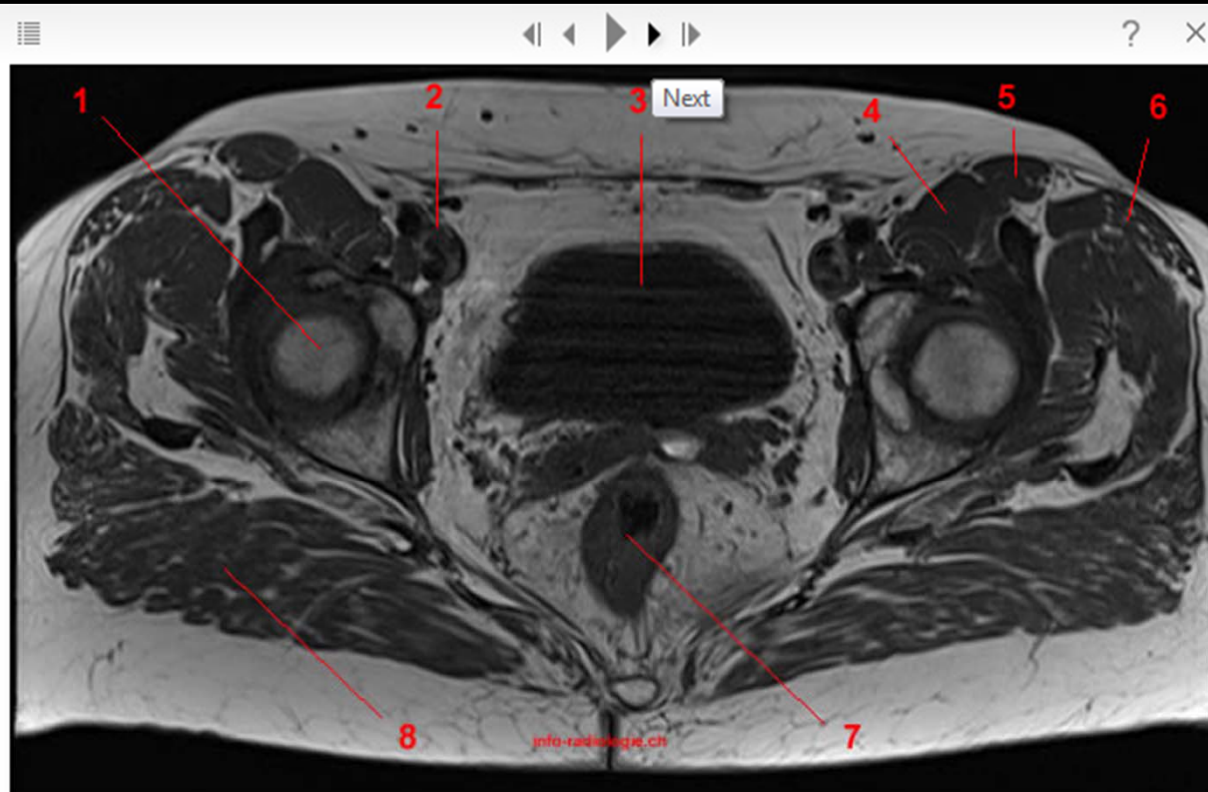

MRI of the hip, axial cut, T1. Image 8

1, Right femoral head. 2, Femoral vessels. 3, Urinary bladder. 4, Iliopsoas m. 5, Sartorius m. 6, Tensor fasciae latae m. 7, Rectum. 8, Gluteus maximus m.



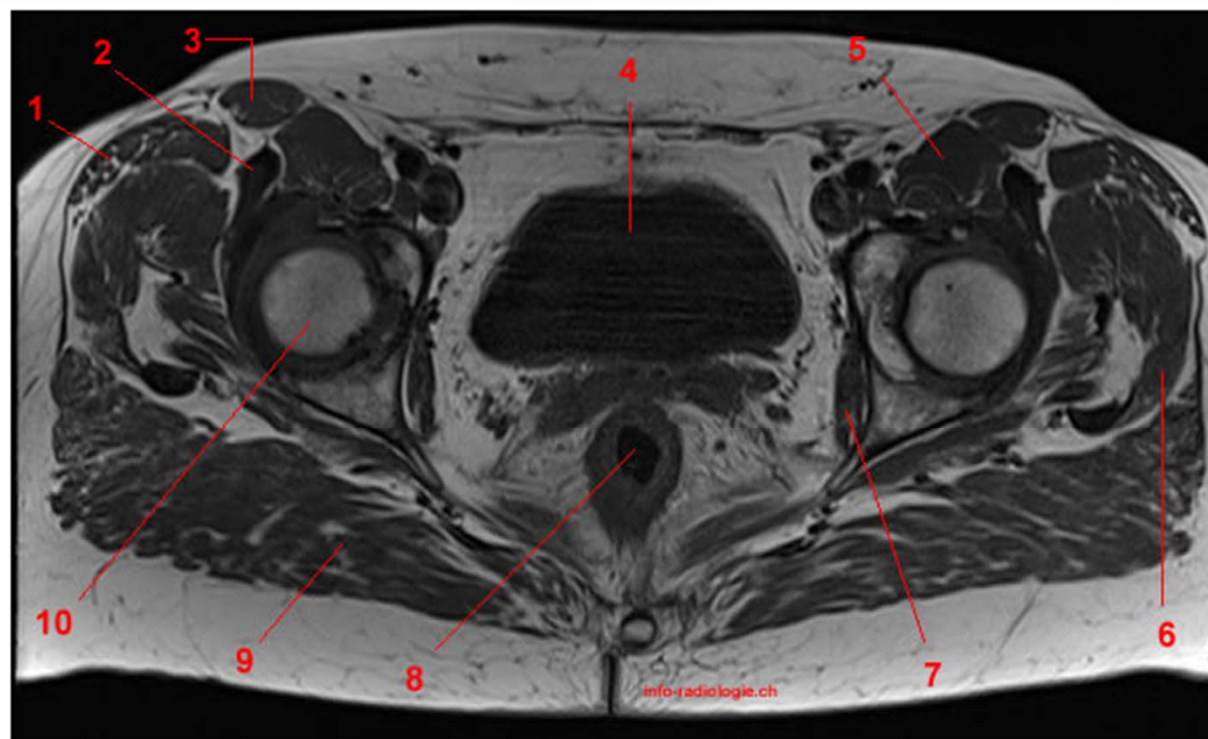

MRI of the hip, axial cut, T1. Image 9

1, Tensor fasciae latae m. 2, Rectus femoris m. 3, Sartorius m. 4, Urinary bladder. 5, Iliopsoas m 6, Gluteus medius m. 7, Obturator internus m. 8, Rectum. 9, Gluteus maximus m. 10, Femoral head.



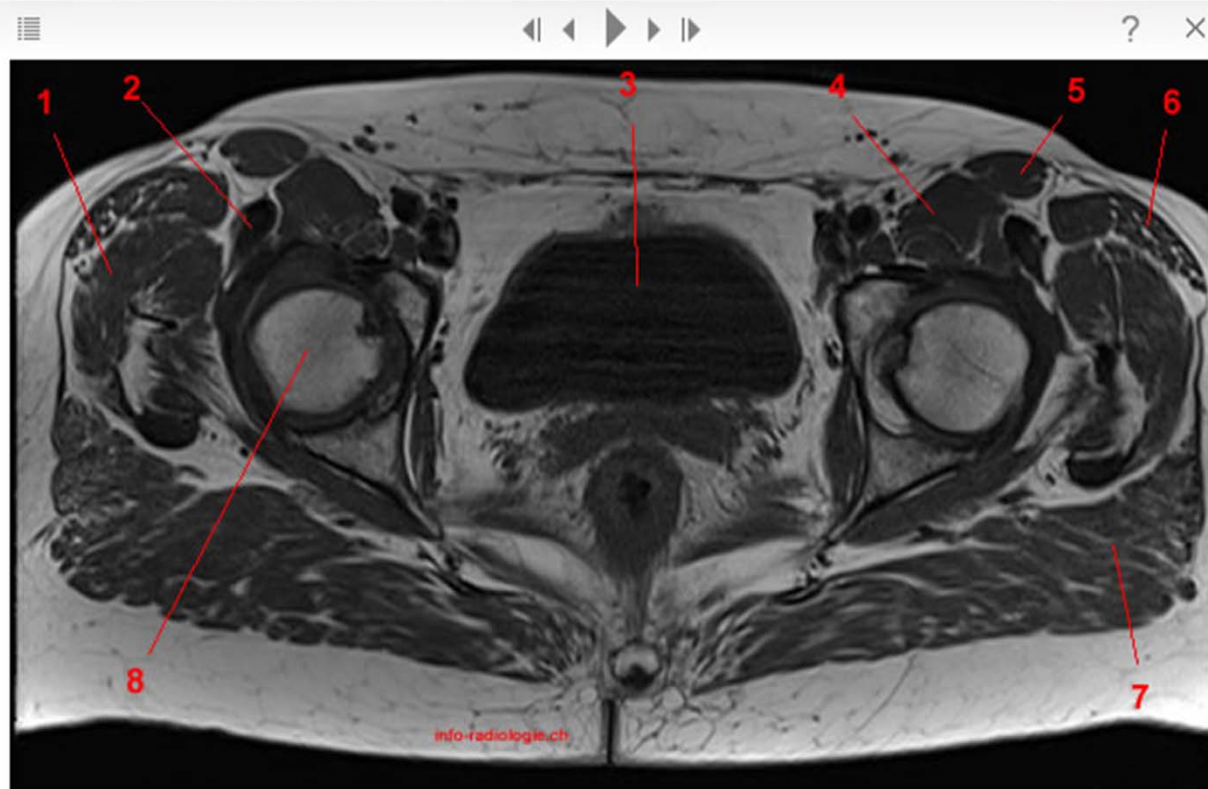

MRI of the hip, axial cut, T1. Image 10

1, Gluteus medius m. 2, Rectus femoris m. 3, Urinary bladder. 4, Iliopsoas m. 5, Sartorius m. 6, Tensor fasciae latae m. 7, Gluteus maximus m. 8, Femoral head.



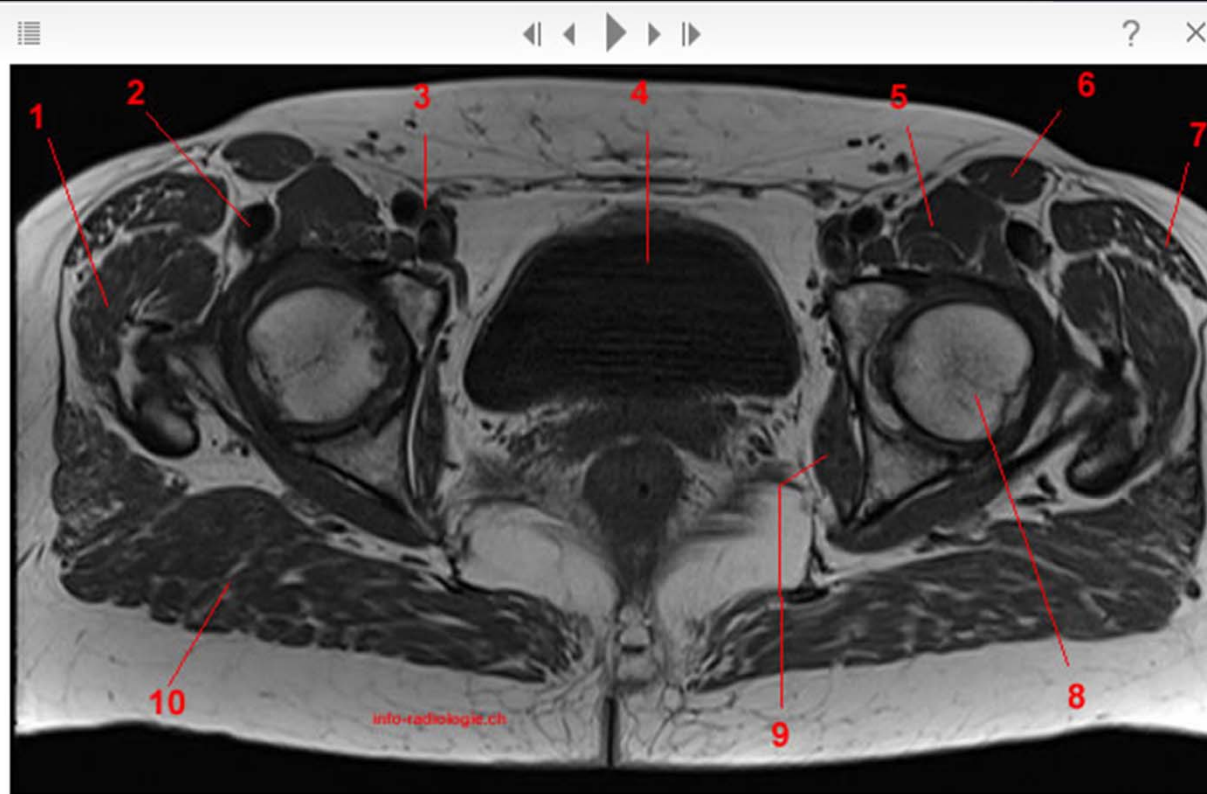

MRI of the hip, axial cut, T1. Image 11

1, Gluteus medius m. 2, Rectus femoris m. 3, Femoral vessels. 4, Urinary bladder. 5, Iliopsoas m. 6, Sartorius m. 7, Tensor fasciae latae m. 8, Femoral head. 9, Obturator internus m. 10, Gluteus maximus m.



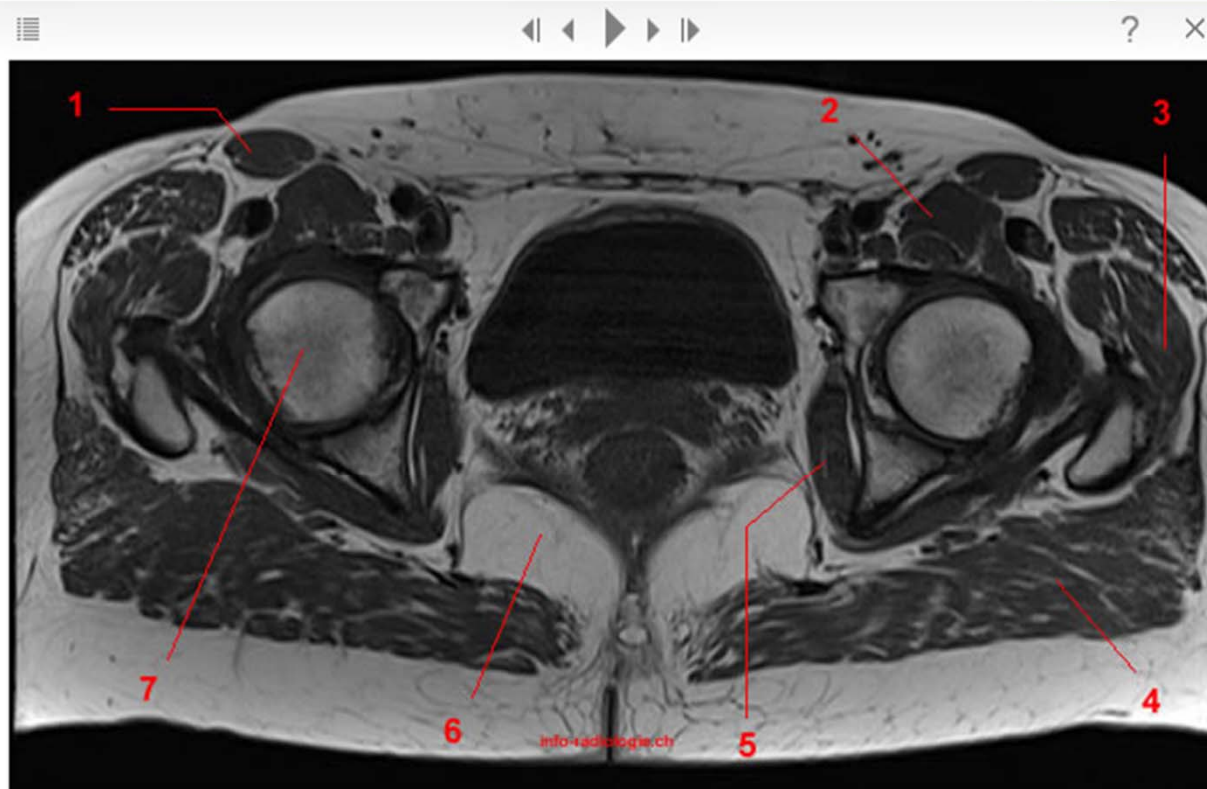

MRI of the hip, axial cut, T1. Image 12

1, Sartorius m. 2, Iliopsoas m. 3, Gluteus medius m. 4, Gluteus maximus m. 5, Obturator internus m. 6, Ischiorectal fossa. 7, Right femoral head.



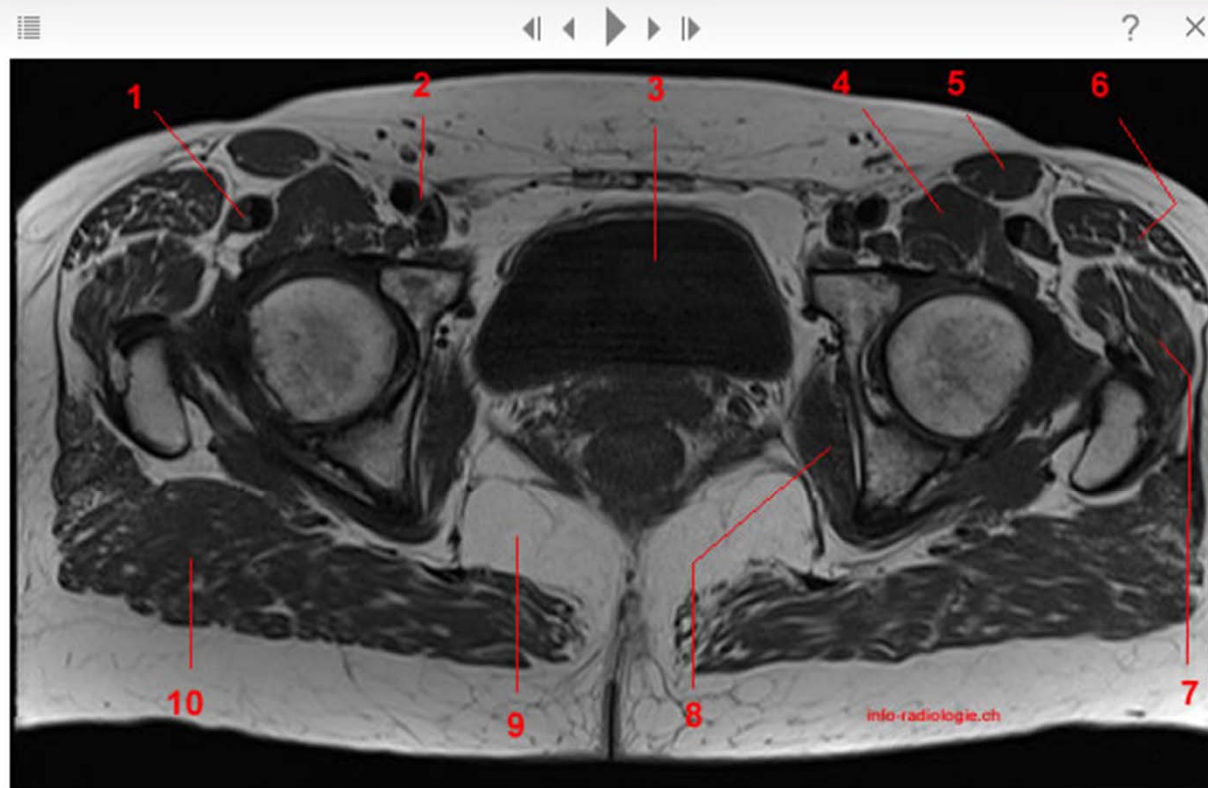

MRI of the hip, axial cut, T1. Image 13

1, Rectus femoris m. 2, Femoral vessels. 3, Urinary bladder. 4, Iliopsoas m. 5, Sartorius m. 6, Tensor fasciae latae m. 7, Gluteus medius m. 8, Obturator internus m. 9, Ischiorectal fossa. 10, Gluteus maximus m.



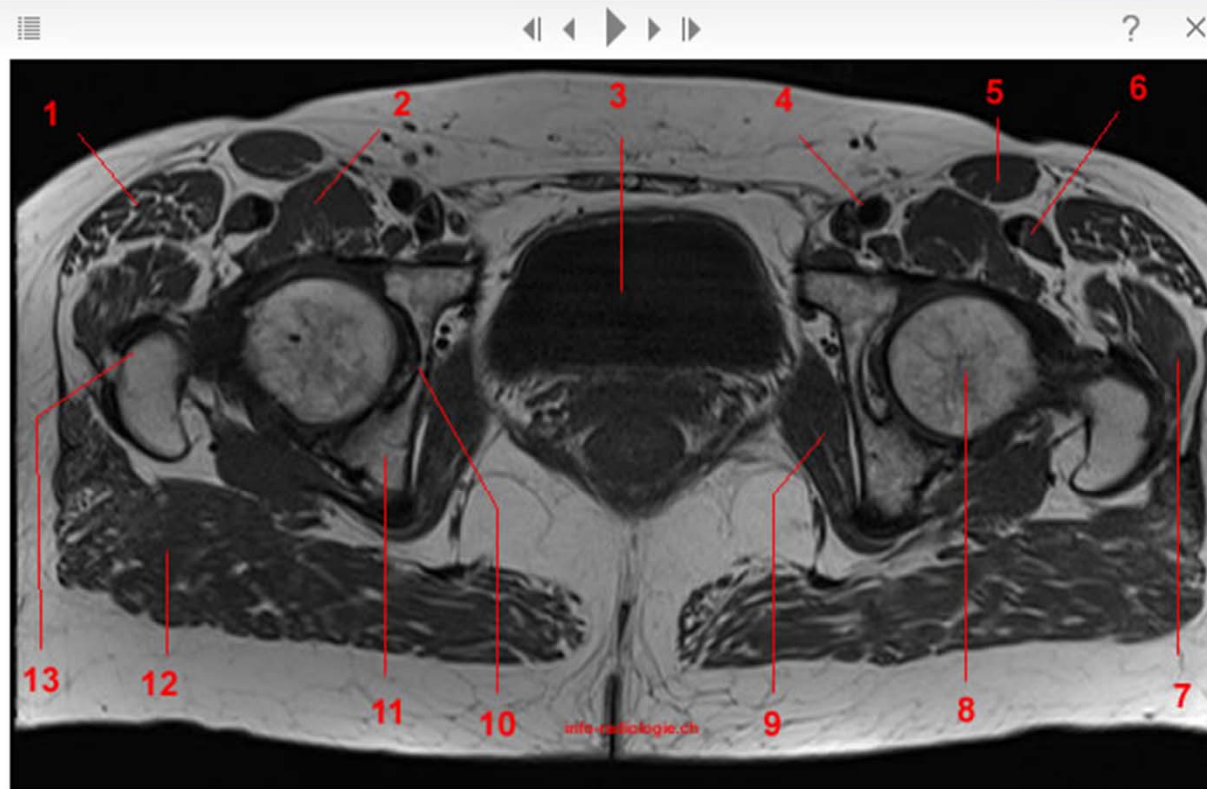

MRI of the hip, axial cut, T1. Image 14

1, Tensor fasciae latae m. 2, Iliopsoas m. 3, Urinary bladder. 4, Femoral vessels. 5, Sartorius m. 6, Rectus femoris m. 7, Gluteus medius m. 8, Left femoral head. 9, Obturator internus m. 10, Quadrilateral plate. 11, Posterior pillar. 12, Gluteus maximus m. 13, Greater trochanter.



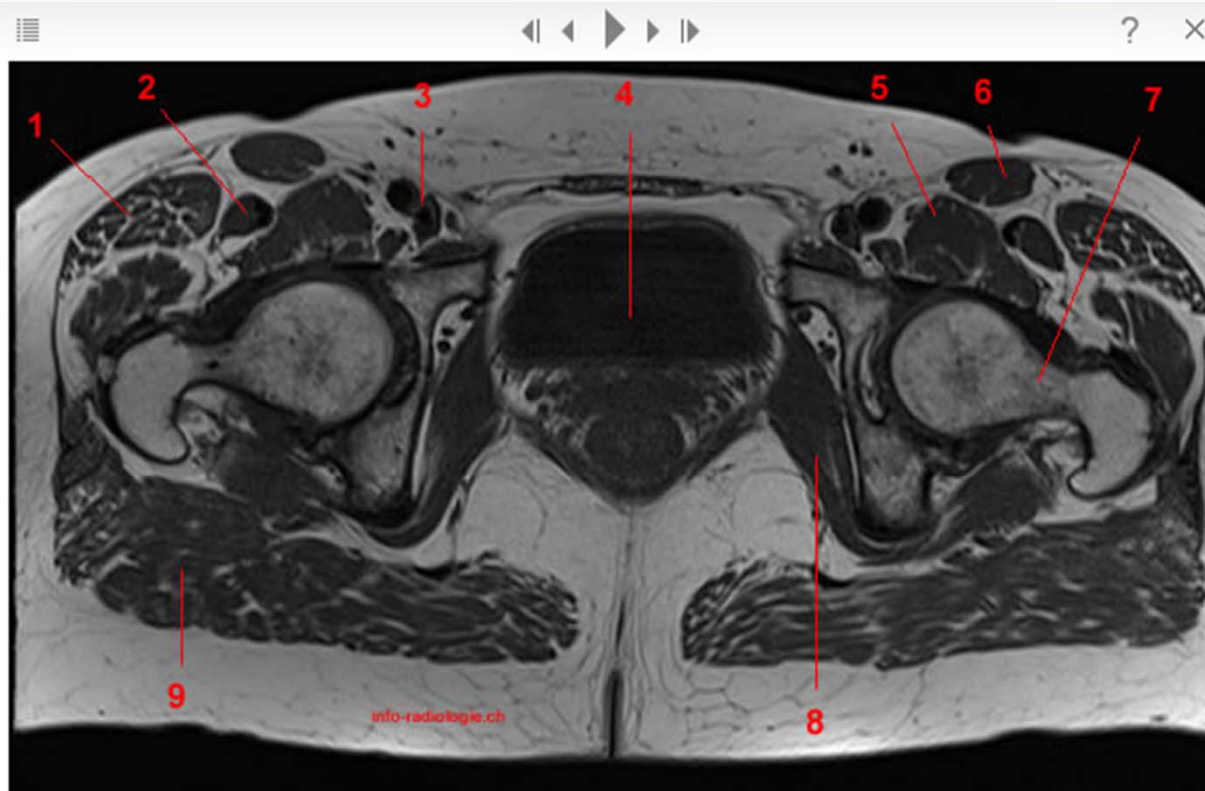

MRI of the hip, axial cut, T1. Image 15

1, Tensor fasciae latae m. 2, Rectus femoris m. 3, Femoral vessels. 4, Urinary bladder. 5, Iliopsoas m. 6, Sartorius m. 7, Femoral neck. 8, Obturator internus m. 9, Gluteus maximus m.



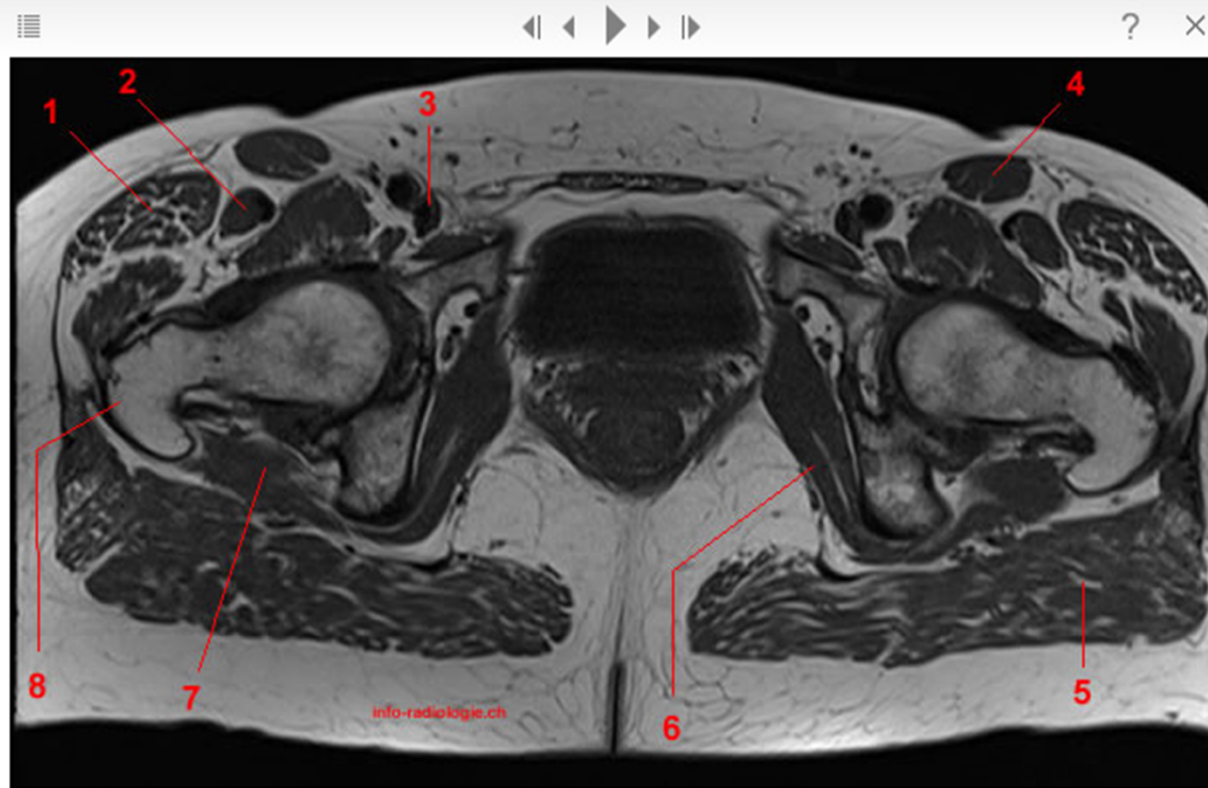

MRI of the hip, axial cut, T1. Image 16

1, Tensor fasciae latae m. 2, Rectus femoris m. 3, Femoral vessels. 4, Sartorius m. 5, Gluteus maximus m. 6, Obturator internus m. 7, Quadratus femoris m. 8, Greater trochanter.



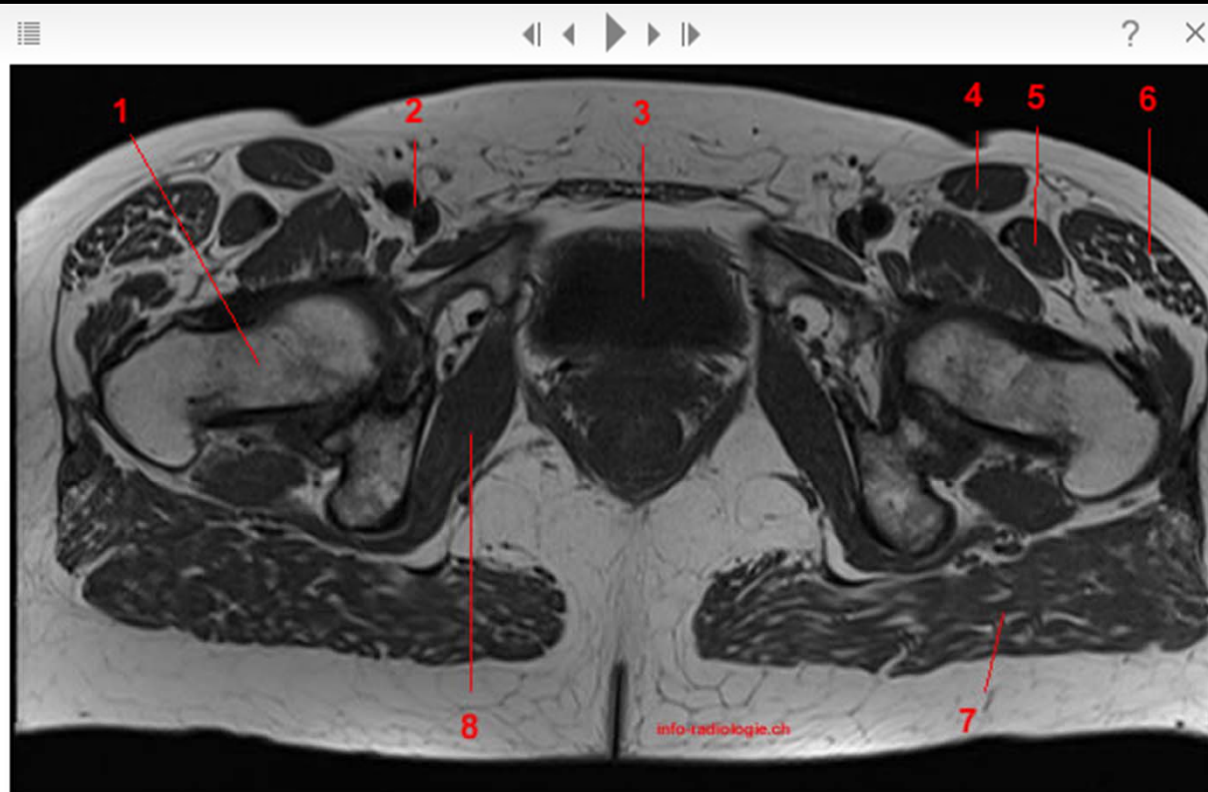

MRI of the hip, axial cut, T1. Image 17

1, Femoral neck. 2, Femoral vessels. 3, Urinary bladder. 4, Sartorius m. 5, Rectus femoris m. 6, Tensor fasciae latae m. 7, Gluteus maximus m. 8, Obturator internus m.



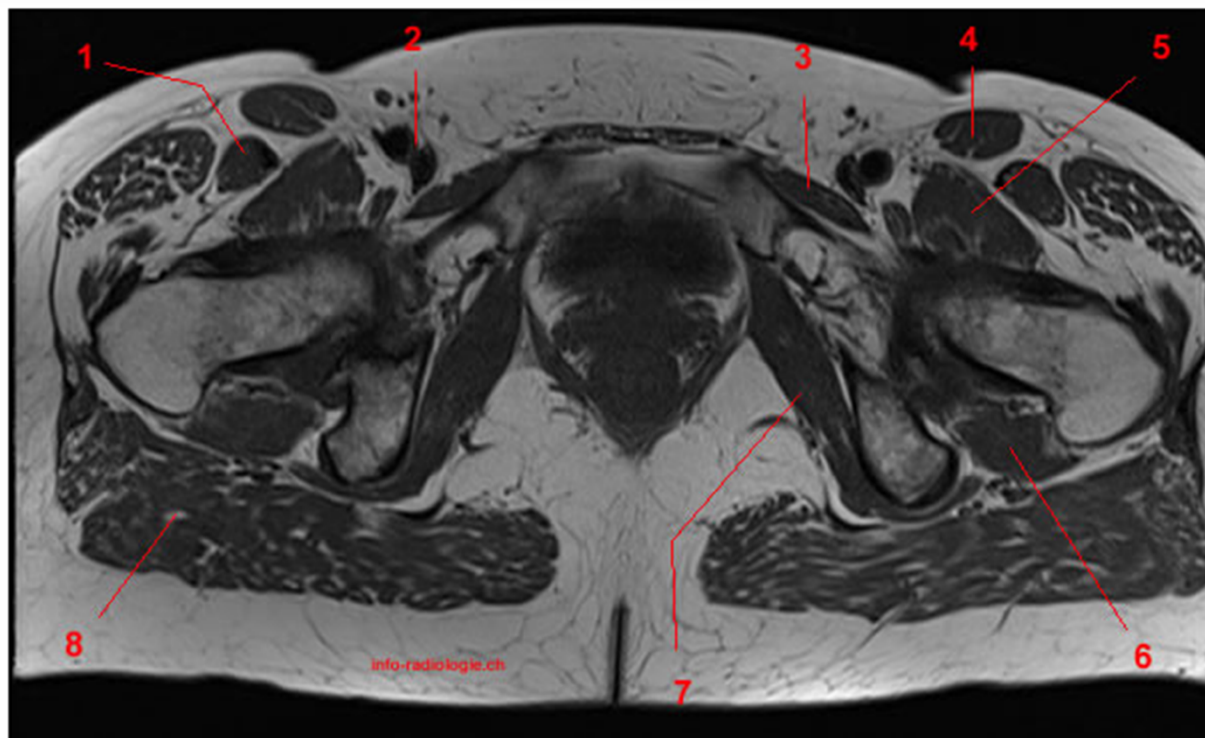

MRI of the hip, axial cut, T1. Image 18

1, Rectus femoris m. 2, Femoral vessels. 3, Pectineus m. 4, Sartorius m. 5, Iliopsoas m. 6, Quadratus femoris m. 7, Obturator internus m. 8, Gluteus maximus m.



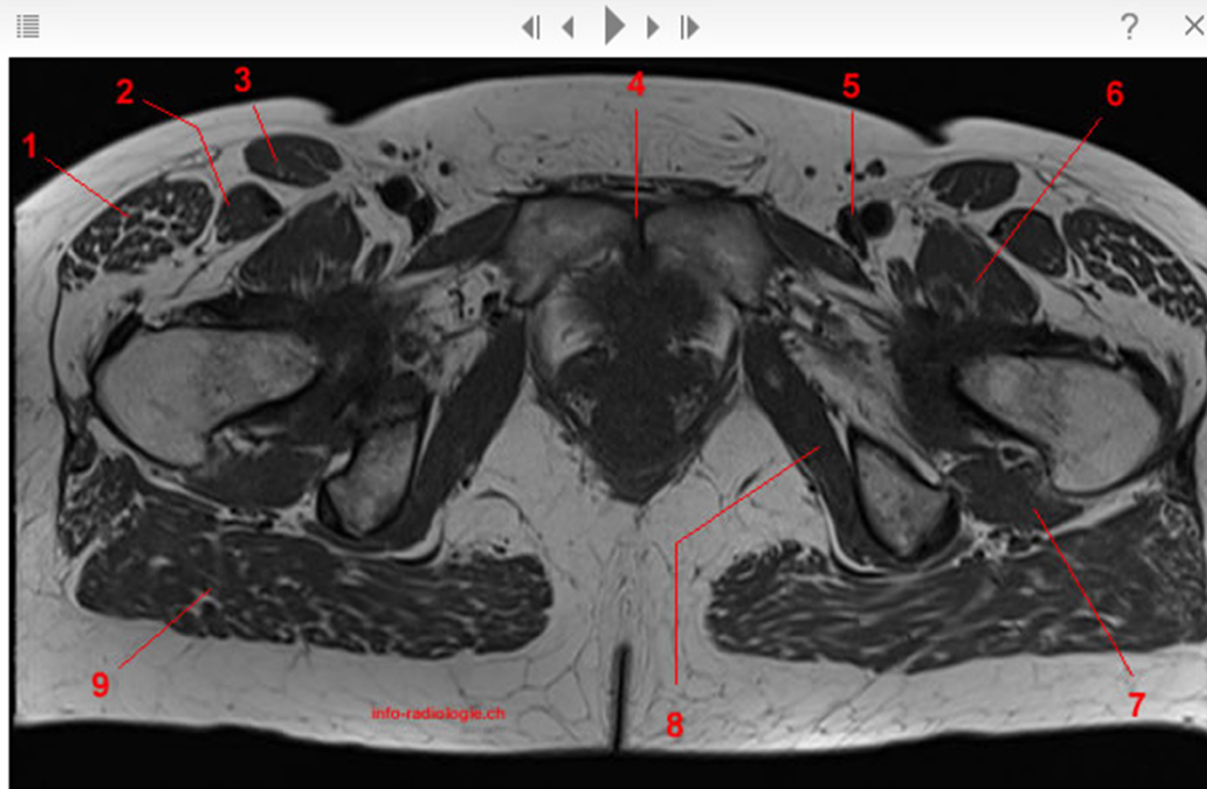

MRI of the hip, axial cut, T1. Image 19

1, Tensor fasciae latae m. 2, Rectus femoris m. 3, Sartorius m. 4, Symphysis pubis. 5, Femoral vessels. 6, Iliopsoas m. 7, Quadratus femoris m. 8, Obturator internus m. 9, Gluteus maximus m.



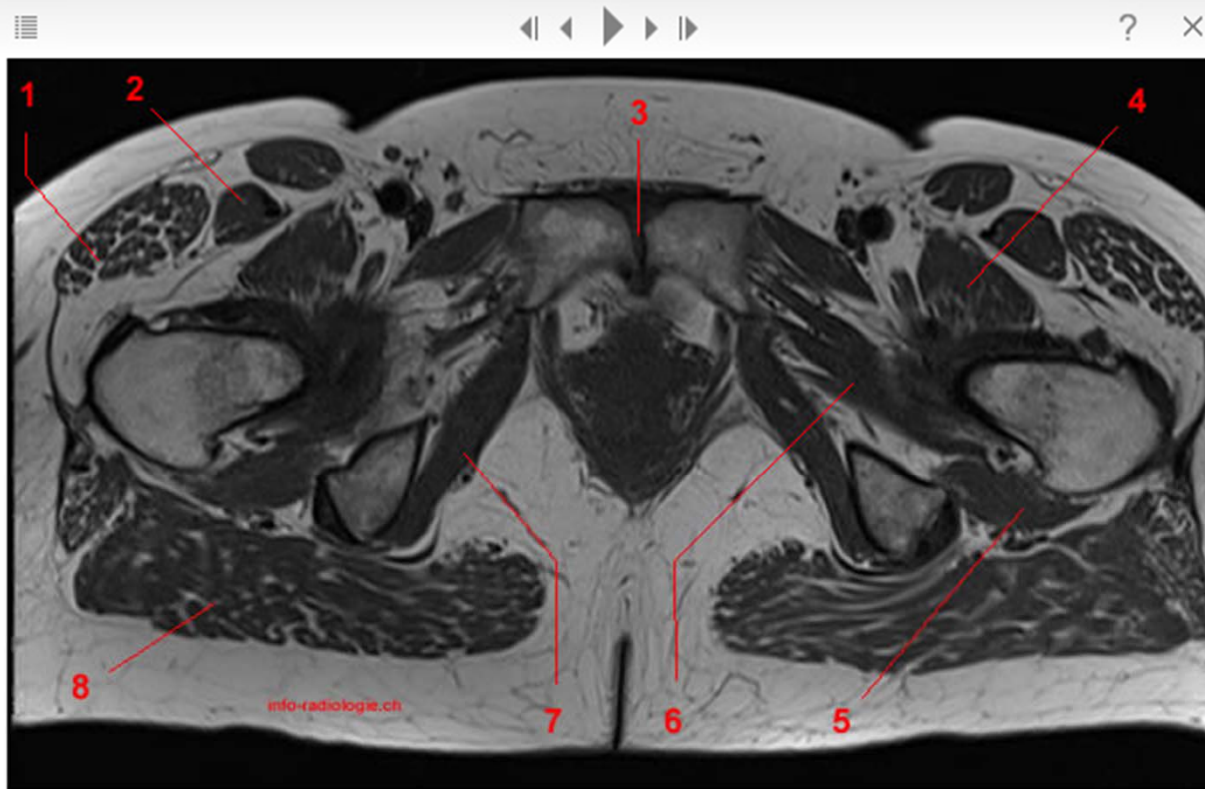

MRI of the hip, axial cut, T1. Image 20

1, Tensor fasciae latae m. 2, Rectus femoris m. 3, Symphysis pubis. 4, Iliopsoas m. 5, Quadratus femoris m. 6, Obturator externus m. 7, Obturator internus m. 8, Gluteus maximus m.



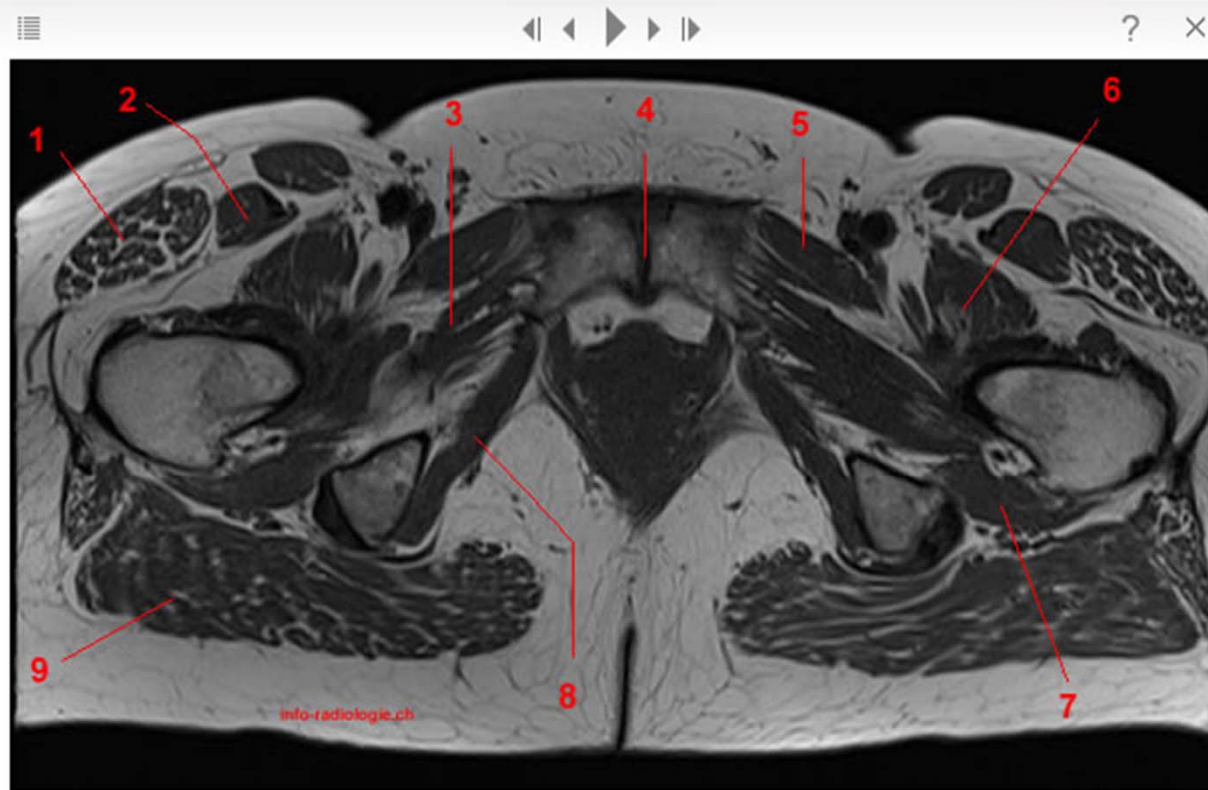

MRI of the hip, axial cut, T1. Image 21

1, Tensor fasciae latae m. 2, Rectus femoris m. 3, Obturator externus m. 4, Symphysis pubis. 5, Pectineus m. 6, Iliopsoas m. 7, Quadratus femoris m. 8, Obturator internus m. 9, Gluteus maximus m.



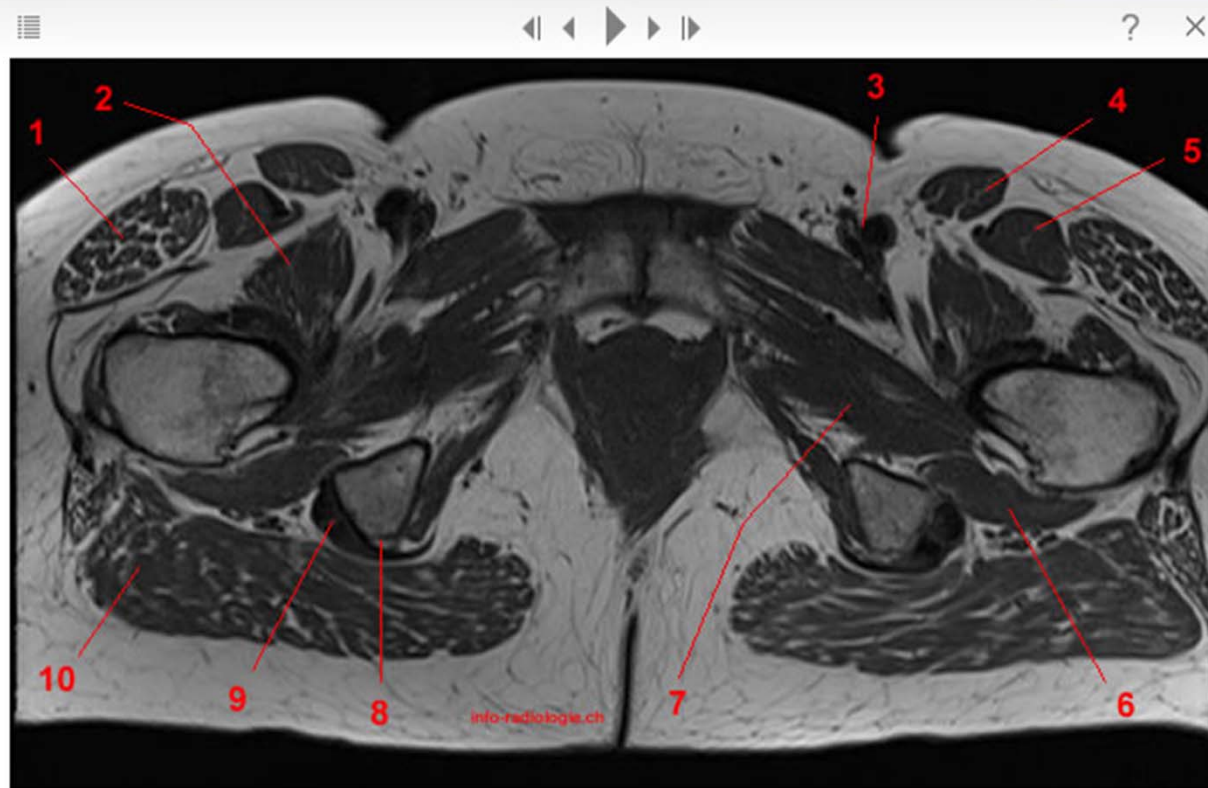

MRI of the hip, axial cut, T1. Image 22

1, Tensor fasciae latae m. 2, Iliopsoas m. 3, Femoral vessels. 4, Sartorius m. 5, Rectus femoris m. 6, Quadratus femoris m. 7, Obturator externus m. 8, Ischiatic tuberosity. 9, Semimembranosus m. 10, Gluteus maximus m.



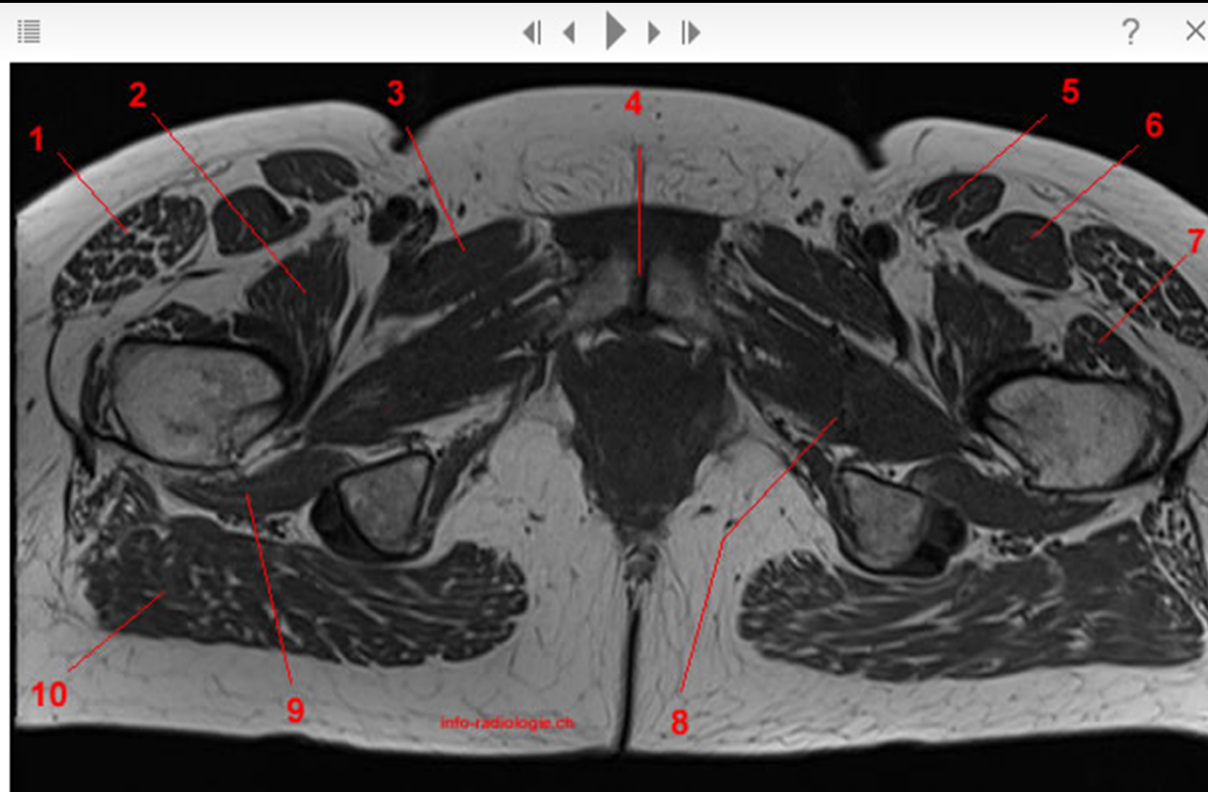

MRI of the hip, axial cut, T1. Image 23

1, Tensor fasciae latae m. 2, Iliopsoas m. 3, Pectineus m. 4, Symphysis pubis. 5, Sartorius m. 6, Rectus femoris m. 7, Vastus lateralis m. 8, Obturator externus m. 9, Quadratus femoris m. 10, Gluteus maximus m.



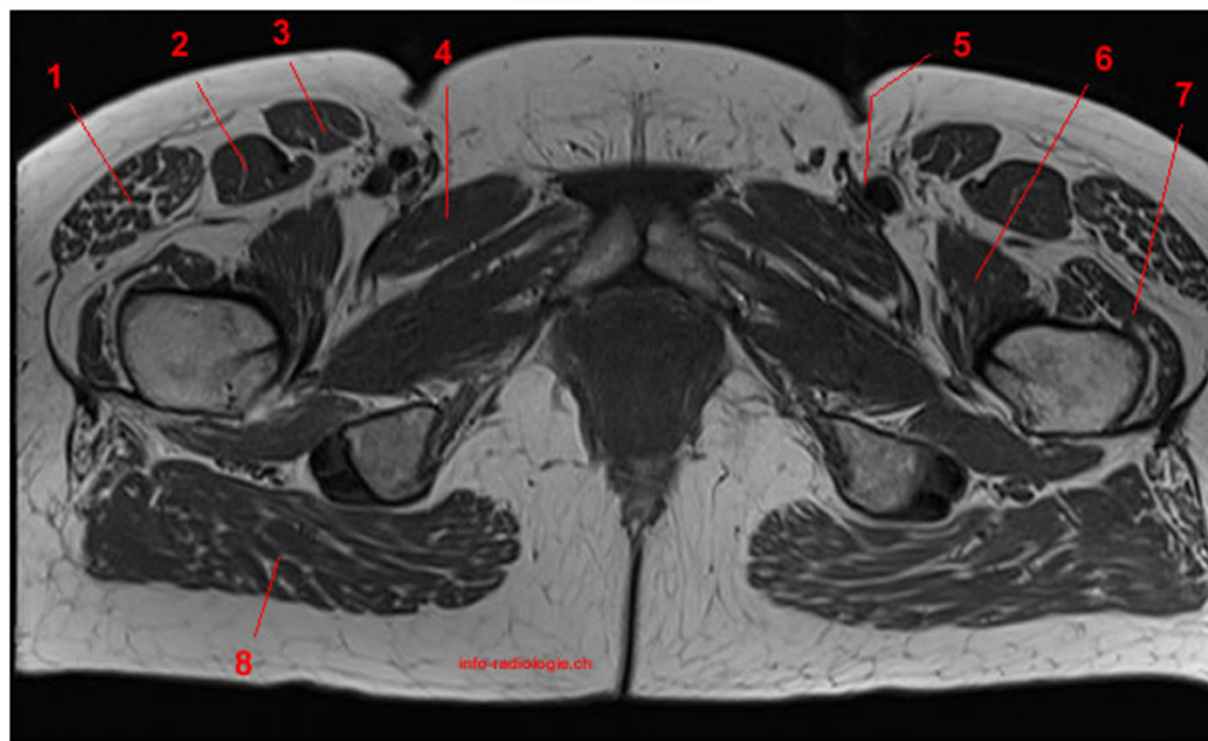

MRI of the hip, axial cut, T1. Image 24 of 24

1, Tensor fasciae latae m. 2, Rectus femoris m. 3, Sartorius m. 4, Pectineus m. 5, Femoral vessels. 6, Iliopsoas m. 7, Vastus lateralis m. 8, Gluteus maximus m.



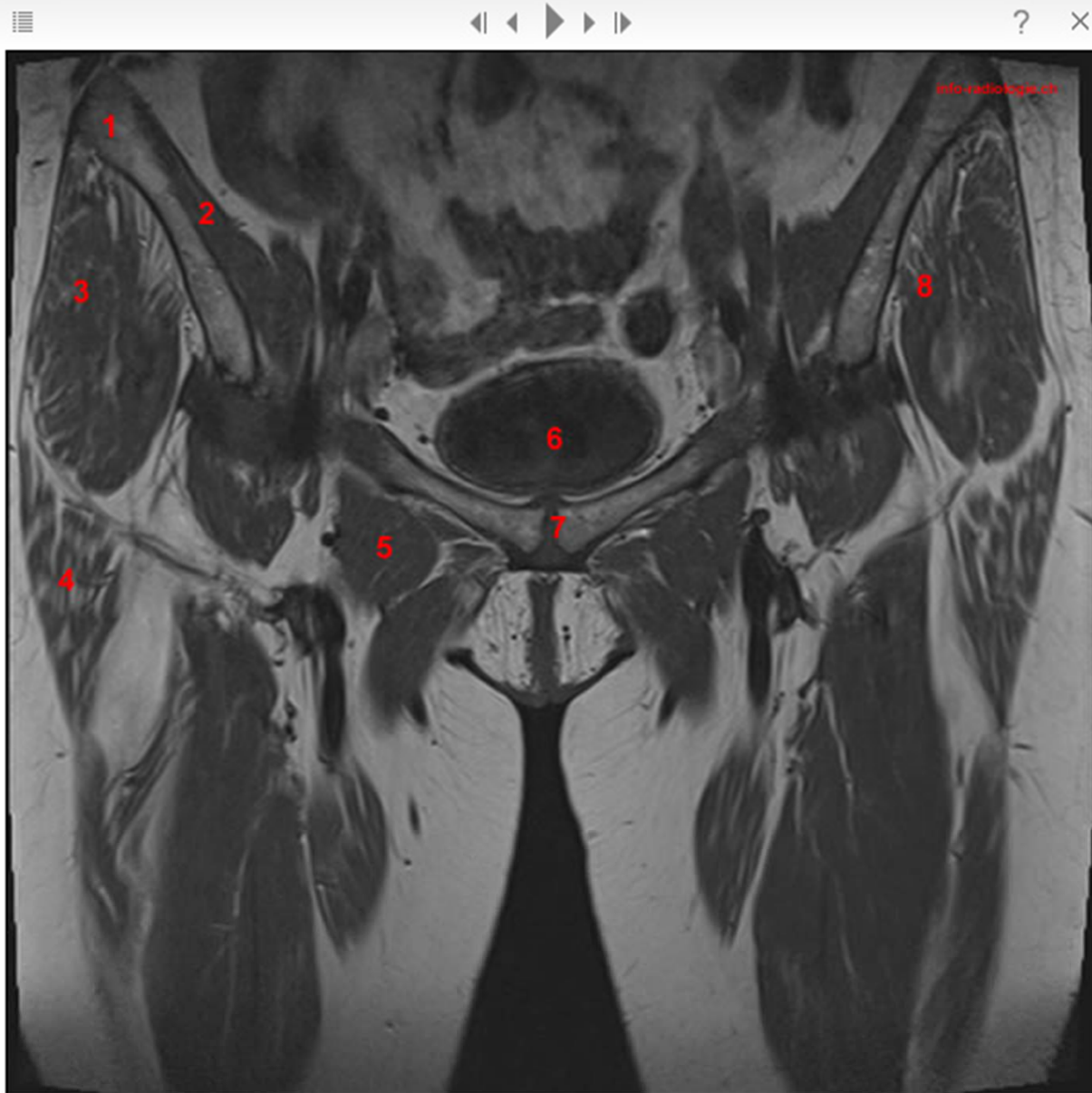

MRI of the hip, coronal cut, T1. Image 1

1, Iliac crest. 2, Iliacus m. 3, Gluteus medius m. 4, Tensor fasciae latae m. 5, Pectineus m. 6, Urinary bladder. 7, Symphysis pubis. 8, Gluteus minimus m.



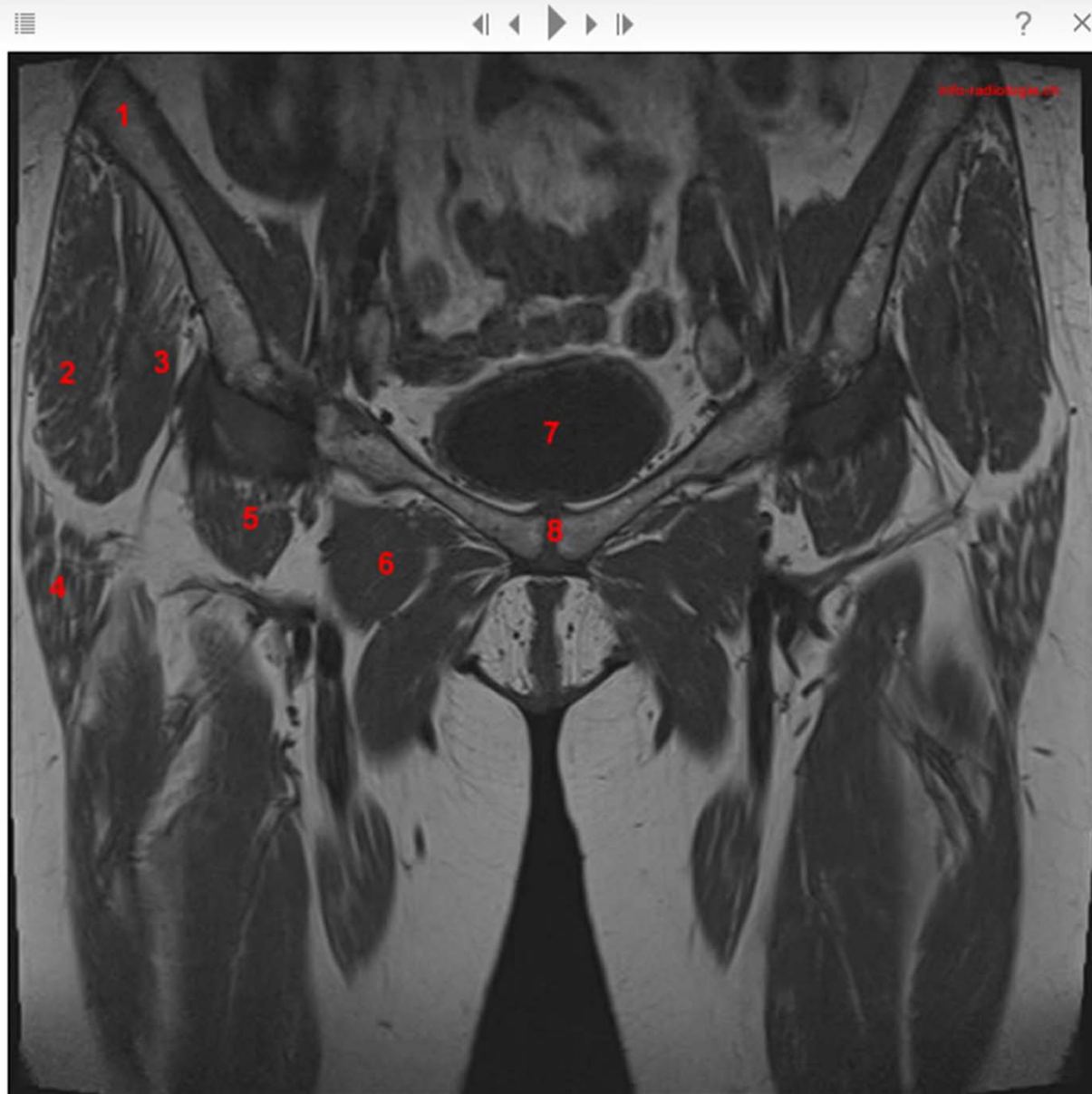

MRI of the hip, coronal cut, T1. Image 2

1, Iliac crest. 2, Gluteus medius m. 3, Gluteus minimus m. 4, Tensor fasciae latae m. 5, Iliopsoas m. 6, Pectineus m. 7, Urinary bladder. 8, Symphysis pubis.



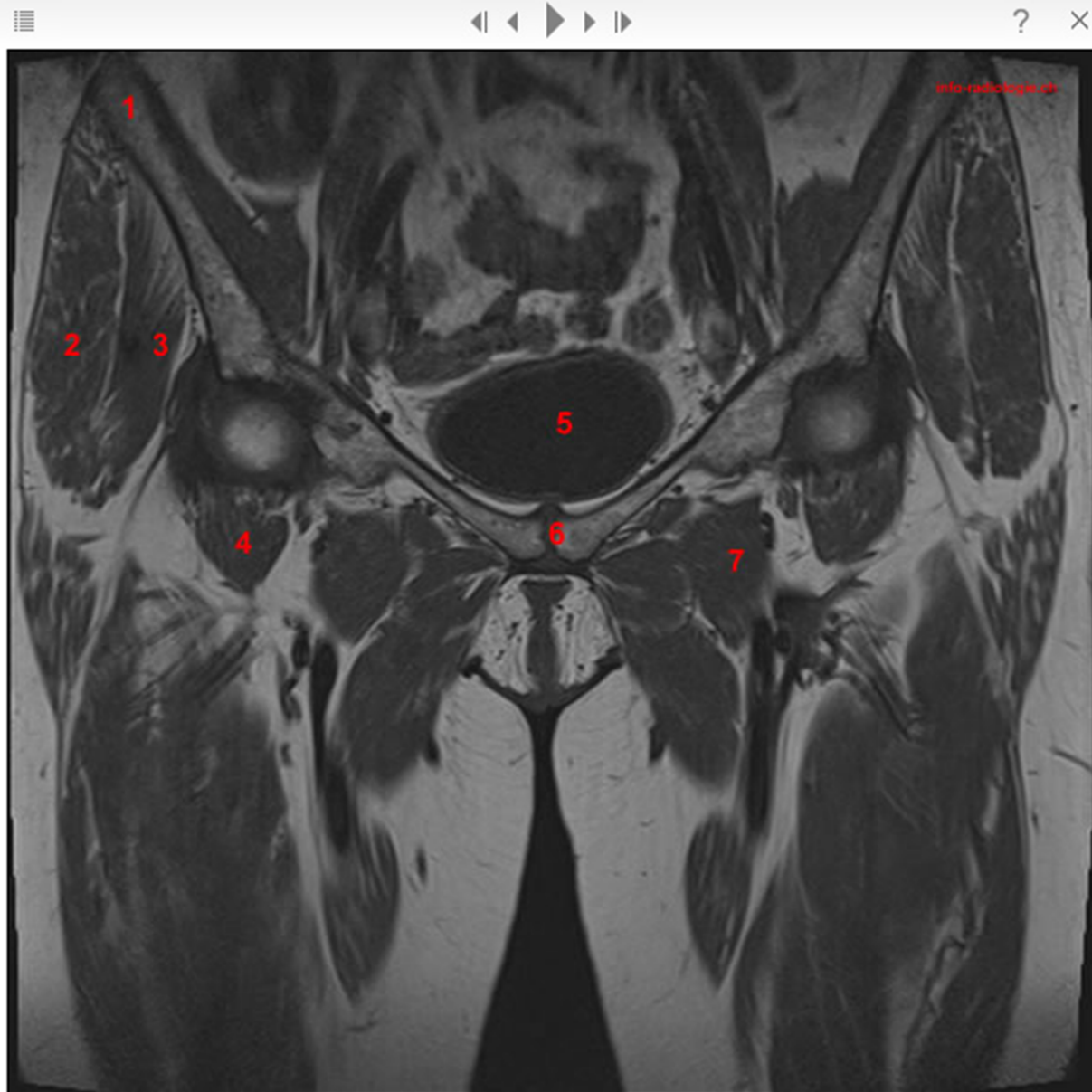

MRI of the hip, coronal cut, T1. Image 3

1, Iliac crest. 2, Gluteus medius m. 3, Gluteus minimus m. 4, Iliopsoas m. 5, Urinary bladder. 6, Symphysis pubis. 7, Pectineus m.



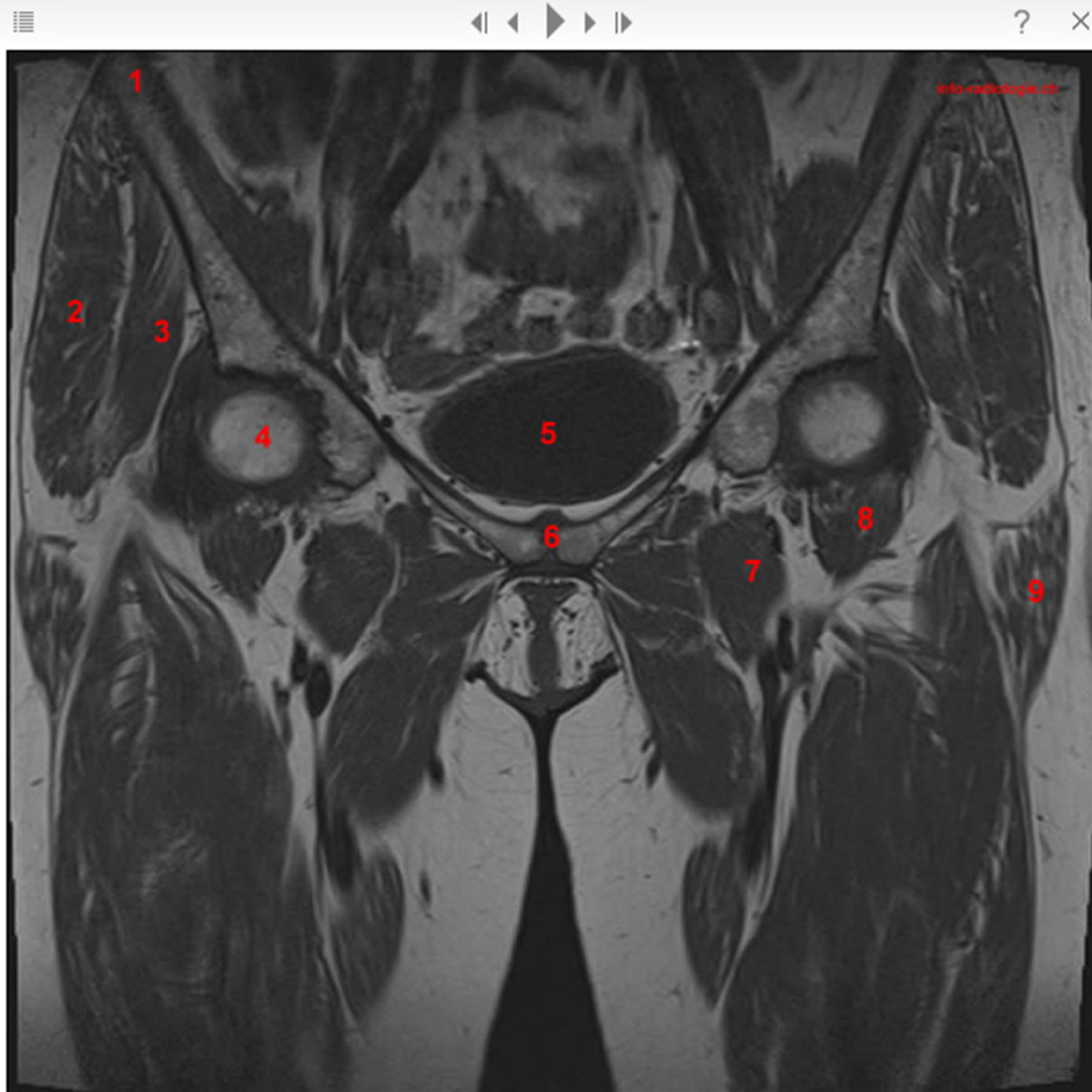

MRI of the hip, coronal cut, T1. Image 4

1, Iliac crest. 2, Gluteus medius m. 3, Gluteus minimus m. 4, Right femoral head. 5, Urinary bladder. 6, Symphysis pubis. 7, Pectineus m. 8, Iliopsoas m. 9, Tensor fasciae latae m.



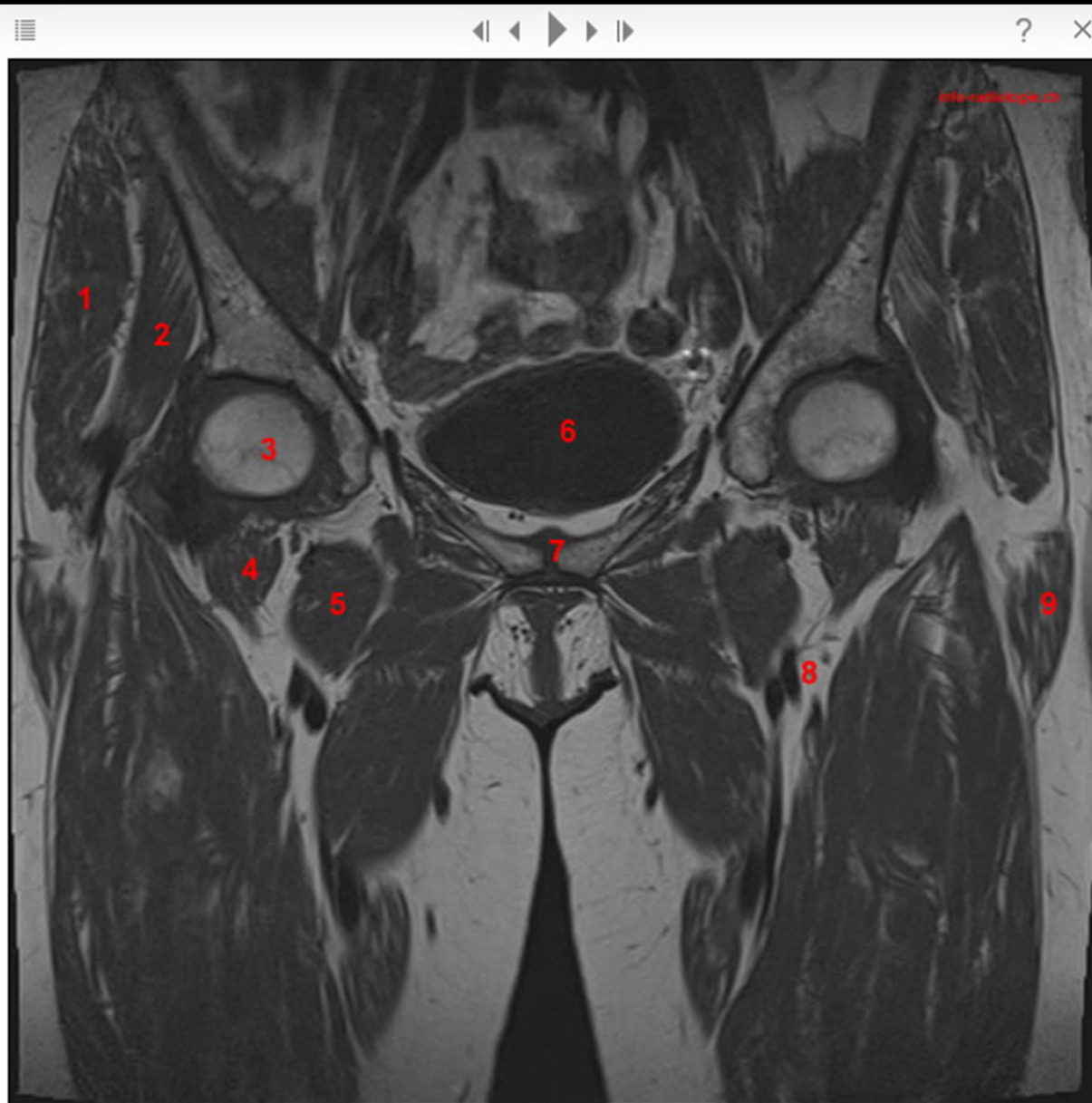

MRI of the hip, coronal cut, T1. Image 5

1, Gluteus medius m. 2, Gluteus minimus m. 3, Right femoral head. 4, Iliopsoas m. 5, Pectineus m. 6, Urinary bladder. 7, Symphysis pubis. 8, Femoral vessels. 9, Tensor fasciae latae m.



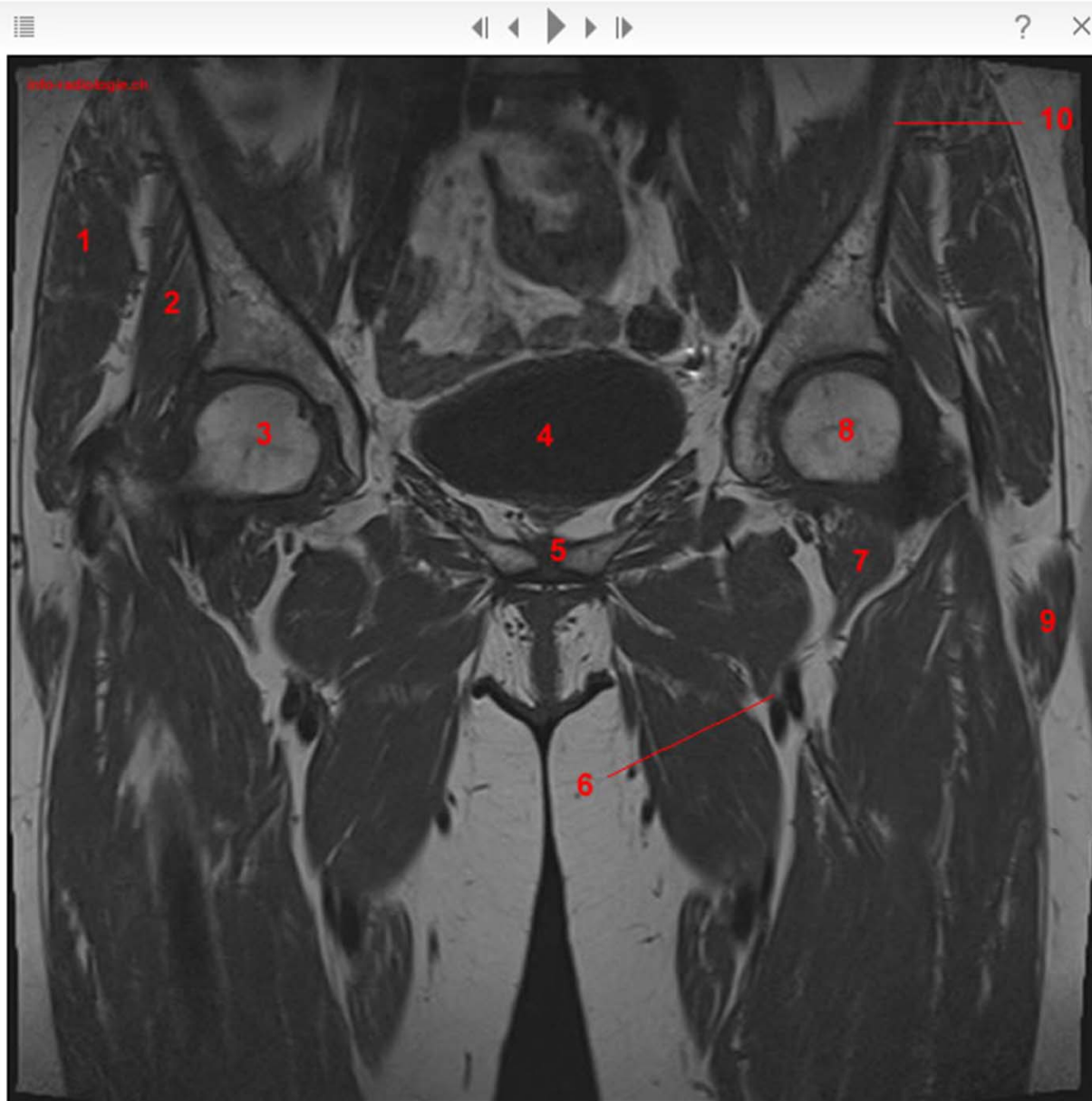

MRI of the hip, coronal cut, T1. Image 6

1, Gluteus medius m. 2, Gluteus minimus m. 3, Right femoral head. 4, Urinary bladder. 5, Symphysis pubis. 6, Femoral vessels. 7, Iliopsoas m. 8, Left femoral head. 9, Tensor fasciae latae m. 10, Iliac crest.



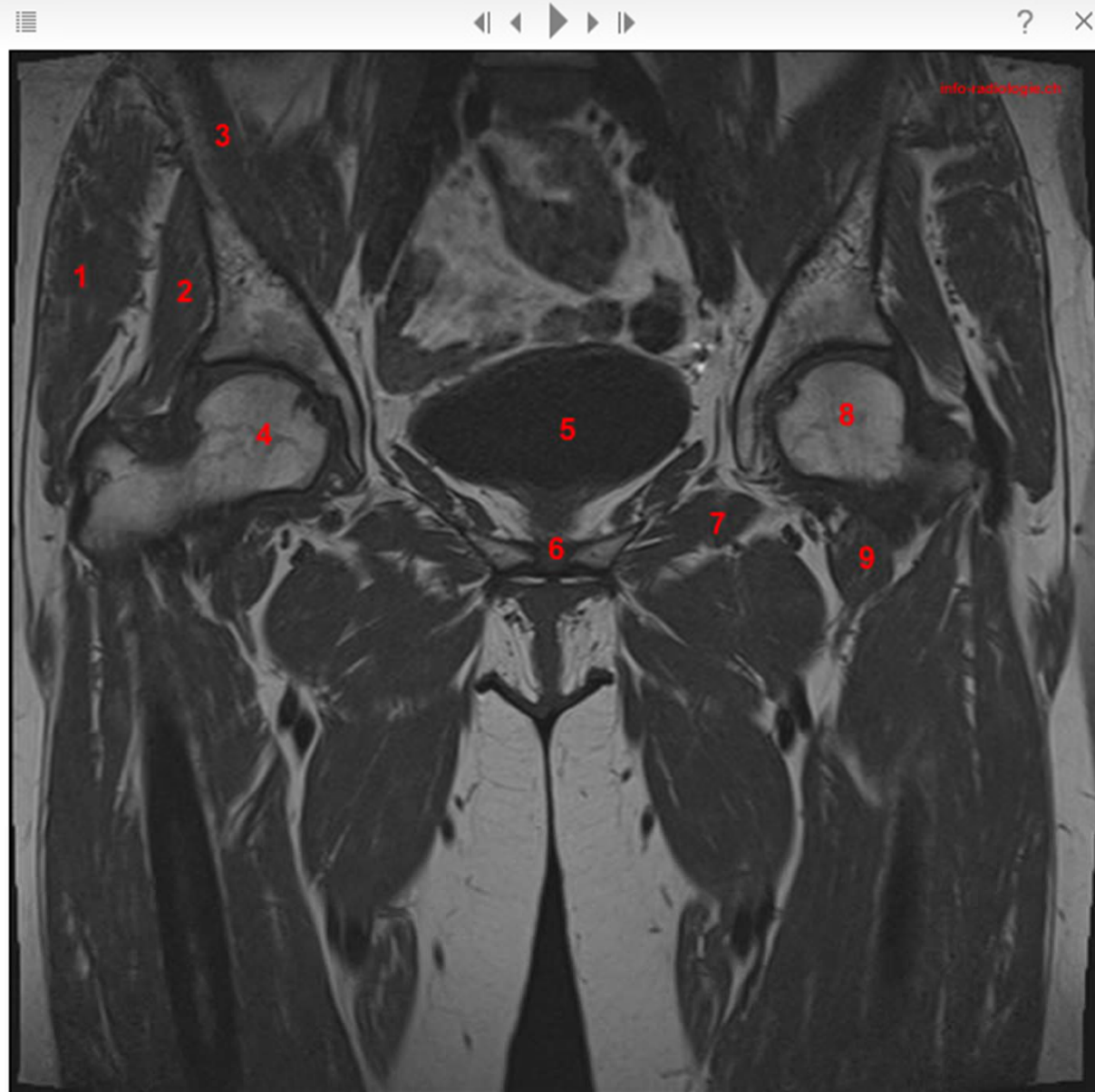

MRI of the hip, coronal cut, T1. Image 7

1, Gluteus medius m. 2, Gluteus minimus m. 3, Iliacus m. 4, Right femoral head. 5, Urinary bladder. 6, Symphysis pubis. 7, Obturator externus m. 8, Left femoral head. 9, Iliopsoas m.



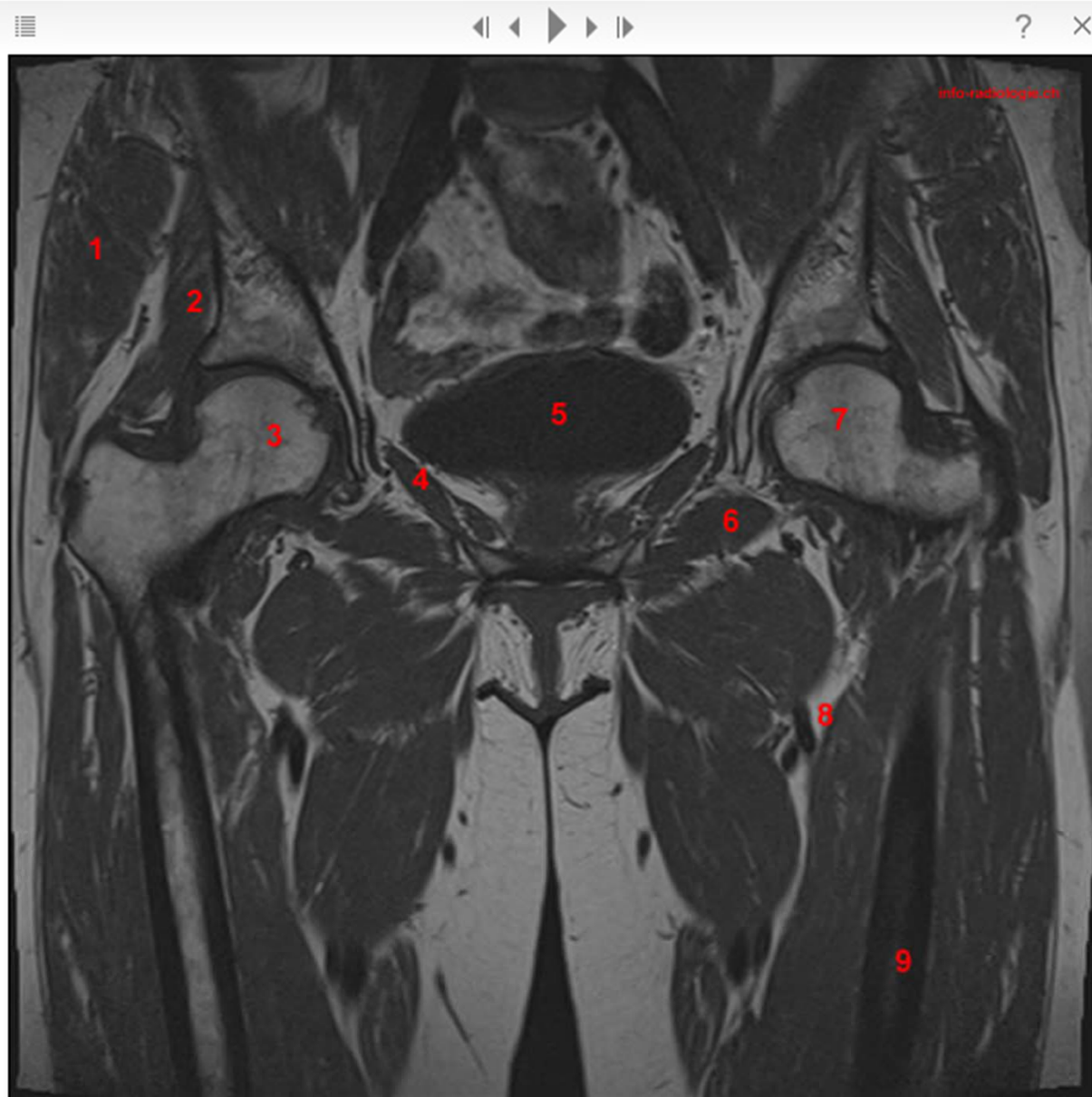

MRI of the hip, coronal cut, T1. Image 8

1, Gluteus medius m. 2, Gluteus minimus m. 3, Right femoral head. 4, Obturator internus m. 5, Urinary bladder. 6, Obturator externus m. 7, Left femoral head. 8, Femoral vessels. 9, Fémur.



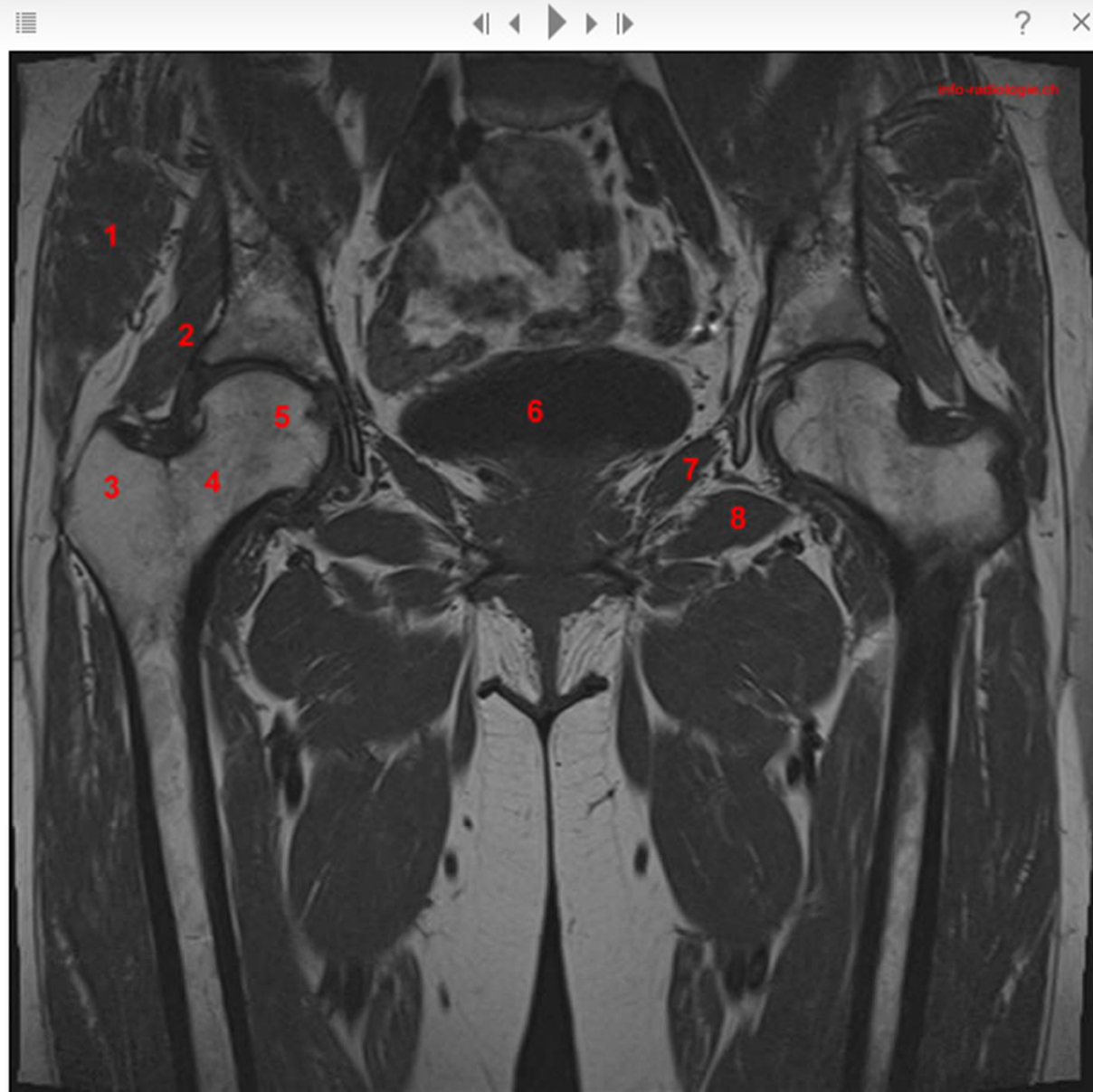

MRI of the hip, coronal cut, T1. Image 9

1, Gluteus medius m. 2, Gluteus minimus m. 3, Greater trochanter. 4, Femoral neck. 5, Femoral head. 6, Urinary bladder. 7, Obturator internus m. 8, Obturator externus m.



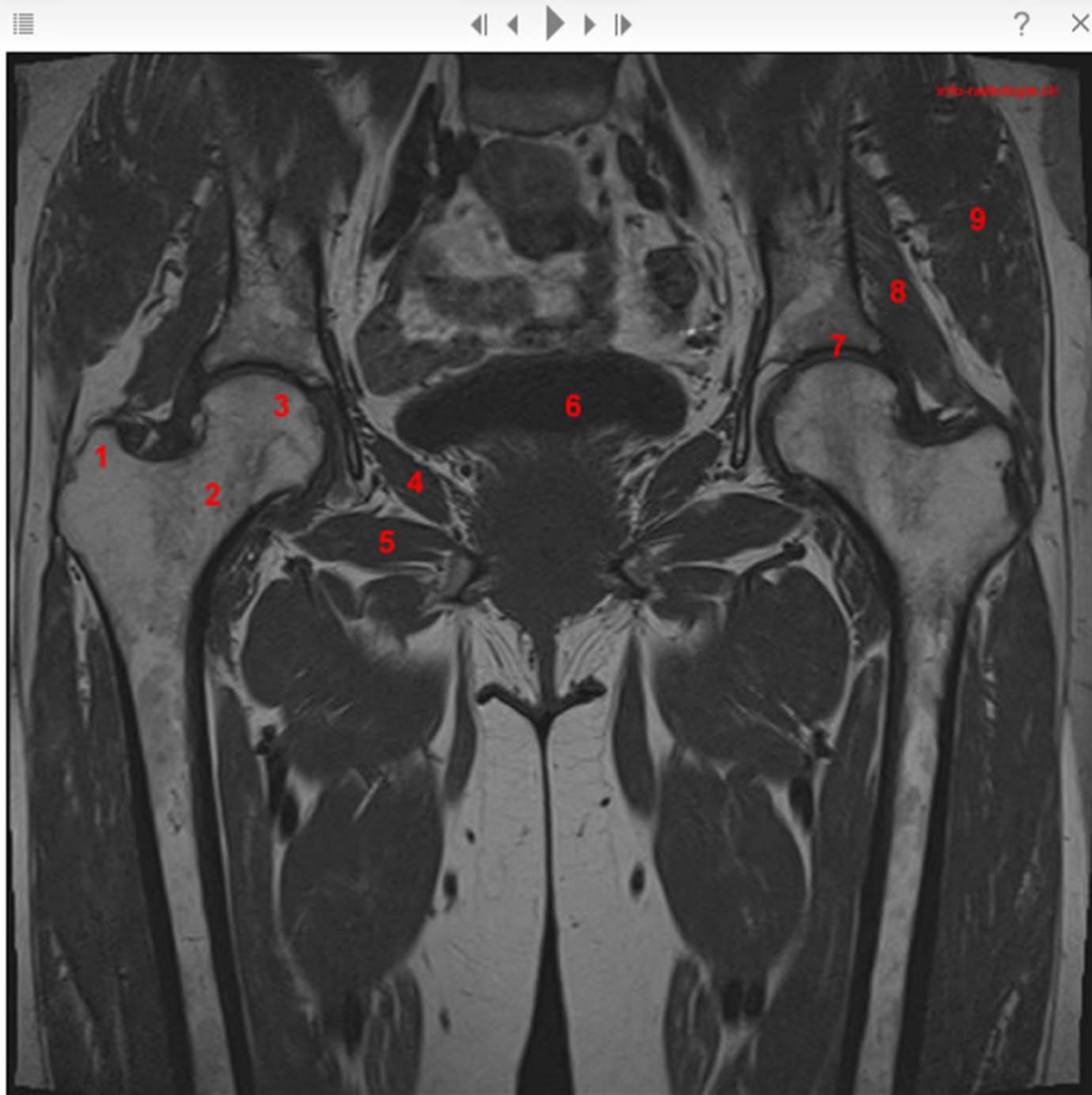

MRI of the hip, coronal cut, T1. Image 10

1, Greater trochanter. 2, Femoral neck. 3, Right femoral head. 4, Obturator internus m. 5, Obturator externus m. 6, Urinary bladder. 7, Acetabulum. 8, Gluteus minimus m. 9, Gluteus medius m.



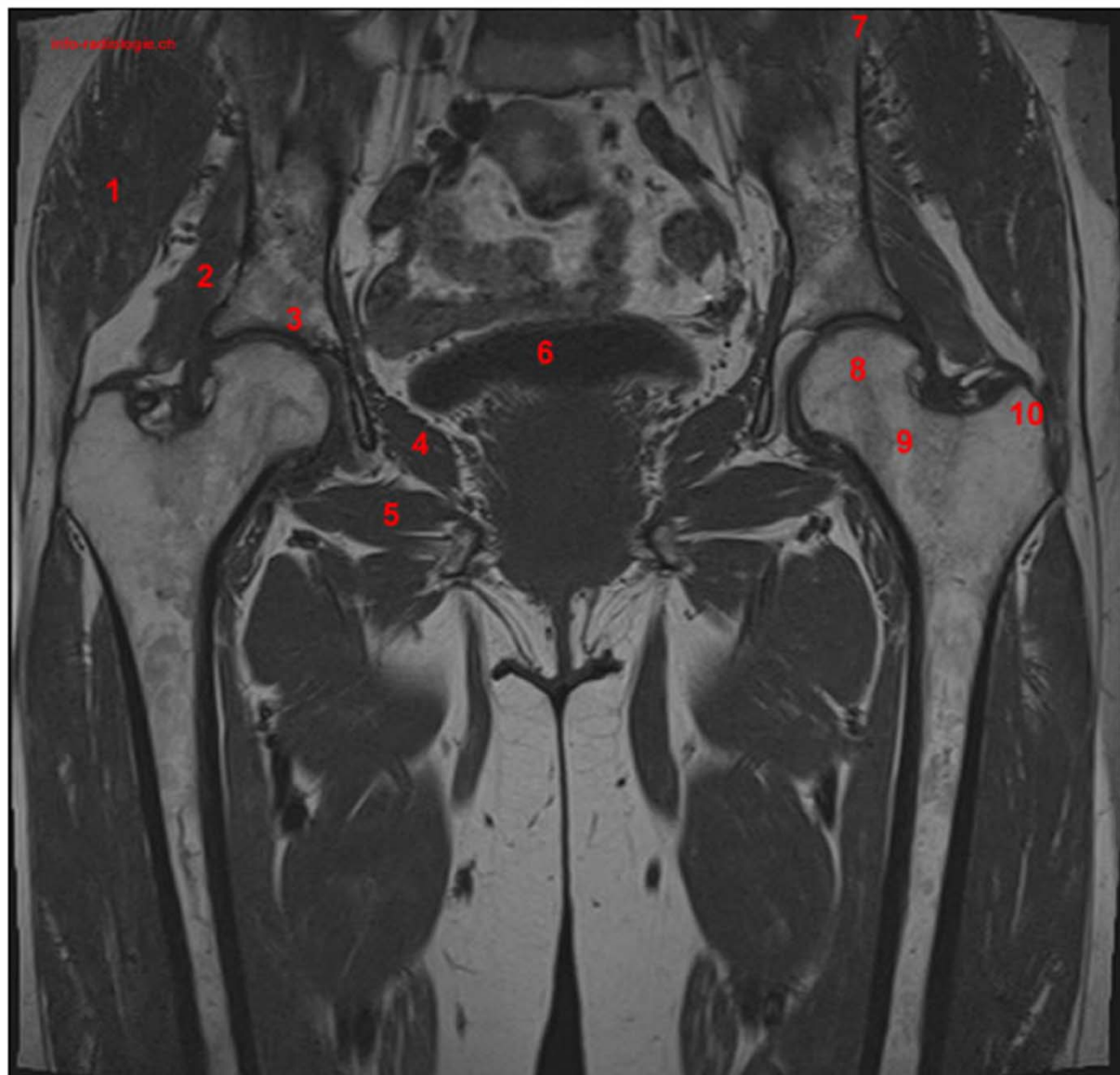

MRI of the hip, coronal cut, T1. Image 11

1, Gluteus maximus & medius m. 2, Gluteus minimus m. 3, Acetabulum. 4, Obturator internus m. 5, Obturator externus m. 6, Urinary bladder. 7, Iliac wing. 8, Left femoral head. 9, Femoral neck. 10, Greater trochanter.



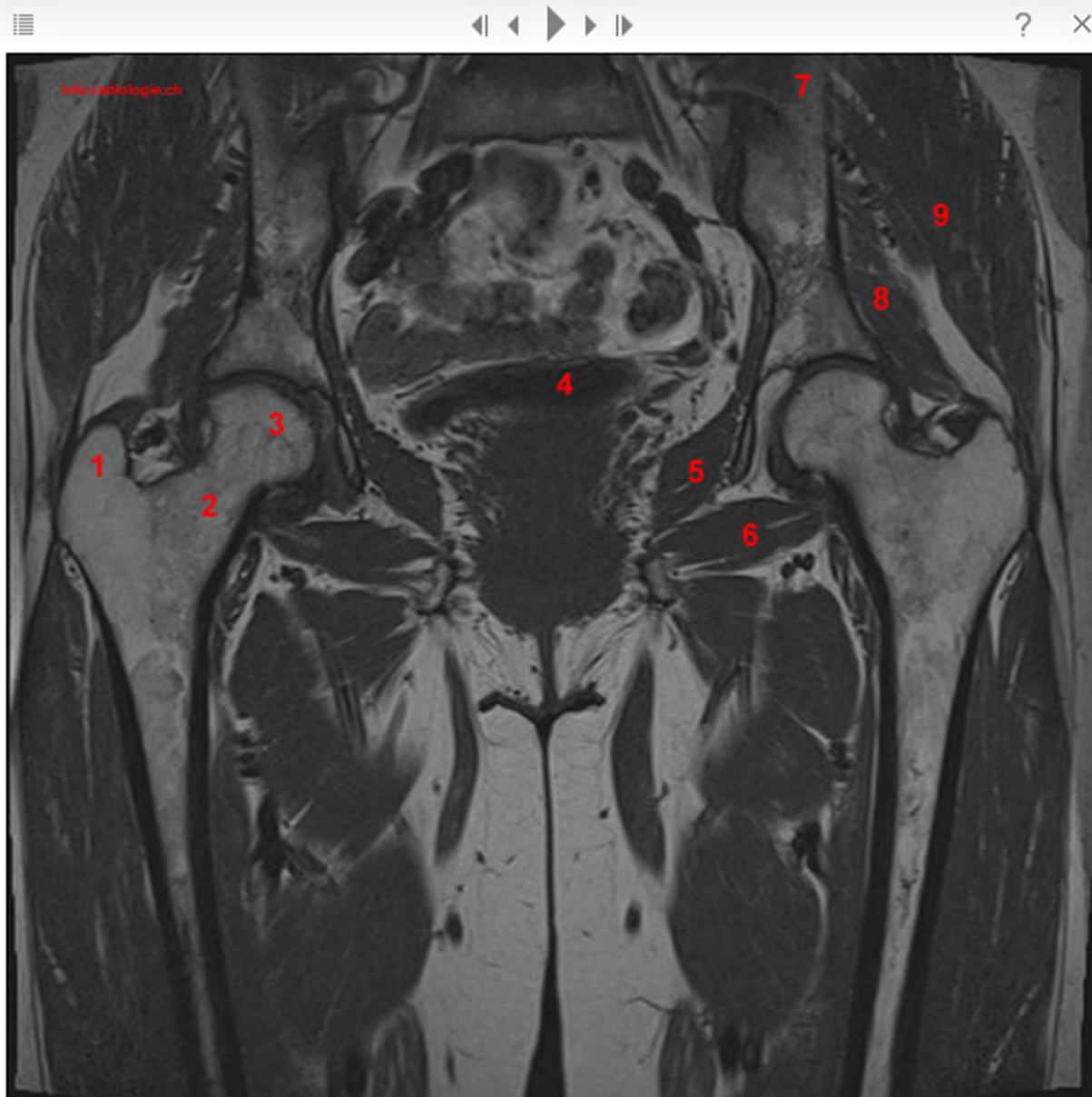

MRI of the hip, coronal cut, T1. Image 12

1, Greater trochanter. 2, Femoral neck. 3, Right femoral head. 4, Urinary bladder. 5, Obturator internus m. 6, Obturator externus m. 7, Iliac wing. 8, Gluteus minimus m. 9, Gluteus maximus & medius m.



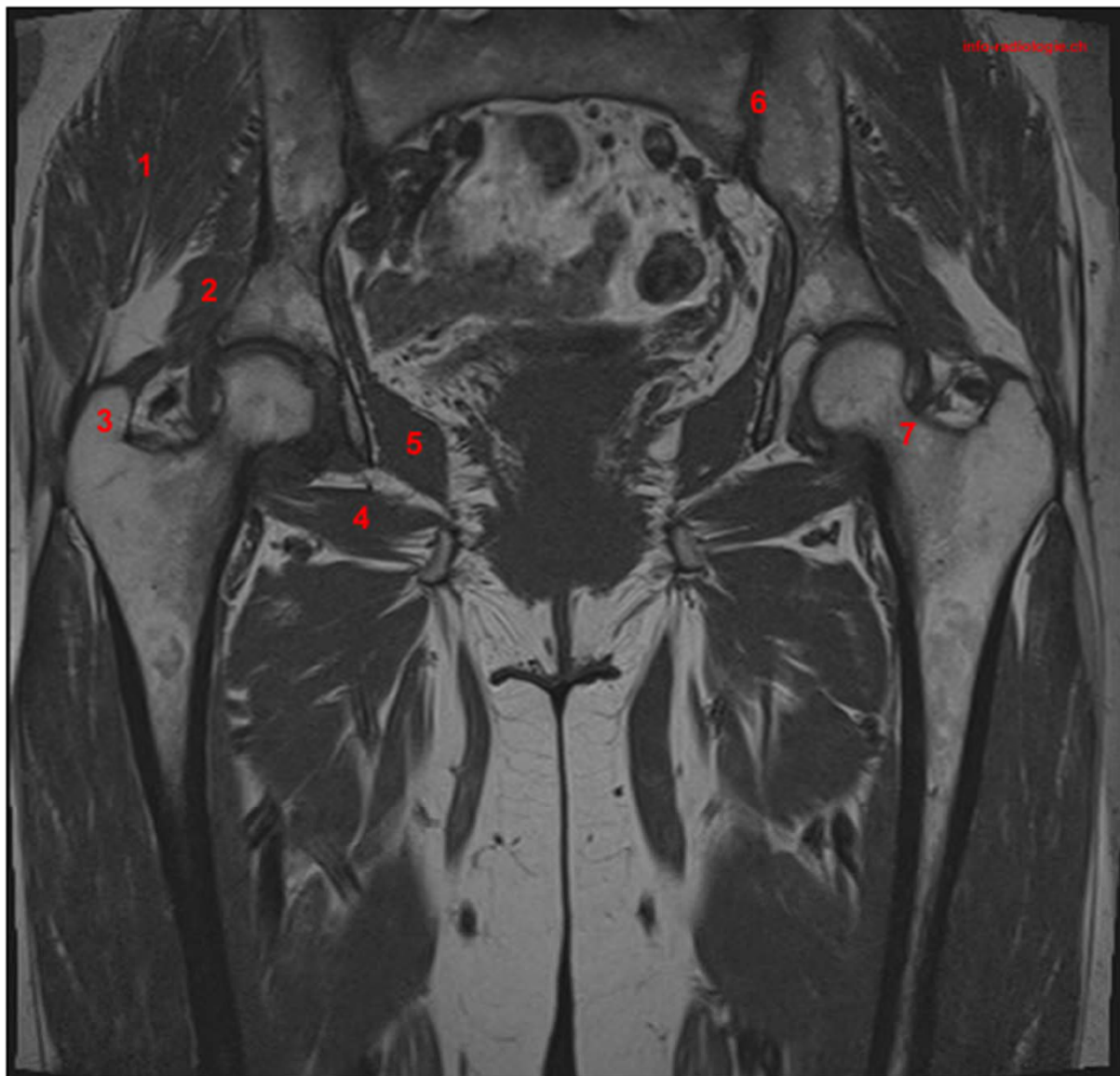

MRI of the hip, coronal cut, T1. Image 13

1, Gluteus maximus & medius m. 2, Gluteus minimus m. 3, Greater trochanter. 4, Obturator externus m. 5, Obturator internus m. 6, Sacroiliac joint. 7, Femoral neck.



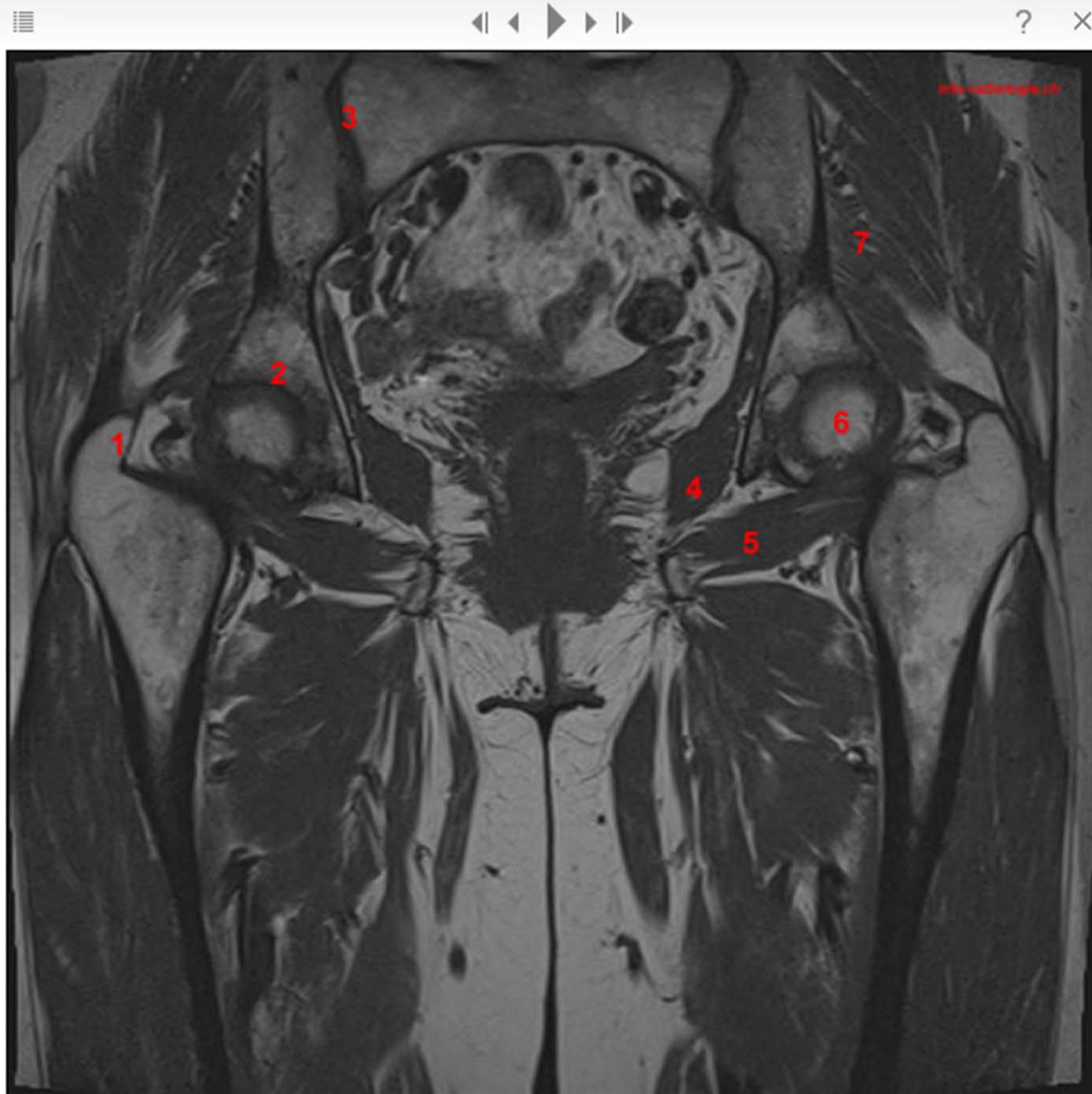

MRI of the hip, coronal cut, T1. Image 14

1, Greater trochanter. 2, Acetabulum. 3, Right sacroiliac joint. 4, Obturator internus m. 5, Obturator externus m. 6, Left femoral head. 7, Gluteus medius & minimus m.



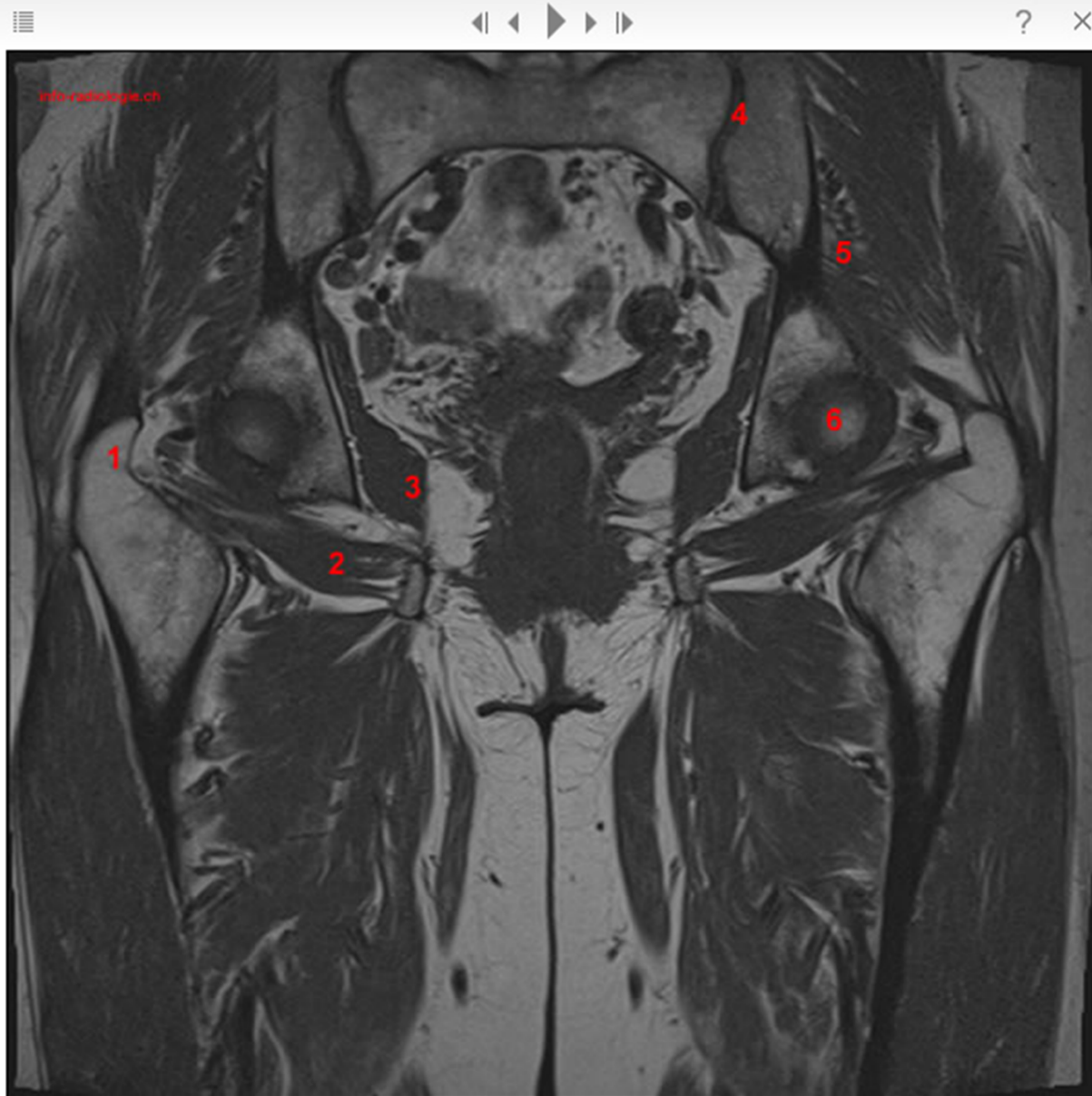

MRI of the hip, coronal cut, T1. Image 15

1, Greater trochanter. 2, Obturator externus m. 3, Obturator internus m. 4, Sacroiliac joint. 5, Gluteus minimus m. 6, Left femoral head.



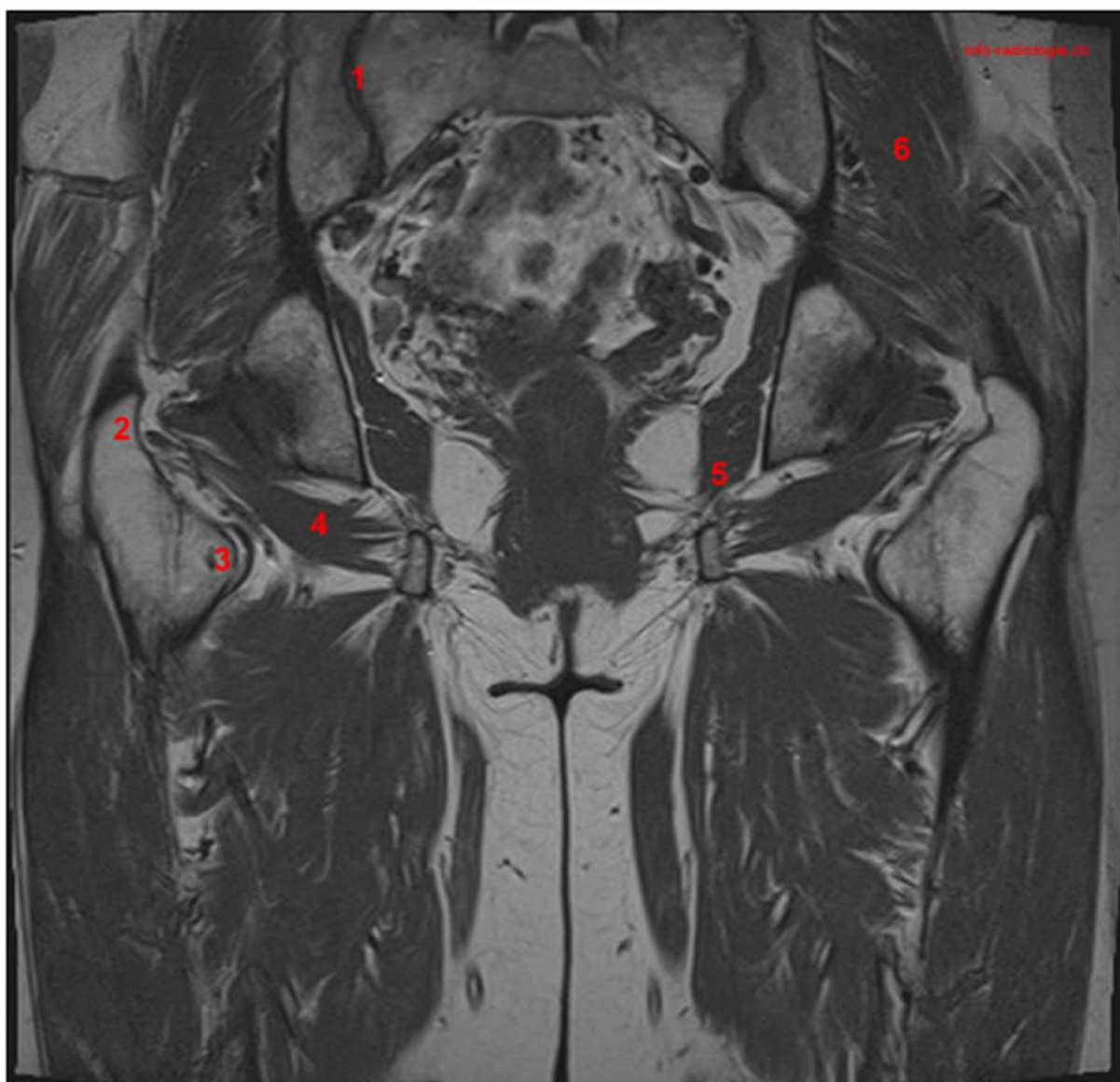

MRI of the hip, coronal cut, T1. Image 16 of 16

1, Right sacroiliac joint. 2, Greater trochanter. 3, Lesser trochanter. 4, Obturator externus m. 5, Obturator internus m. 6, Gluteus muscle(s).