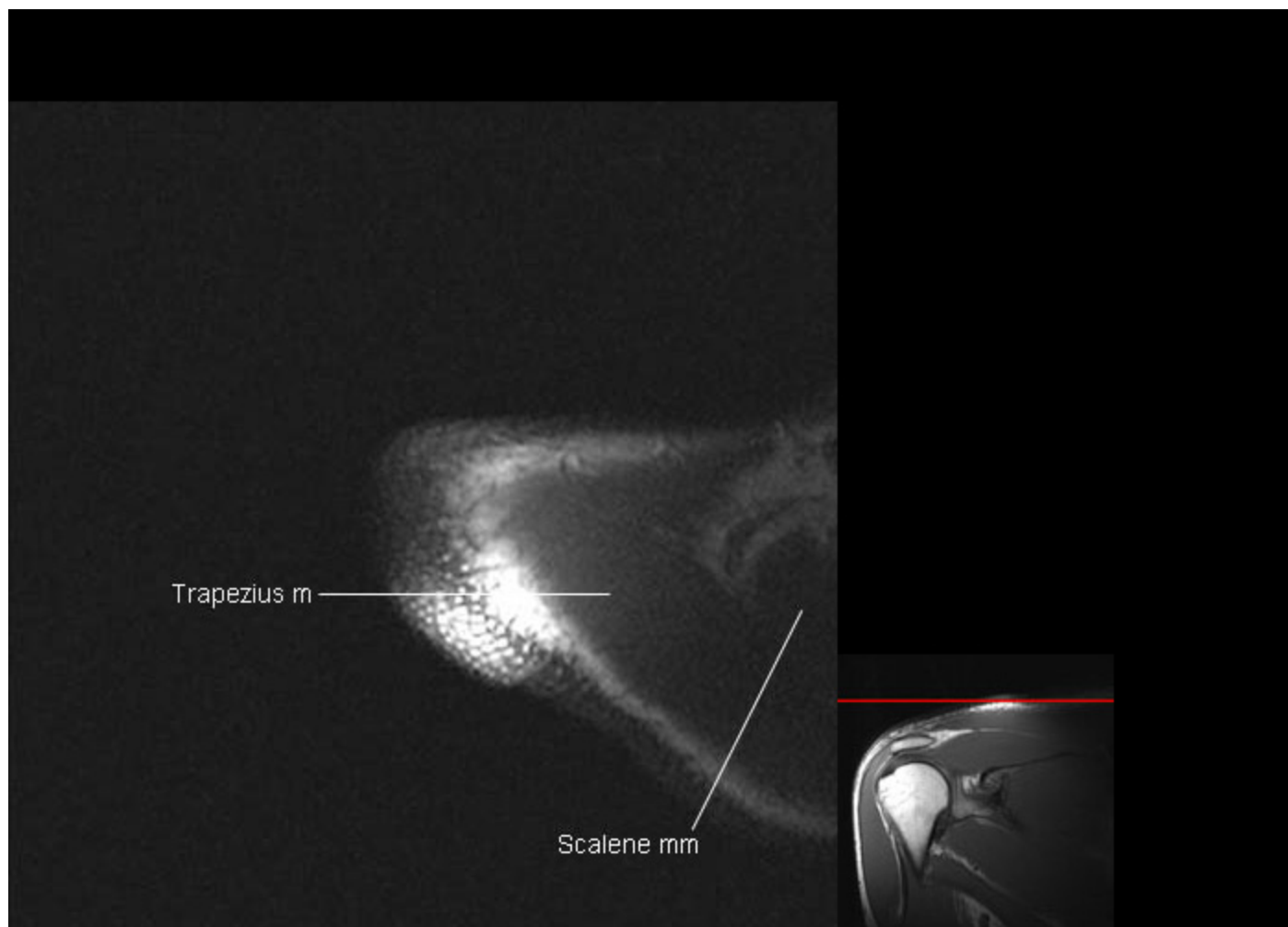
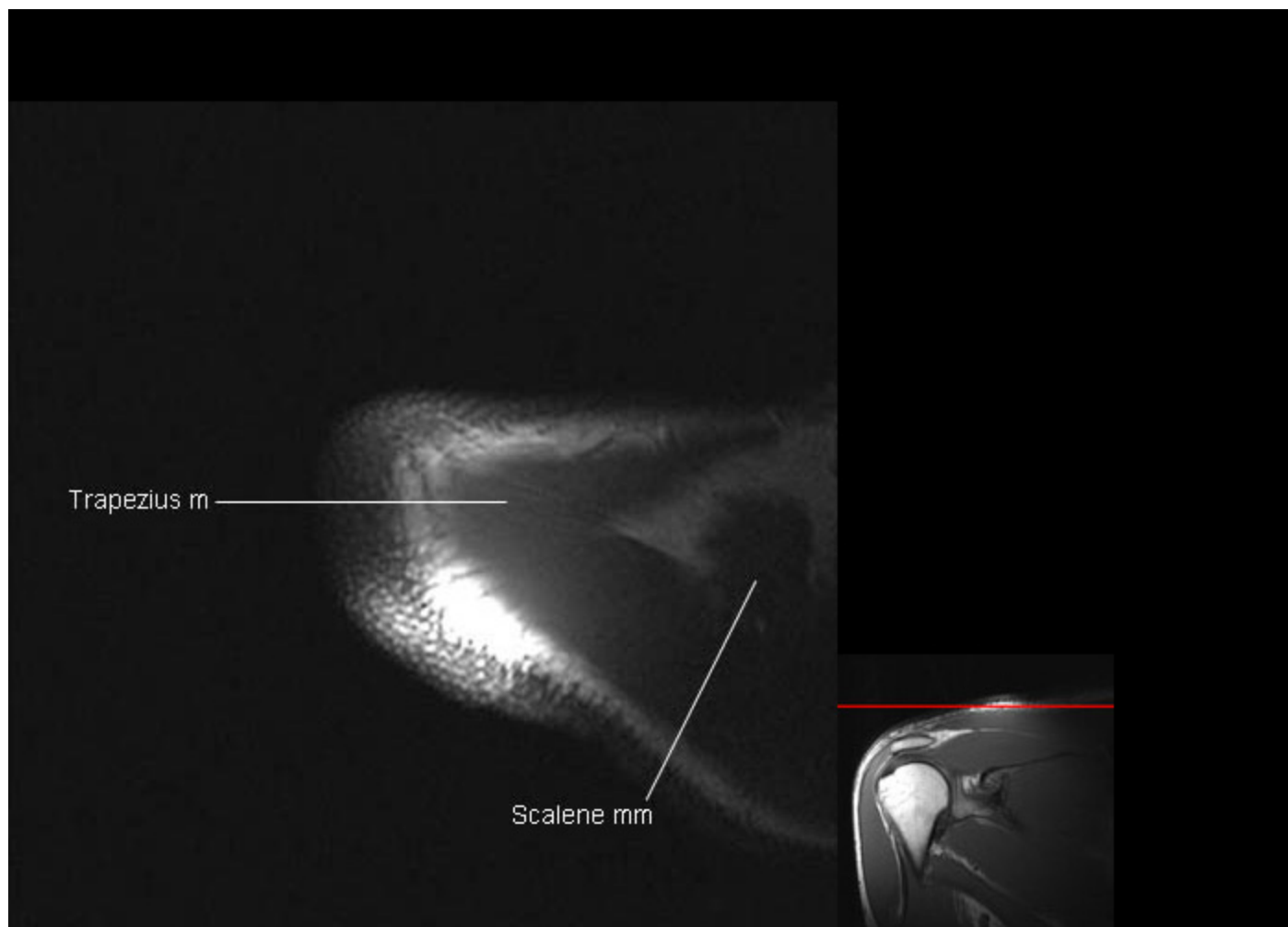
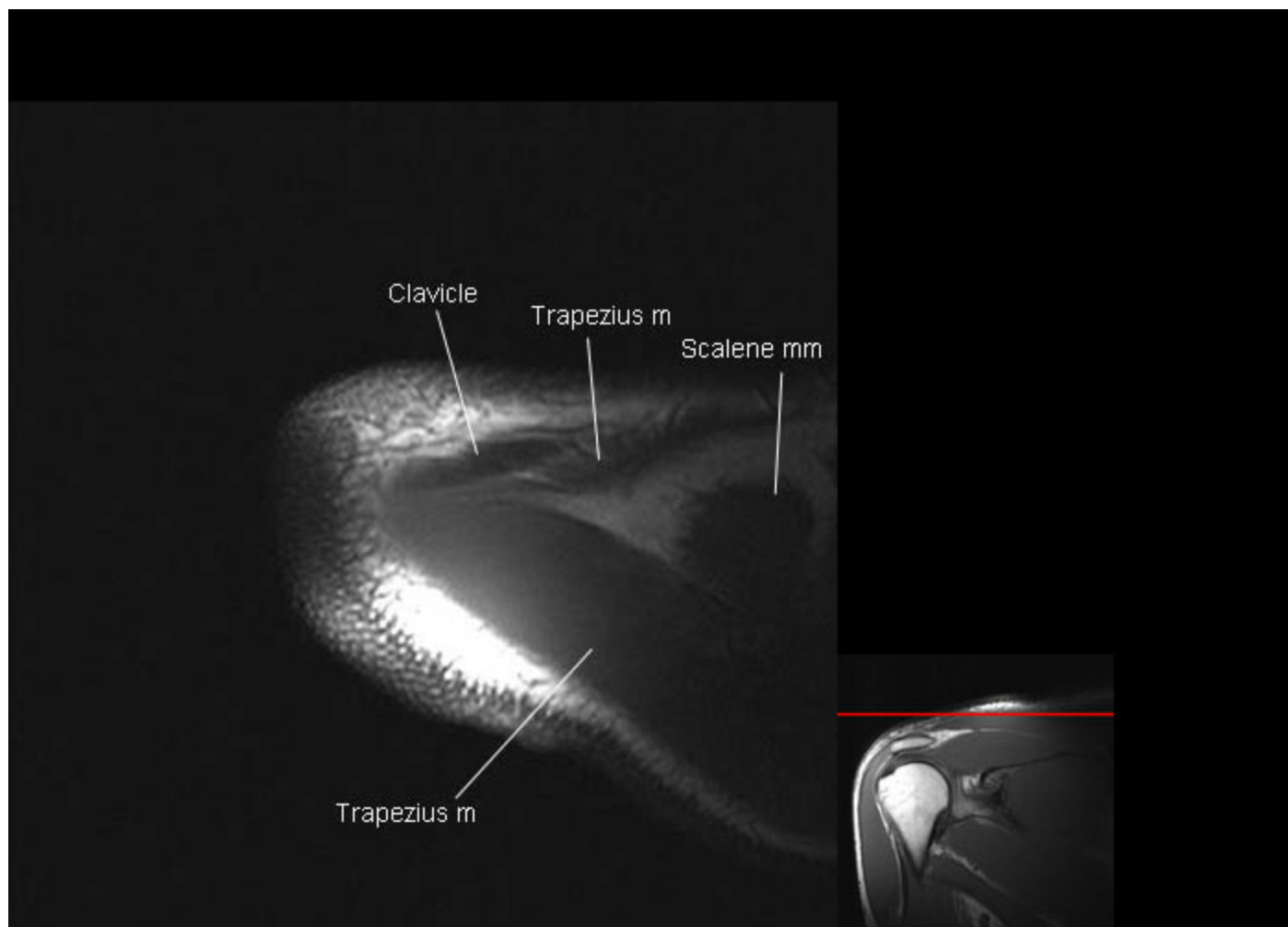
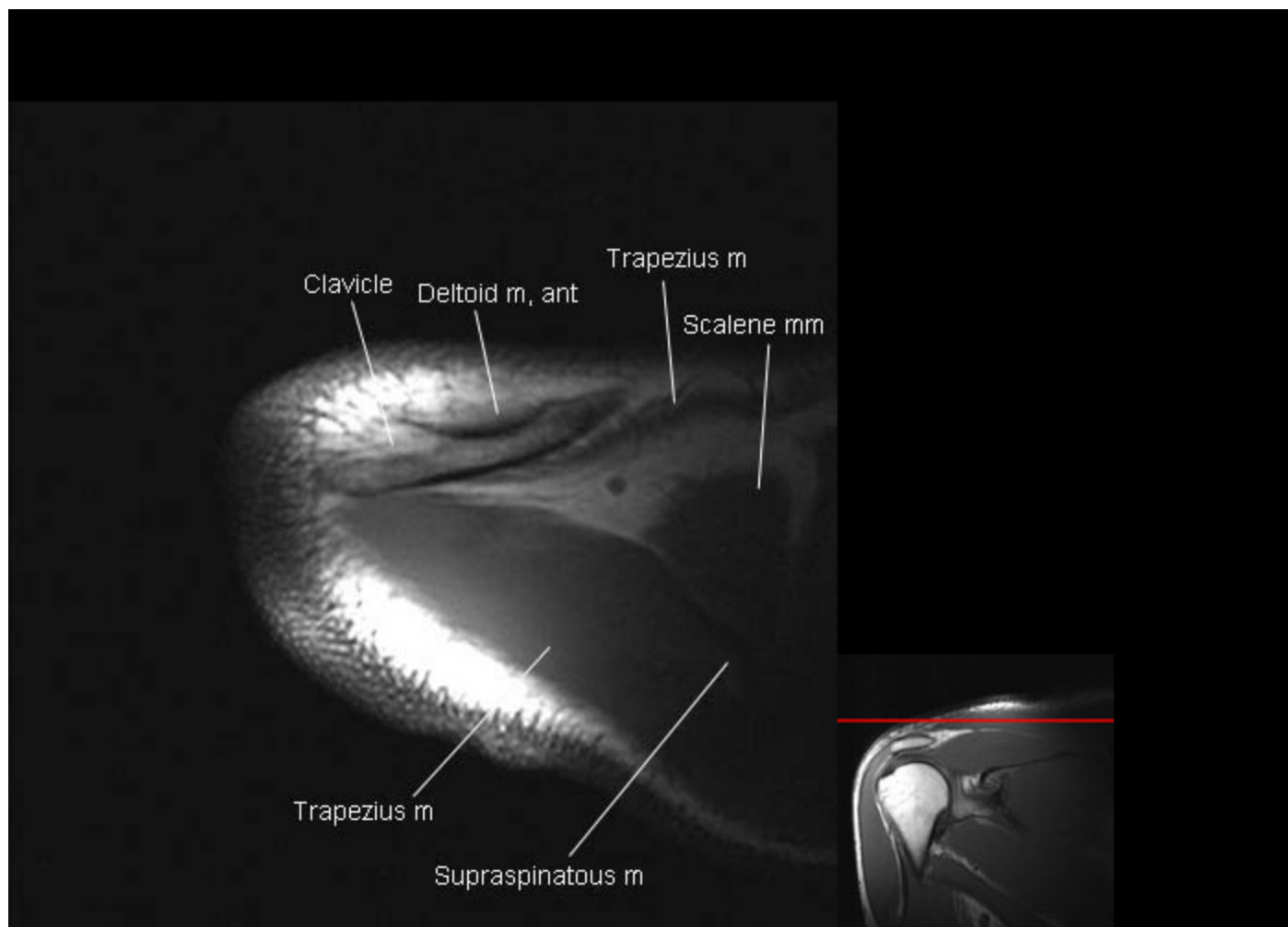
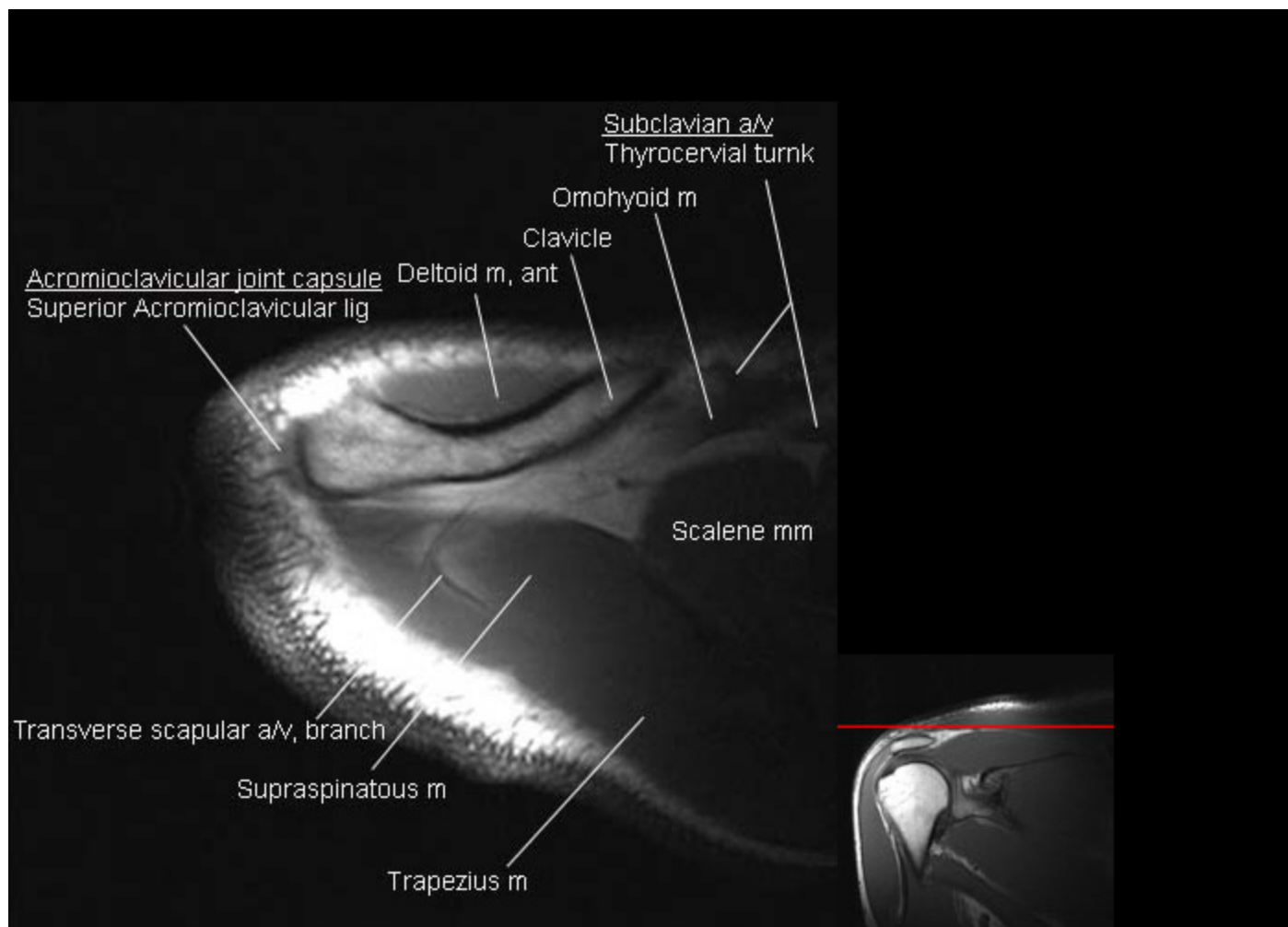


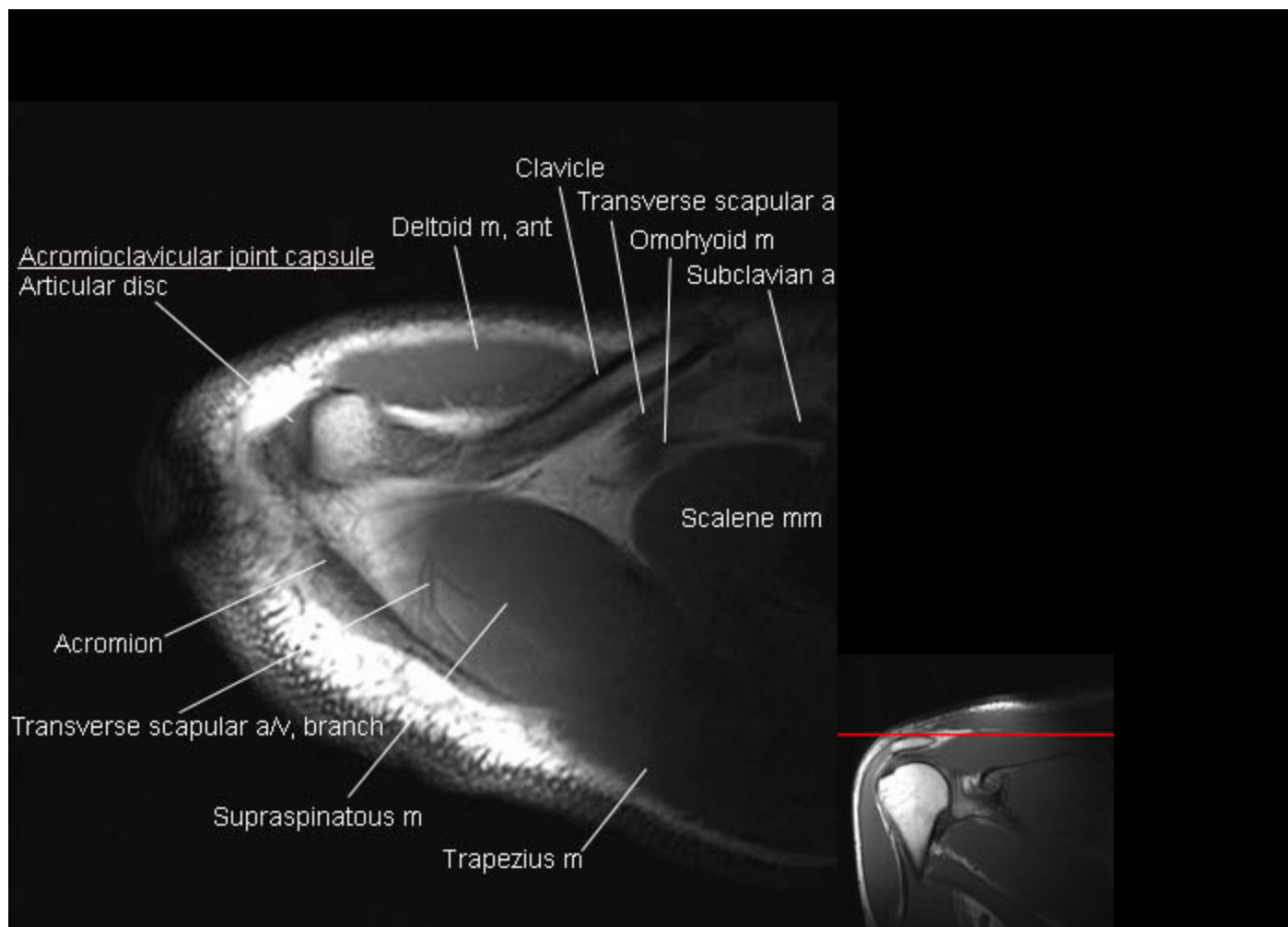


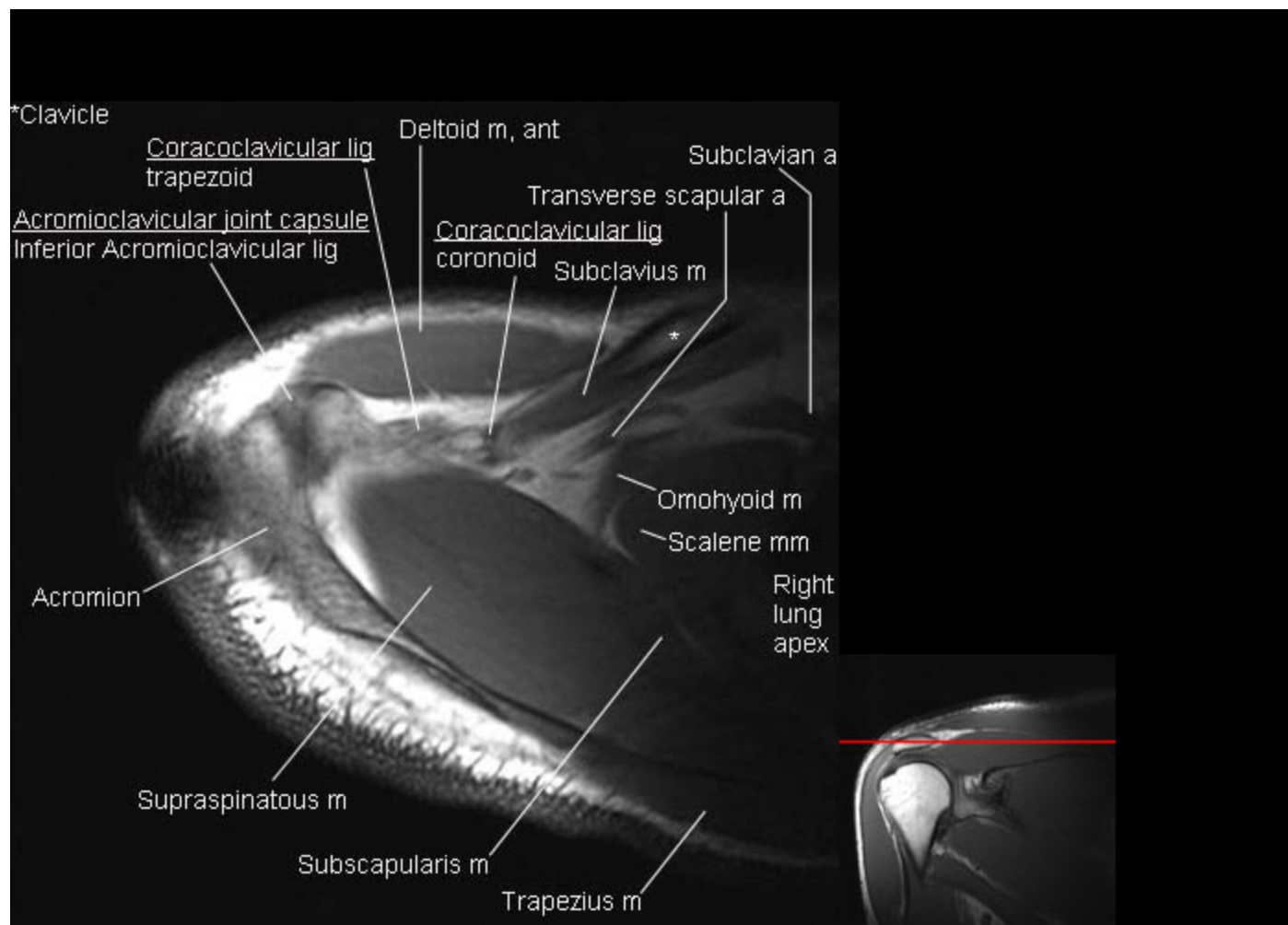


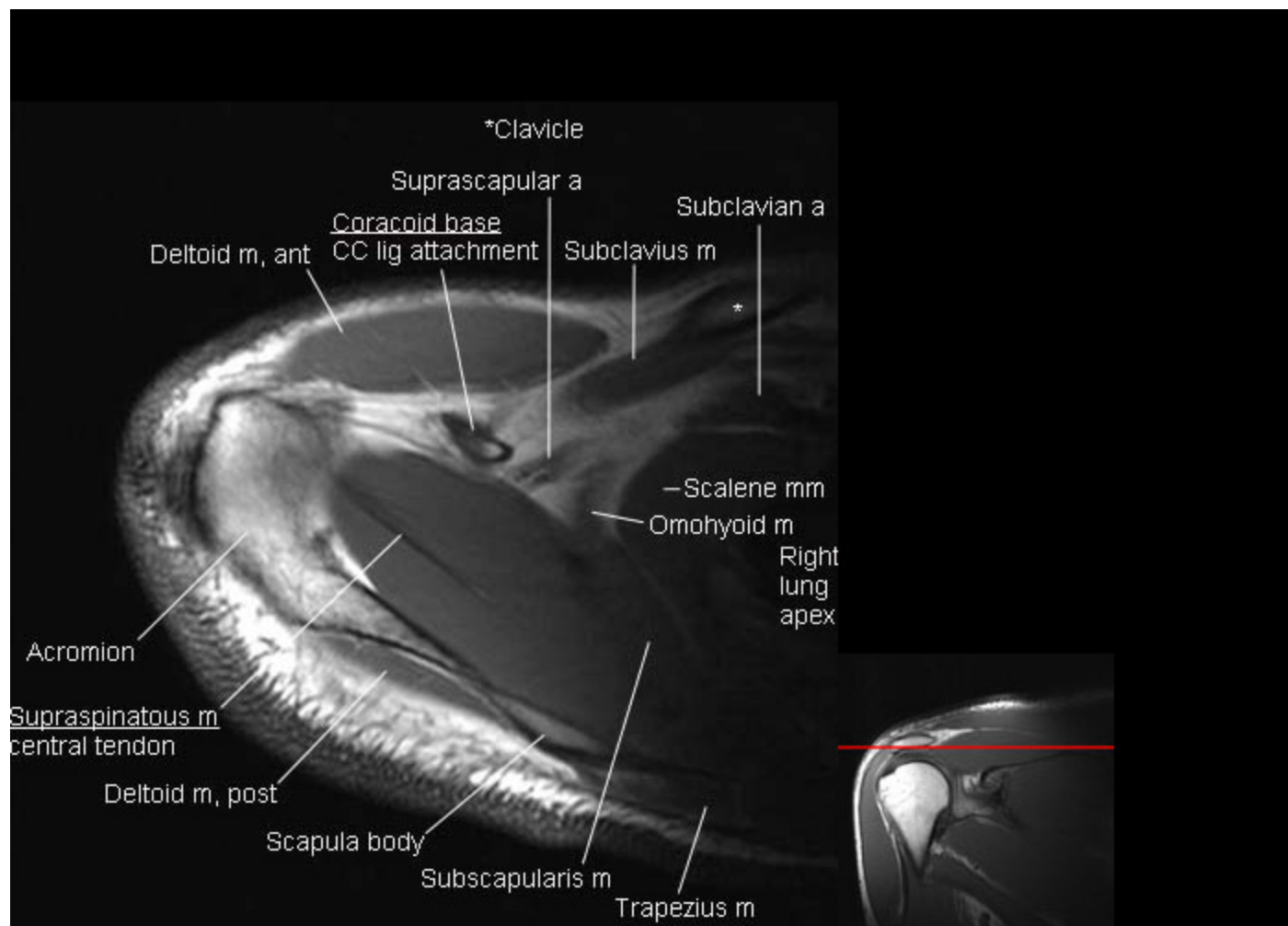


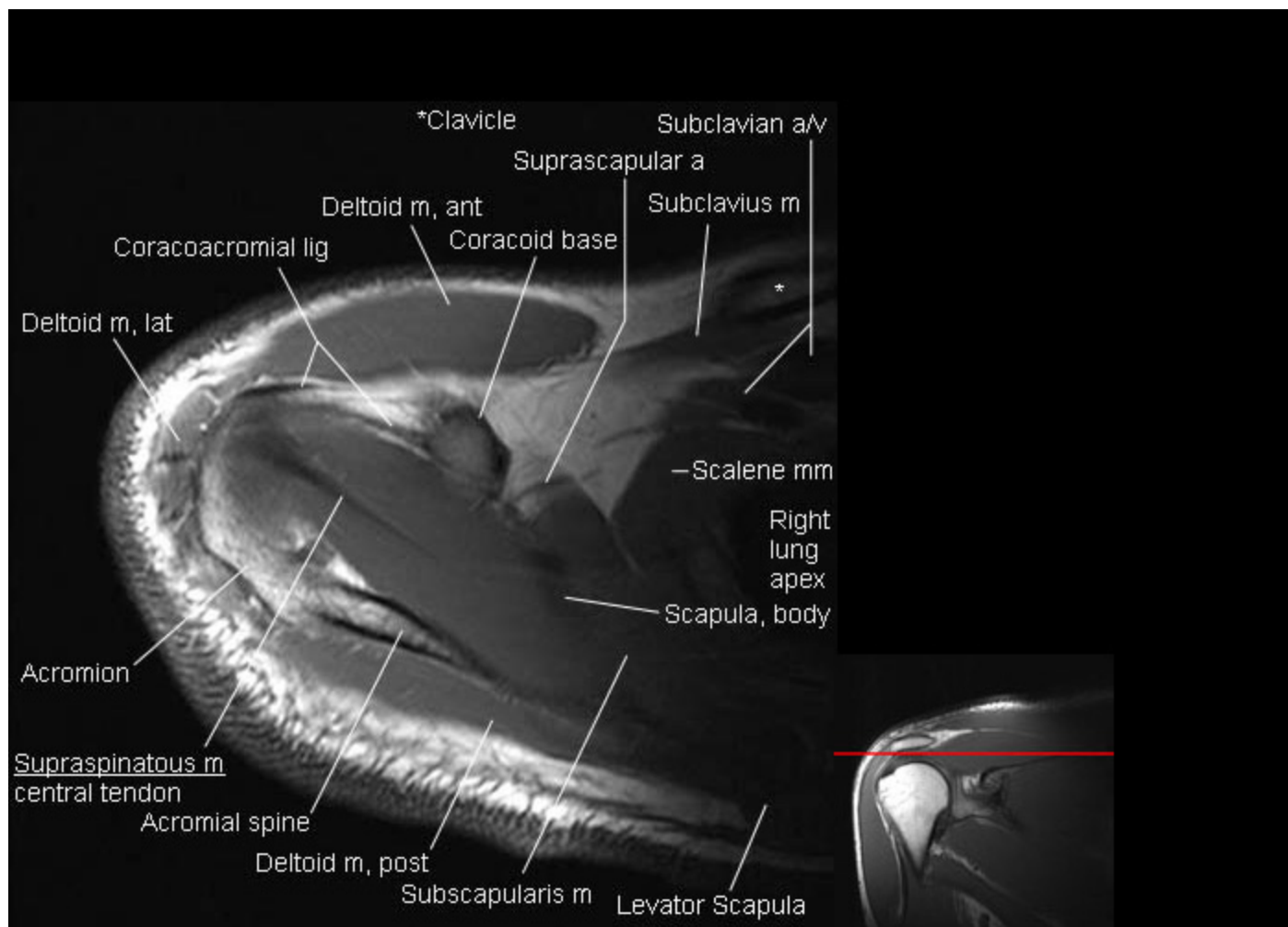


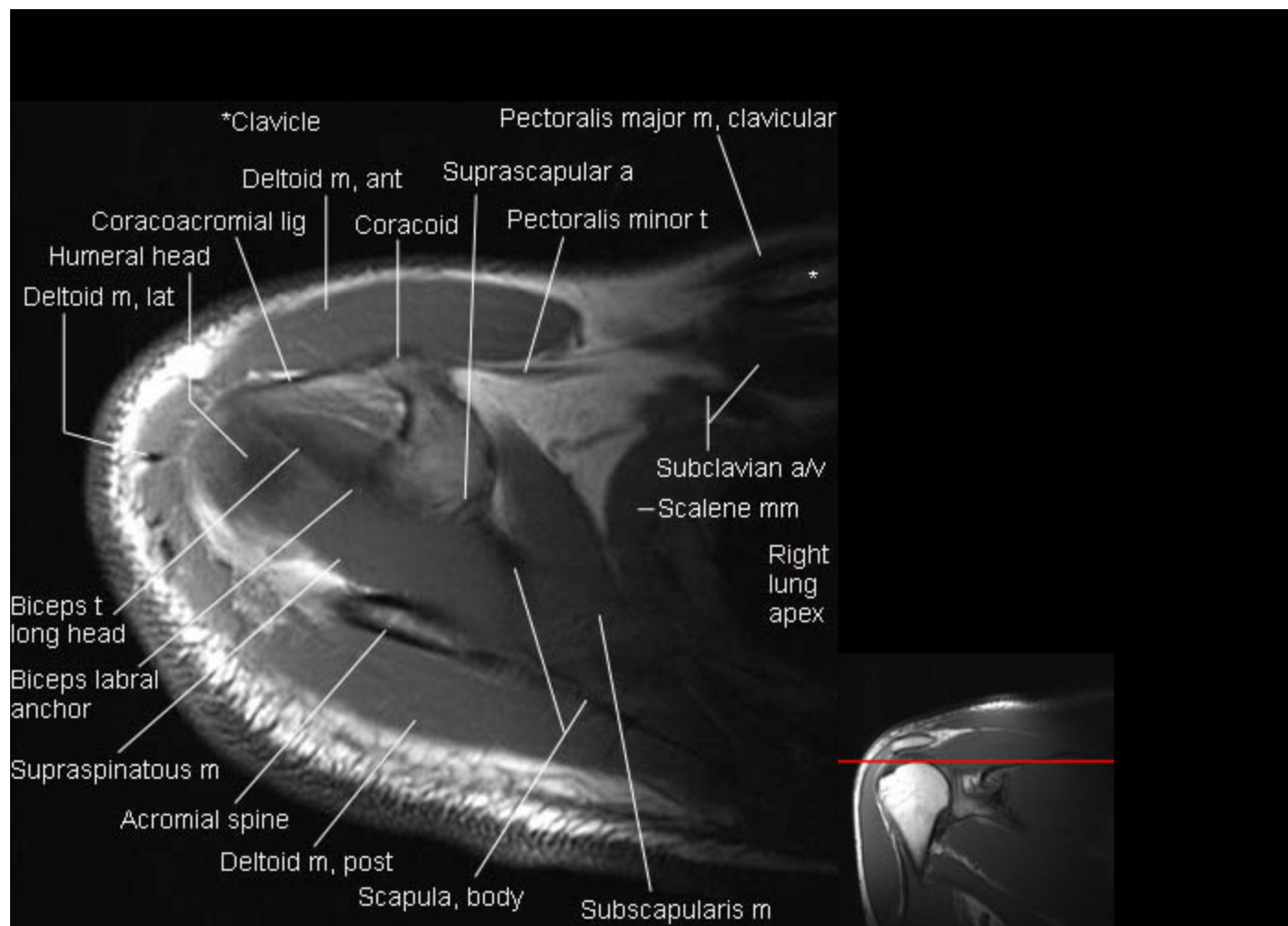


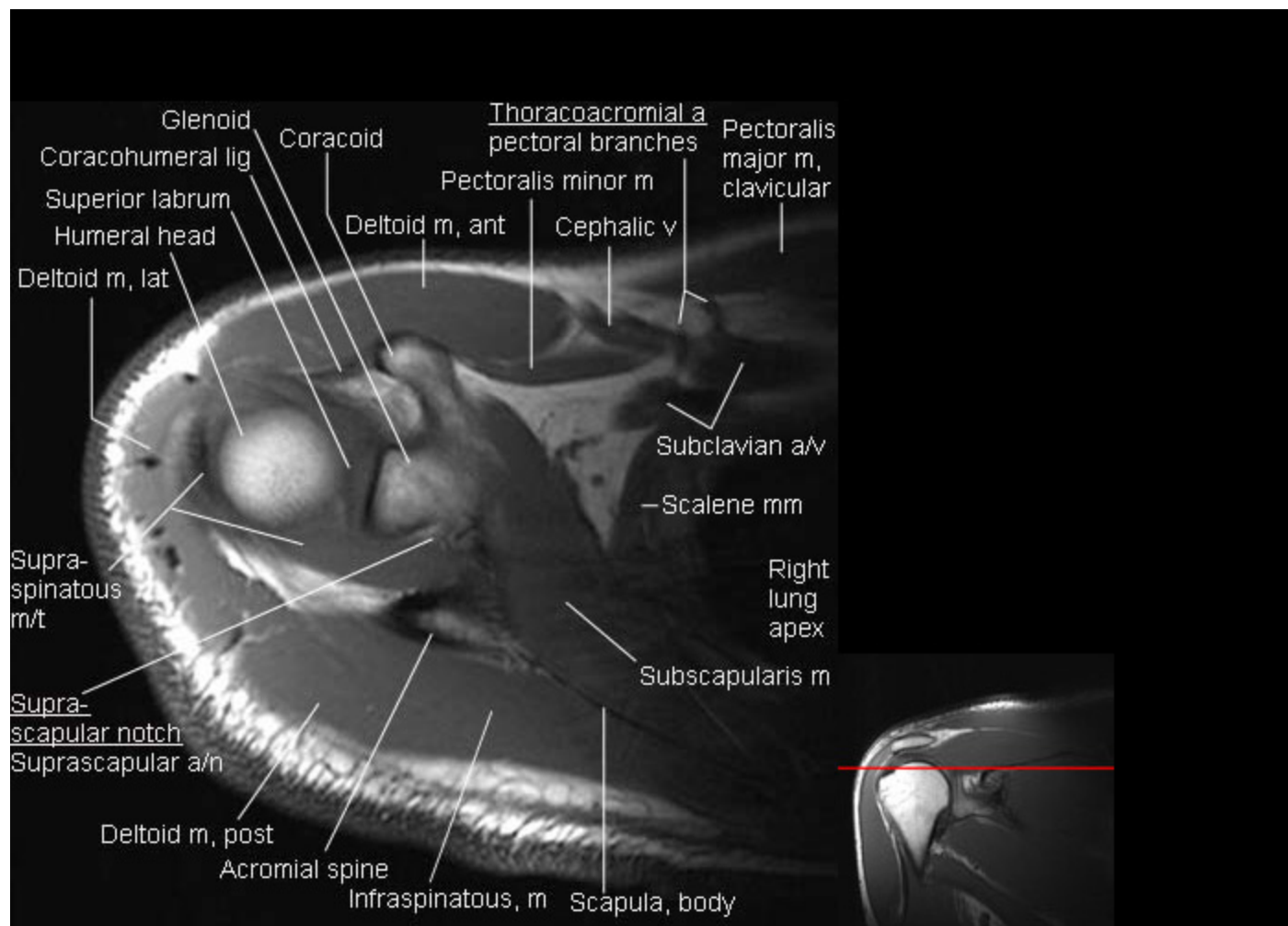


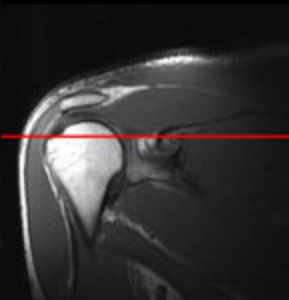
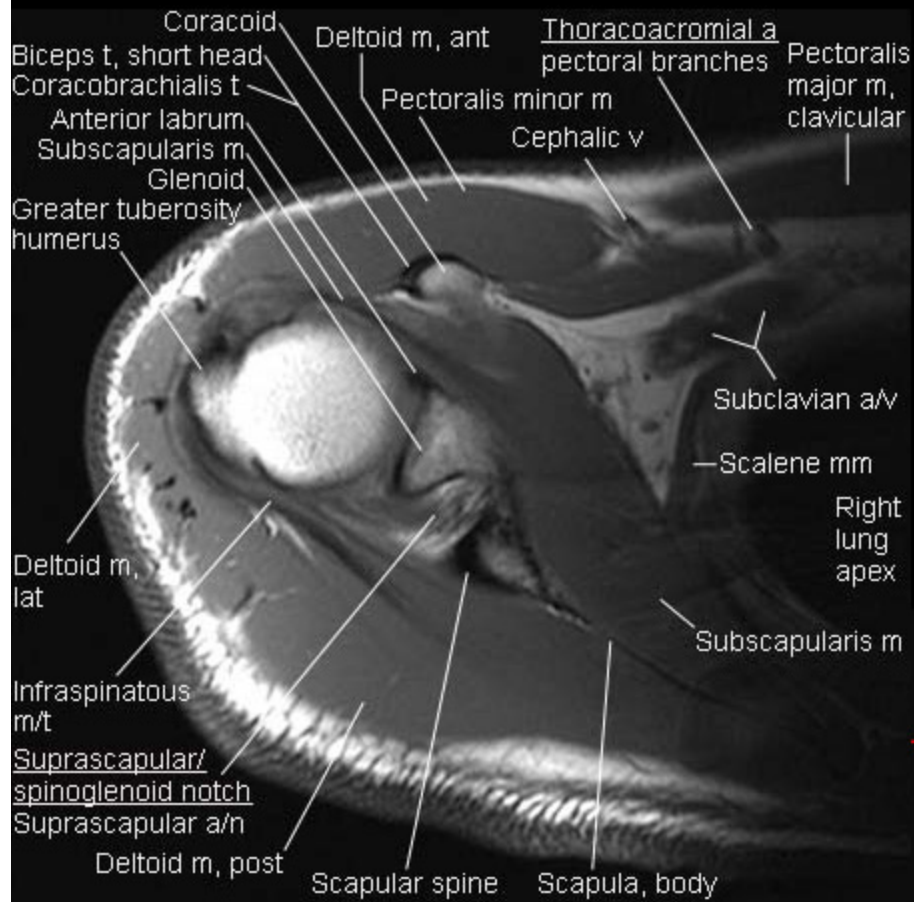


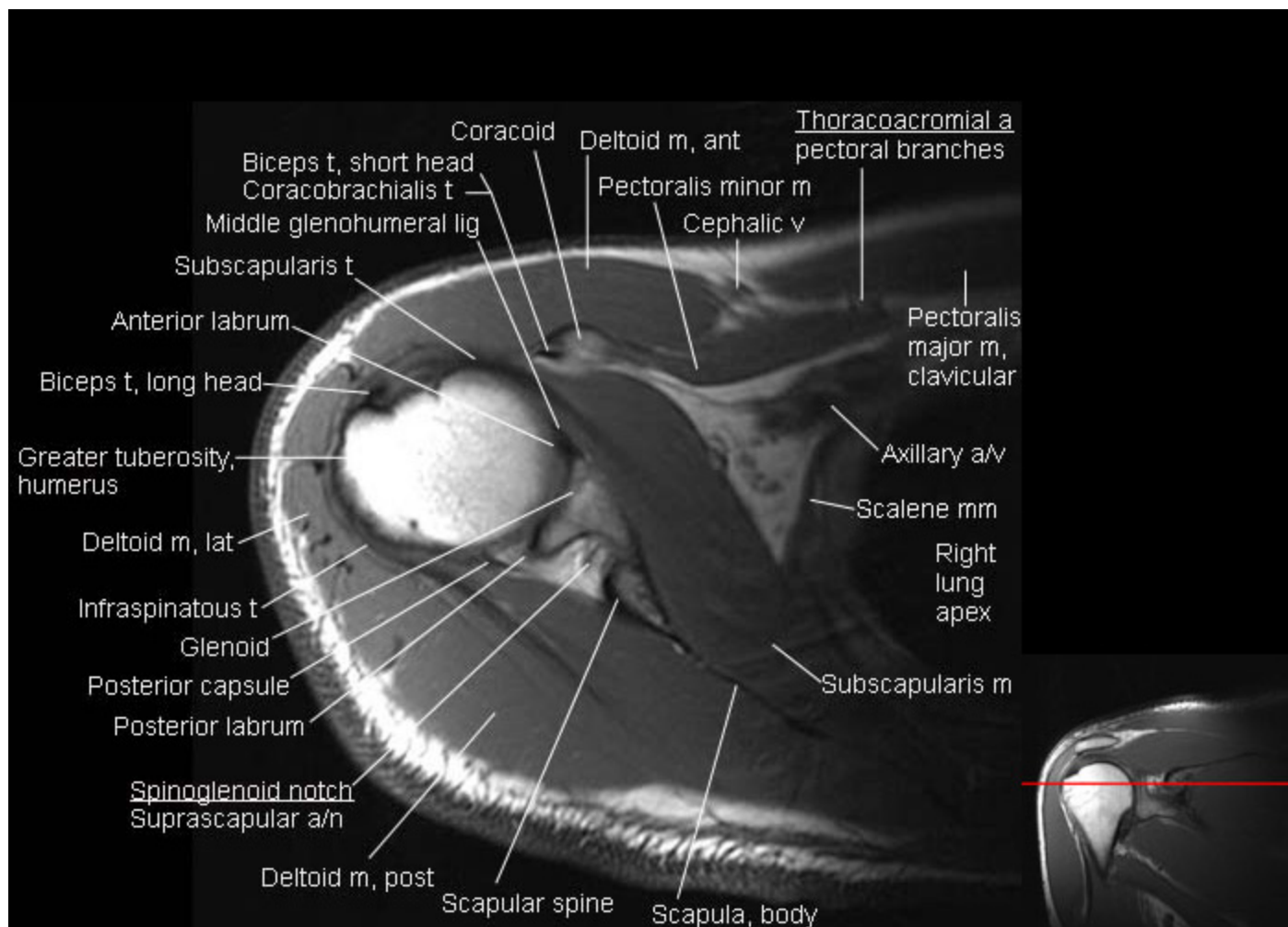


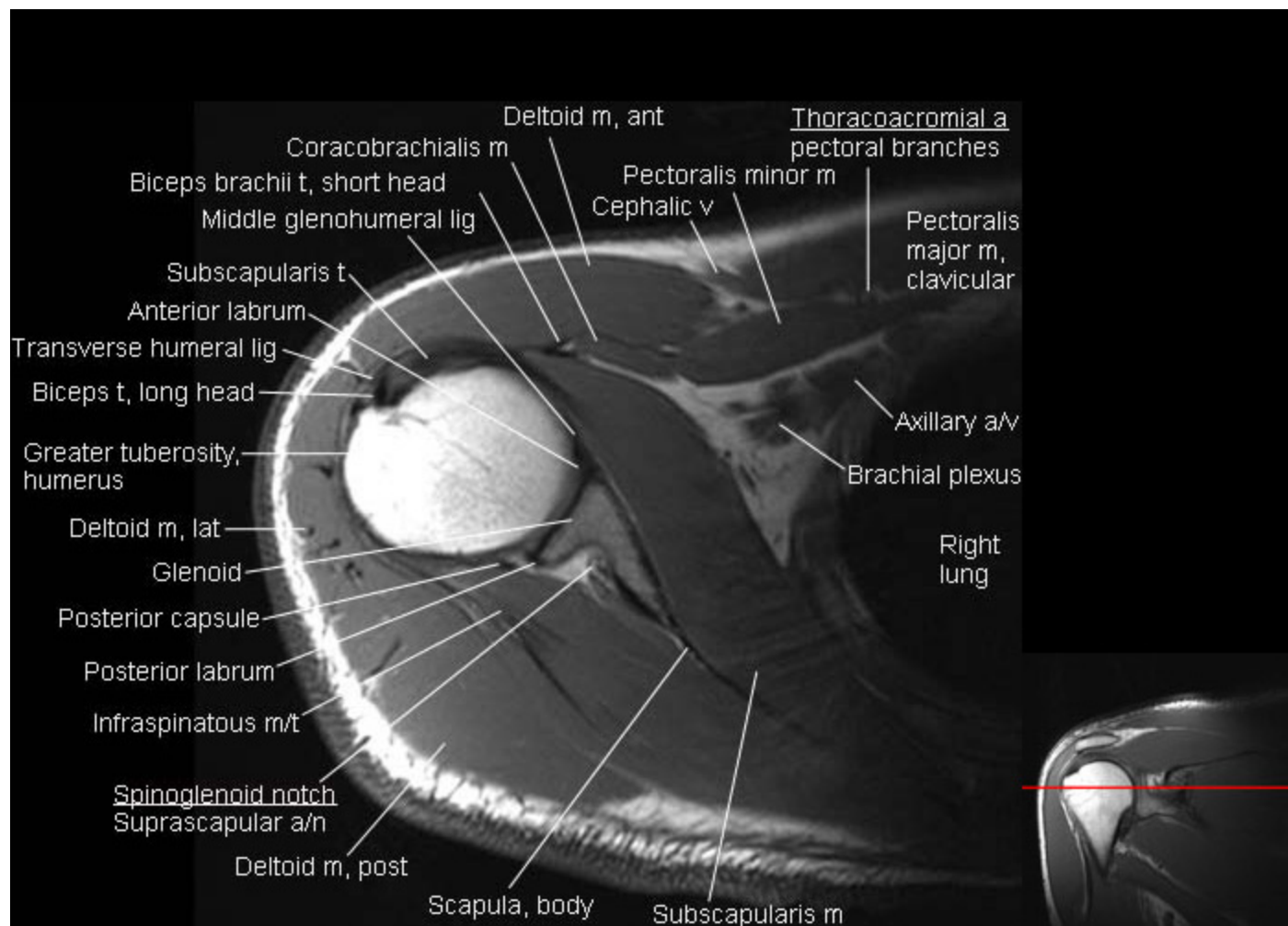


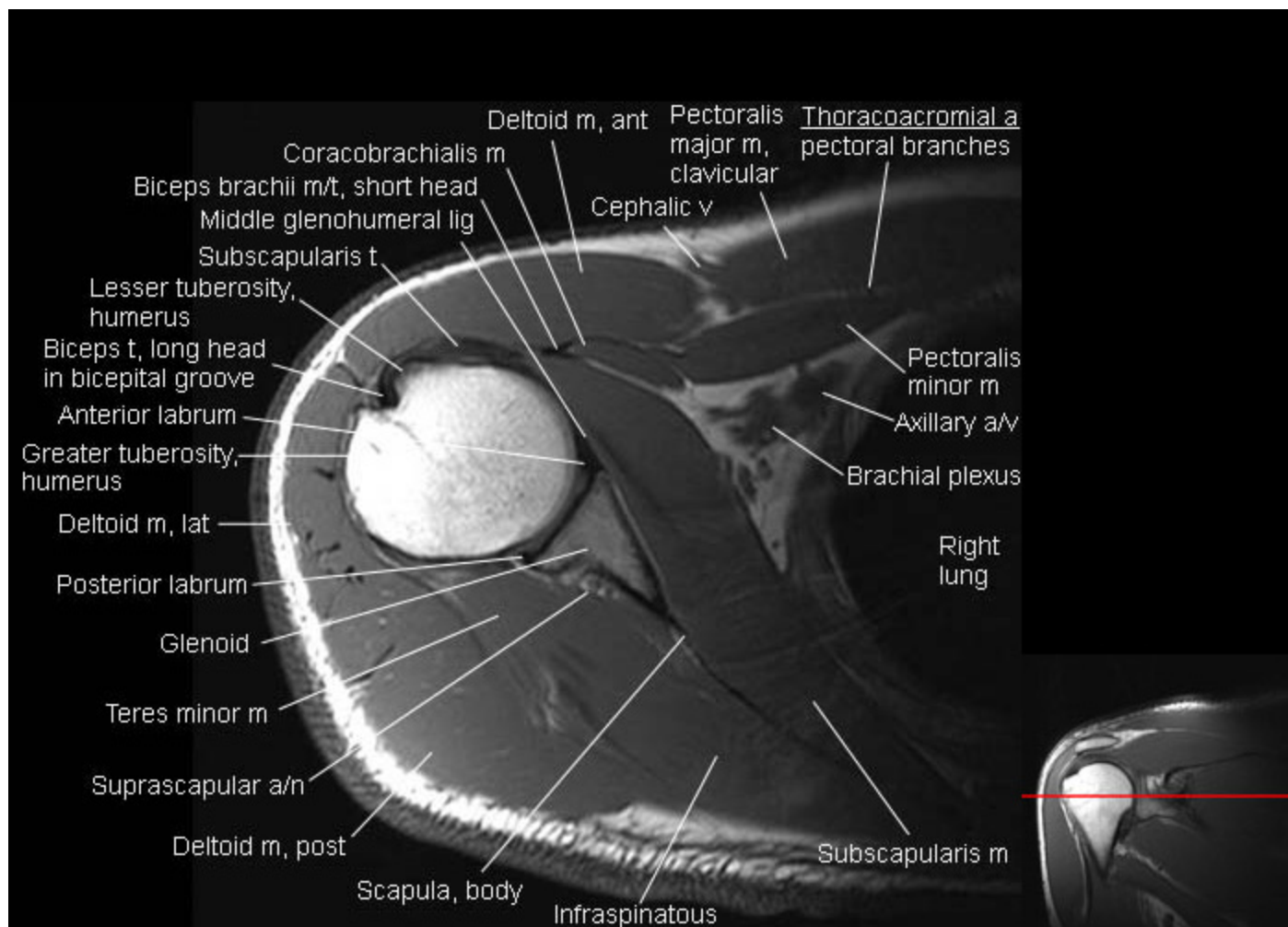


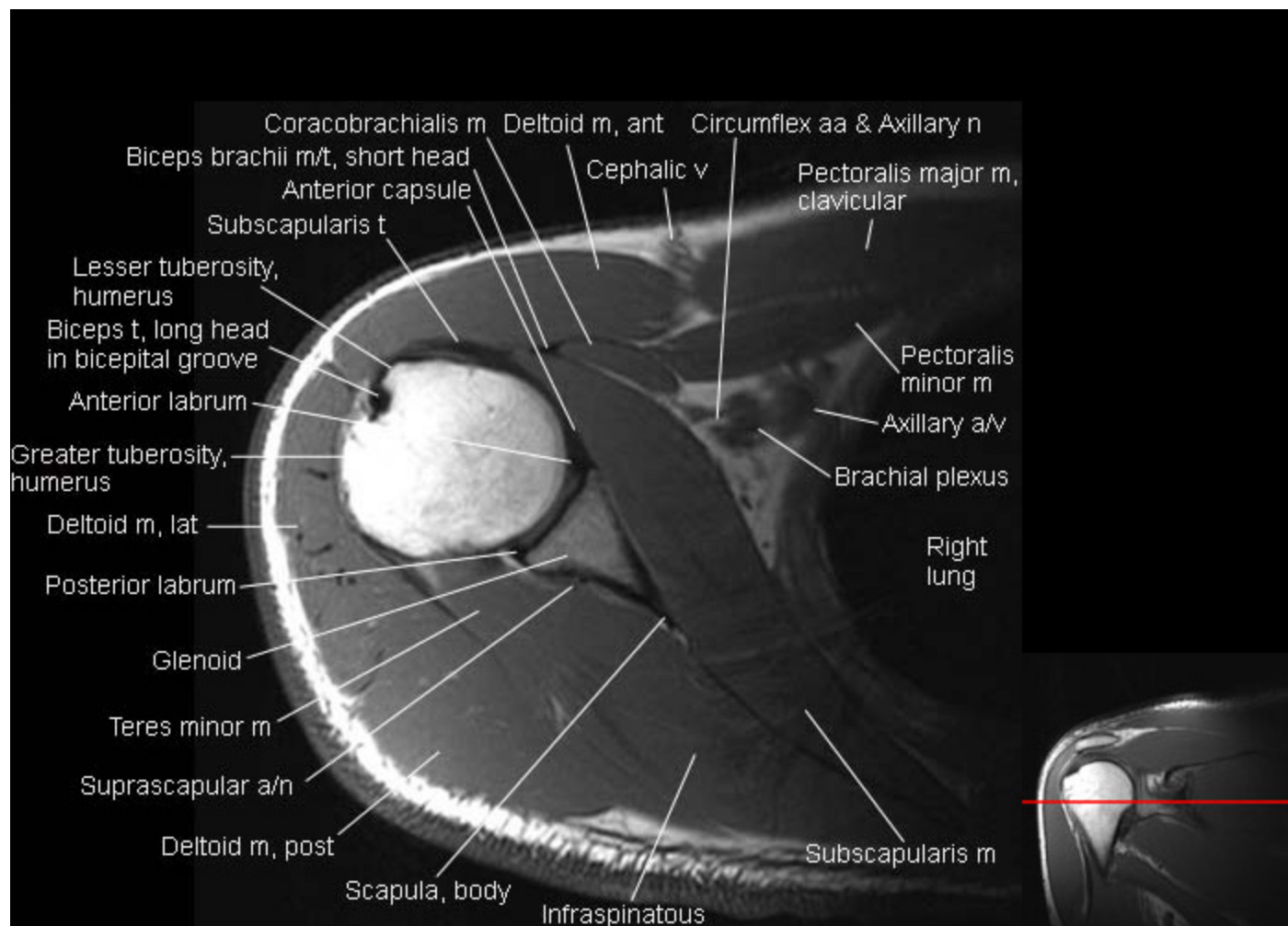


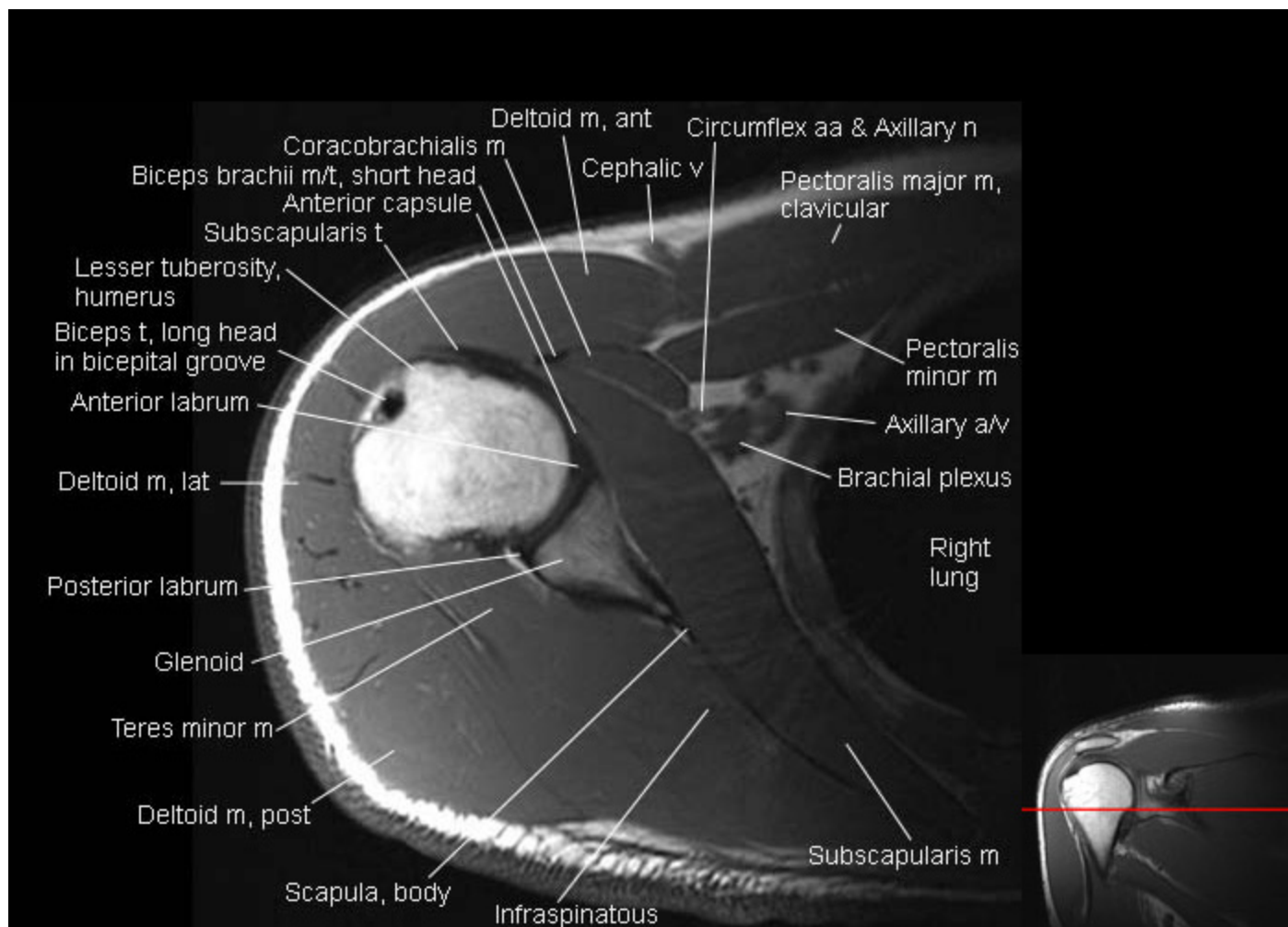


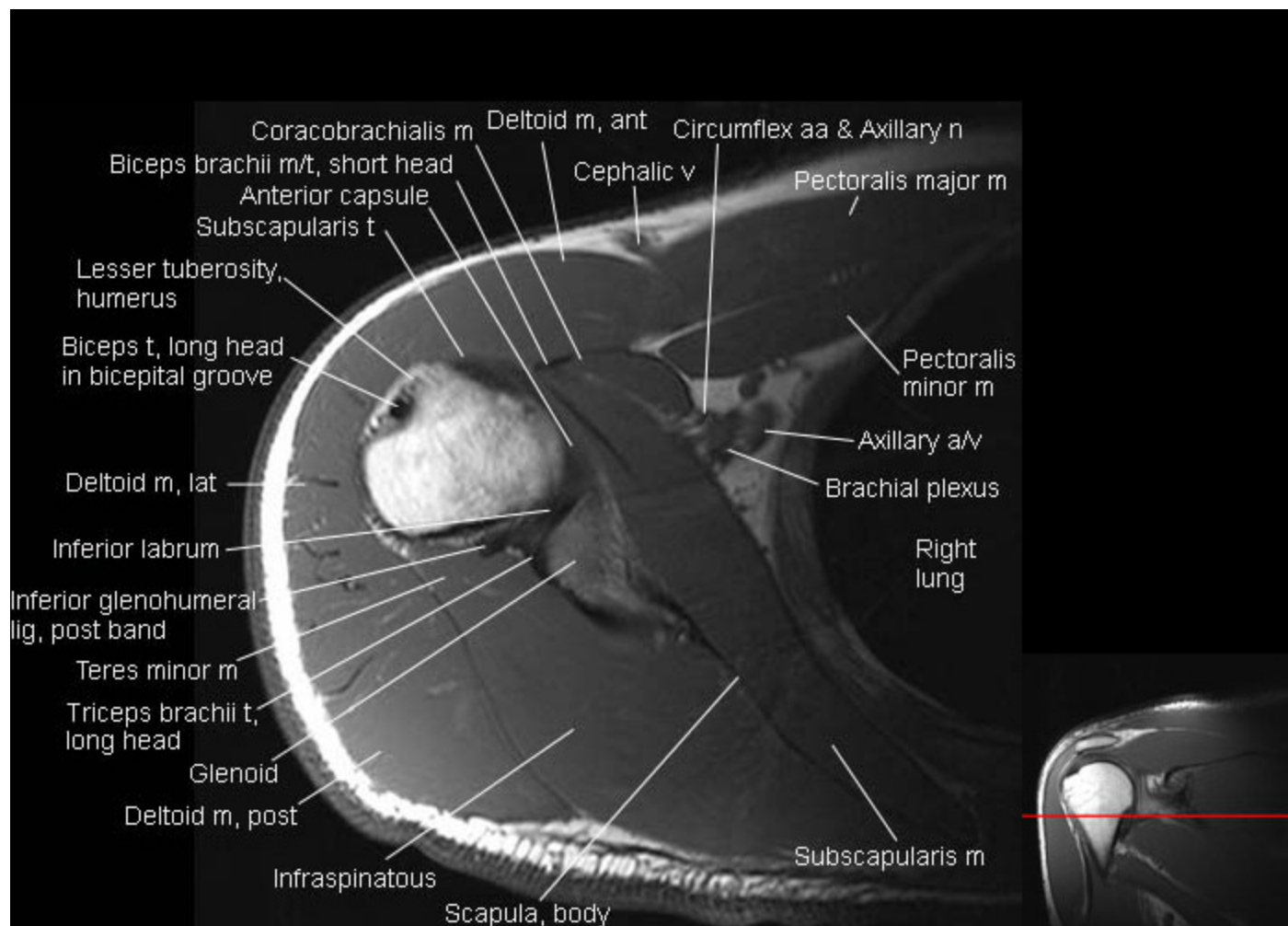


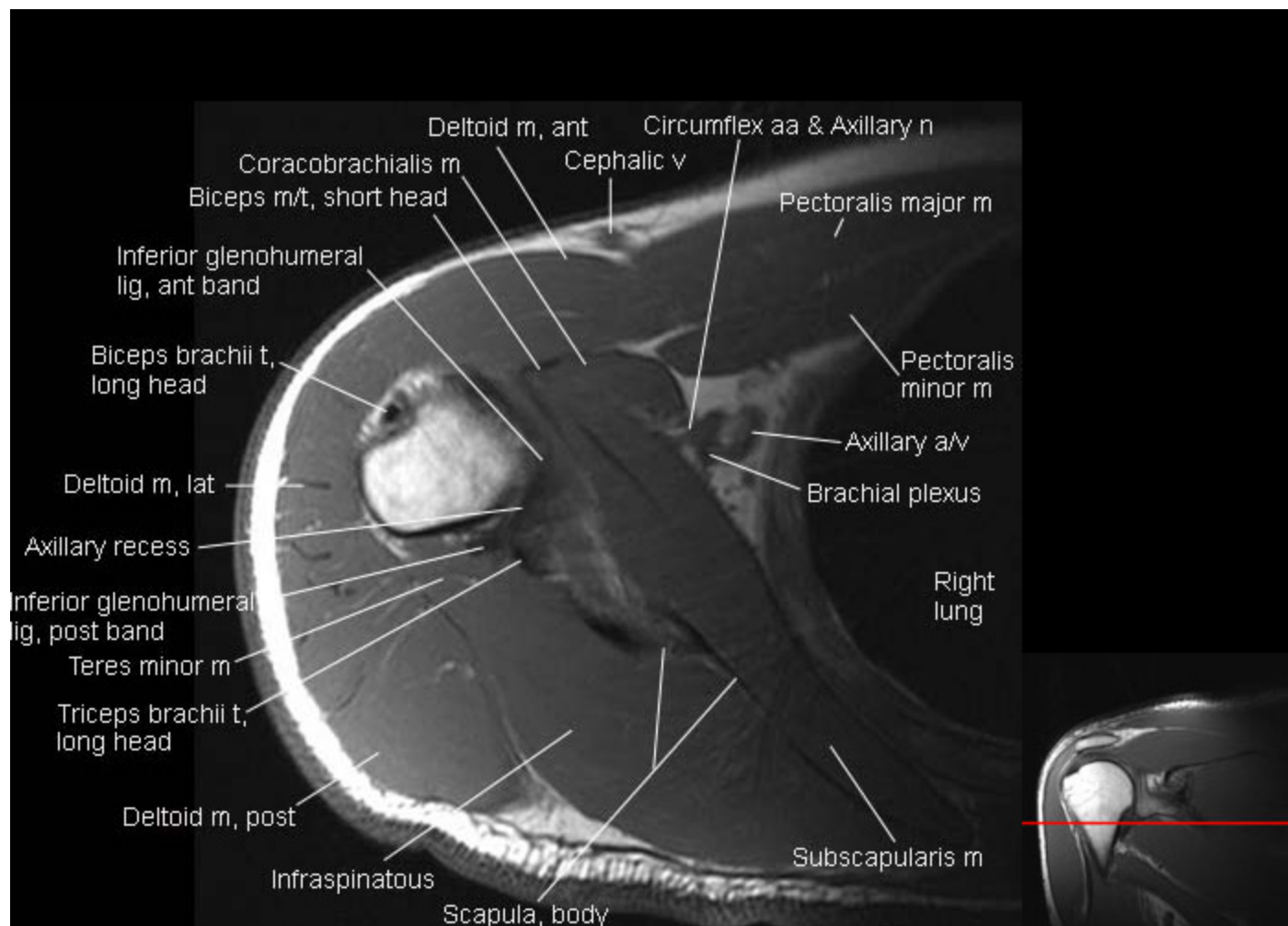


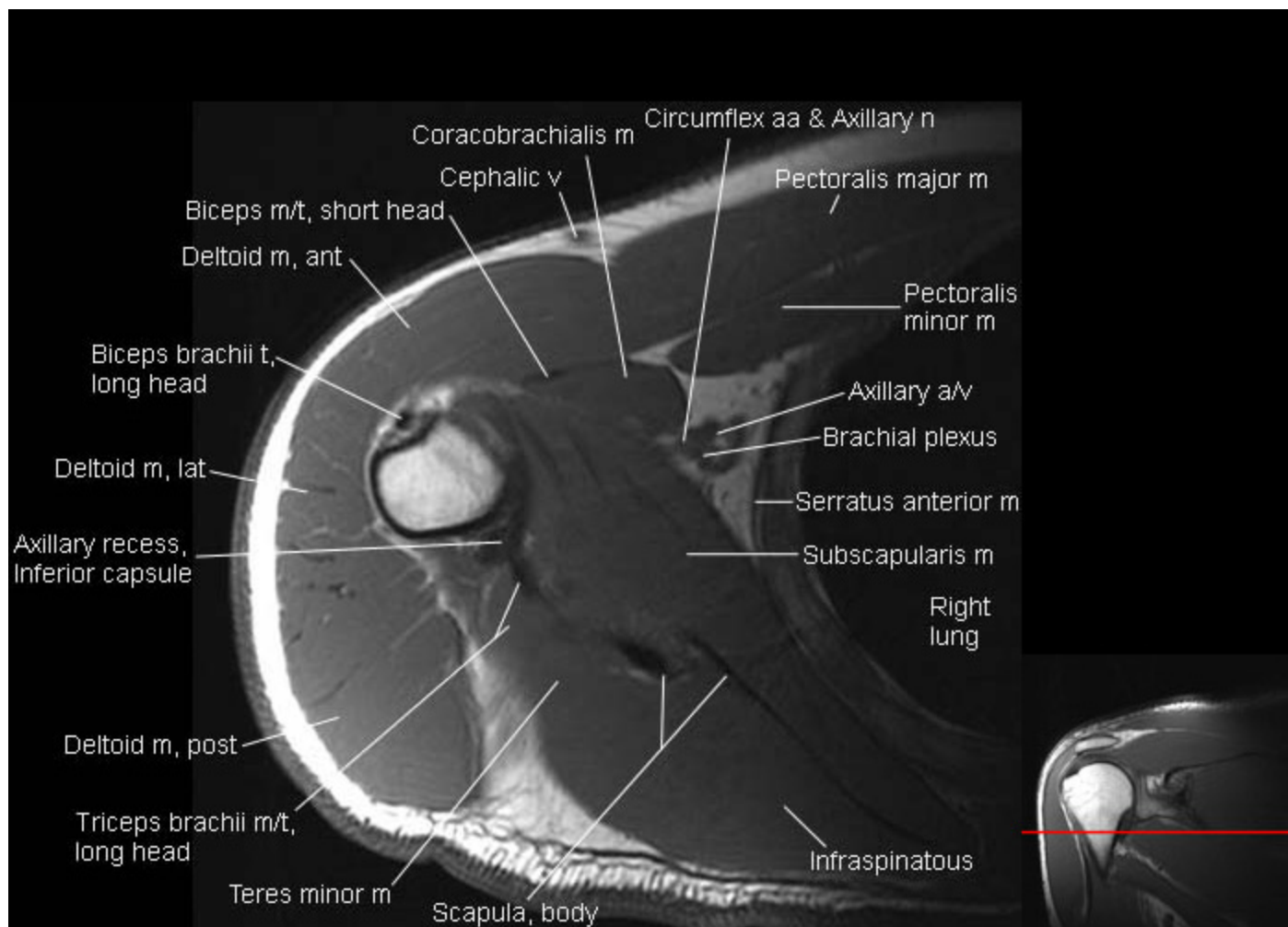


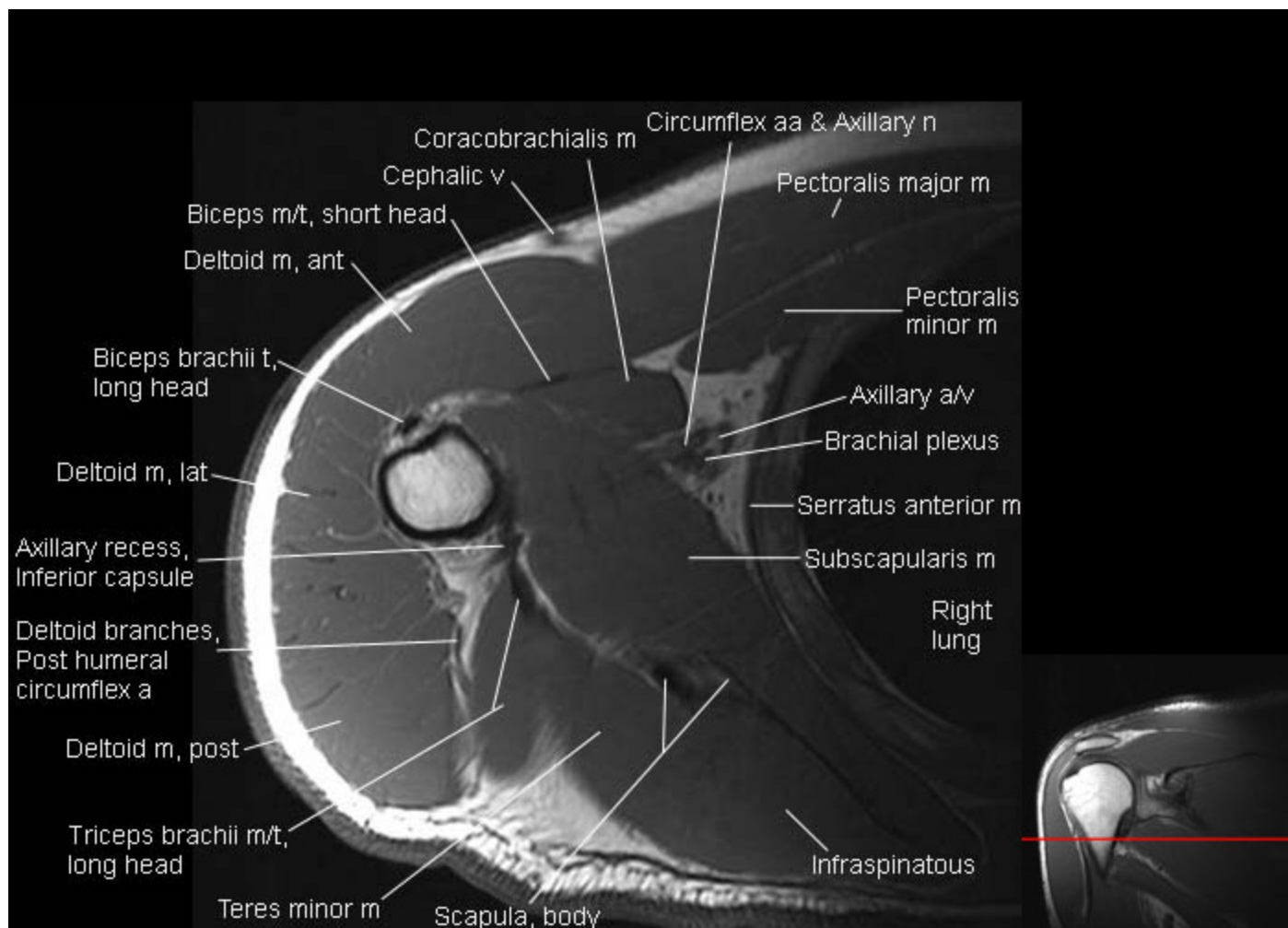


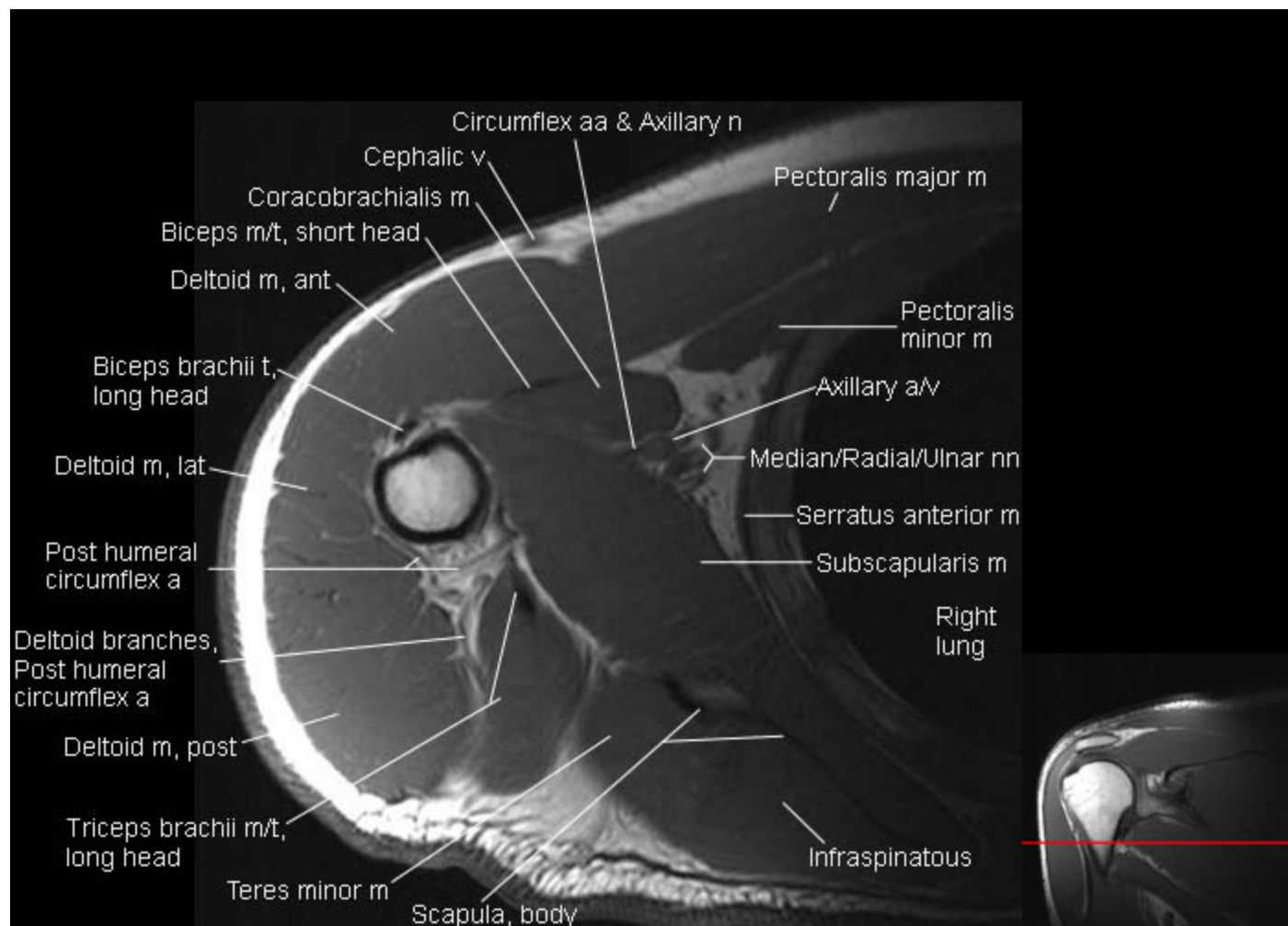


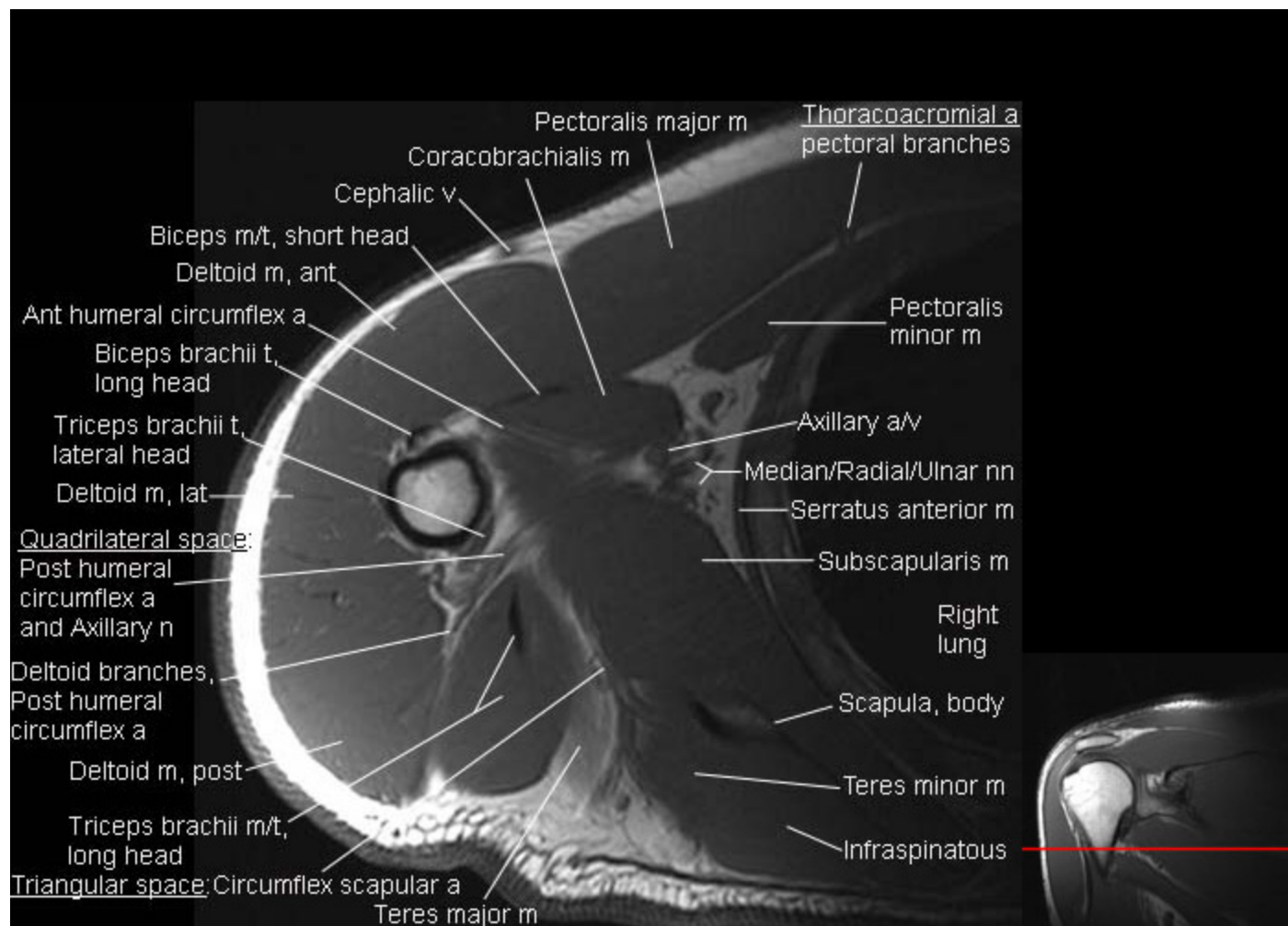


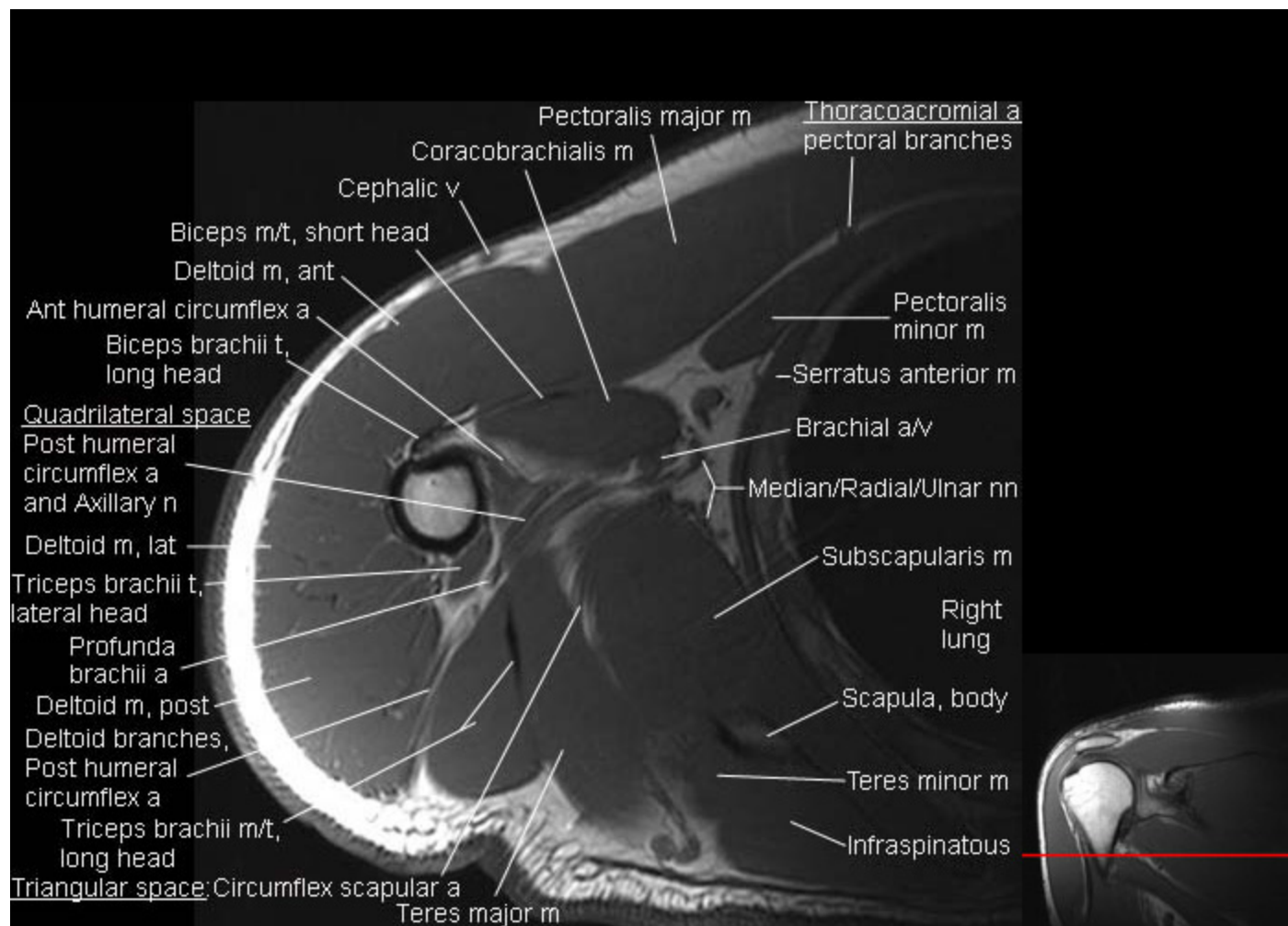


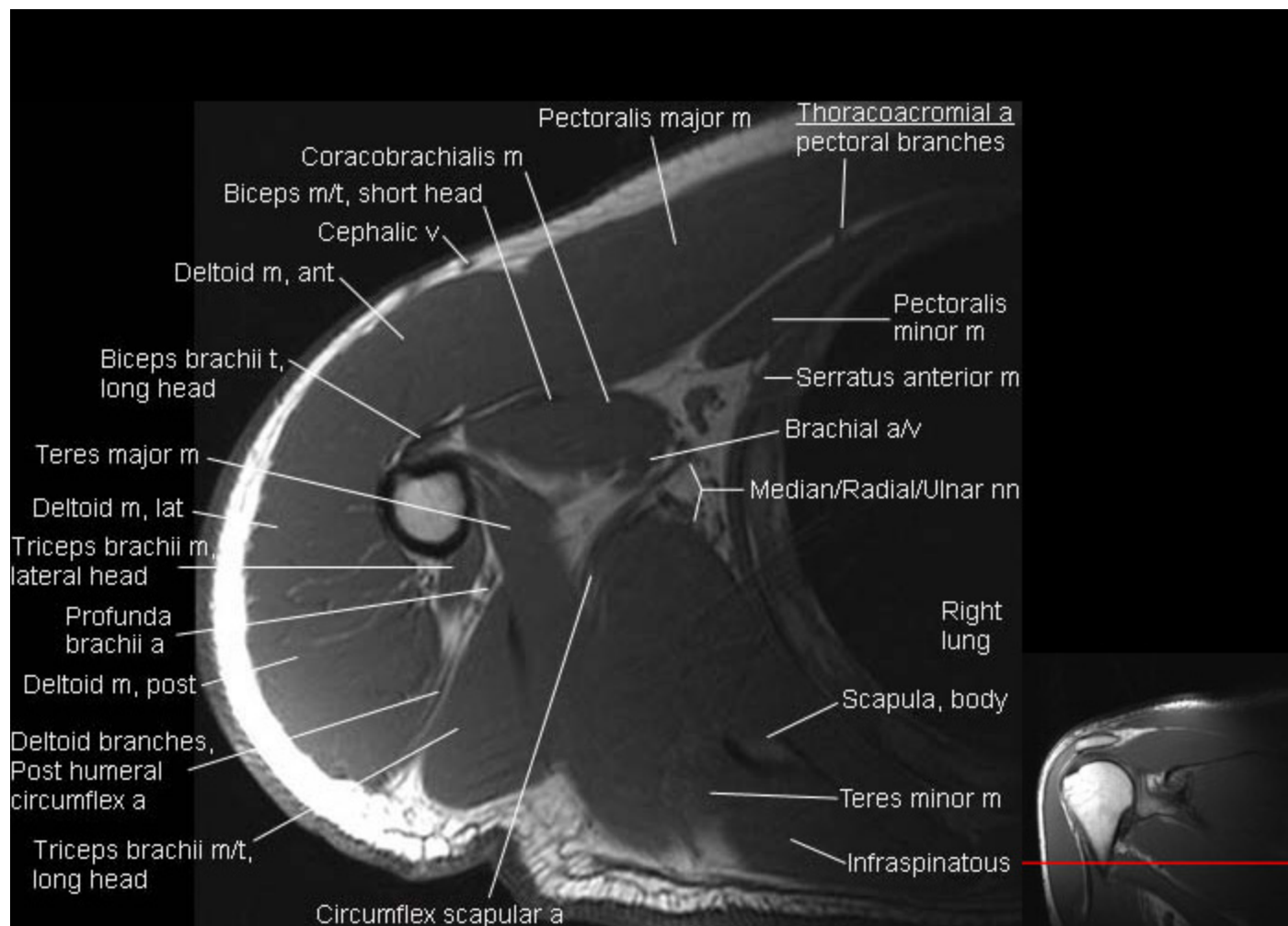


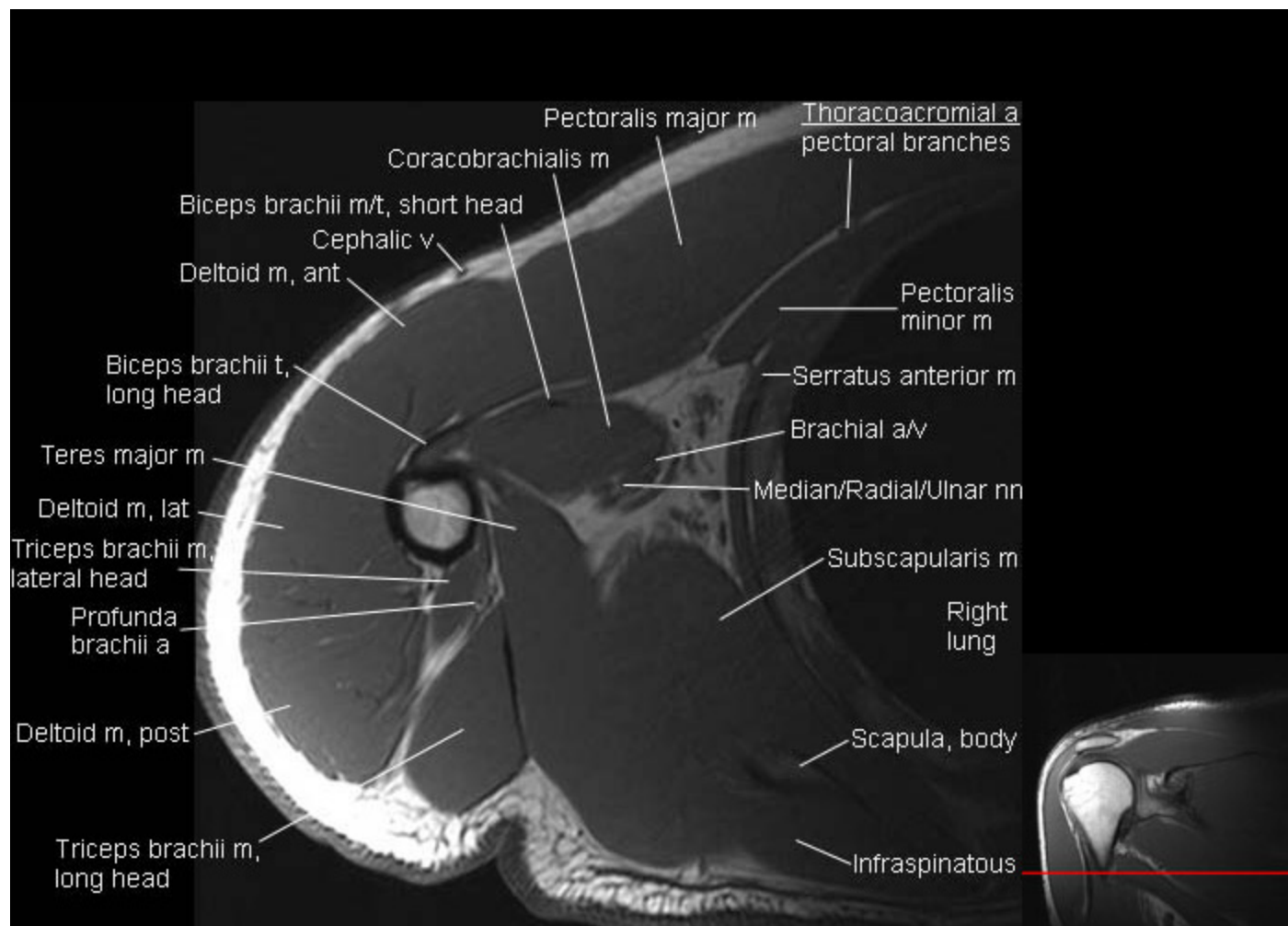


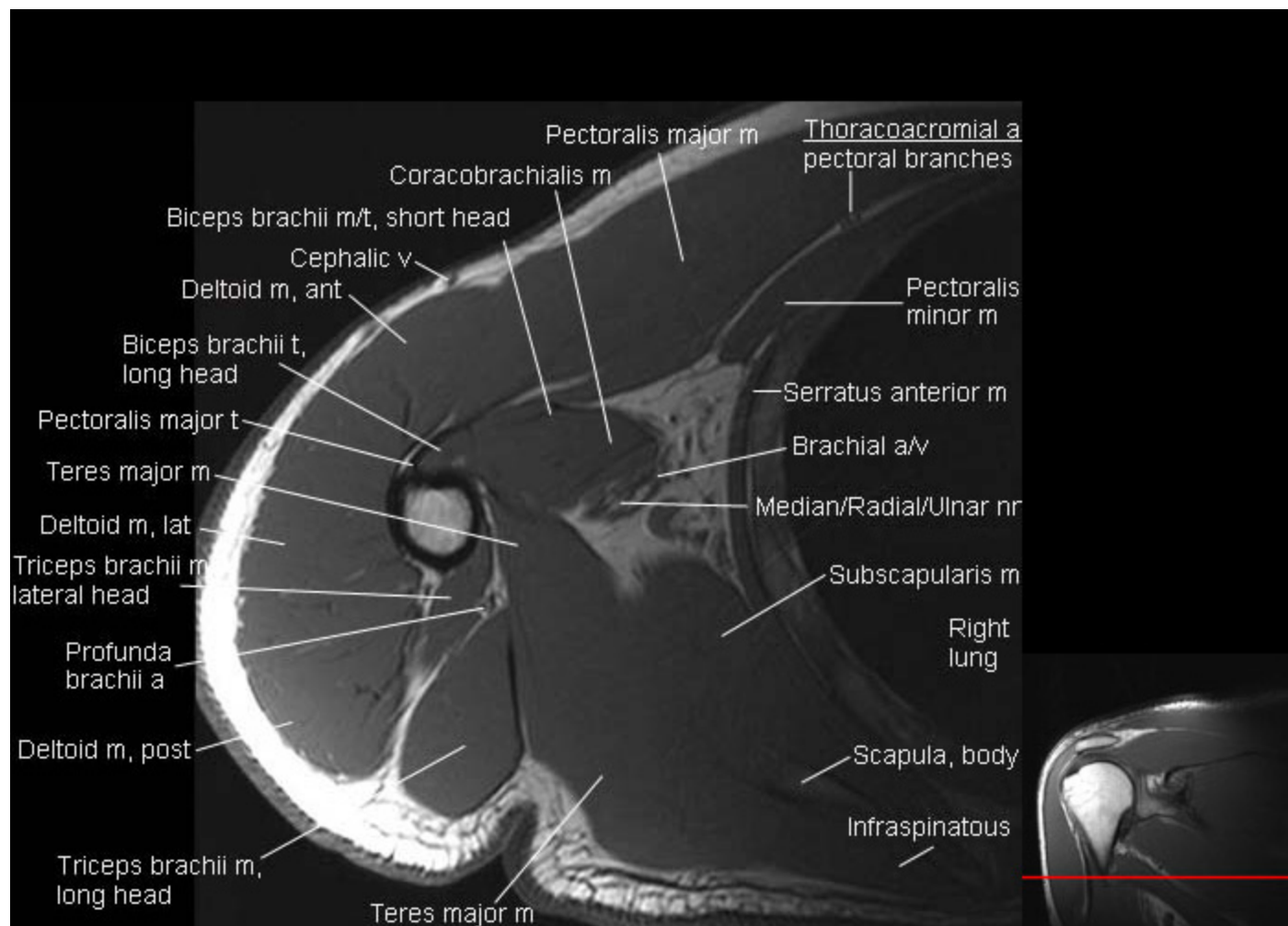


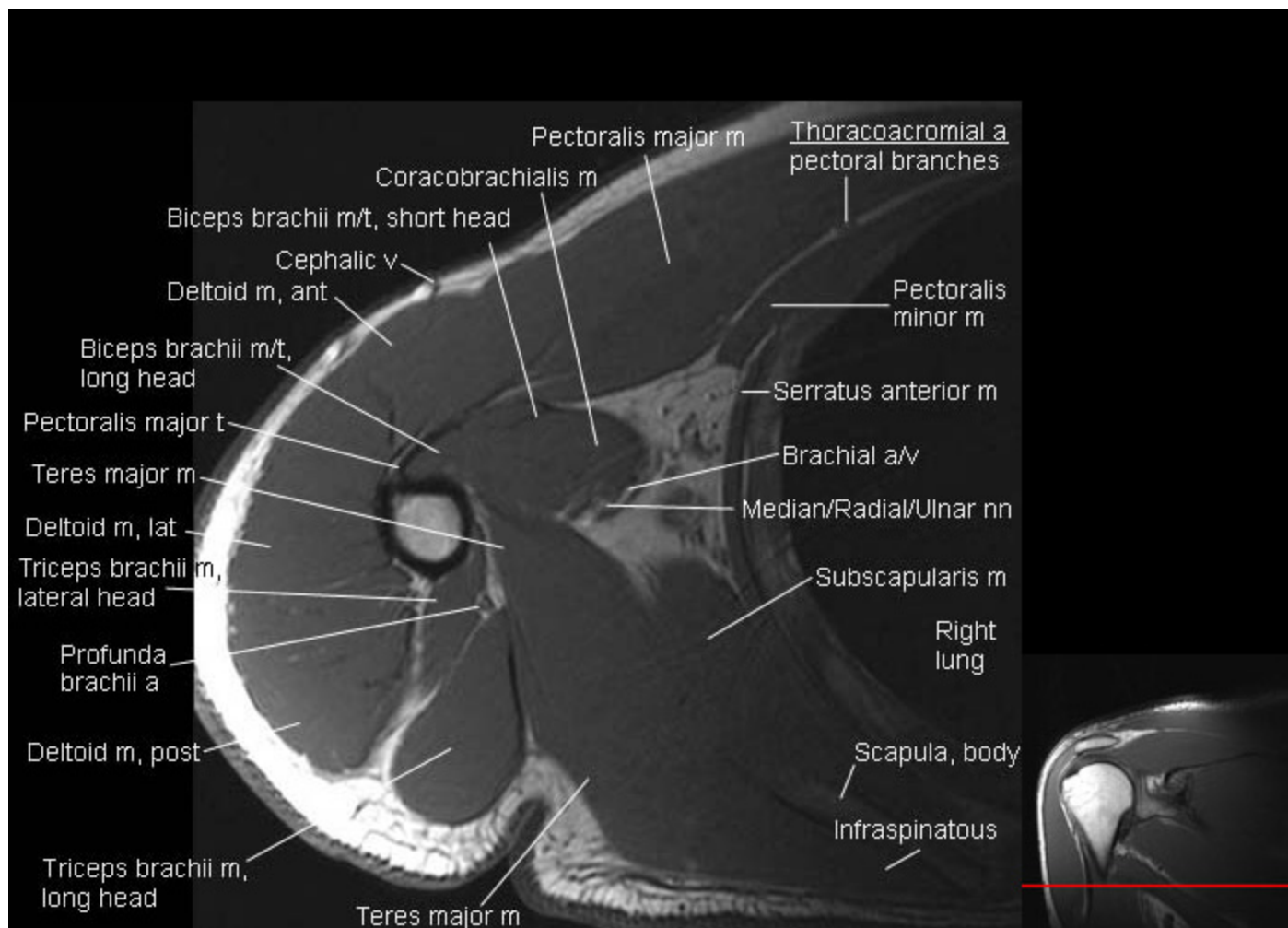


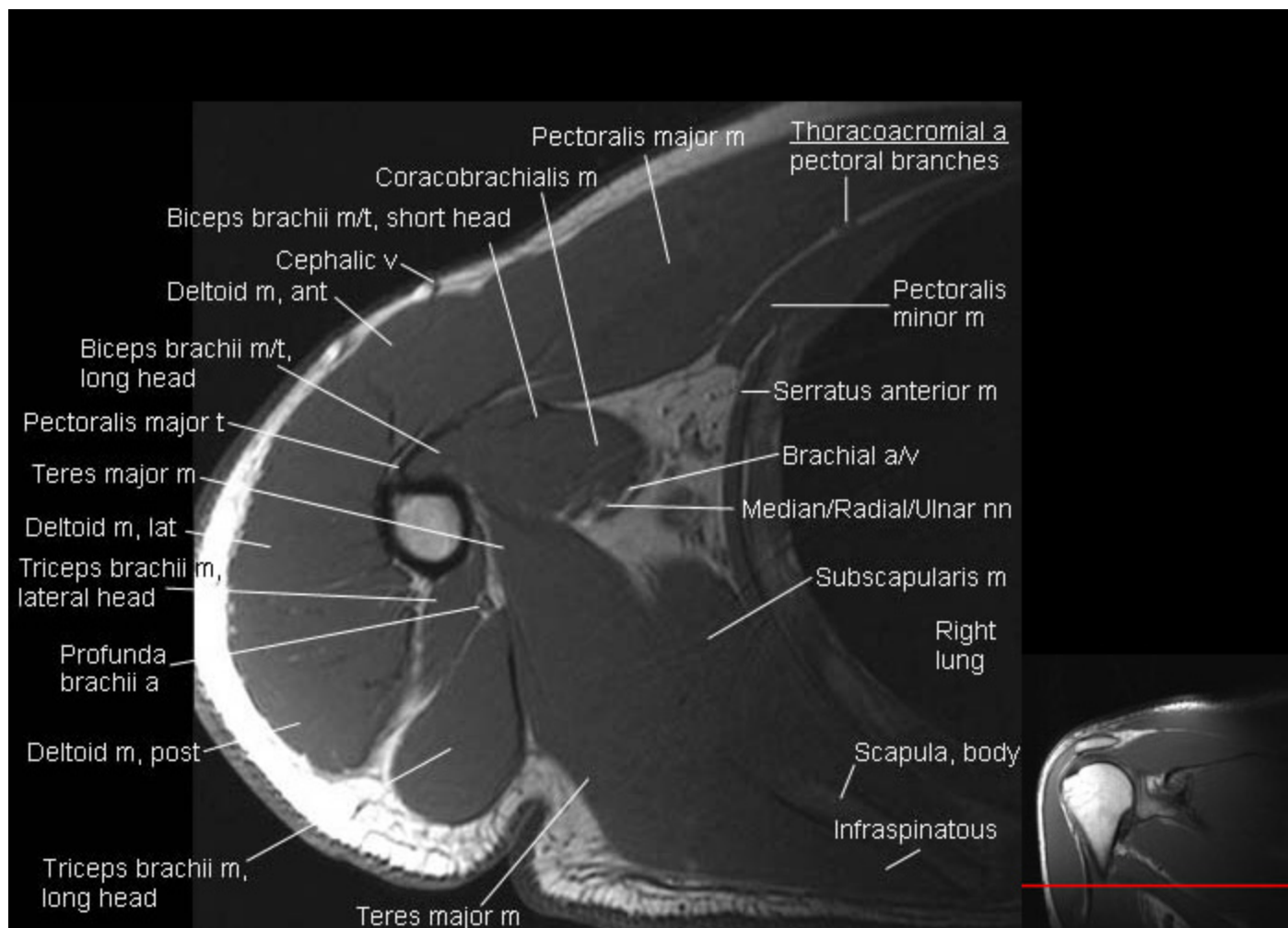


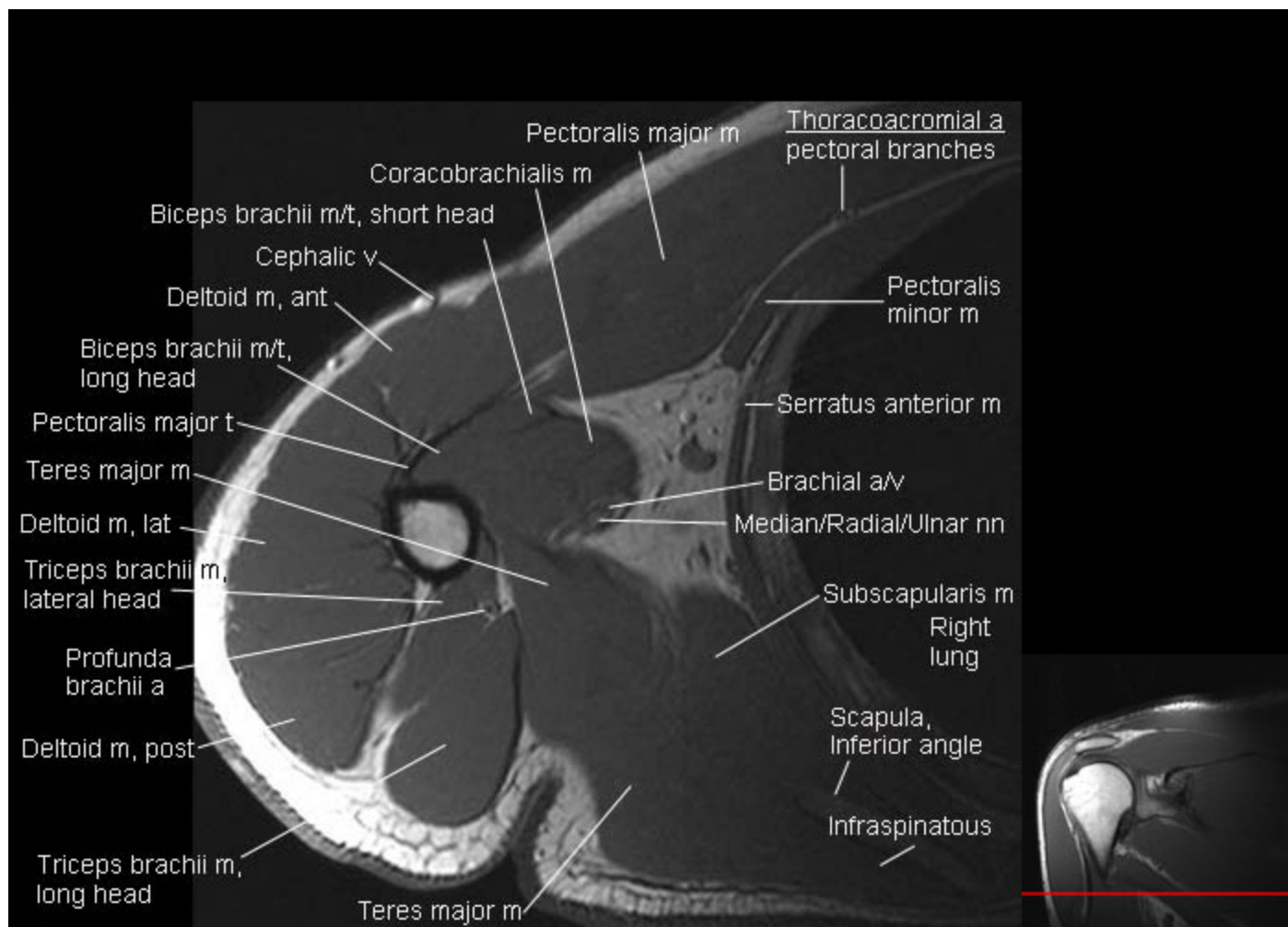


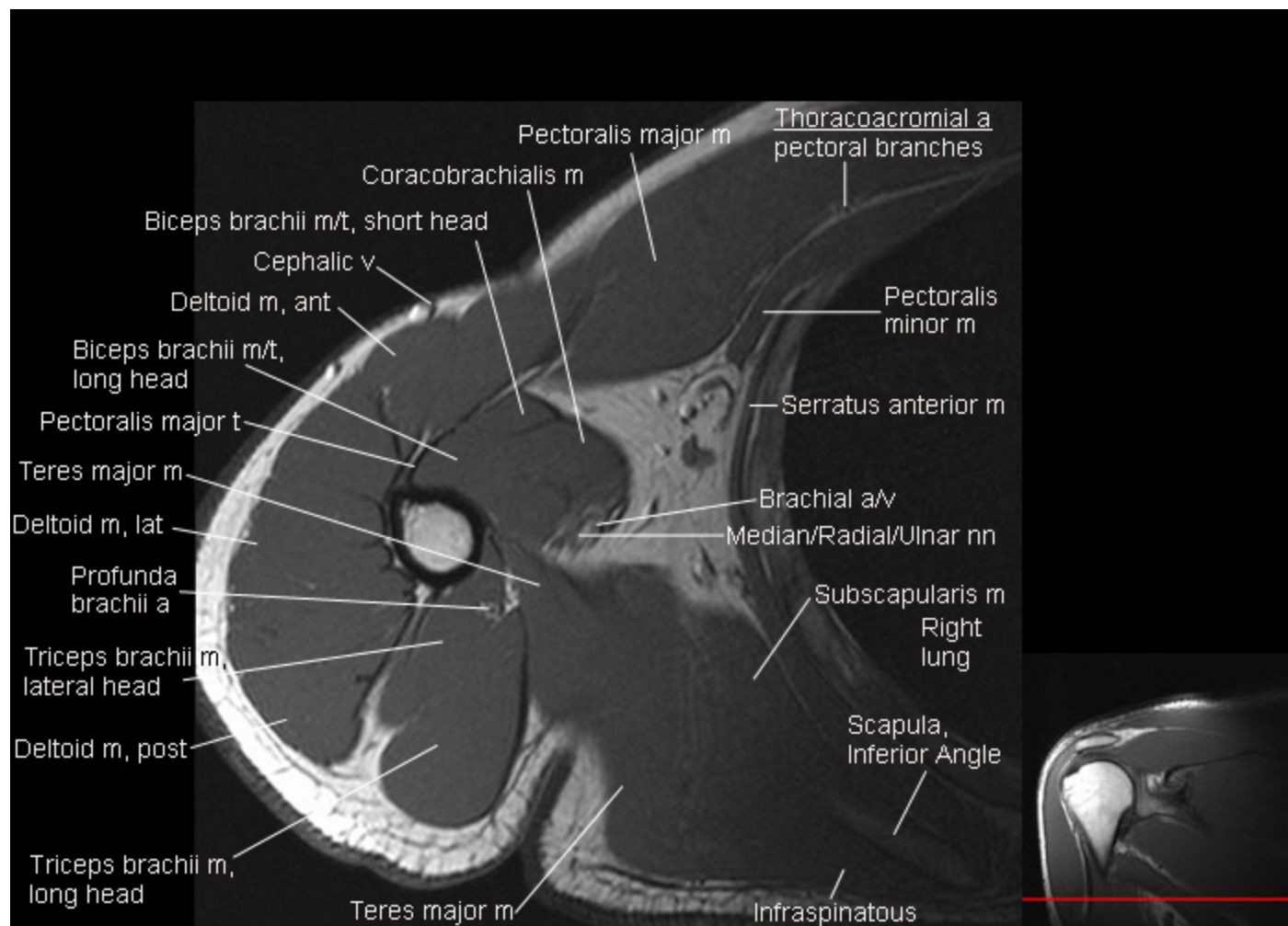


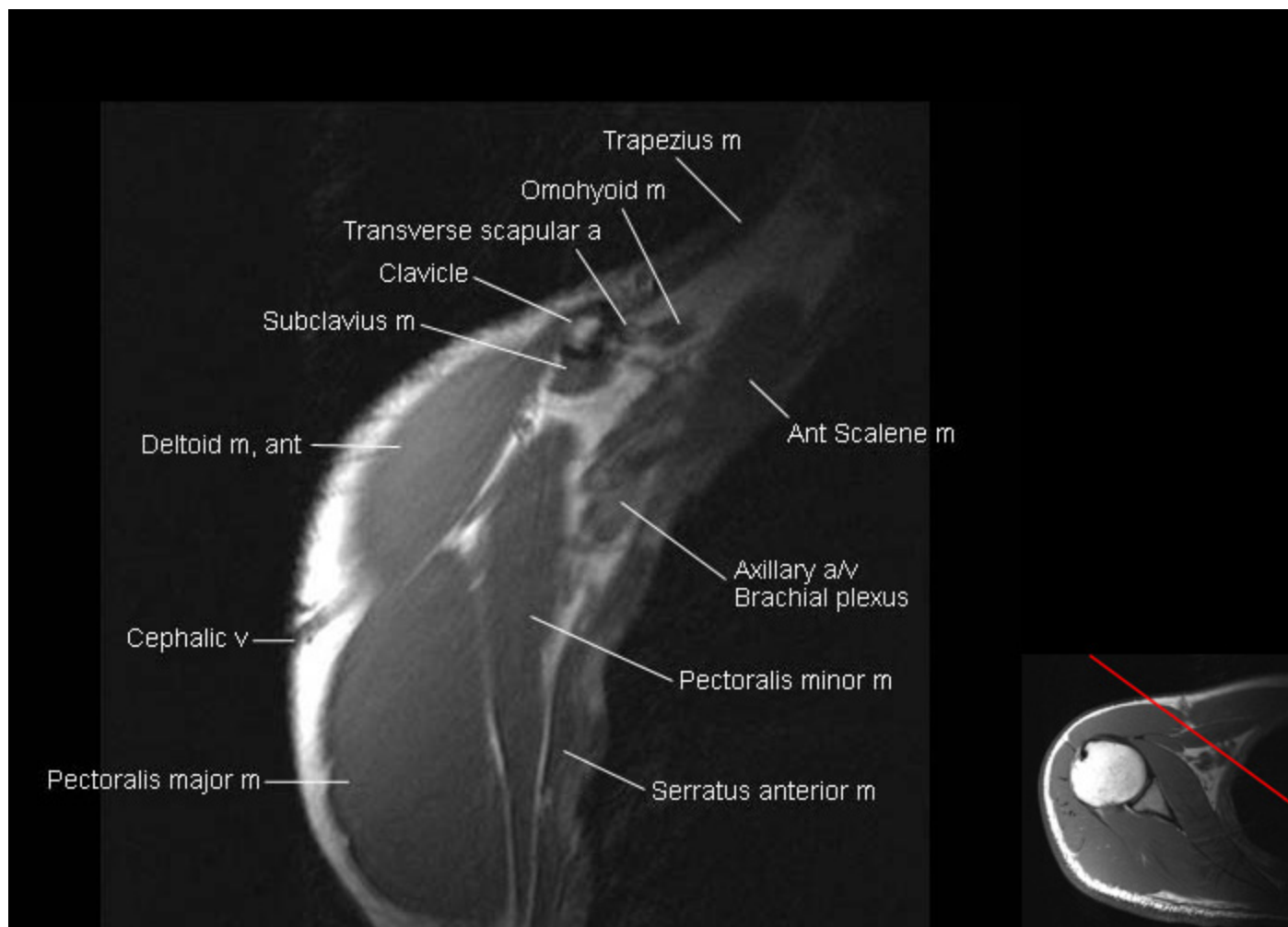


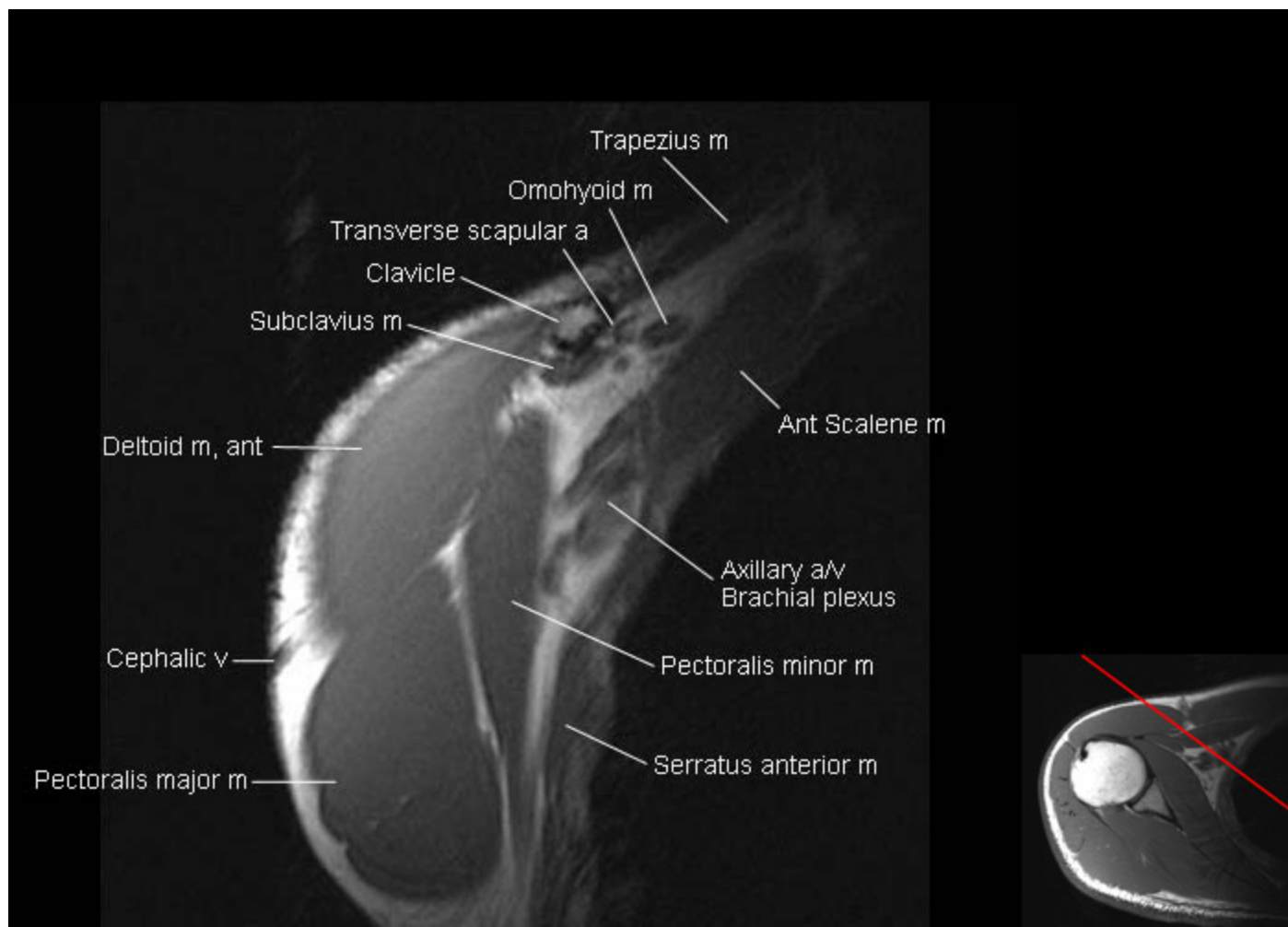


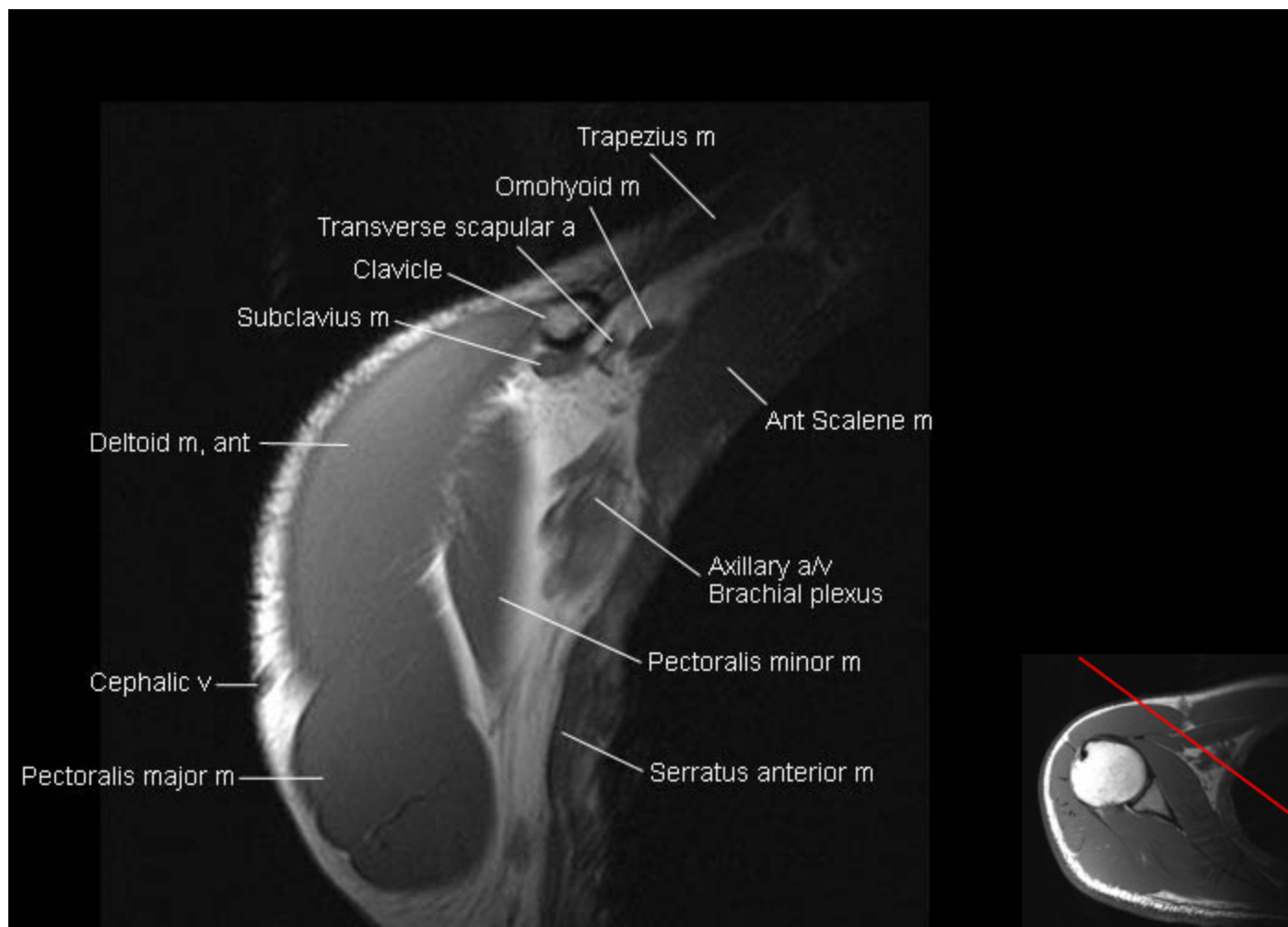


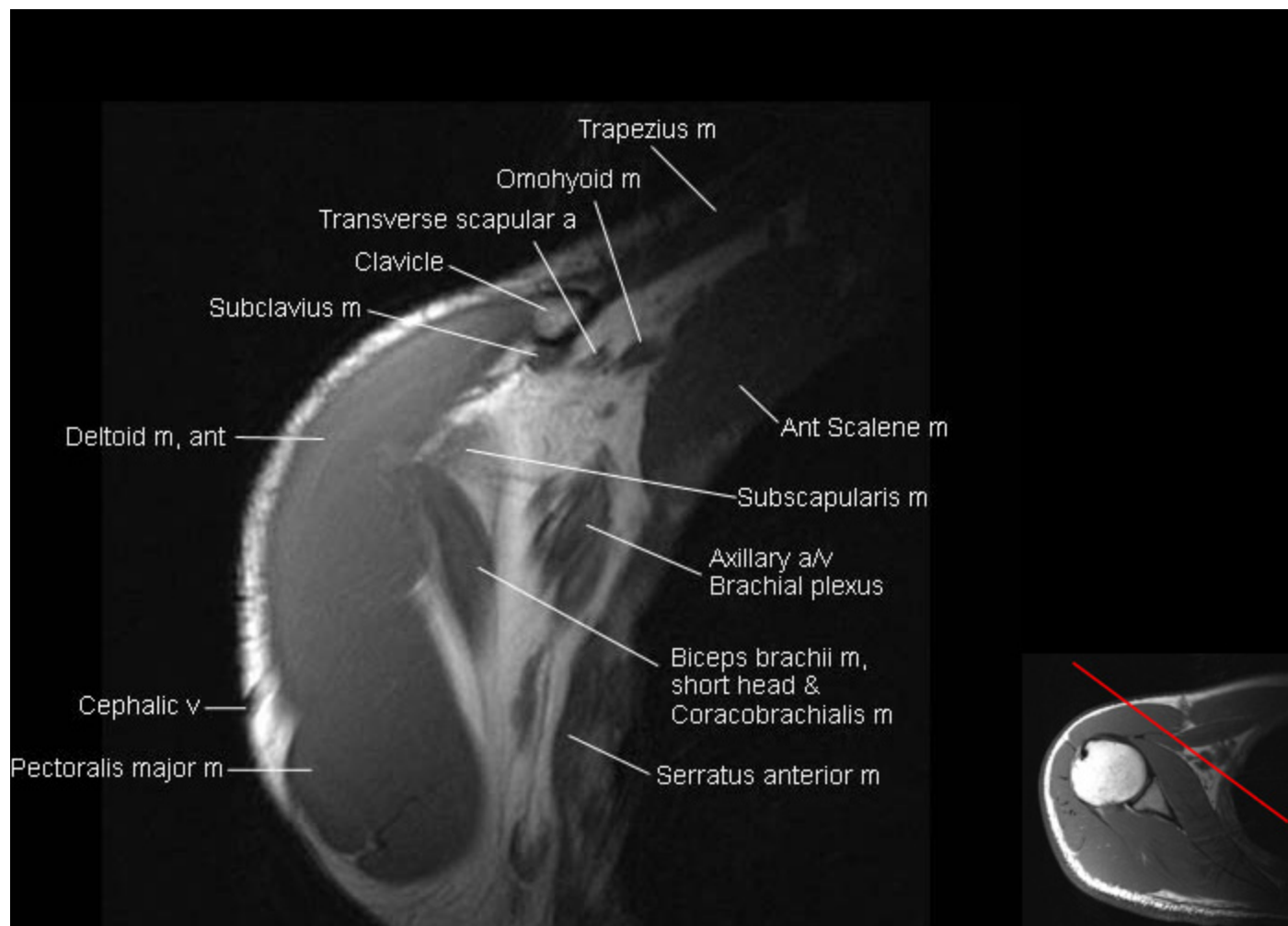


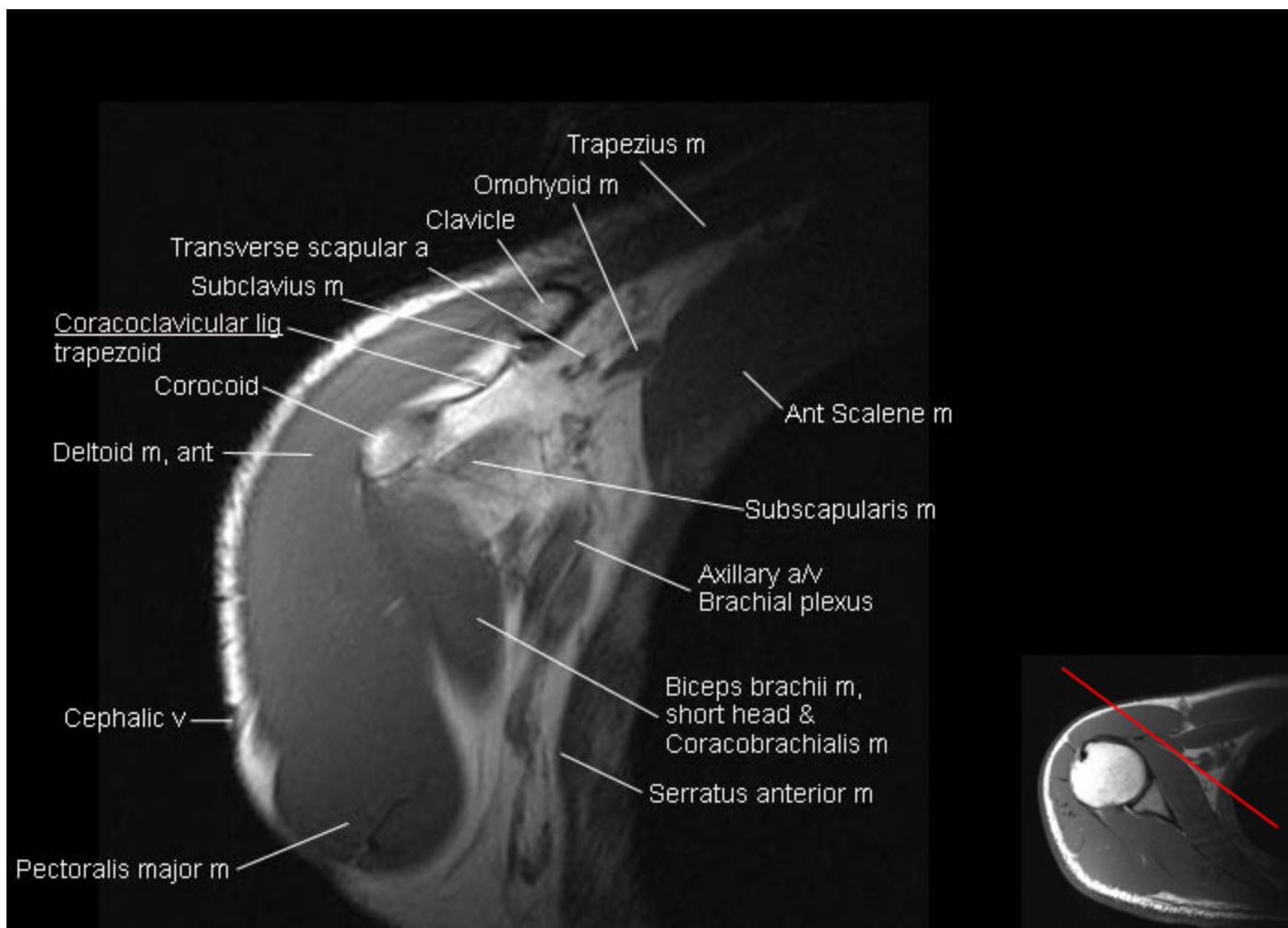


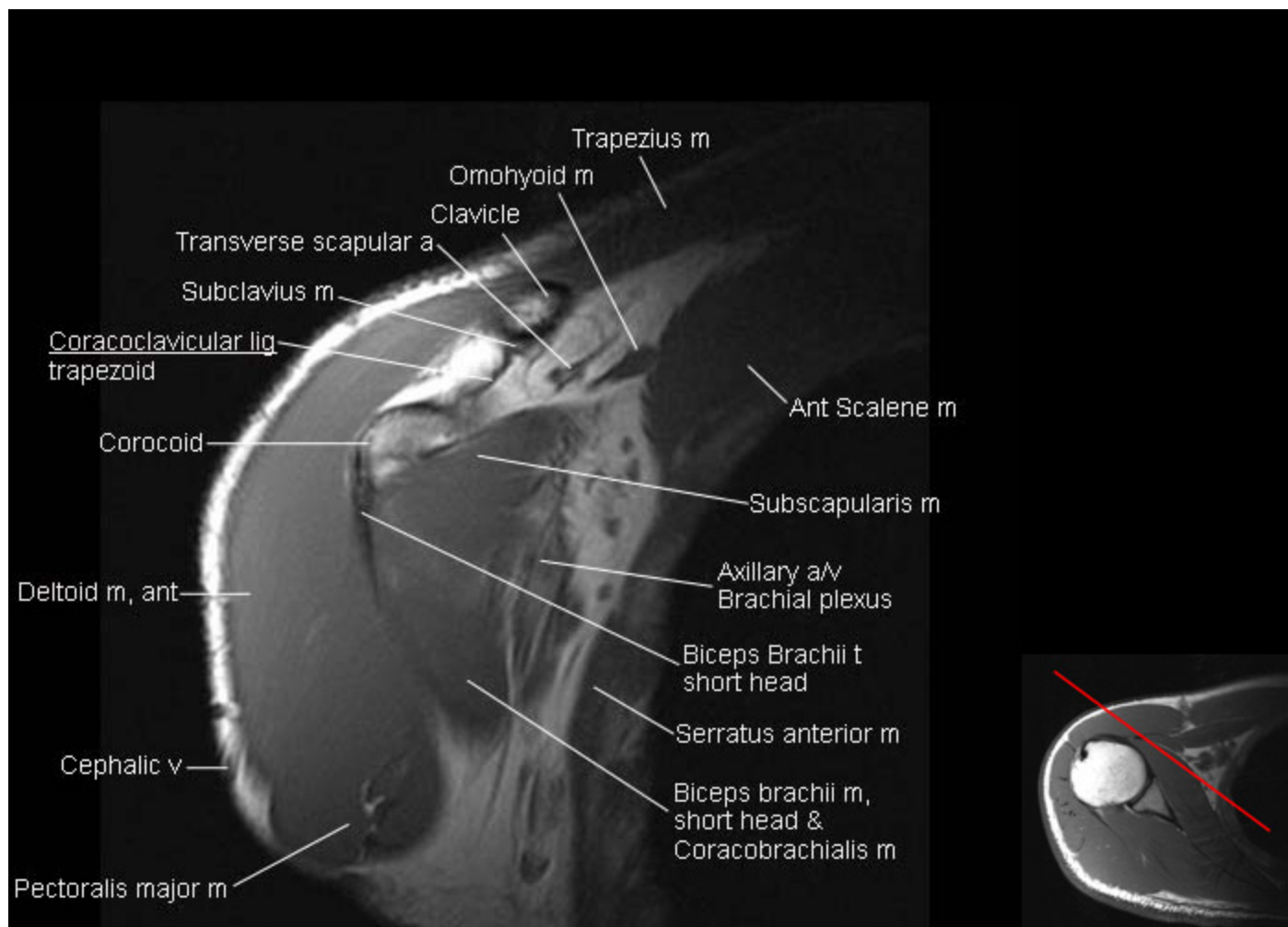


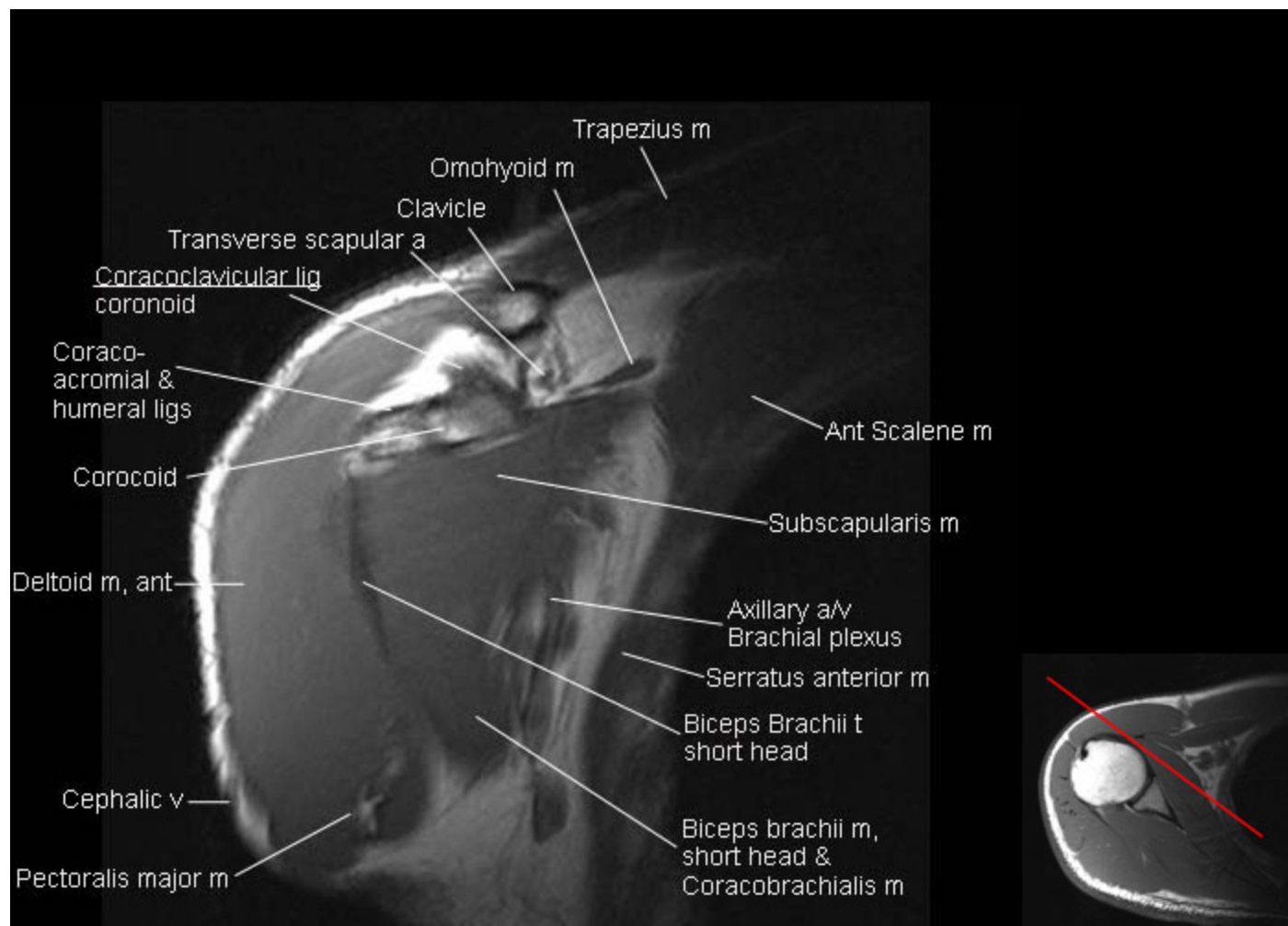


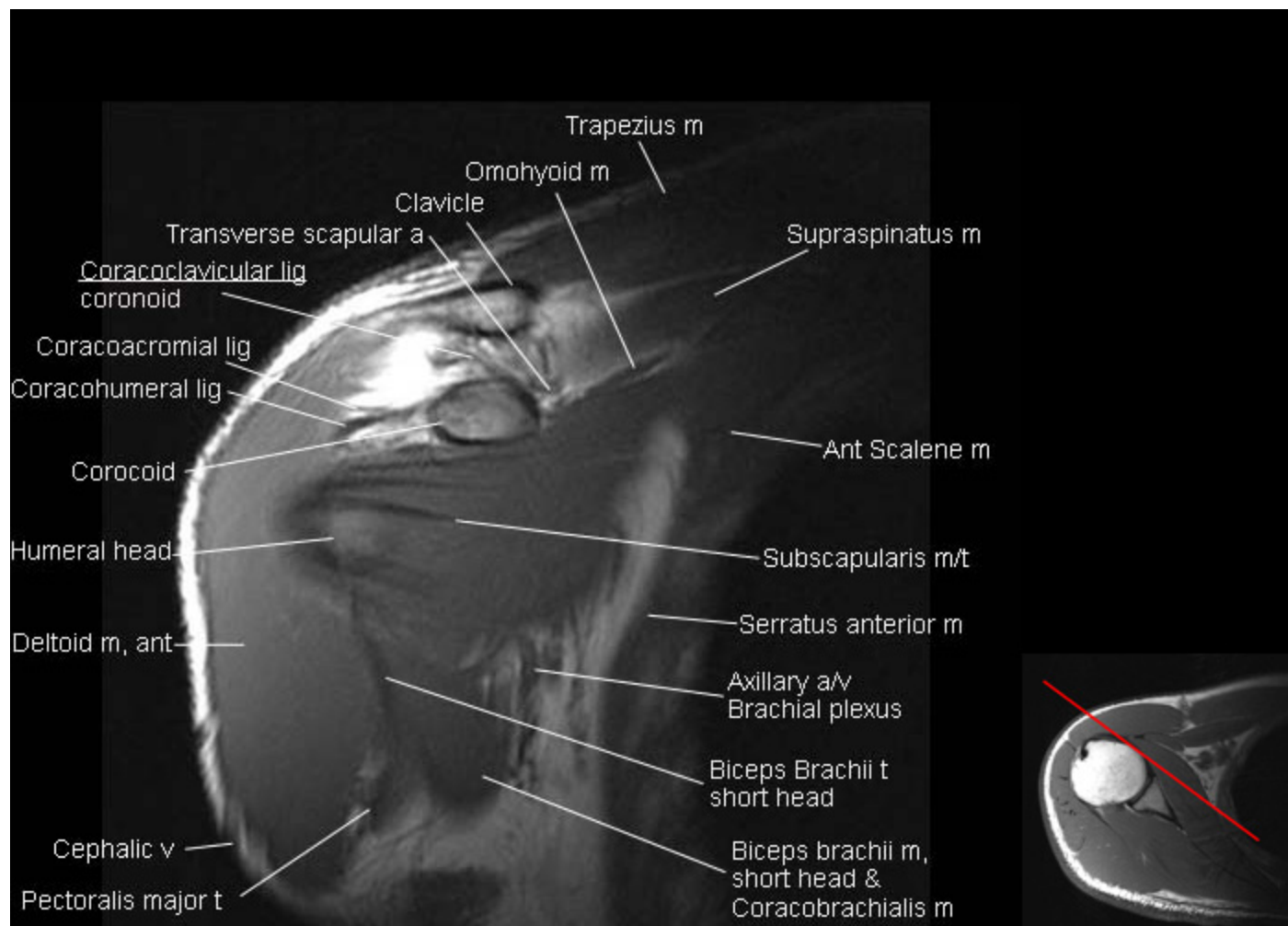


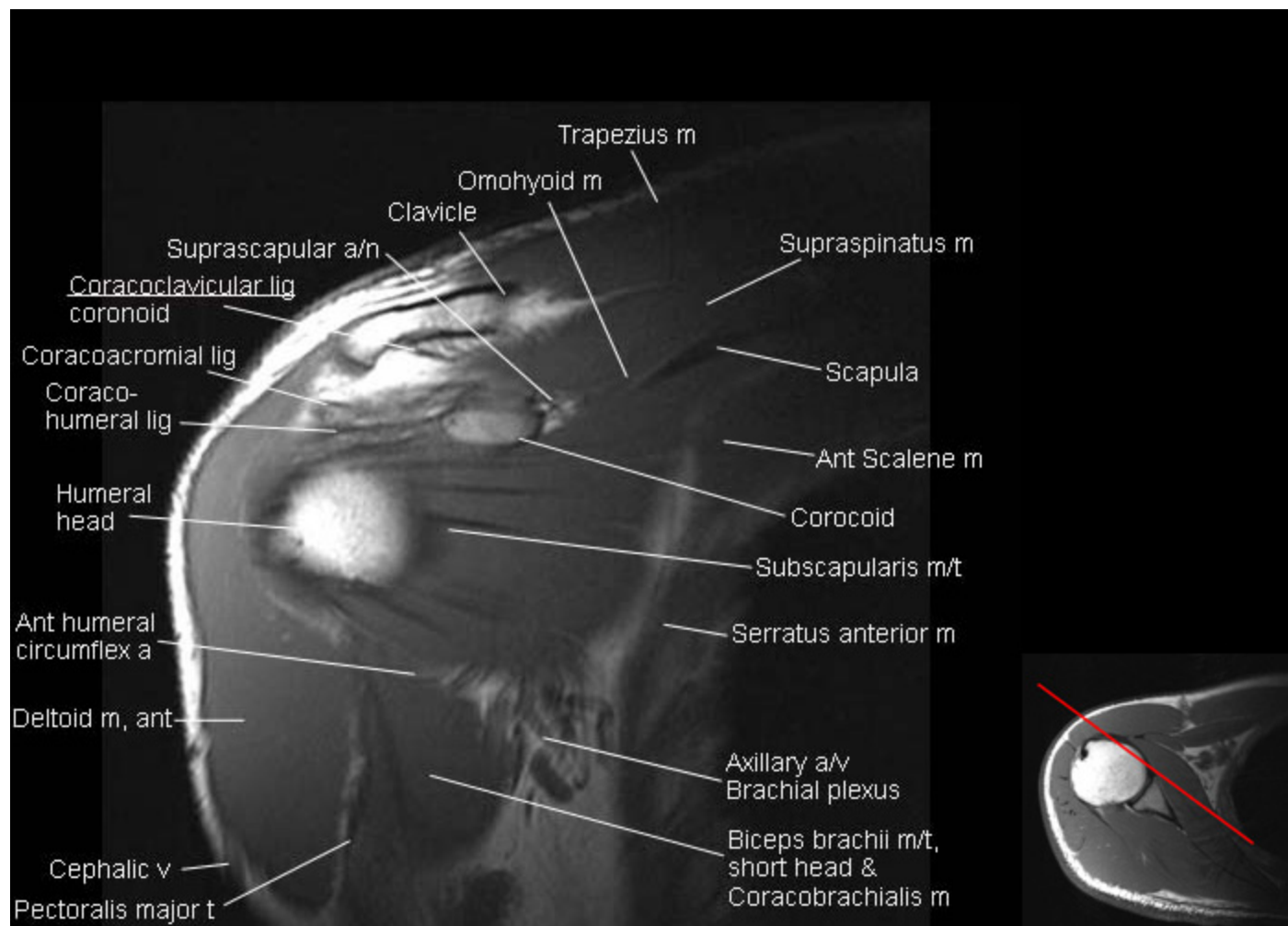


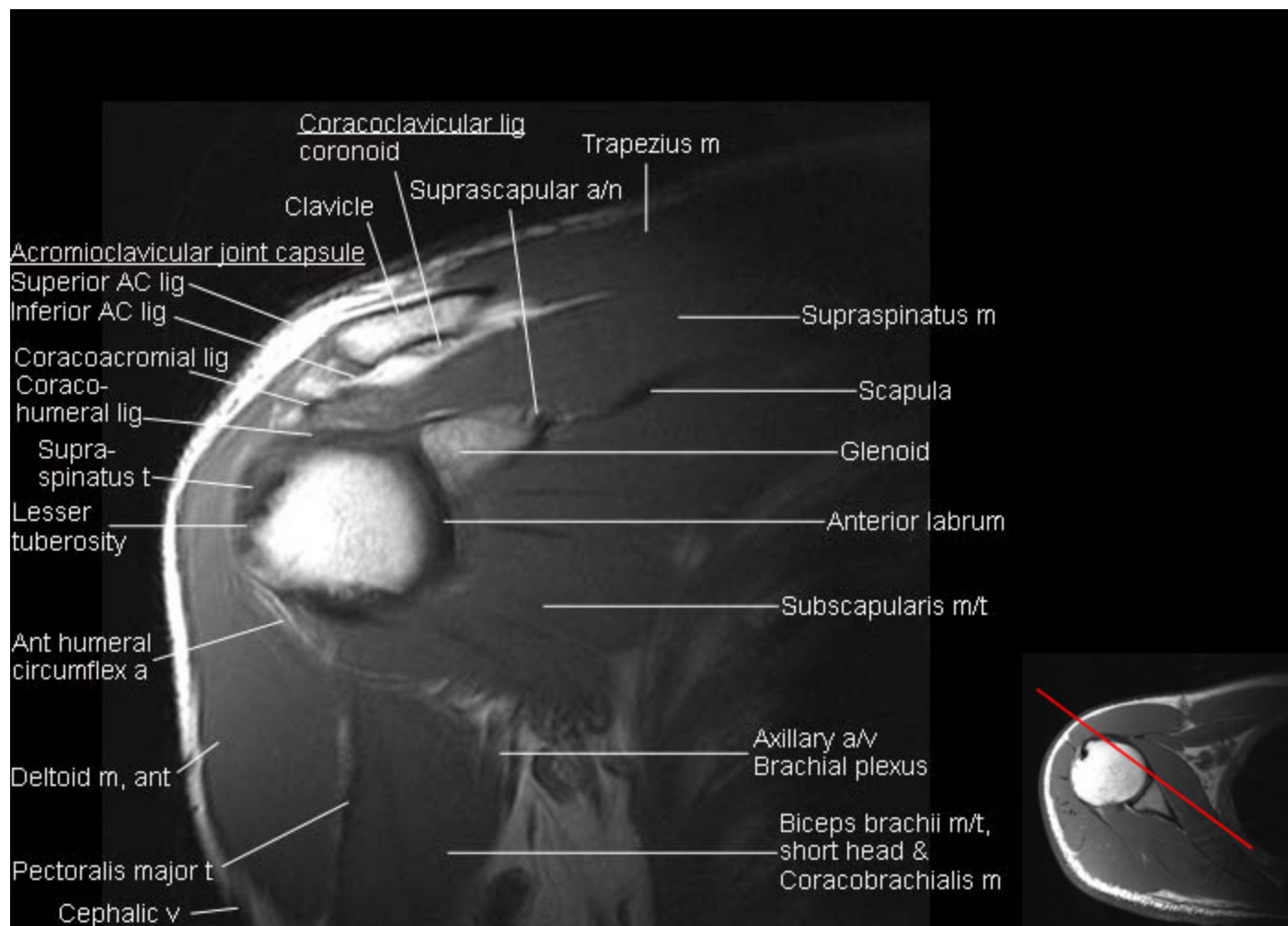


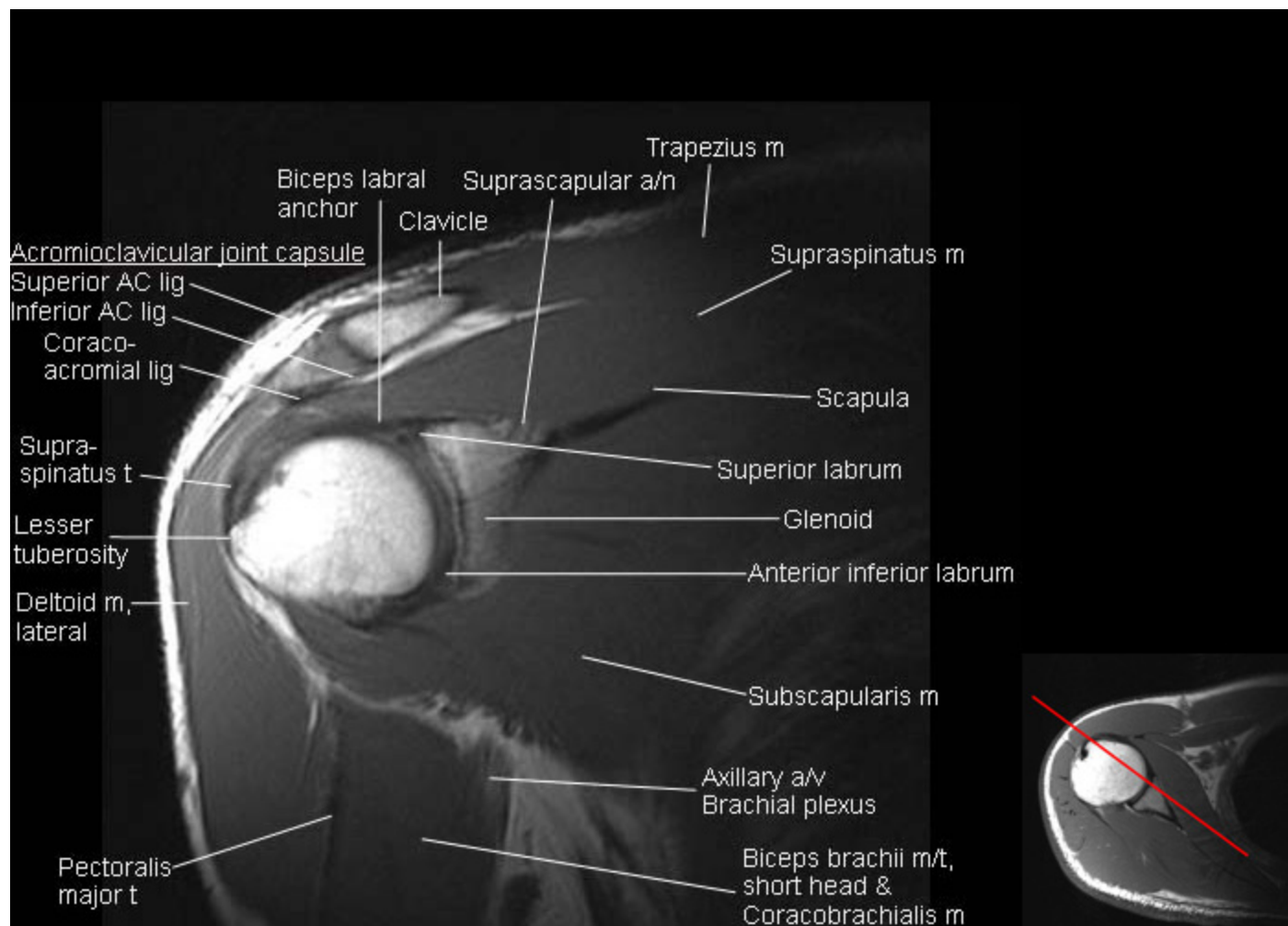


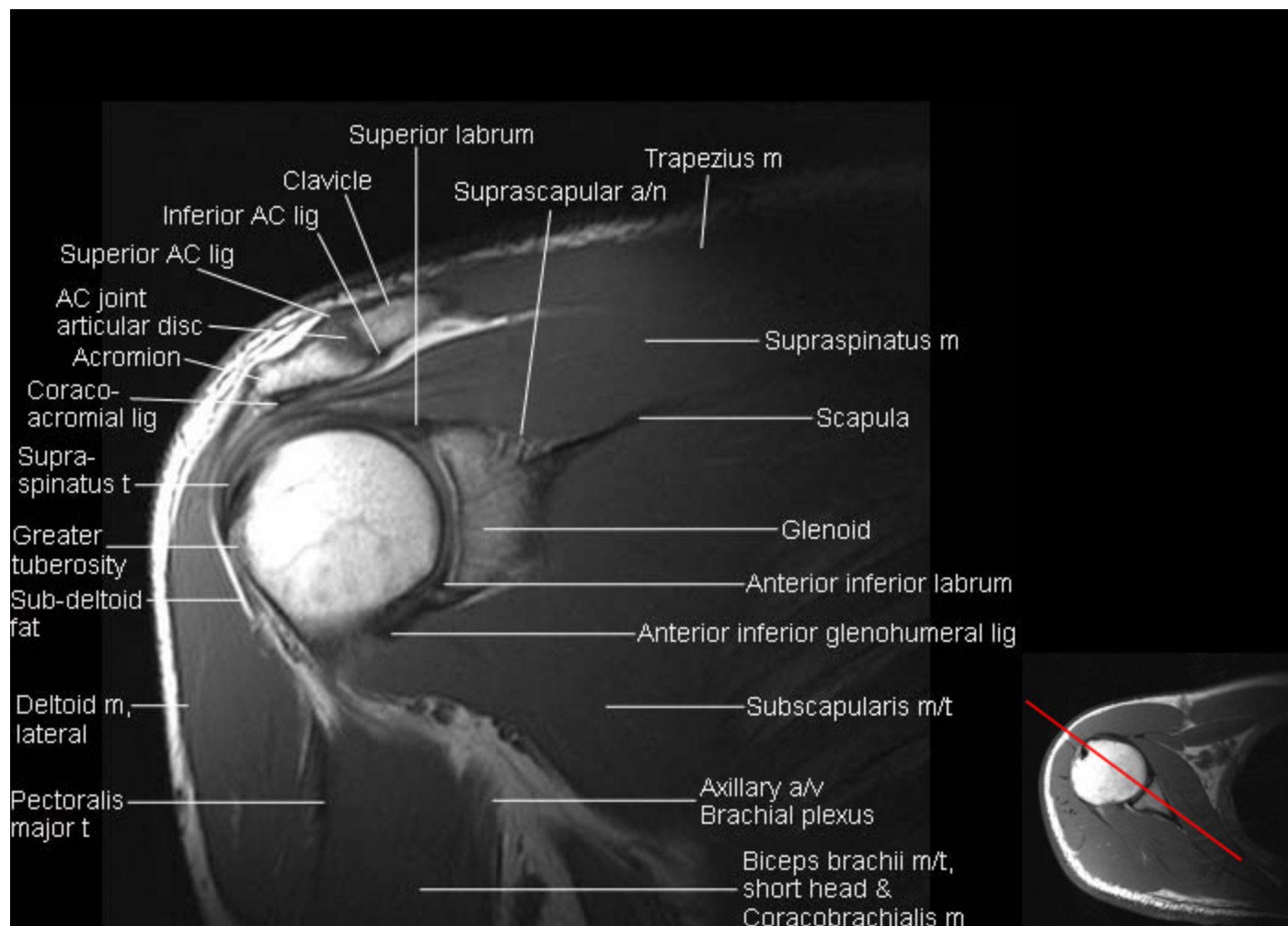


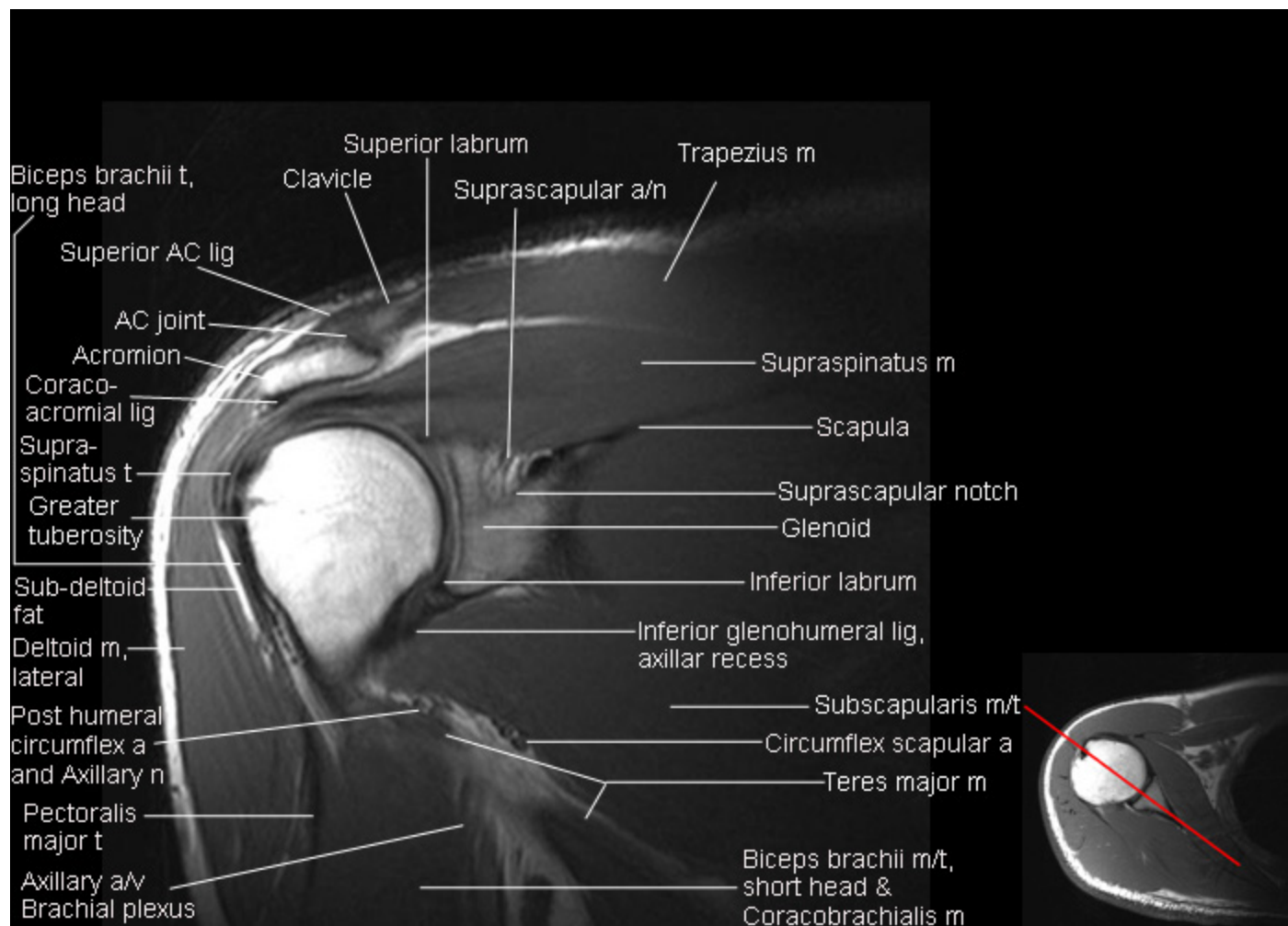


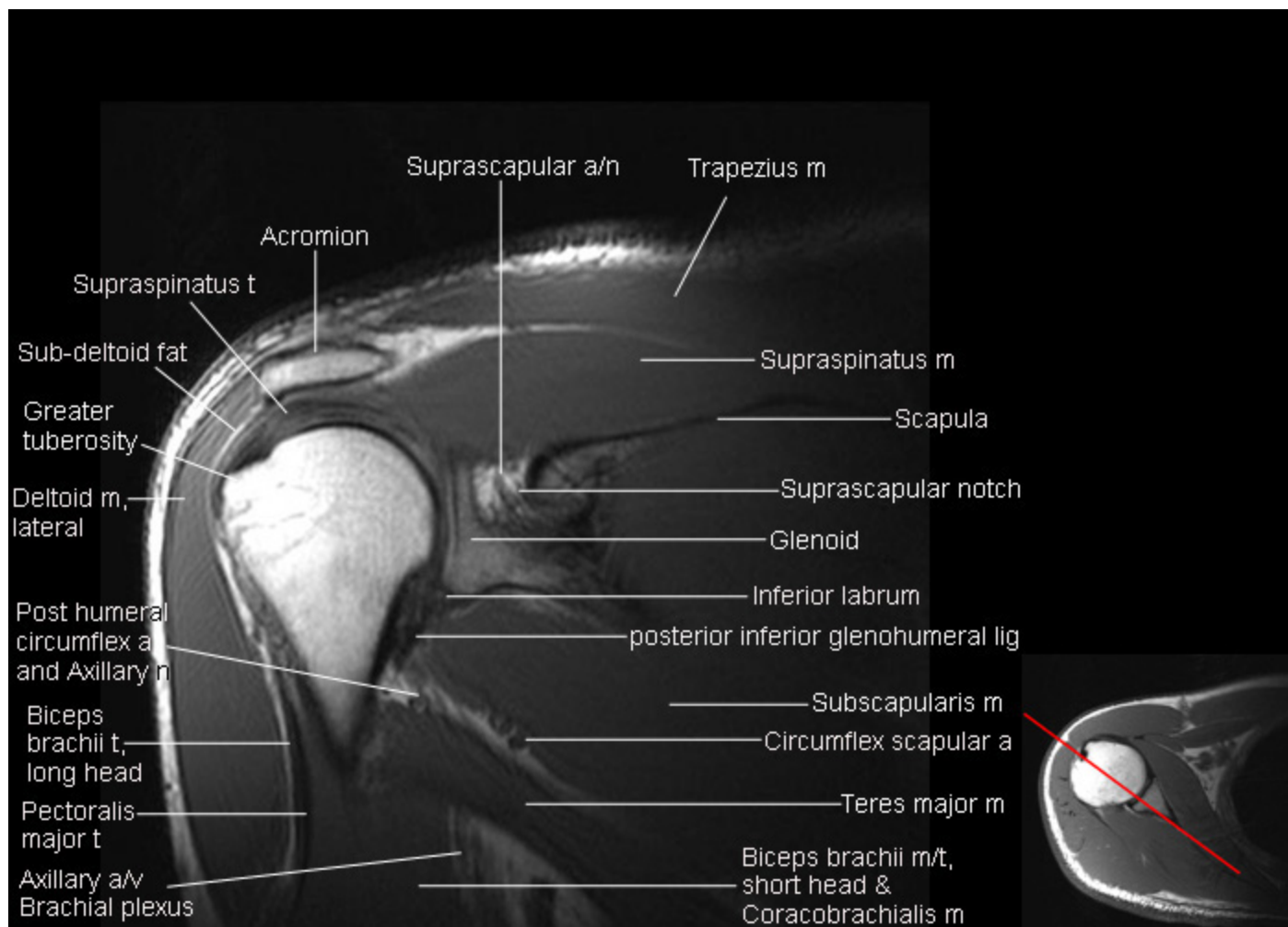


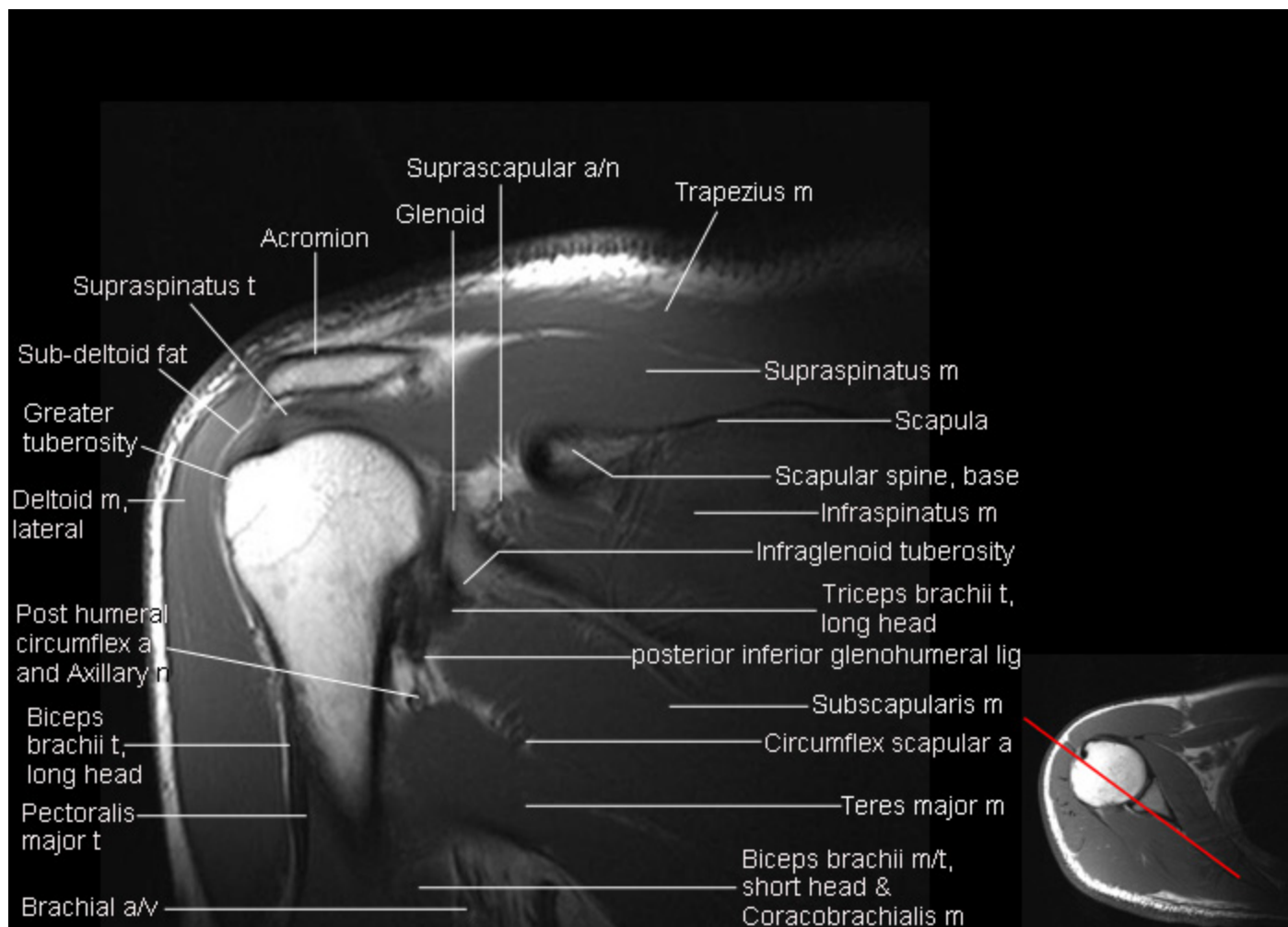


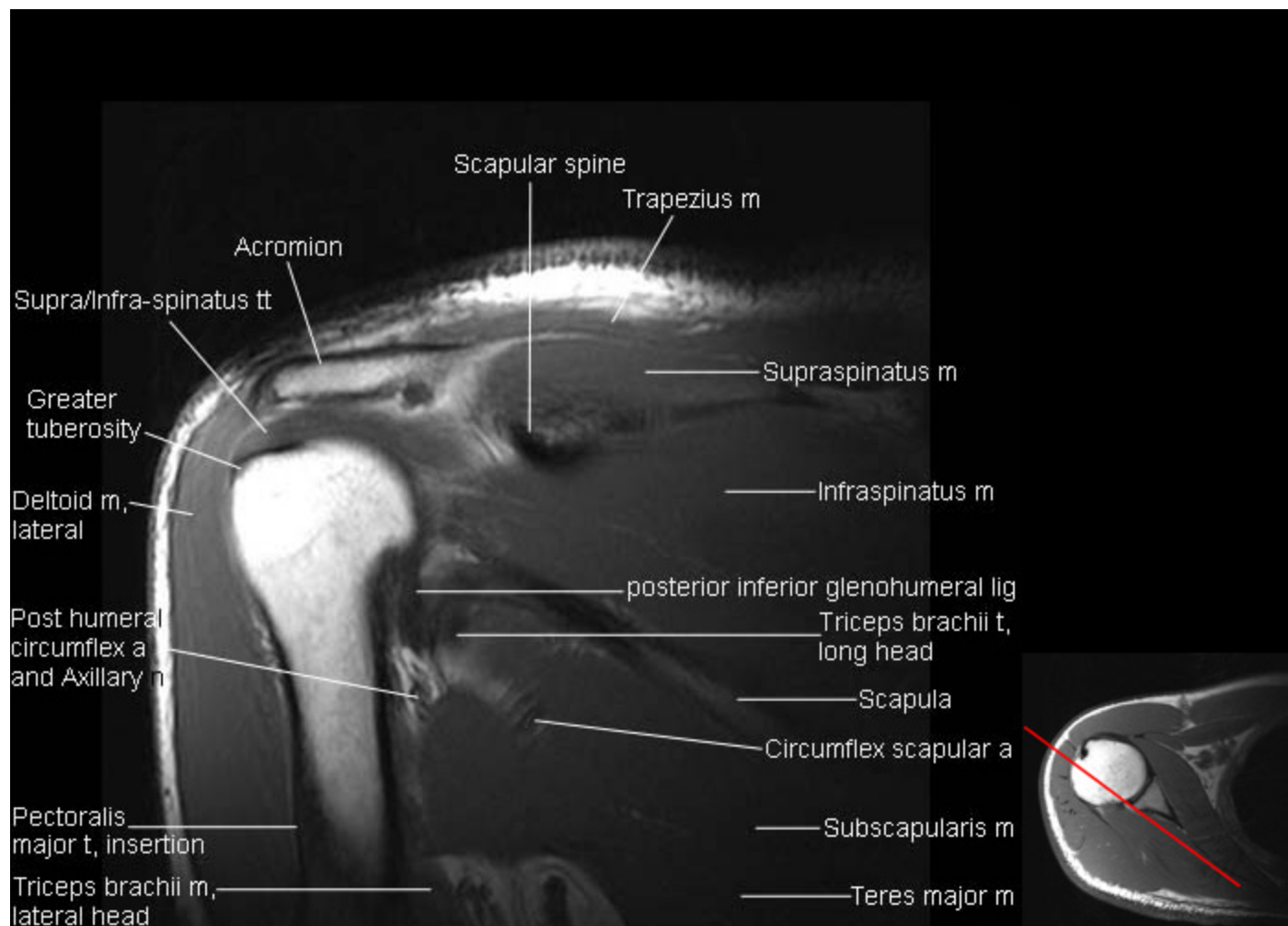






Quadrilateral space:

Teres minor/major mm,
Triceps Brachii m long head,
Medial humeral cortex

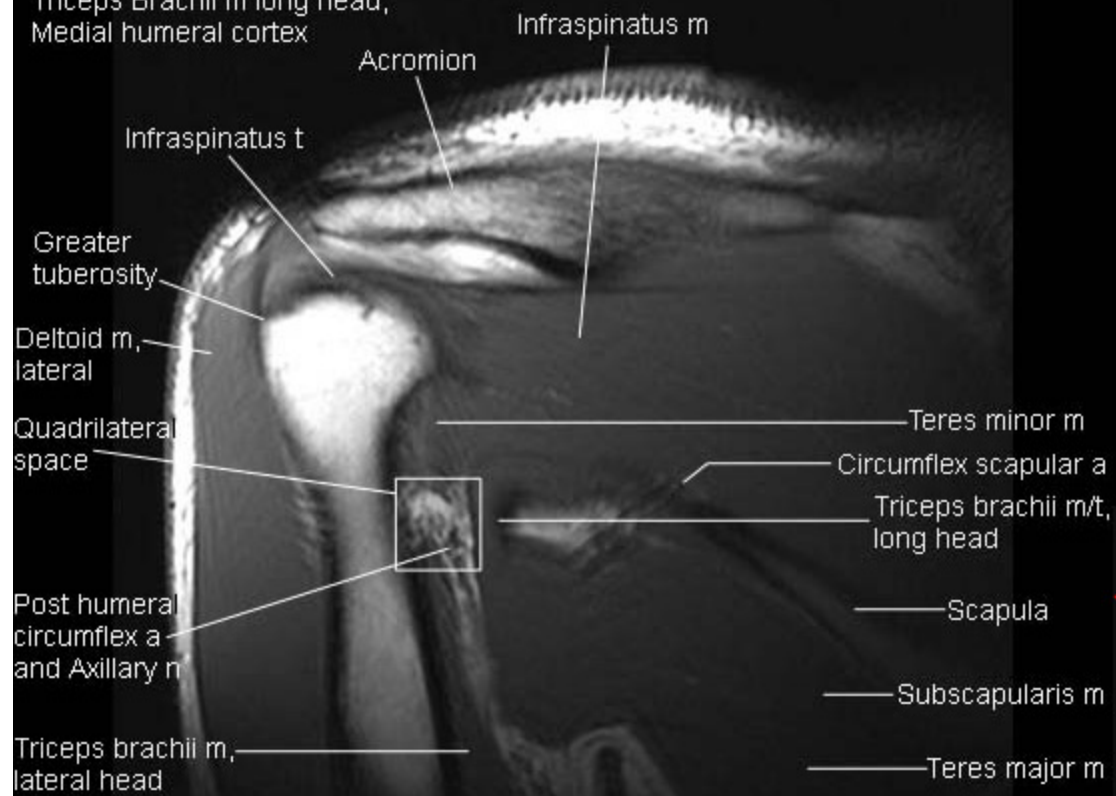

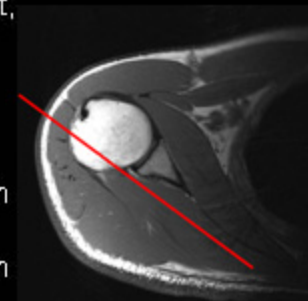

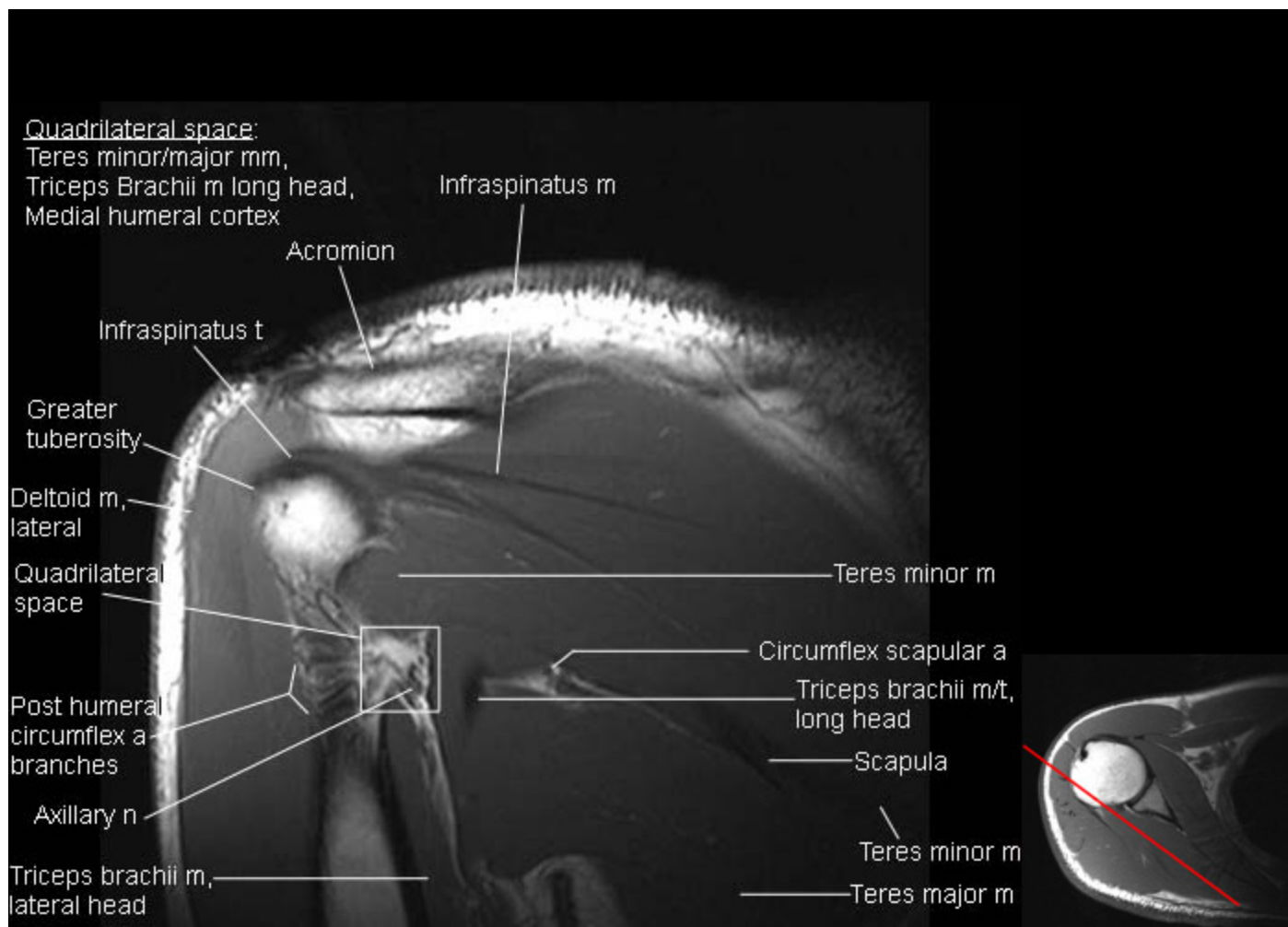

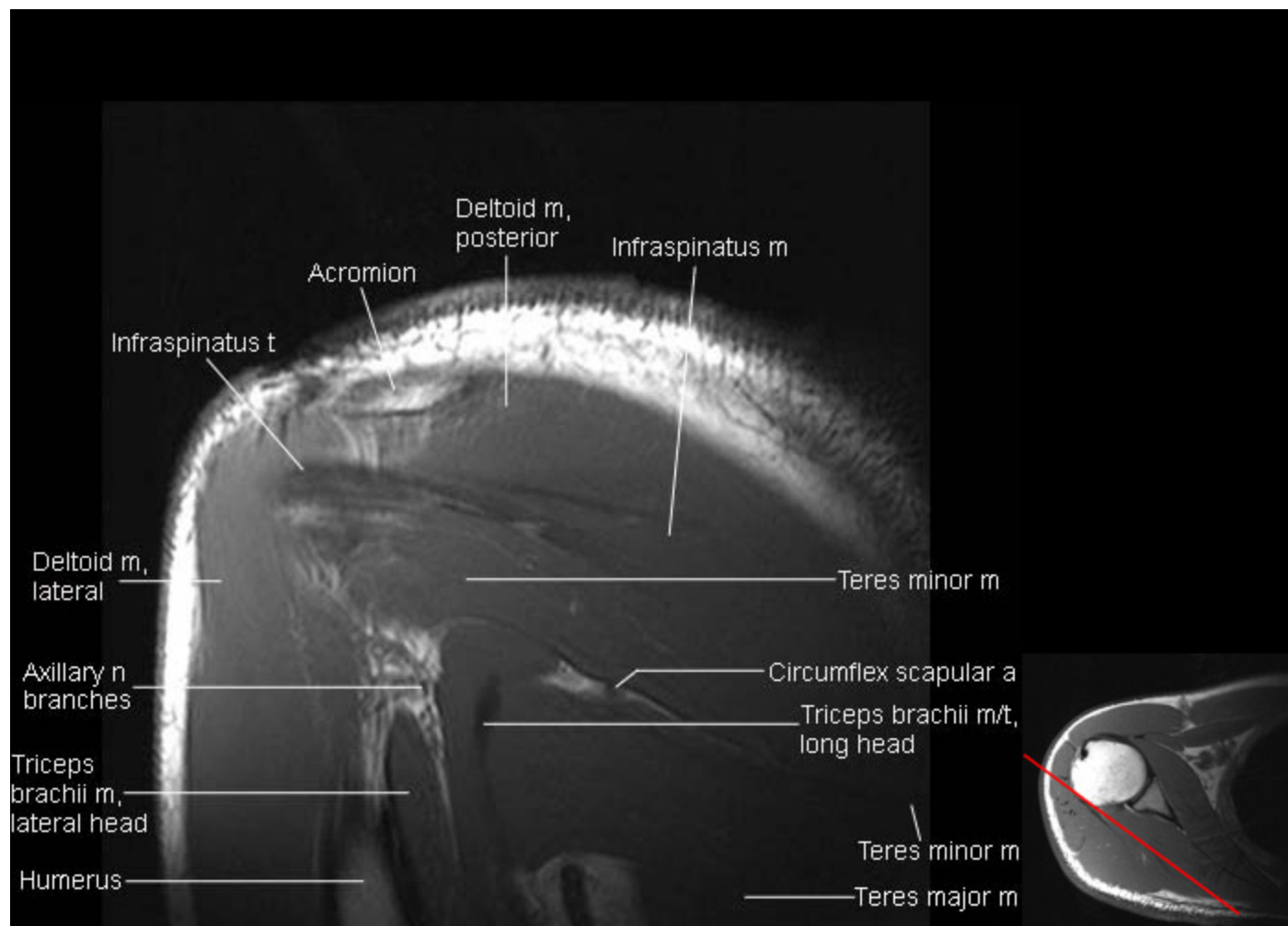

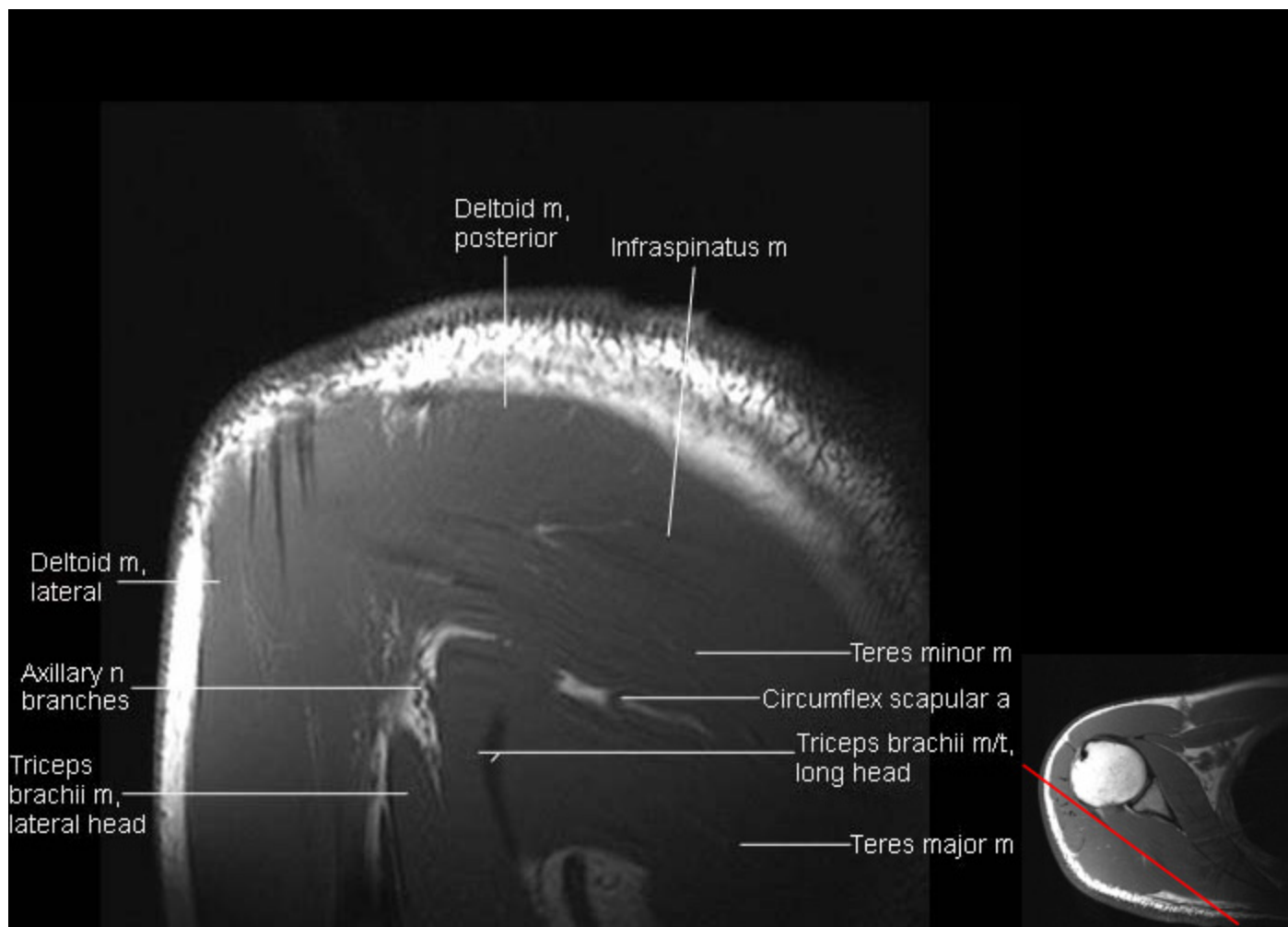

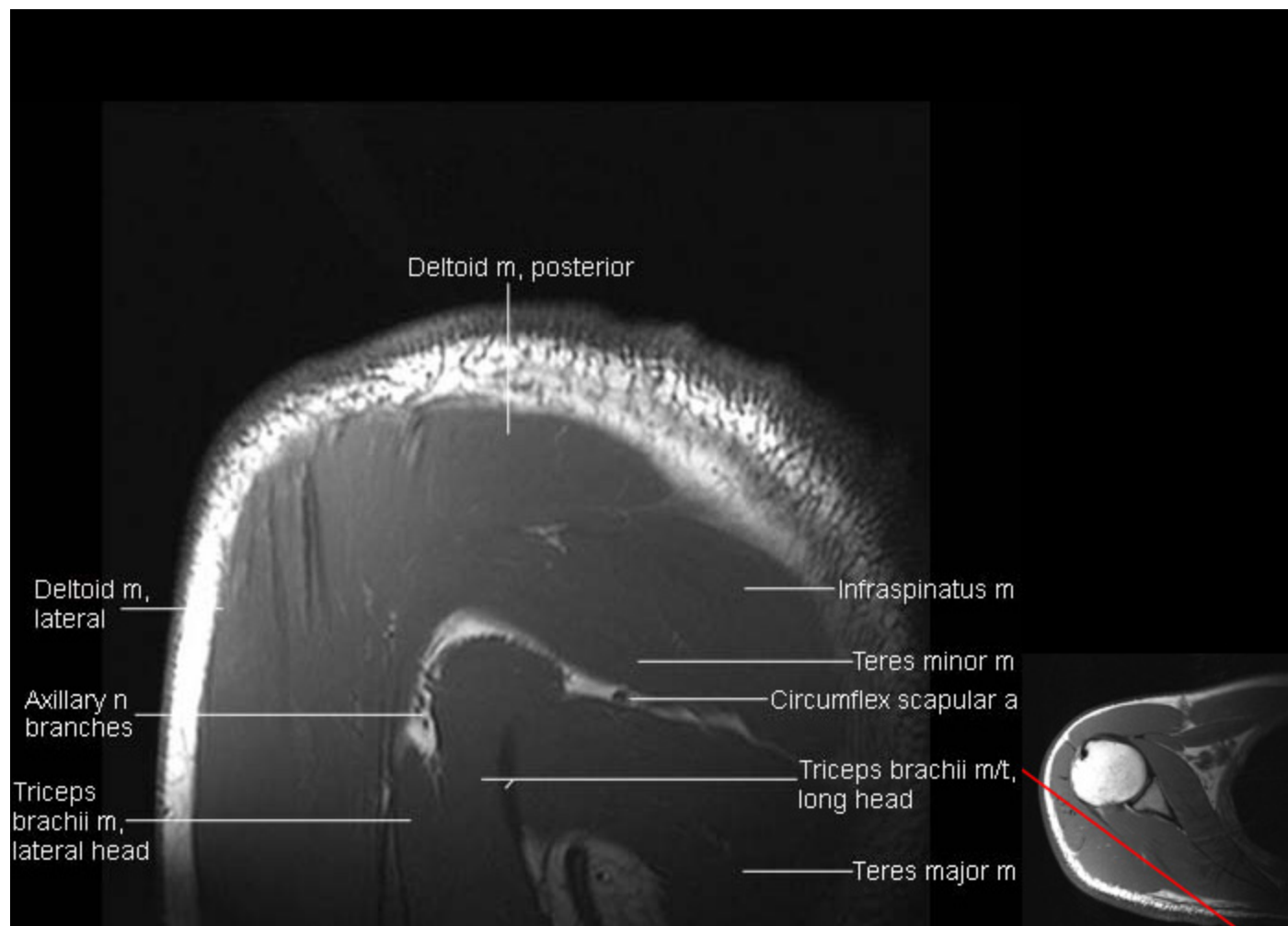

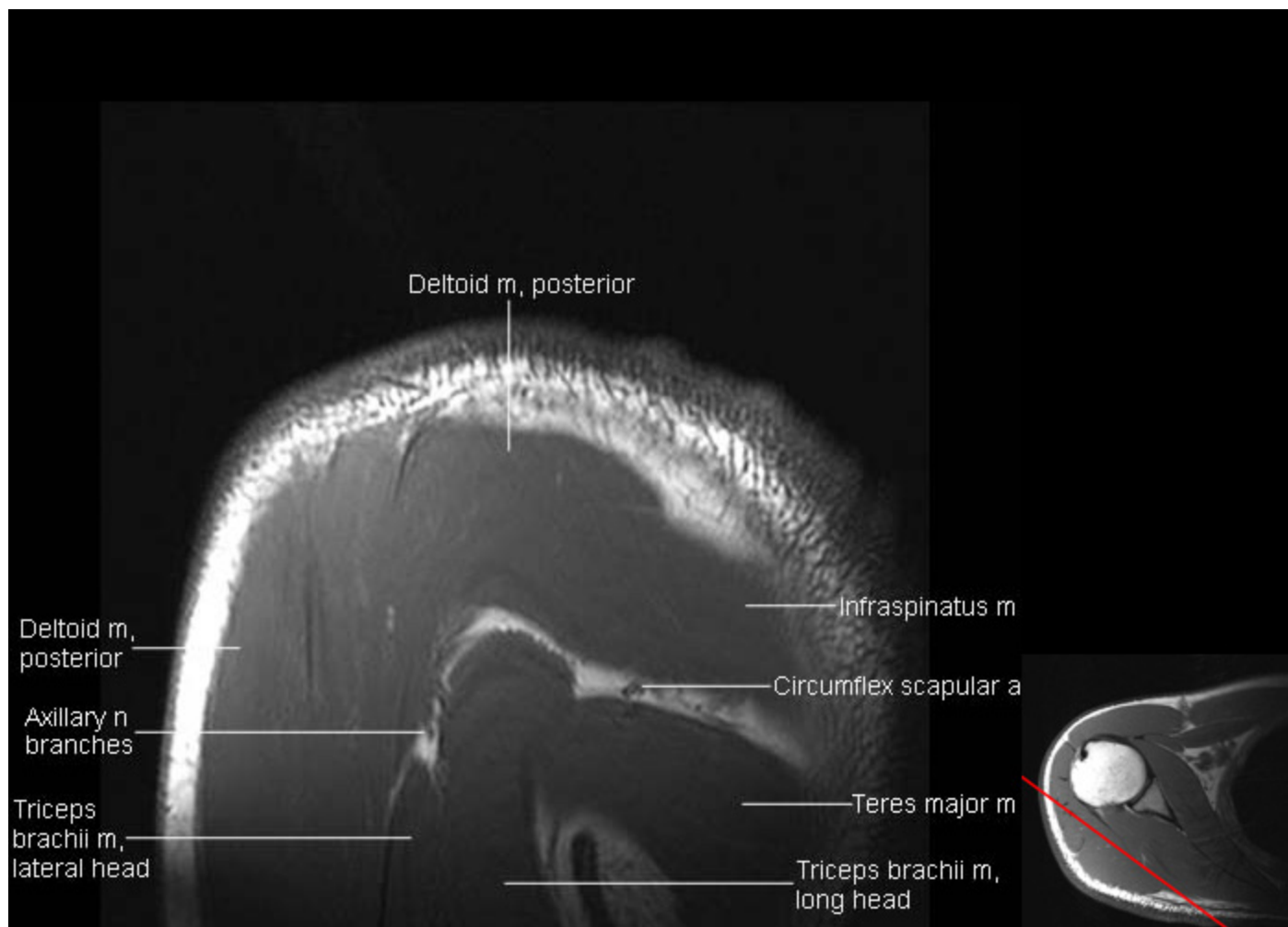

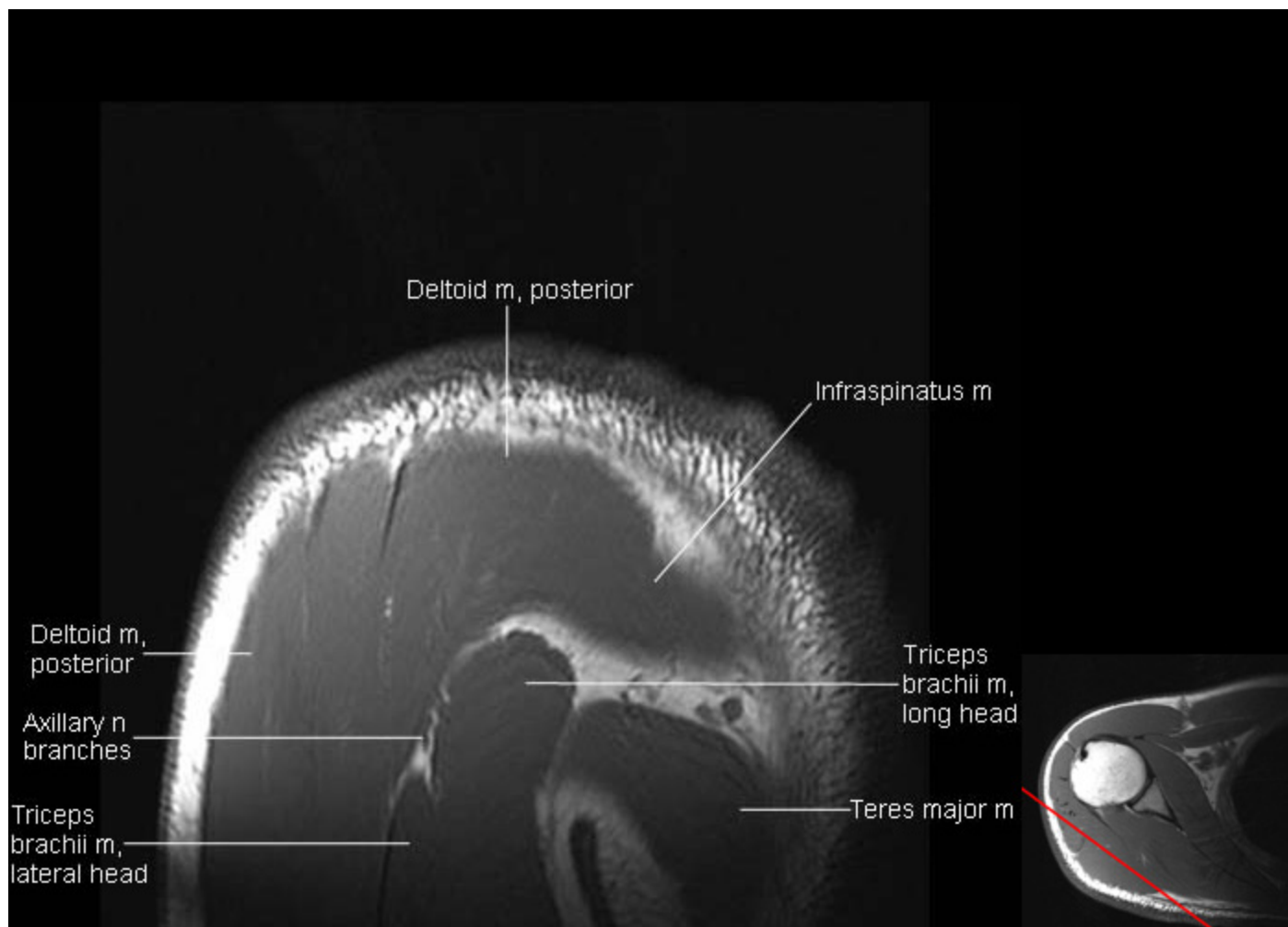

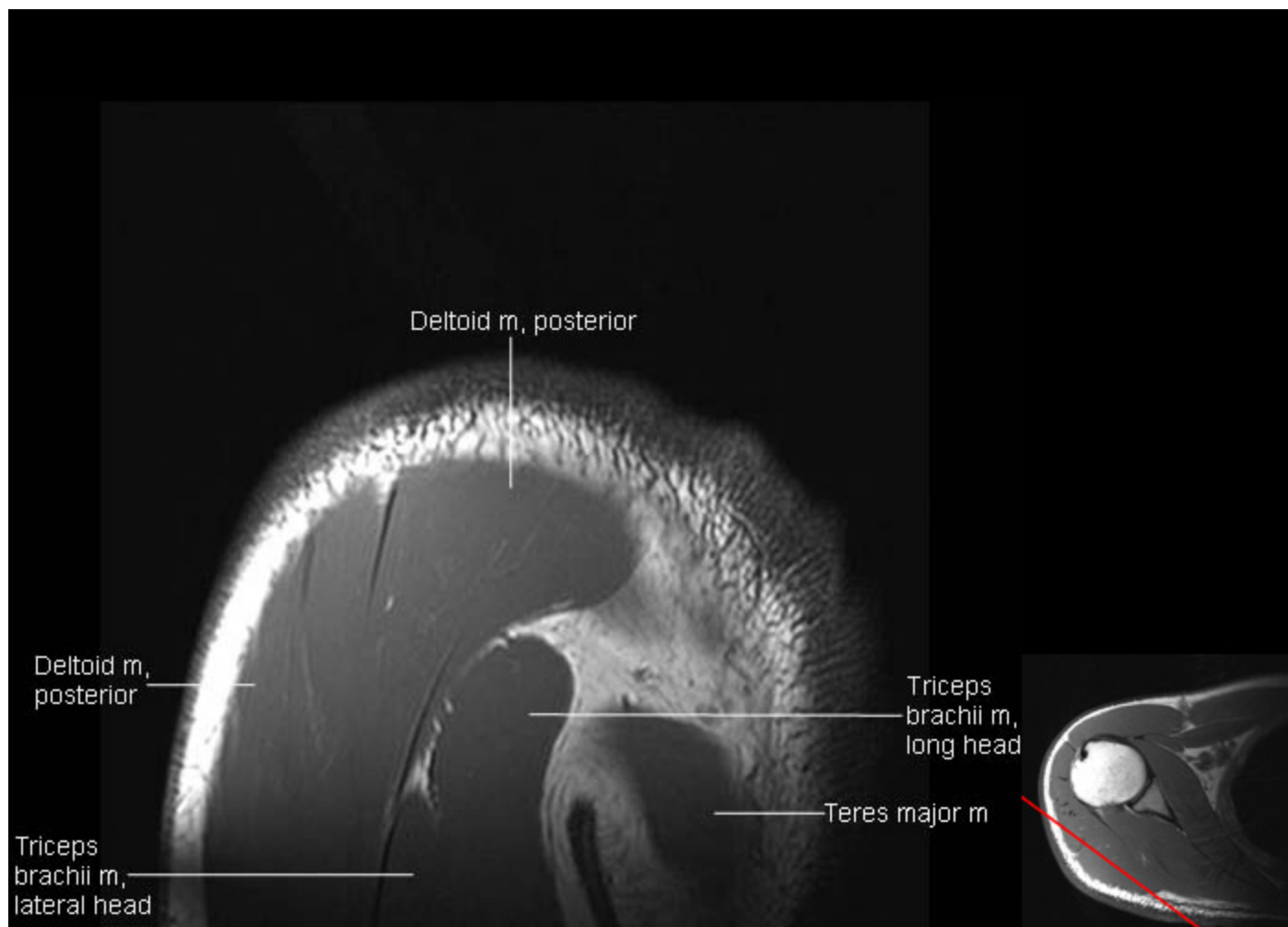

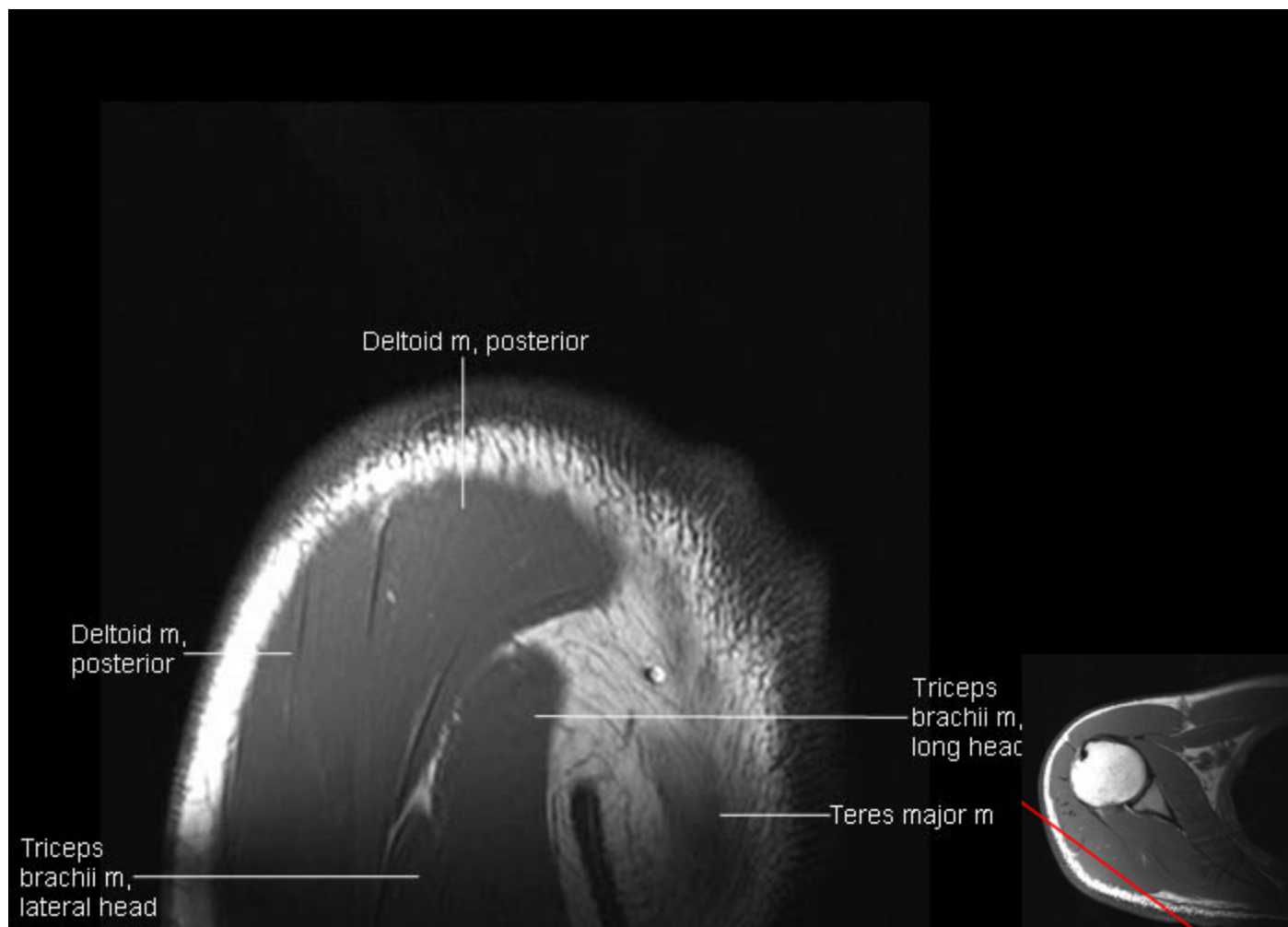

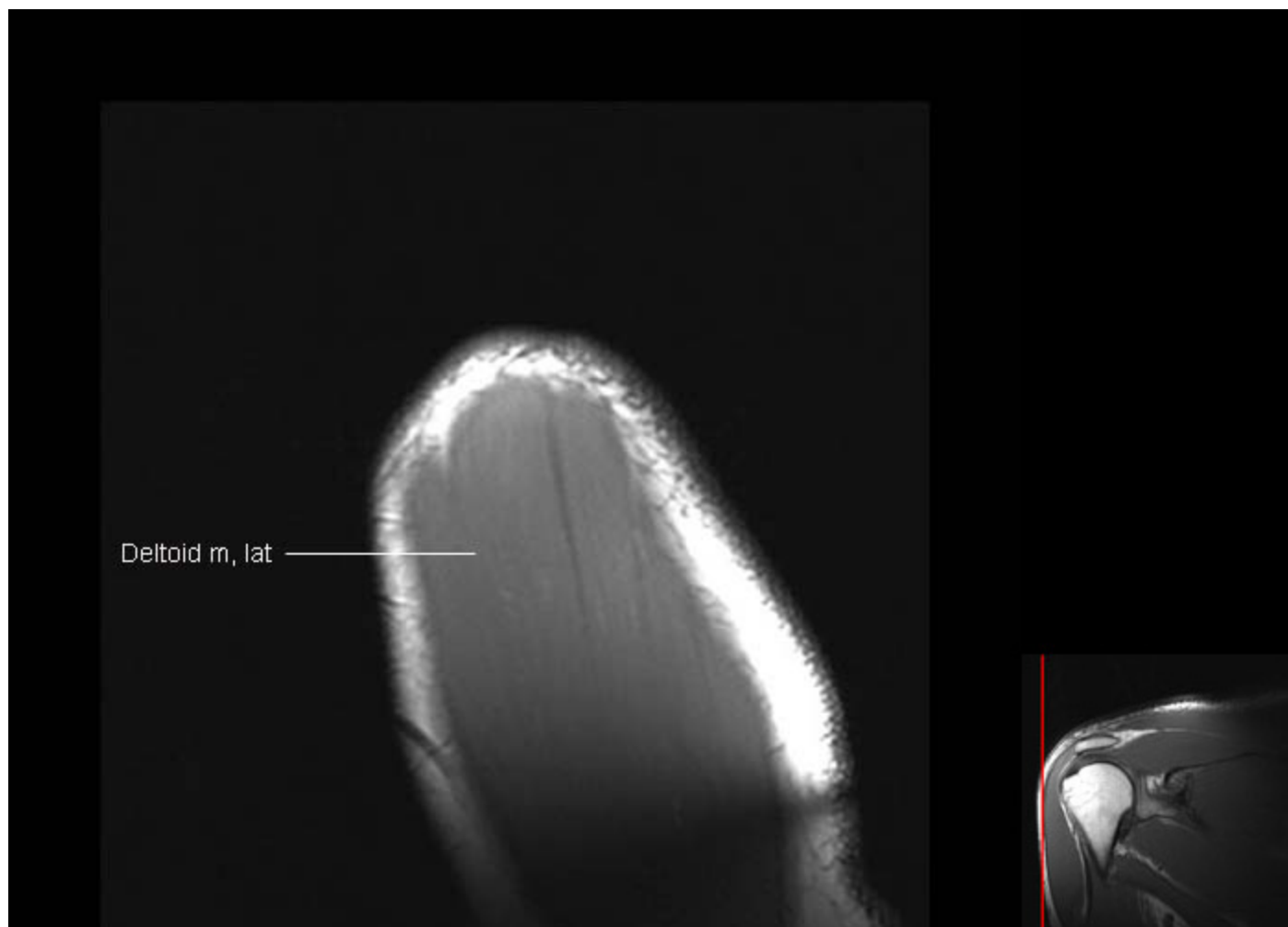

Humeral head,
greater tuberosity

Deltoid m, lat

