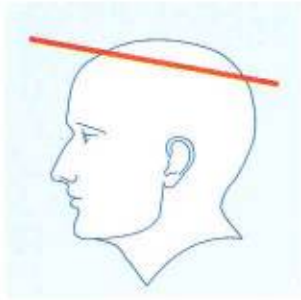
T2 weighted axial MR of the brain

- | | |
|--|------------------------------|
| 1 - Scalp (galea aponeurotica and skin) | 6 - Superior frontal sulcus |
| 2 - Skull bone, dura mater and subdural space | 7 - Middle frontal gyrus |
| 3 - Subarachnoid space | 8 - Precentral gyrus |
| 4 - Superior frontal gyrus | 9 - Central sulcus |
| 5 - Falx cerebri and longitudinal cerebral fissure | 10 - Postcentral gyrus |
| | 11 - Superior sagittal sinus |

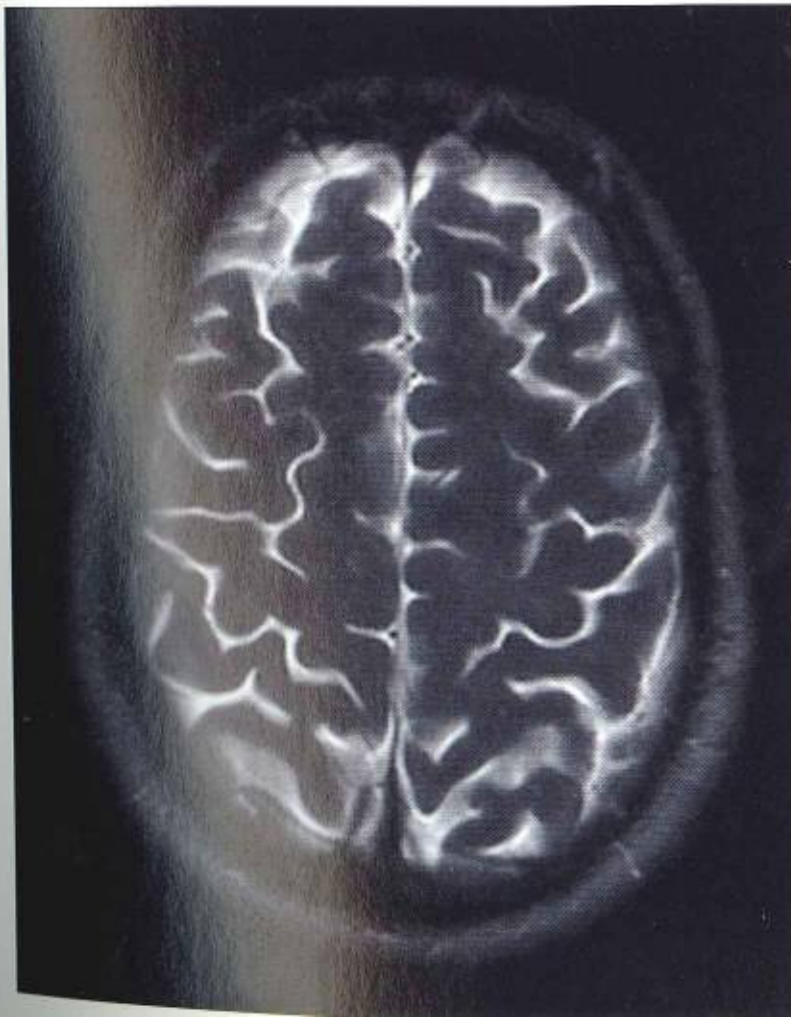

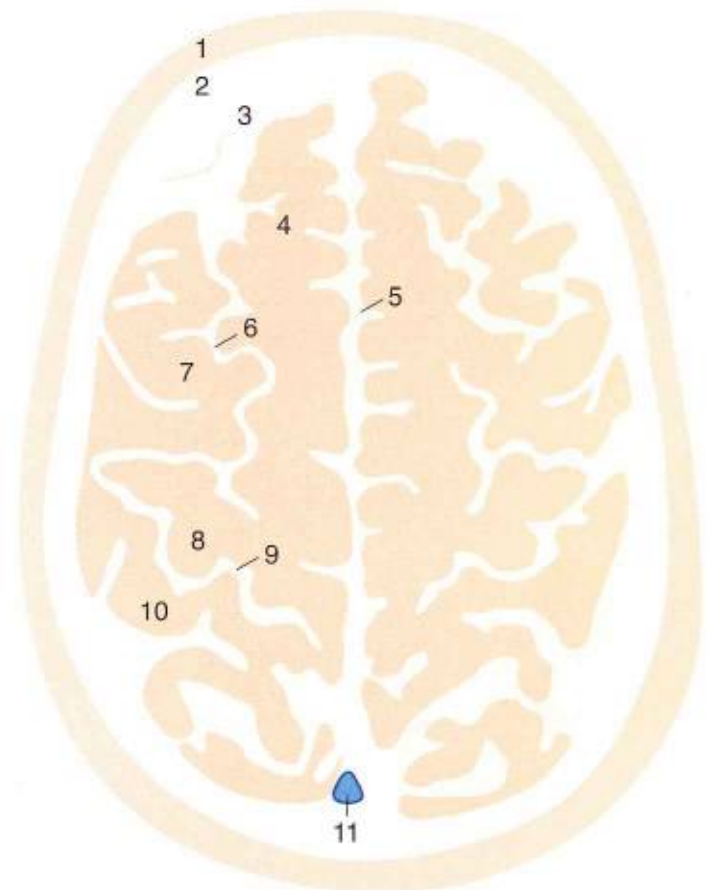

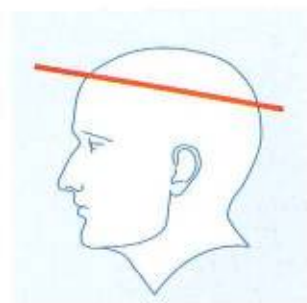

T2 weighted axial MR of the brain

- | | |
|-----------------------------------|--------------------------------|
| 1 - Scalp | 5 - Diploë |
| 2 - Centrum semiovale | 6 - Inner table and dura mater |
| 3 - Longitudinal cerebral fissure | 7 - Superior sagittal sinus |
| 4 - Outer table of skull bone | |

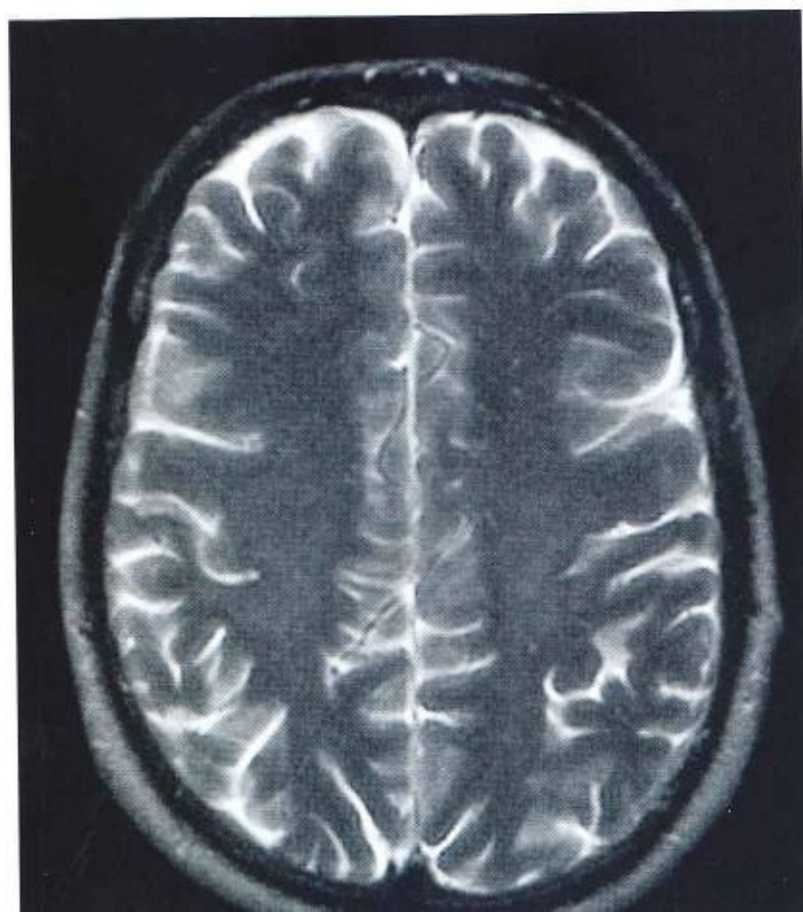

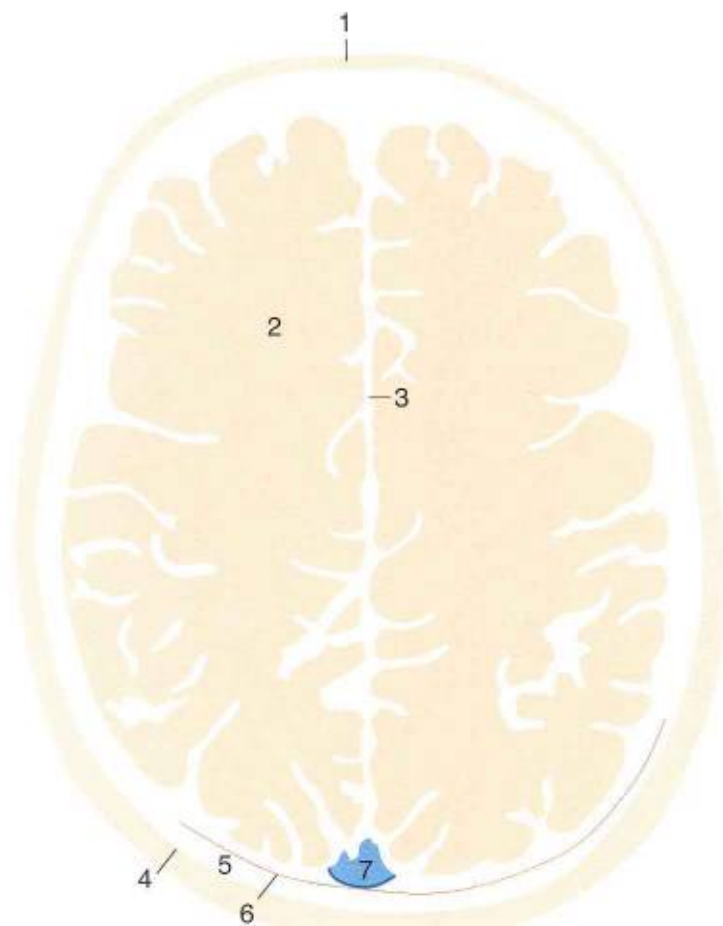

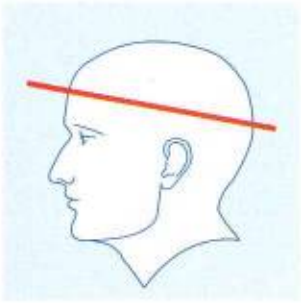

T2 weighted axial MR of the brain

- | | |
|--------------------------------------|--------------------------------------|
| 1 - Frontal lobe | 6 - Corona radiata |
| 2 - Longitudinal cerebral fissure | 7 - Lateral sulcus (posterior ramus) |
| 3 - Anterior cerebral artery | 8 - Occipital lobe |
| 4 - Genu of corpus callosum | 9 - Superior sagittal sinus |
| 5 - Lateral ventricle (central part) | |

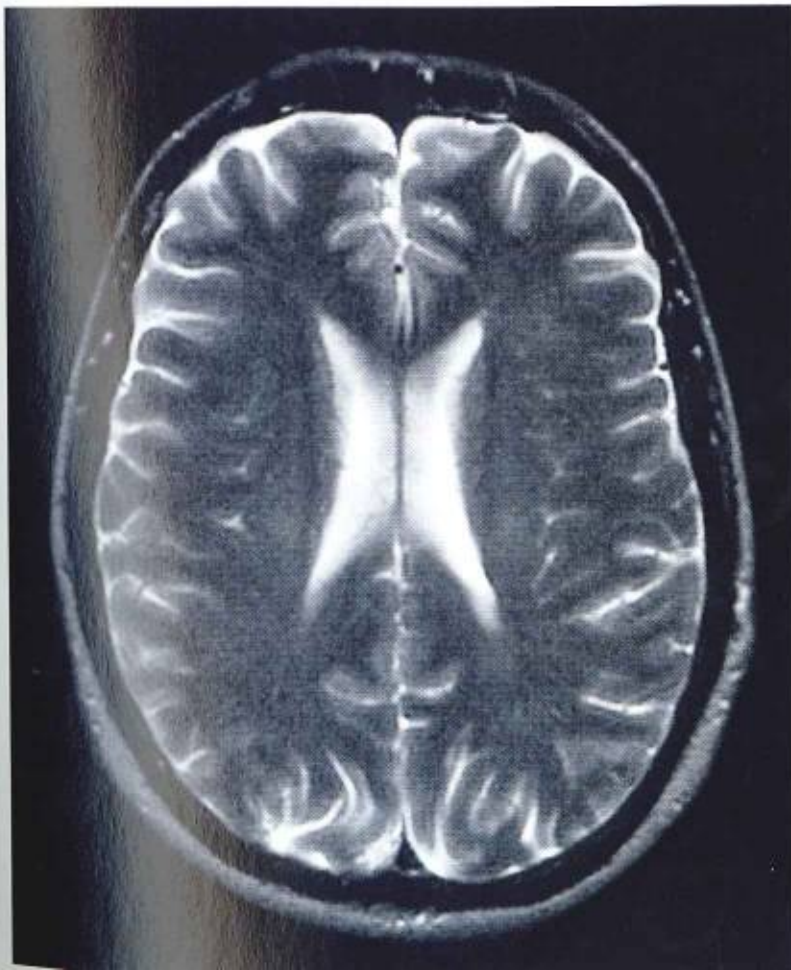

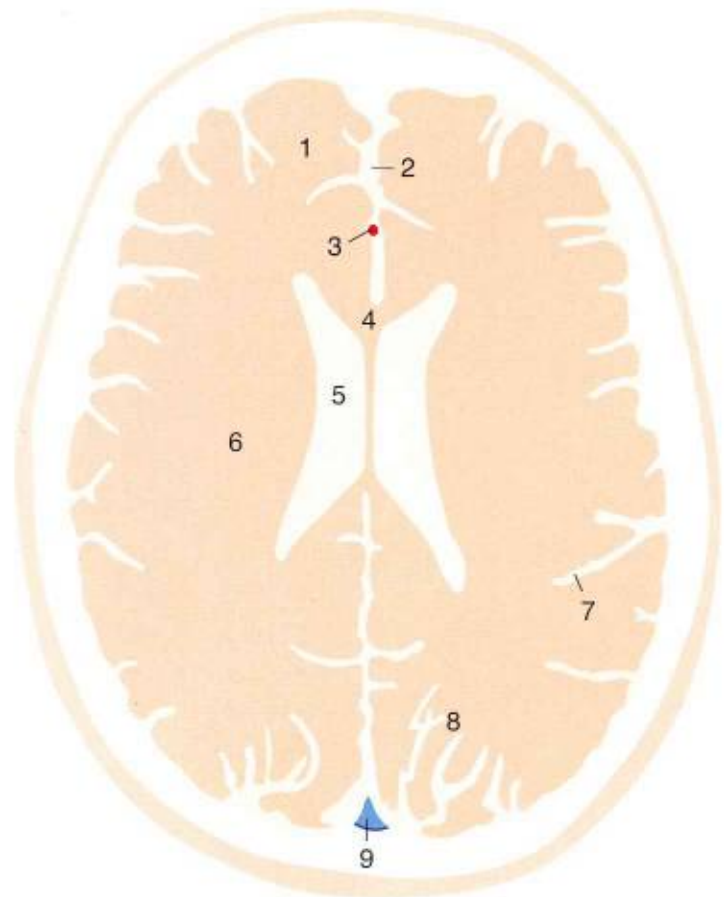

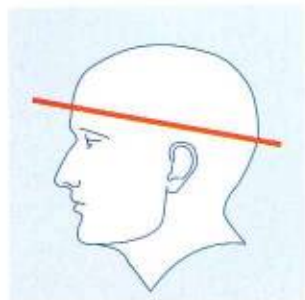

T2 weighted axial MR of the brain

- | | |
|---------------------------------------|-------------------------------|
| 1 - Frontal lobe | 6 - Head of caudate nucleus |
| 2 - Longitudinal cerebral fissure | 7 - Temporal operculum |
| 3 - Genu of corpus callosum | 8 - Insula |
| 4 - Frontal horn of lateral ventricle | 9 - Body of lateral ventricle |
| 5 - Septa pellucida | 10 - Choroid vessels |
| | 11 - Falx cerebri |
| | 12 - Superior sagittal sinus |

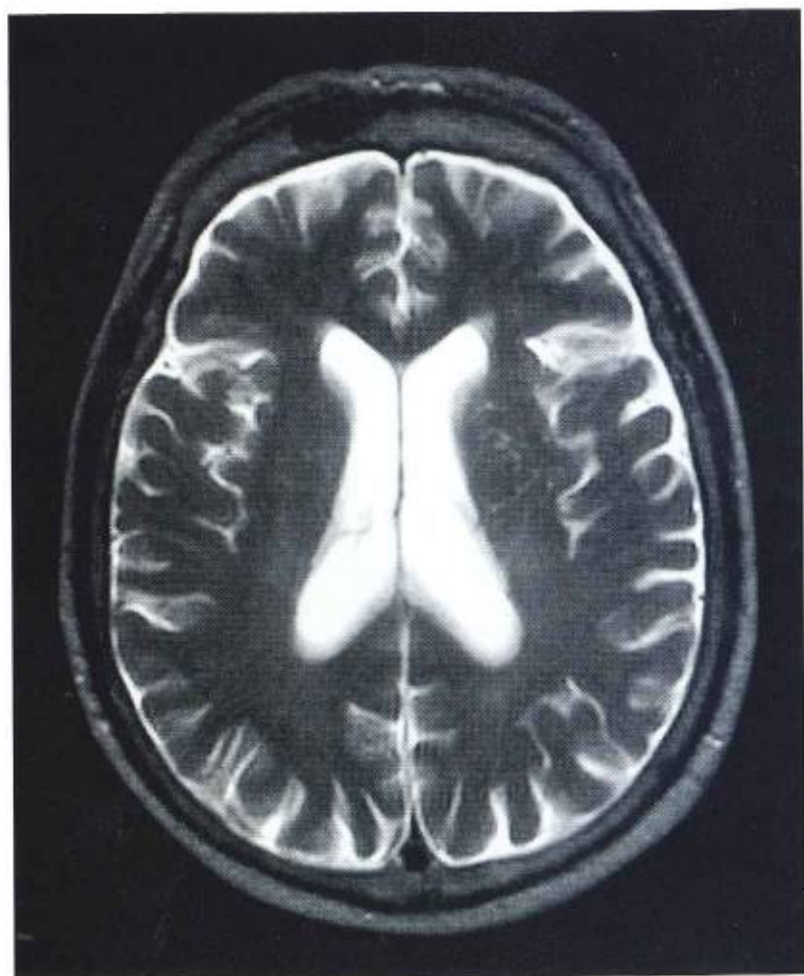

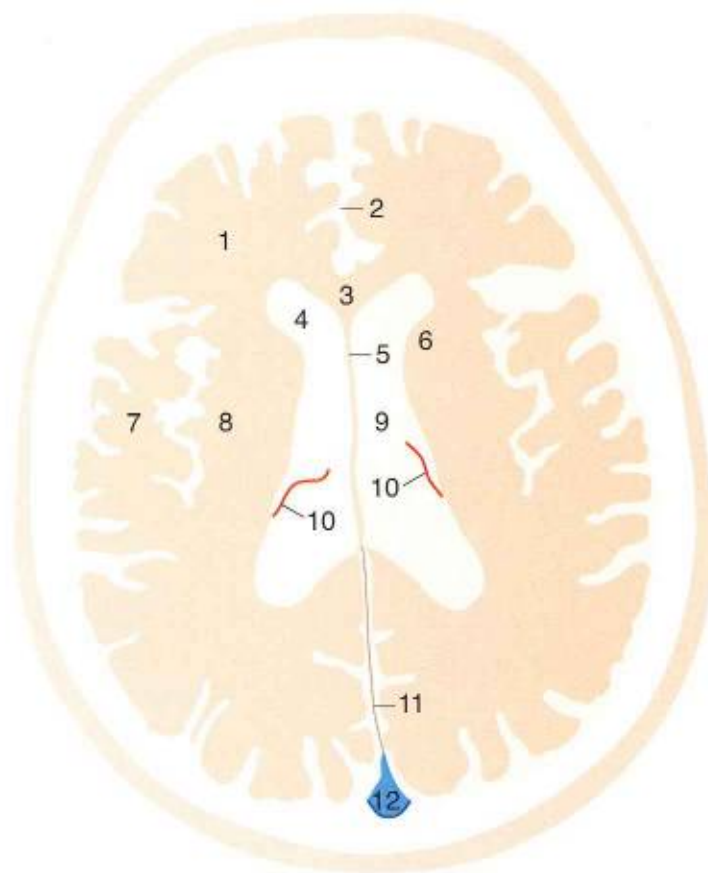

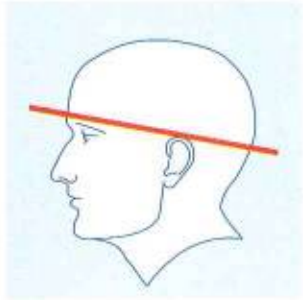

T2 weighted axial MR of the brain

- | | |
|--|---|
| 1 - Orbital gyri | 11 - Fornix |
| 2 - Longitudinal cerebral fissure and falx cerebri | 12 - Interventricular foramen (of Monro) |
| 3 - Forceps minor | 13 - Thalamus |
| 4 - Anterior cerebral artery | 14 - Branch of middle cerebral artery in lateral sulcus (Sylvian fissure) |
| 5 - Frontal horn of lateral ventricle | 15 - Internal cerebral vein |
| 6 - Frontal operculum | 16 - Lateral ventricle |
| 7 - Lateral fossa | 17 - Forceps major |
| 8 - Head of caudate nucleus | 18 - Occipital lobe |
| 9 - Septa pellucida | 19 - Superior sagittal sinus |
| 10 - Insular gyri | |

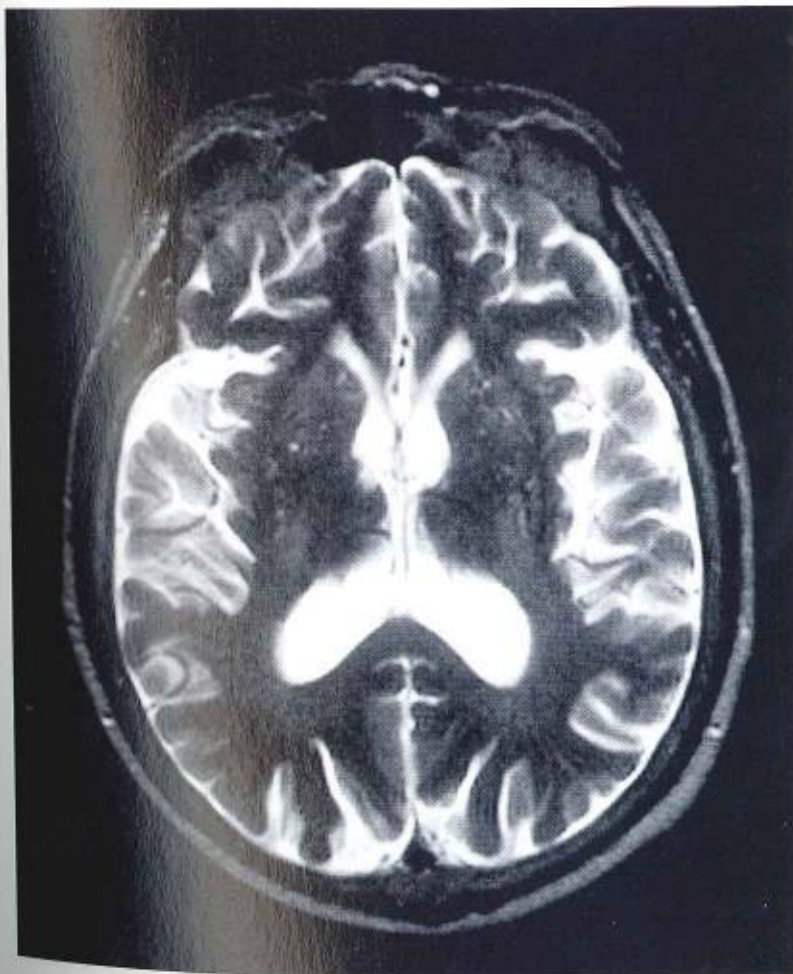

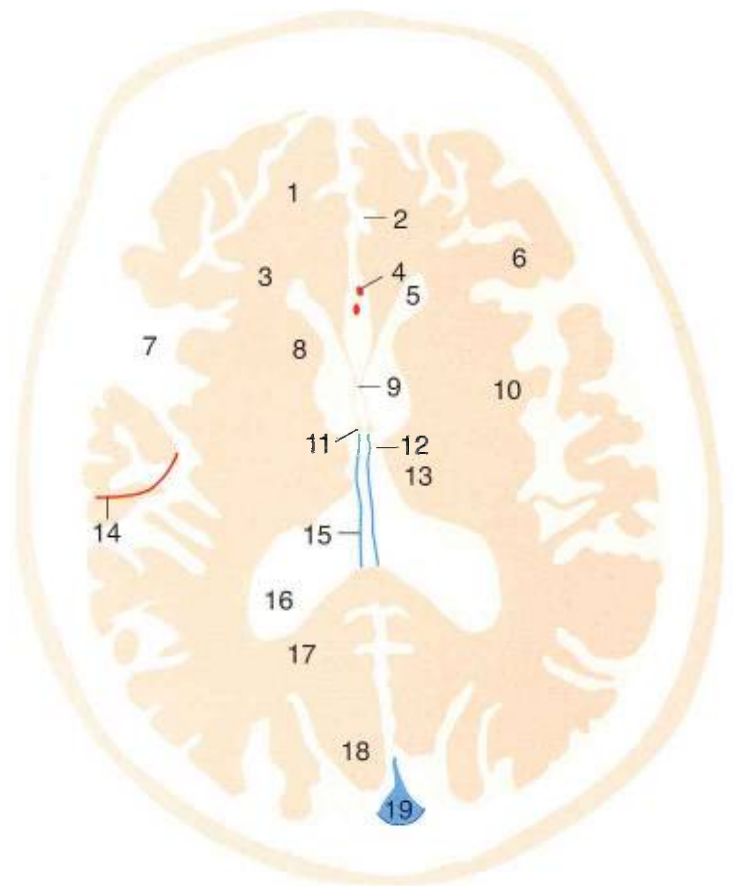

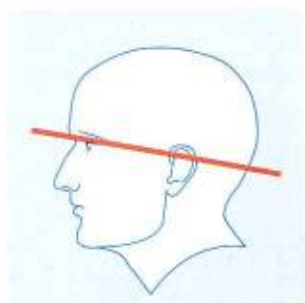

T2 weighted axial MR of the brain

- | | |
|---|---|
| 1 - Nasal cavity | 9 - Third ventricle |
| 2 - Eyeball | 10 - Insular gyri |
| 3 - Optic nerve | 11 - Internal cerebral vein |
| 4 - Gyrus rectus | 12 - Forceps major |
| 5 - Anterior cerebral artery | 13 - Trigone of lateral ventricle
(collateral trigone) |
| 6 - Temporal operculum | 14 - Straight sinus |
| 7 - Lateral sulcus
(Sylvian fissure) | 15 - Superior sagittal sinus |
| 8 - Thalamus | |

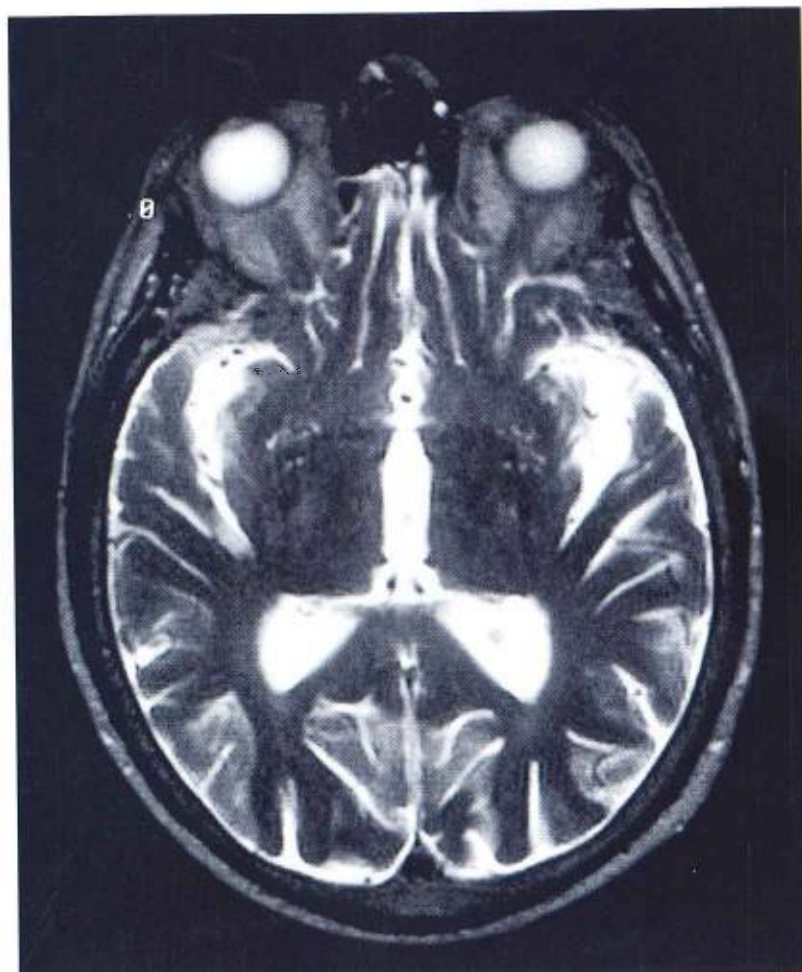

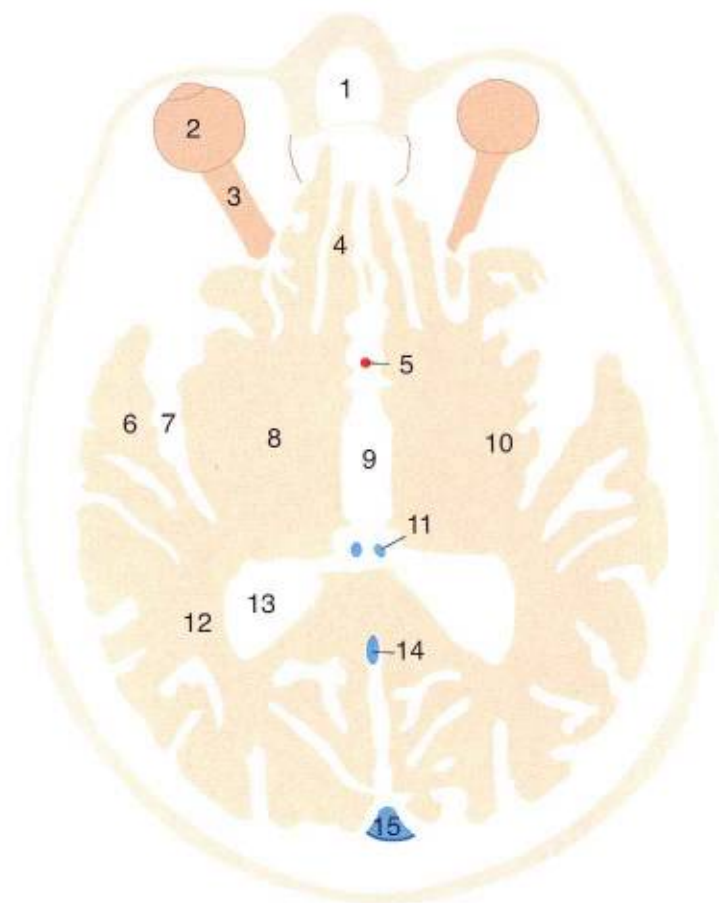

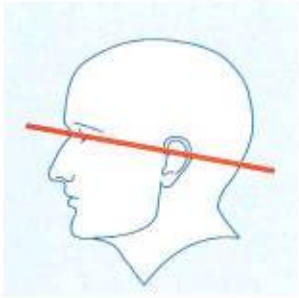

T2 weighted axial MR of the brain

- | | |
|--|--|
| 1 - Nasal septum | 14 - Cisterna ambiens |
| 2 - Eyeball | 15 - Cisterna of great cerebral vein |
| 3 - Orbit | 16 - Trigone of lateral ventricle (collateral trigone) |
| 4 - Ethmoidal air cells | 17 - Great cerebral vein (of Galen) |
| 5 - Optic nerve | 18 - Straight sinus |
| 6 - Gyrus rectus | 19 - Calcarine fissure |
| 7 - Temporal lobe | 20 - Calcar avis |
| 8 - Middle cerebral artery | 21 - Occipital horn of lateral ventricle |
| 9 - Interpeduncular fossa and cisterna | 22 - Superior sagittal sinus |
| 10 - Anterior cerebral artery | |
| 11 - Optic tract | |
| 12 - Mesencephalon | |
| 13 - Posterior cerebral artery | |

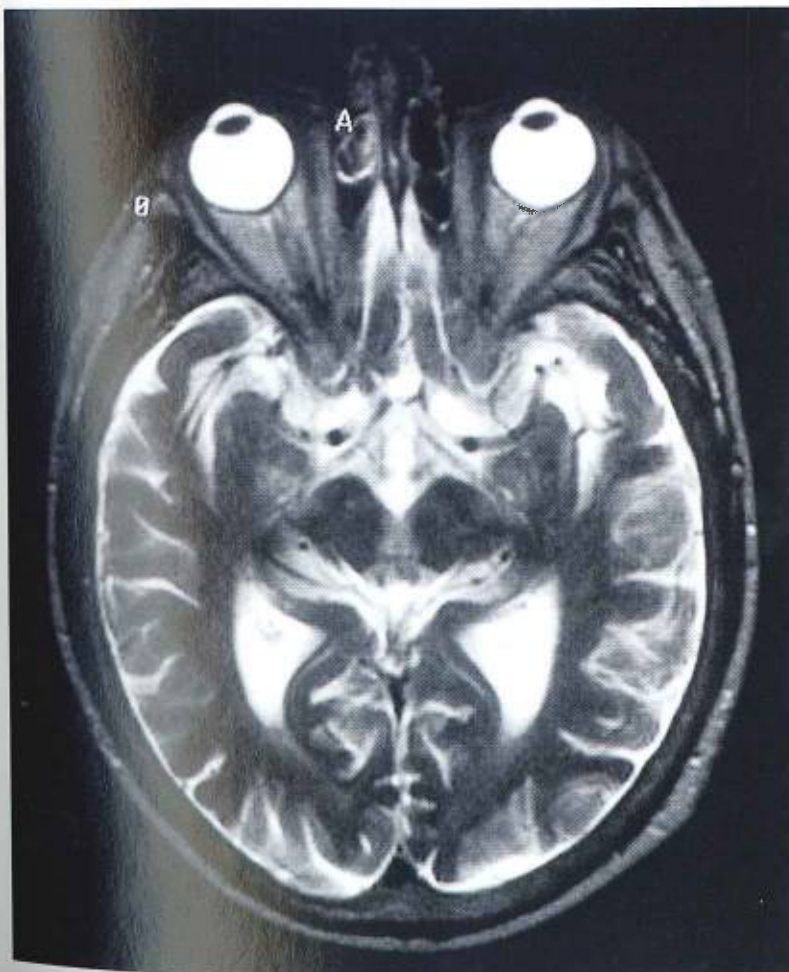

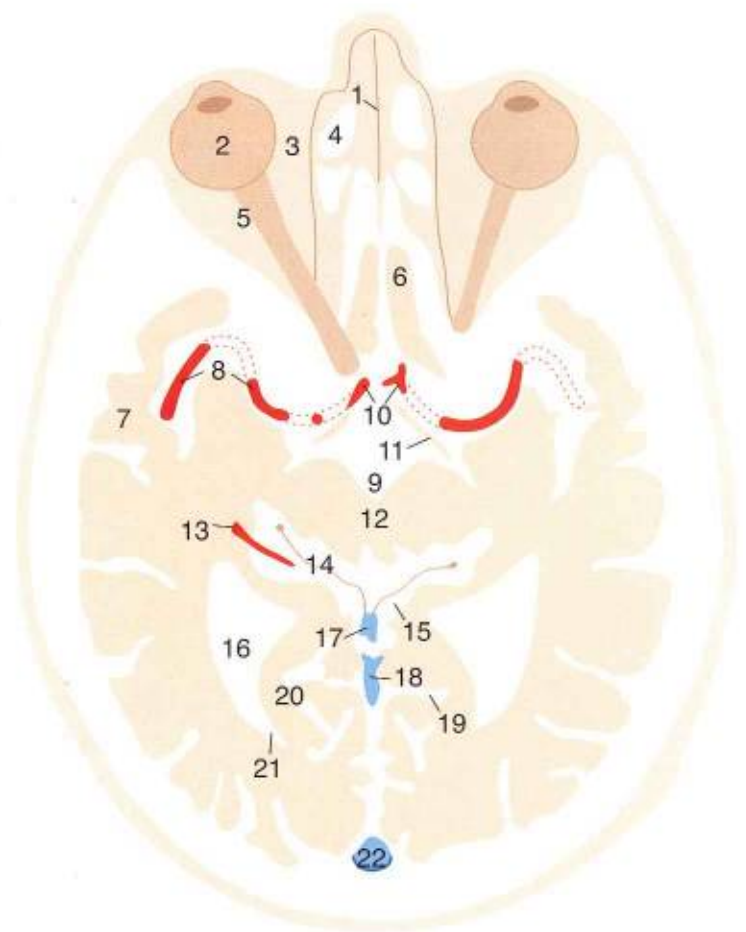

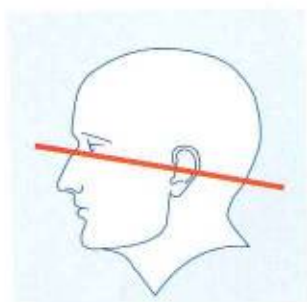

T2 weighted axial MR of the brain

- | | |
|---|---|
| 1 - Nasal septum | 10 - Crus cerebri |
| 2 - Ethmoidal air cells | 11 - Temporal horn of lateral ventricle |
| 3 - Eyeball | 12 - Cisterna ambiens |
| 4 - Orbit | 13 - Tectum of mesencephalon |
| 5 - Sphenoidal sinus | 14 - Cisterna of great cerebral vein |
| 6 - Internal carotid artery | 15 - Great cerebral vein (of Galen) |
| 7 - Suprasellar cisterna and infundibulum | 16 - Optic radiation |
| 8 - Dorsum sellae | 17 - Superior sagittal sinus |
| 9 - Interpeduncular fossa and cisterna | |

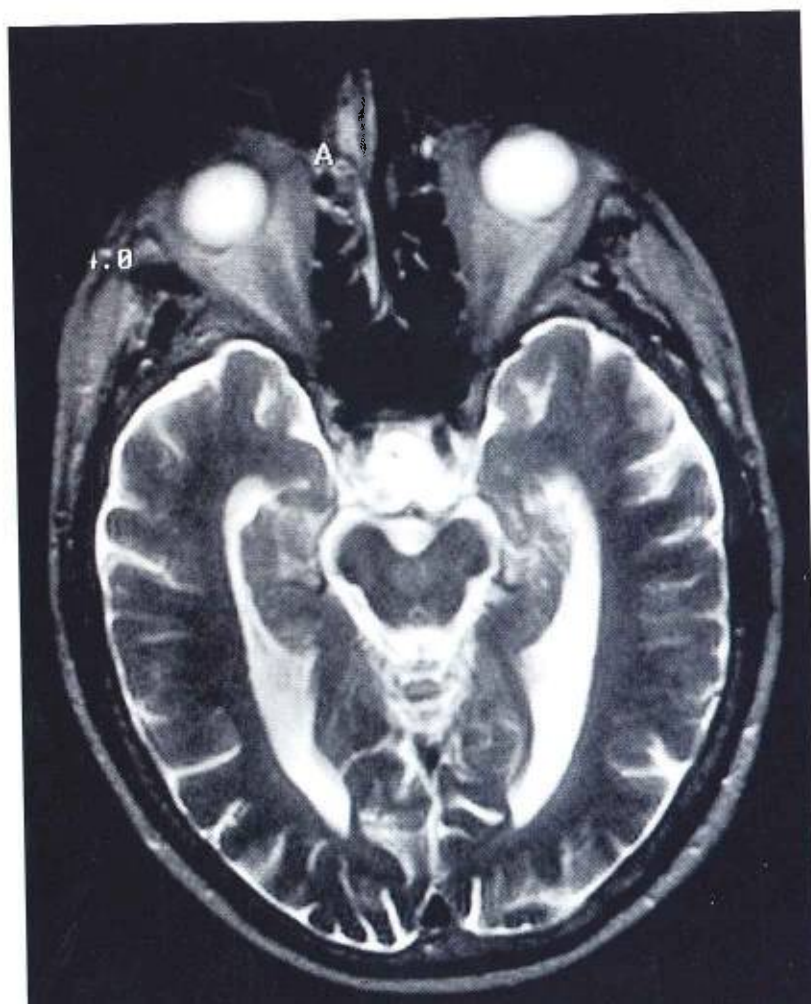

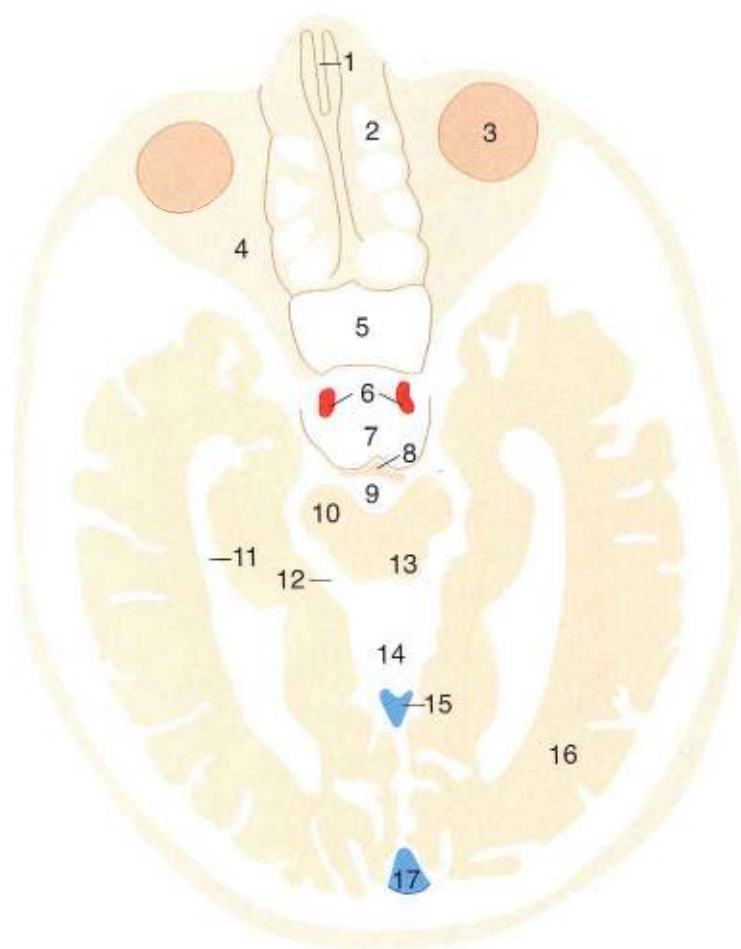

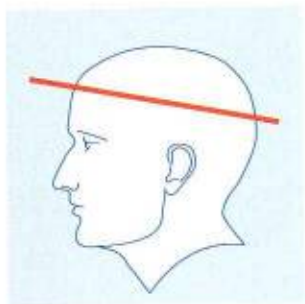

T1 weighted axial MR of the brain

- | | |
|--------------------------------------|--|
| 1 - Scalp | 11 - Interthalamic adhesion |
| 2 - Outer table of skull bone | 12 - Temporal lobe |
| 3 - Diploë | 13 - Trigone of lateral ventricle (collateral trigone) |
| 4 - Frontal lobe | 14 - Splenium of corpus callosum |
| 5 - Temporalis muscle | 15 - Inferior sagittal sinus and straight sinus |
| 6 - Lateral sulcus (Sylvian fissure) | 16 - Occipital lobe |
| 7 - Frontal operculum | 17 - Superior sagittal sinus |
| 8 - Temporal operculum | |
| 9 - Insula | |
| 10 - Third ventricle | |

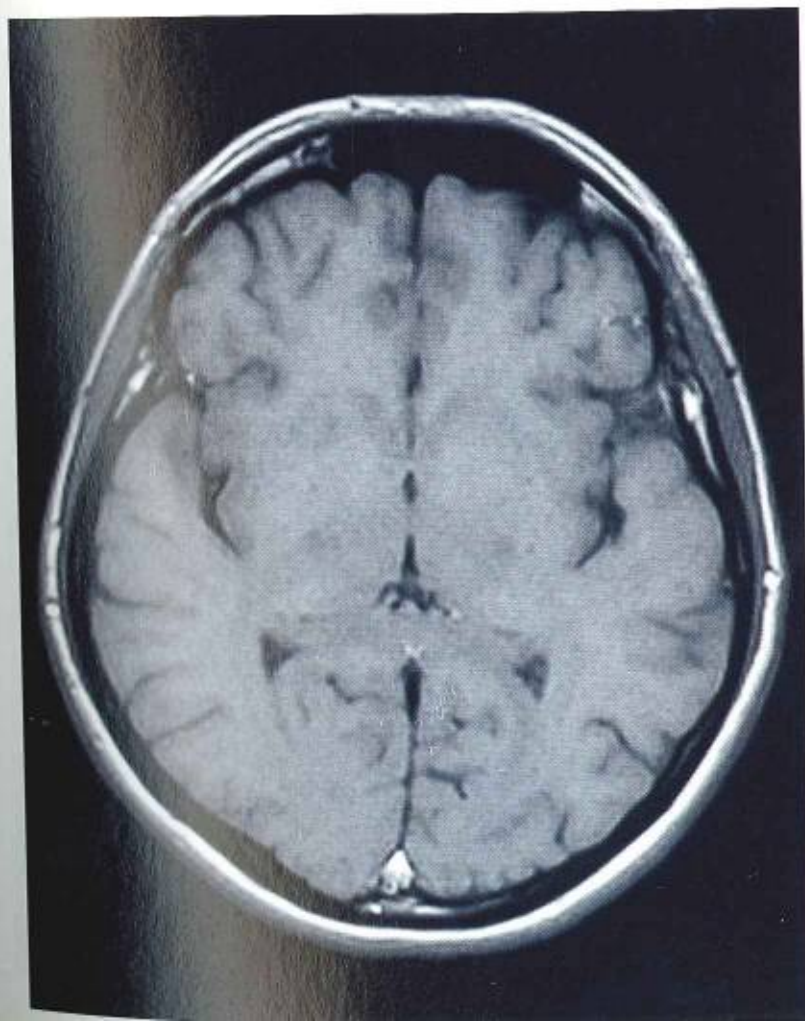

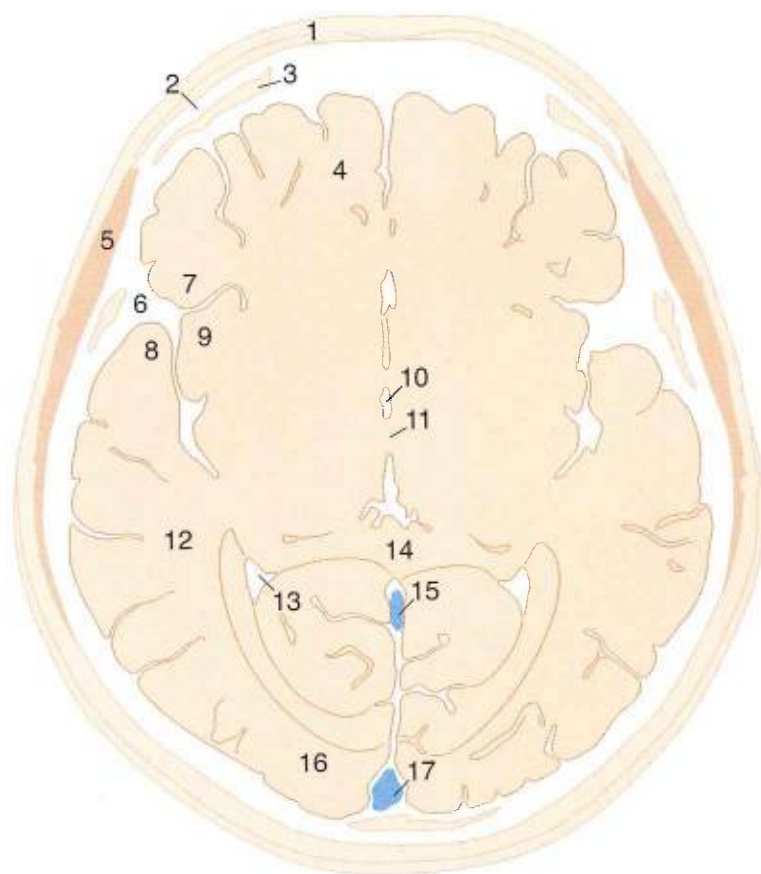

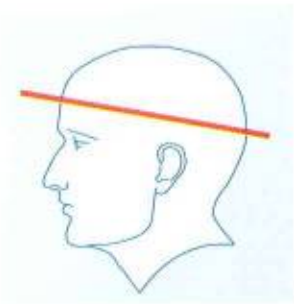

T1 weighted axial MR of the brain

- | | |
|---|--|
| 1 - Orbit | 10 - Optic radiation
(geniculo-cortical tract of Gratiolet) |
| 2 - Frontal lobe | 11 - Calcar avis |
| 3 - Temporalis muscle | 12 - Calcarine fissure |
| 4 - Anterior cerebral artery | 13 - Internal cerebral vein |
| 5 - Temporal operculum | 14 - Straight sinus |
| 6 - Lateral sulcus
(Sylvian fissure) | 15 - Trigone of lateral ventricle
(collateral trigone) |
| 7 - Third ventricle | 16 - Superior sagittal sinus |
| 8 - Hypothalamus | |
| 9 - Posterior commissure | |

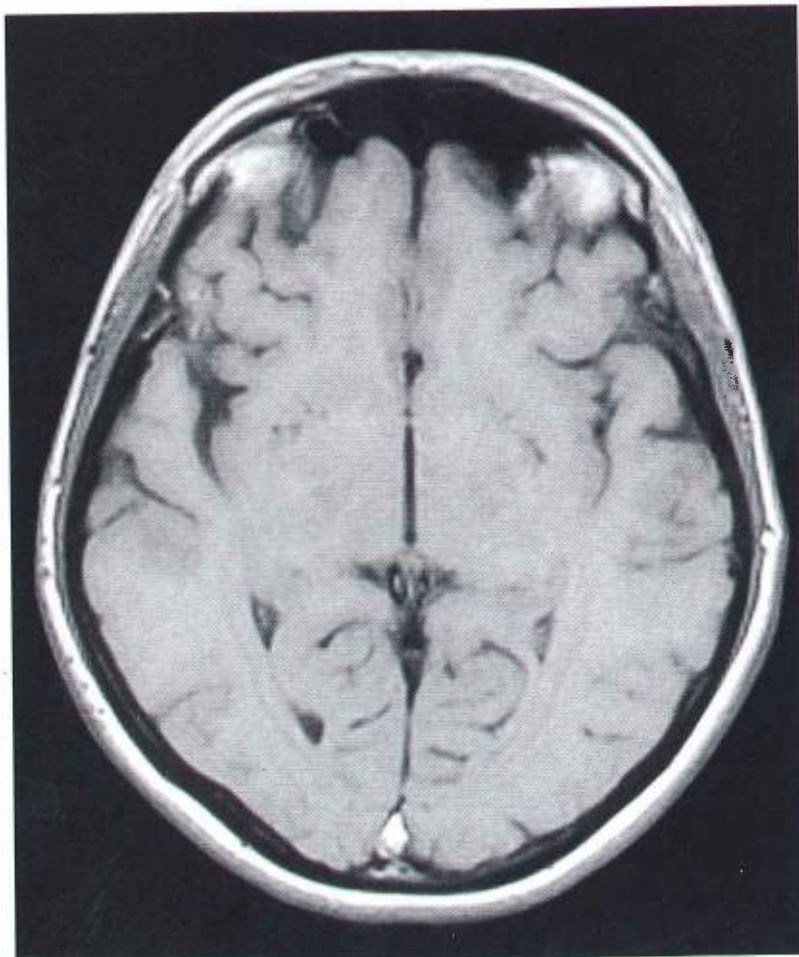

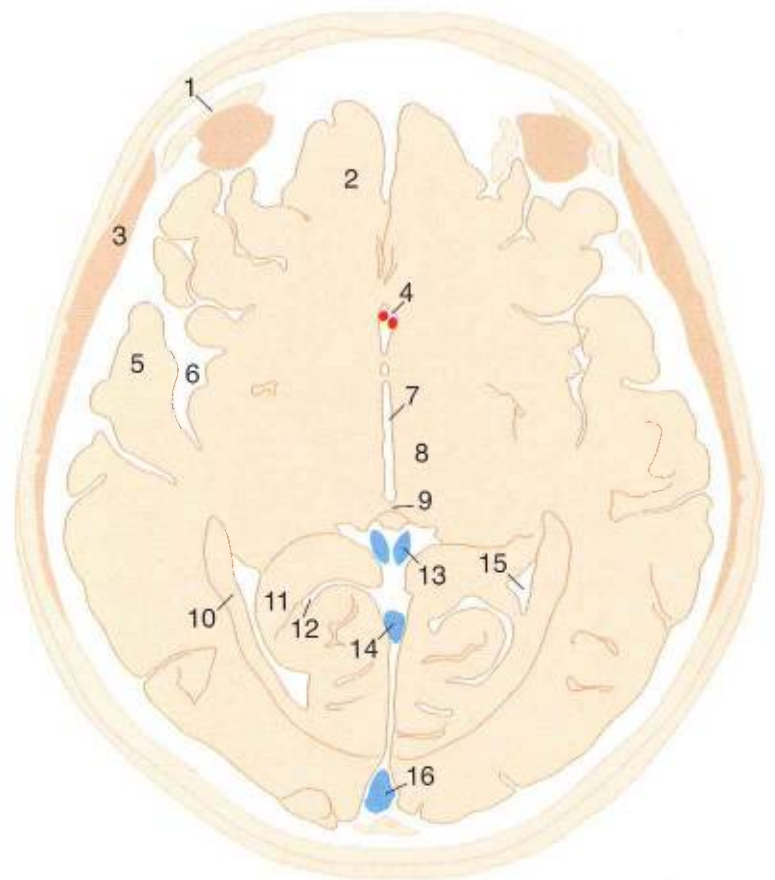

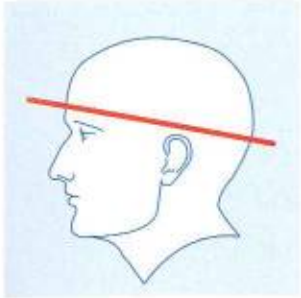

T1 weighted axial MR of the brain

- | | |
|-----------------------|------------------------------------|
| 1 - Orbit | 8 - Superior colliculus (midbrain) |
| 2 - Gyrus rectus | 9 - Internal cerebral vein |
| 3 - Temporalis muscle | 10 - Occipital lobe |
| 4 - Optic tract | 11 - Straight sinus |
| 5 - Hypothalamus | 12 - Superior sagittal sinus |
| 6 - Crus cerebri | |
| 7 - Cerebral aqueduct | |

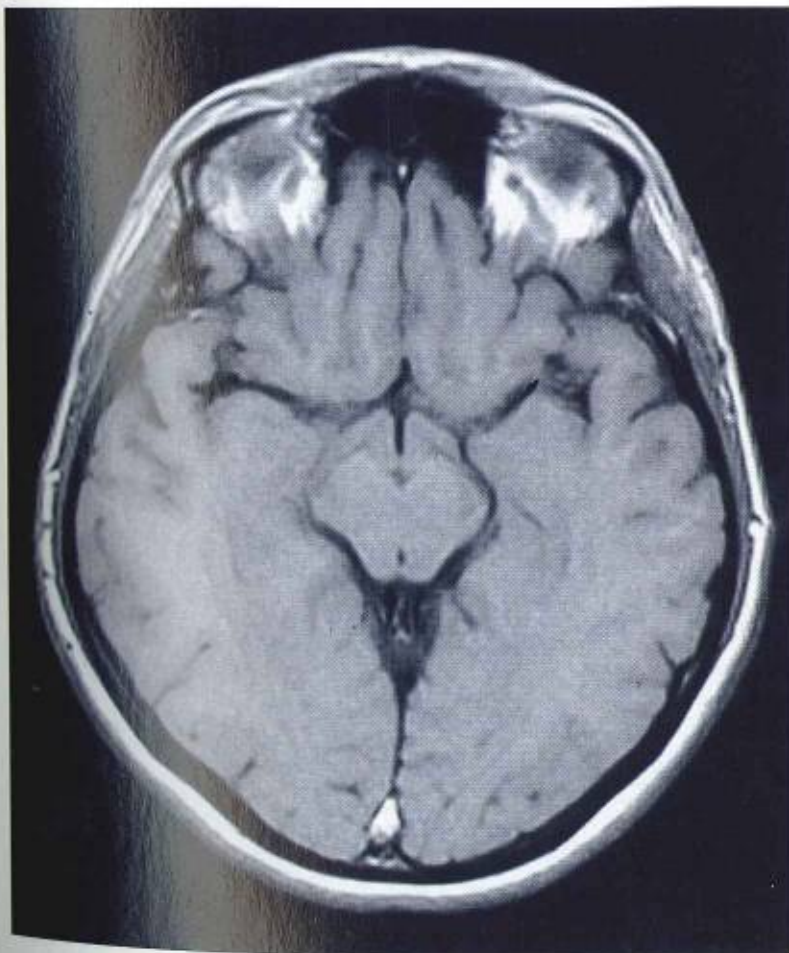

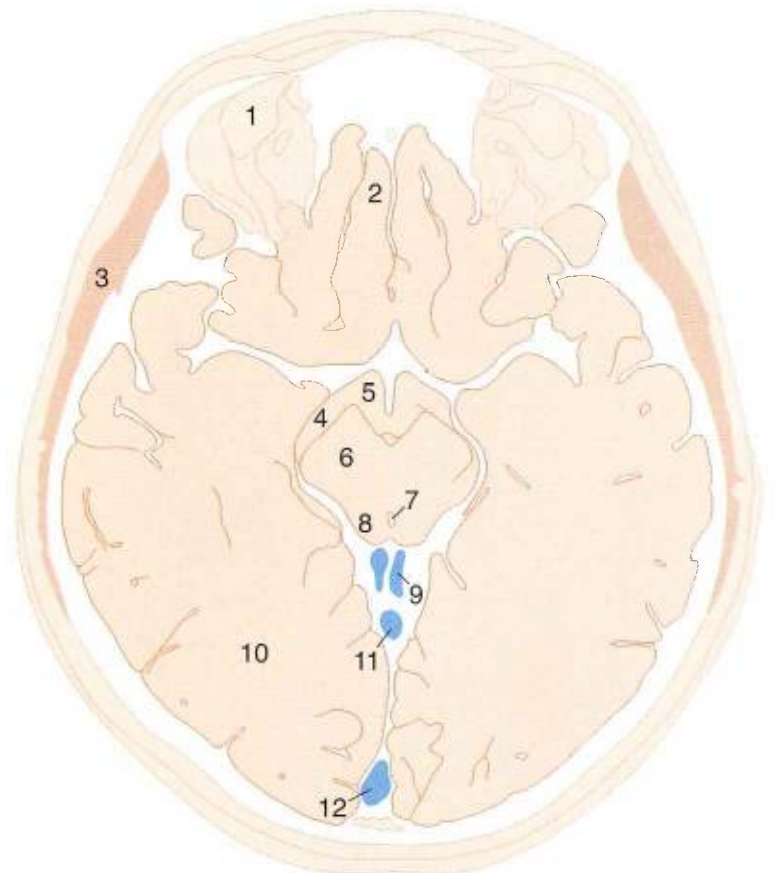

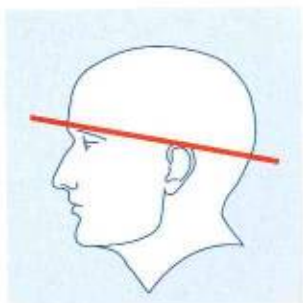

T1 weighted axial MR of the brain

- | | |
|------------------------------|------------------------------|
| 1 - Eyeball | 8 - Temporal lobe |
| 2 - Nasal cavity | 9 - Interpeduncular fossa |
| 3 - Orbit | 10 - Crus cerebri |
| 4 - Gyrus rectus | 11 - Cerebral aqueduct |
| 5 - Superior ophthalmic vein | 12 - Cerebellum |
| 6 - Optic chiasma | 13 - Occipital lobe |
| 7 - Infundibulum | 14 - Superior sagittal sinus |

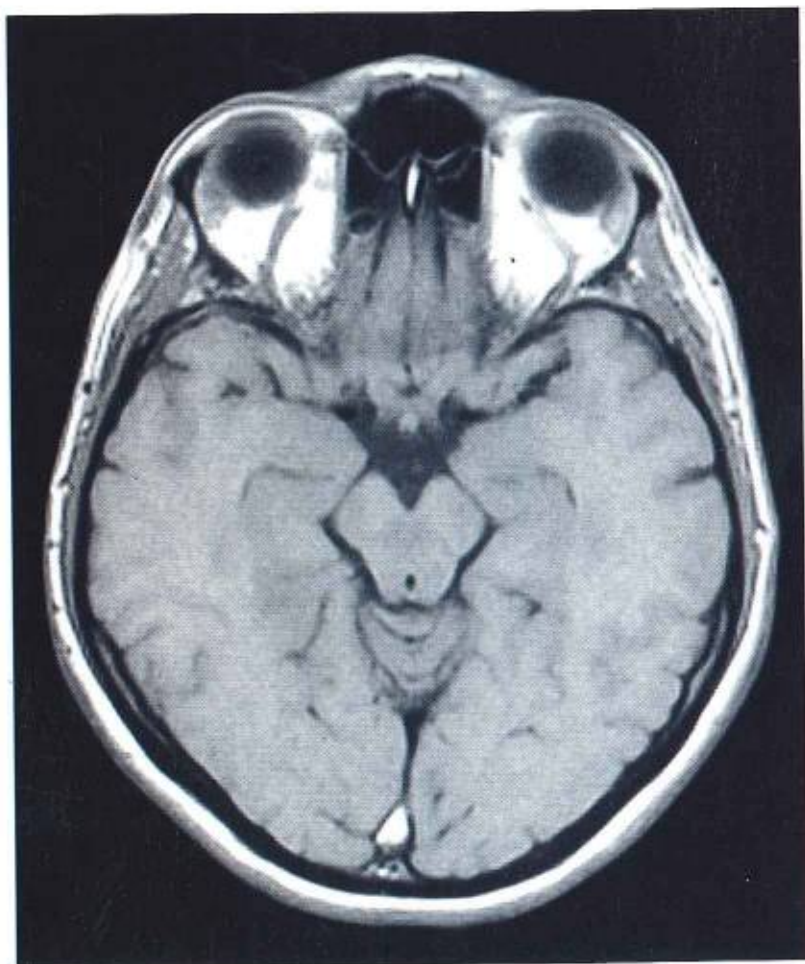

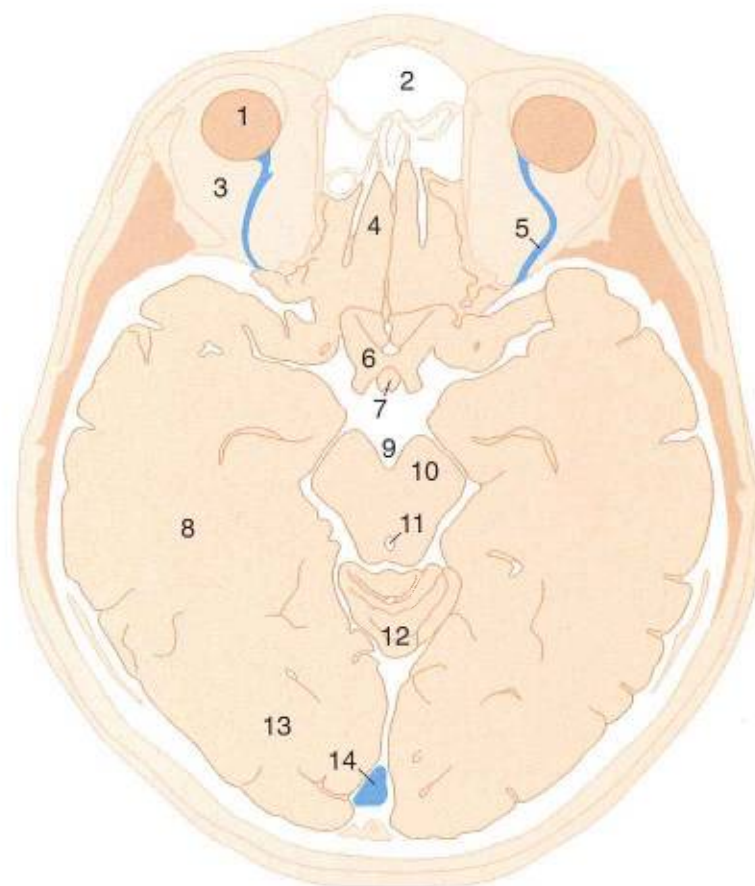

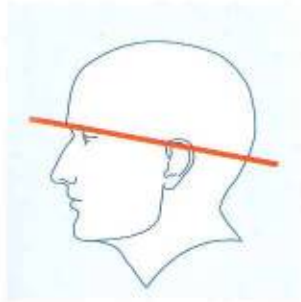

T1 weighted axial MR of the brain

- | | |
|------------------------|---------------------------|
| 1 - Eyeball | 7 - Ophthalmic artery |
| 2 - Nasal cavity | 8 - Sella turcica |
| 3 - Optic nerve | 9 - Pons |
| 4 - Sphenoidal sinus | 10 - Fourth ventricle |
| 5 - Extraocular muscle | 11 - Vermis of cerebellum |
| 6 - Temporal lobe | 12 - Occipital lobe |

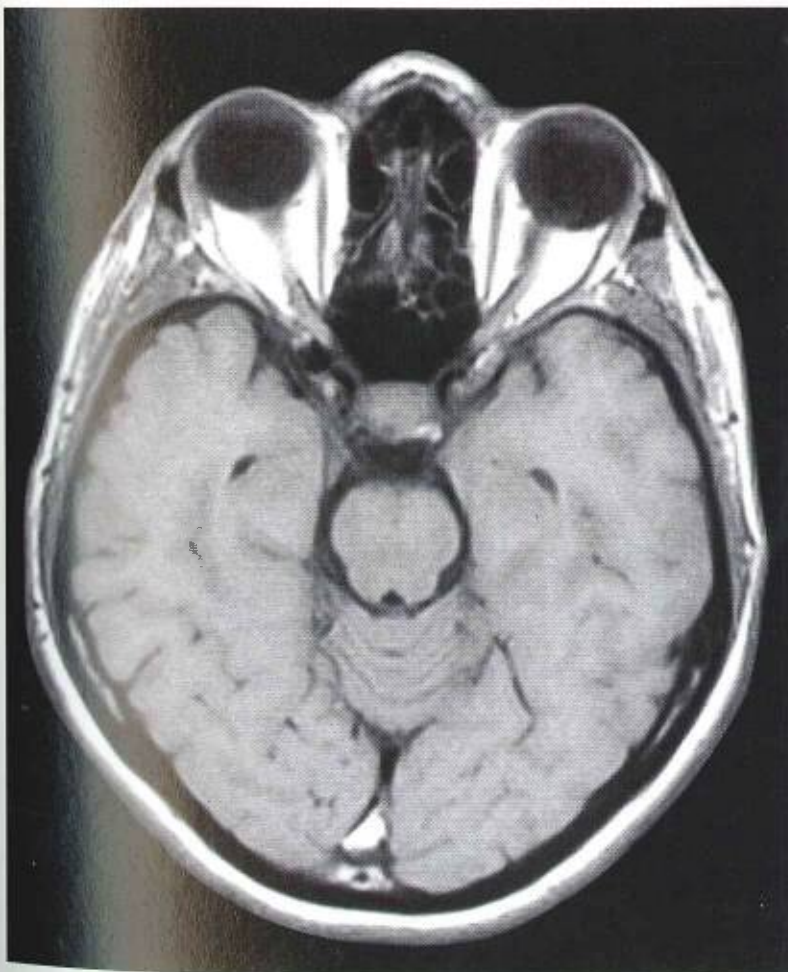

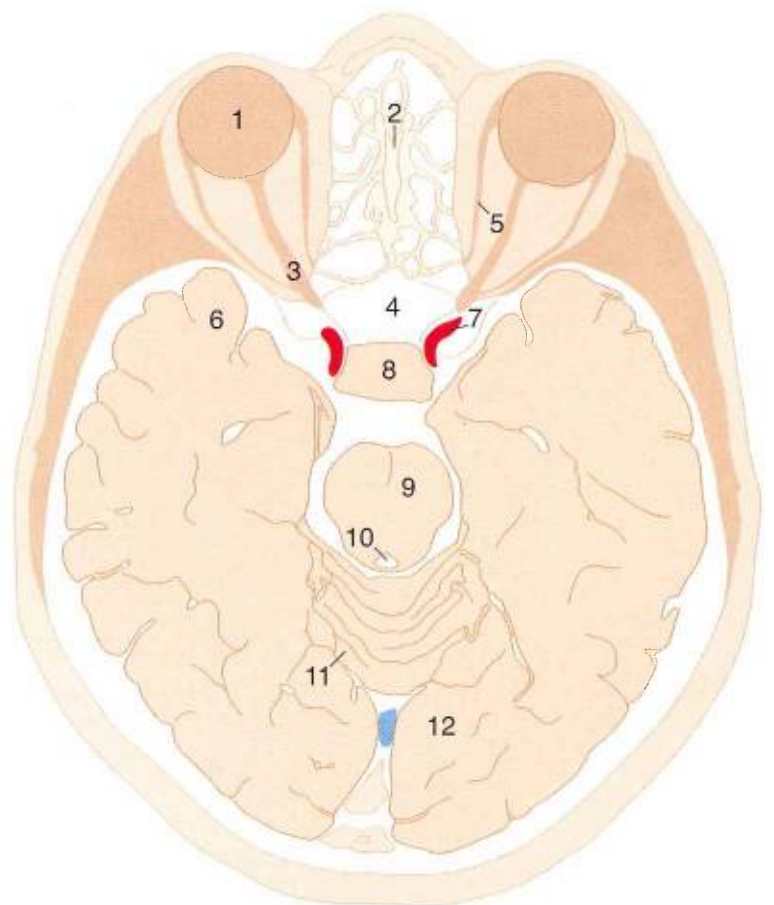

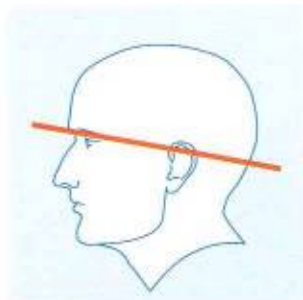

T1 weighted axial MR of the brain

- | | |
|--|------------------------------|
| 1 - Lens of the eye | 9 - Internal carotid artery |
| 2 - Nasal septum | 10 - Dorsum sellae |
| 3 - Rectus lateralis muscle | 11 - Pons |
| 4 - Rectus medialis muscle | 12 - Cisterna ambiens |
| 5 - Spheno-ethmoidal recess | 13 - Pinna of the ear |
| 6 - Sphenoidal sinus | 14 - Fourth ventricle |
| 7 - Temporal pole | 15 - Vermis of cerebellum |
| 8 - Sella turcica and
pituitary gland | 16 - Superior sagittal sinus |
| | 17 - Occipital lobe |

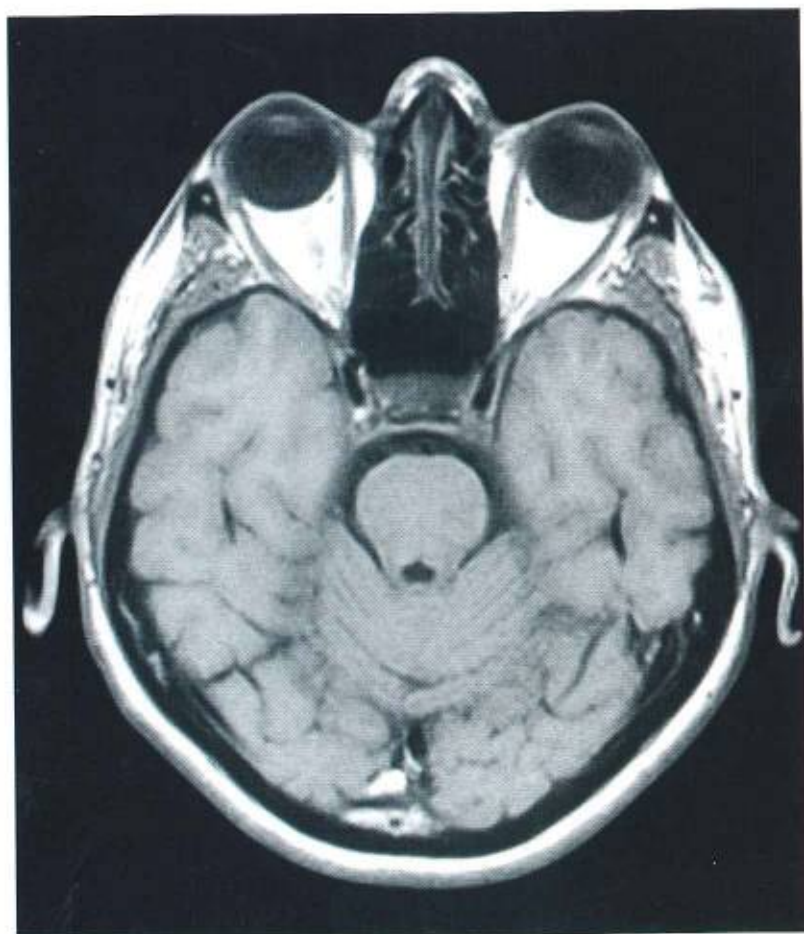

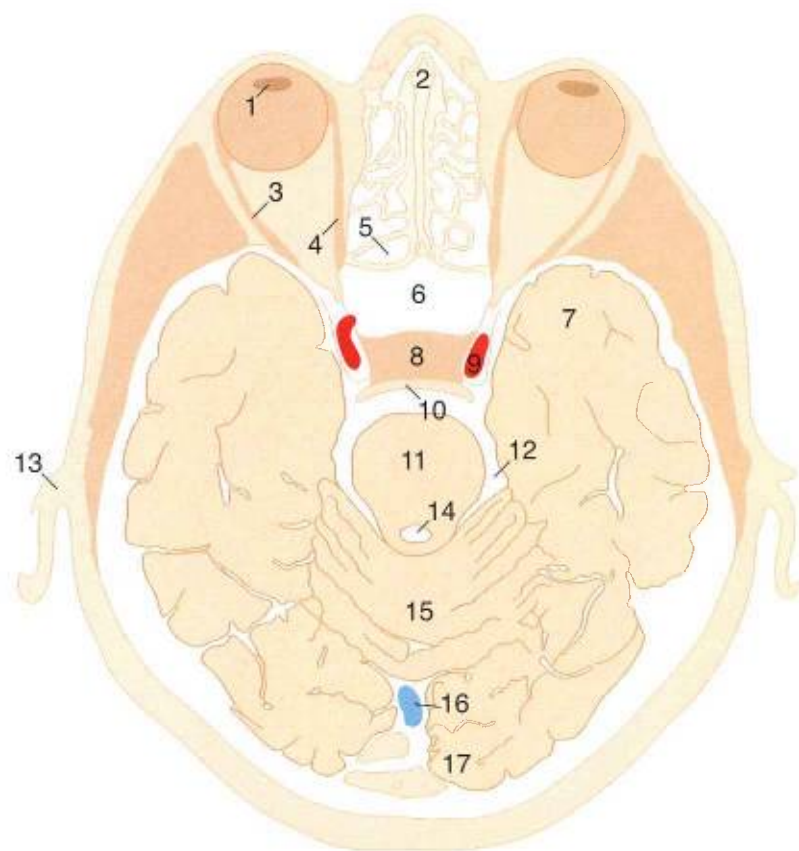

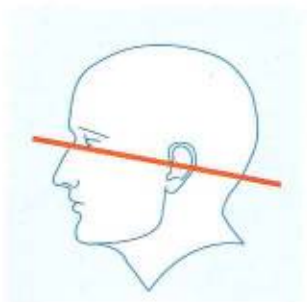

T1 weighted axial MR of the brain

- | | |
|-----------------------------|--|
| 1 - Eyeball | 11 - Middle cerebellar peduncle (brachium pontis) |
| 2 - Orbit | 12 - Fourth ventricle |
| 3 - Ethmoidal air cells | 13 - Pinna of the ear |
| 4 - Temporal pole | 14 - Cerebellar hemisphere |
| 5 - Sphenoidal sinus | 15 - Vermis of cerebellum |
| 6 - Internal carotid artery | 16 - Confluence of venous sinuses (torcular Herophili) |
| 7 - Clivus | 17 - Internal occipital protuberance |
| 8 - Basilar artery | |
| 9 - Trigeminal nerve | |
| 10 - Pons | |

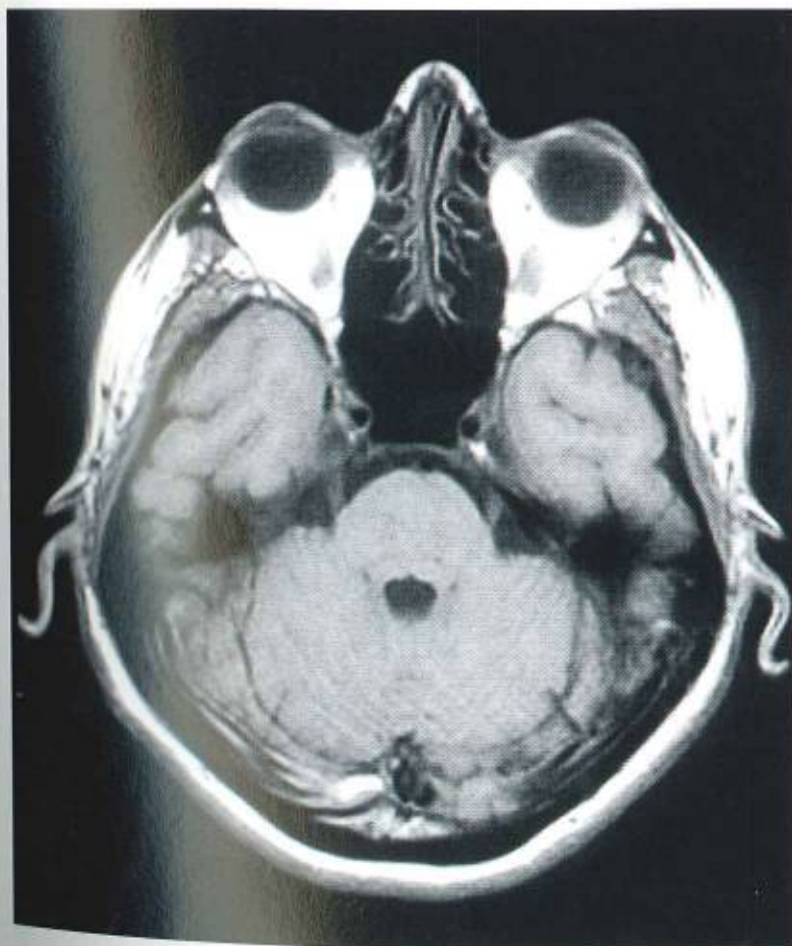

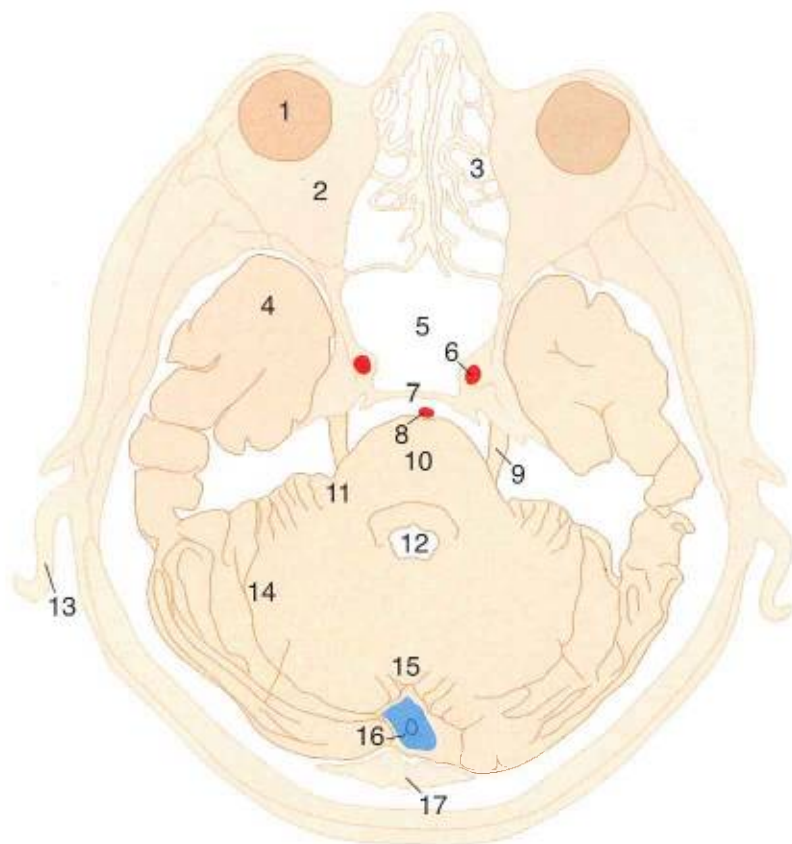

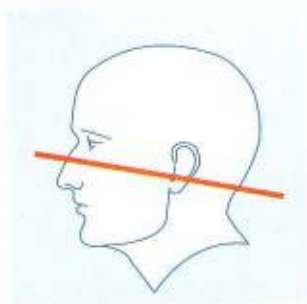

T1 weighted axial MR of the brain

- | | |
|------------------------------|-------------------------------|
| 1 - Nasal septum | 9 - Petrous temporal bone |
| 2 - Nasolacrimal duct | 10 - Prepontine cisterna |
| 3 - Zygomatic bone | 11 - Concha of ear |
| 4 - Maxillary sinus | 12 - Pons |
| (of Highmore) | 13 - Fourth ventricle |
| 5 - Lateral pterygoid muscle | 14 - Cerebellar hemisphere |
| 6 - Sphenoidal sinus | 15 - Vermis of cerebellum |
| 7 - Auditory tube | 16 - Internal occipital crest |
| 8 - Internal carotid artery | |





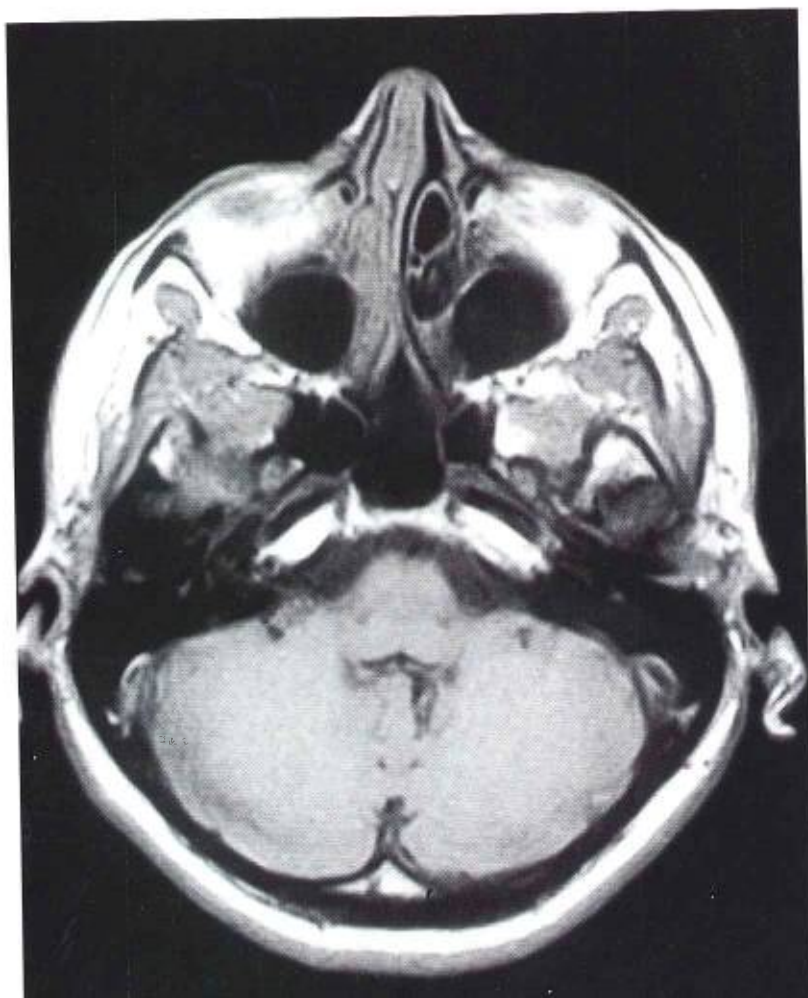

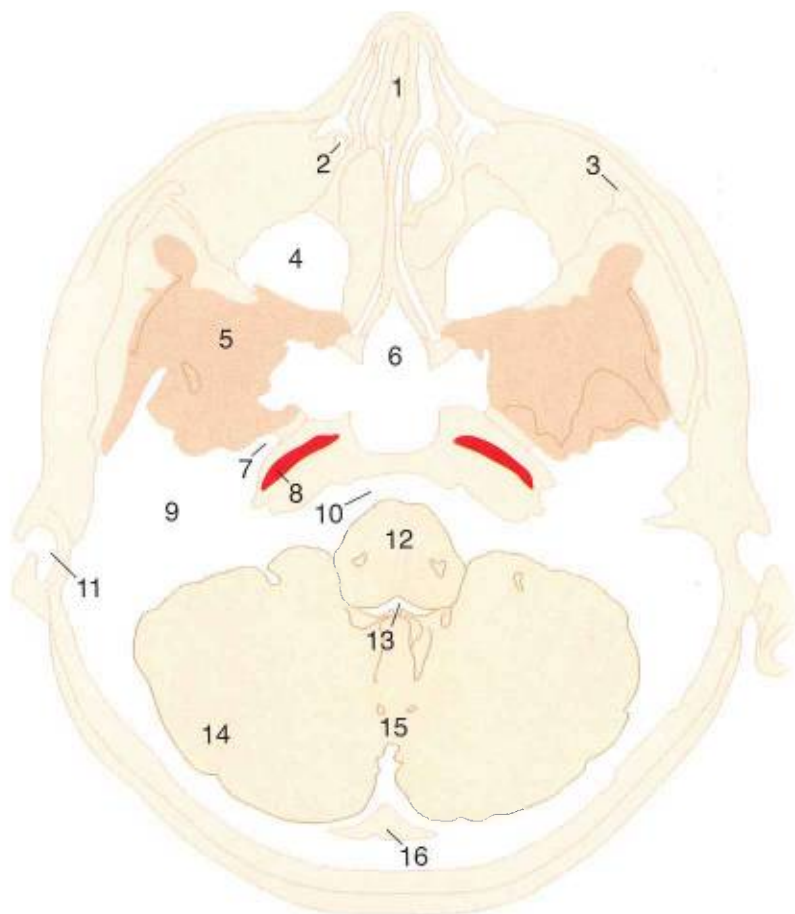

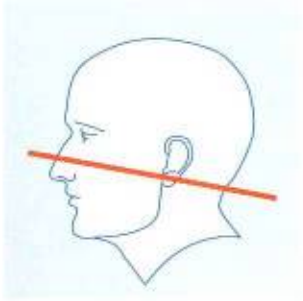

T1 weighted axial MR of the brain

- | | |
|-----------------------------------|-----------------------------------|
| 1 - Nasal septum | 10 - Longus capitis muscle |
| 2 - Inferior nasal concha | 11 - Auditory tube |
| 3 - Nasolacrimal duct | 12 - Internal carotid artery |
| 4 - Middle nasal concha | 13 - Occipital bone, basilar part |
| 5 - Maxillary sinus (of Highmore) | 14 - Mastoid air cells |
| 6 - Masseter muscle | 15 - External acoustic meatus |
| 7 - Lateral pterygoid muscle | 16 - Medulla oblongata |
| 8 - Tensor veli palatini muscle | 17 - Tonsilla of cerebellum |
| 9 - Head of mandible | 18 - Vermis of cerebellum |

