HEAD



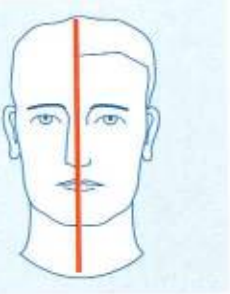

Sagittal MR of brain

- | | |
|---|---|
| 1 - Skull bone | 19 - Sphenoidal sinus |
| 2 - Subdural and
subarachnoid spaces | 20 - Pituitary gland
and sella turcica |
| 3 - Cortical vein | 21 - Optic chiasma in
suprasellar cisterna |
| 4 - Medial frontal gyrus | 22 - Interpeduncular fossa |
| 5 - Paracentral lobule | 23 - Tectum of mesencephalon |
| 6 - Cingulate gyrus | 24 - Tentorium cerebelli |
| 7 - Cingulate sulcus | 25 - Calcarine fissure |
| 8 - Precuneus | 26 - Basilar artery |
| 9 - Genu of corpus callosum | 27 - Pons |
| 10 - Trunk of corpus callosum | 28 - Fourth ventricle |
| 11 - Frontal sinus | 29 - Cuneus |
| 12 - Rostrum of corpus
callosum | 30 - Medulla oblongata |
| 13 - Lateral ventricle | 31 - Vermis of cerebellum
(arbor vitae) |
| 14 - Fornix | 32 - Confluence of venous
sinuses |
| 15 - Anterior cerebral artery | 33 - Cerebellomedullary
cistern |
| 16 - Thalamus | 34 - Spinal cord |
| 17 - Splenium of corpus
callosum | |
| 18 - Parieto-occipital sulcus | |

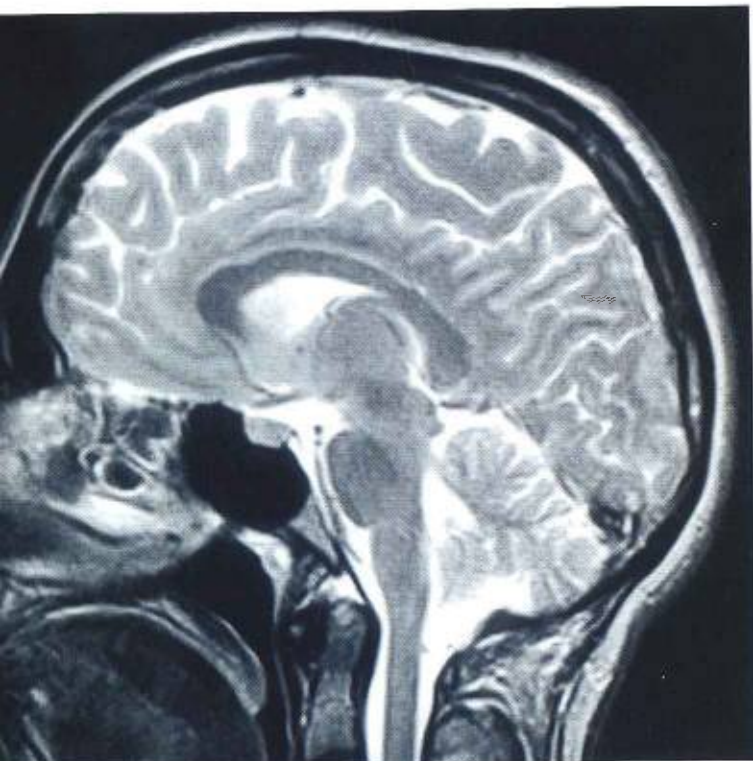

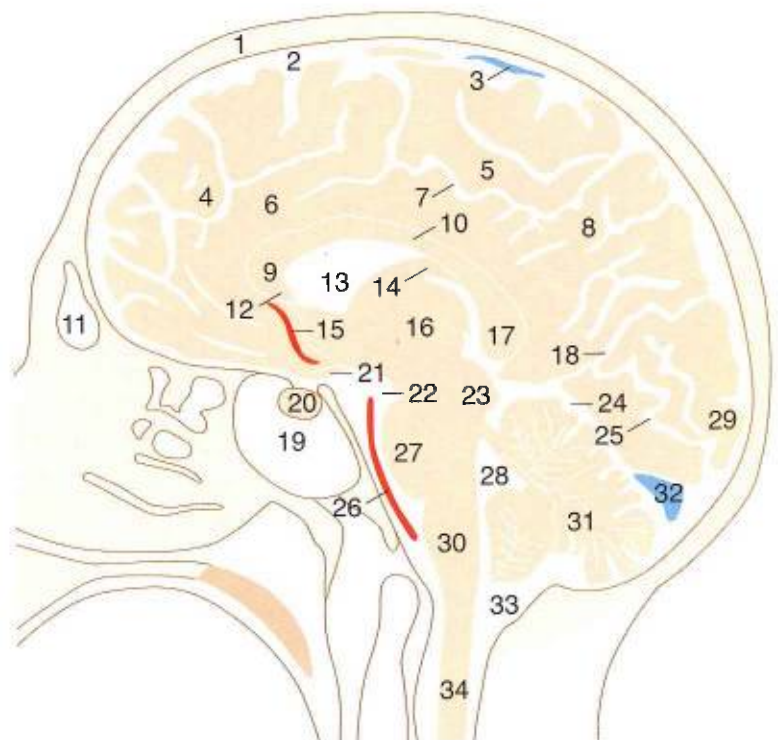

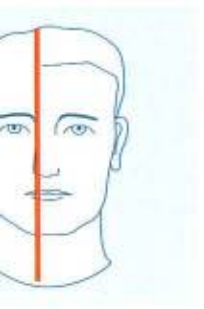

Sagittal MR of brain

- | | |
|--|---|
| 1 - Skull bone | 8 - Frontal sinus |
| 2 - Subdural and
subarachnoid spaces | 9 - Head of caudate nucleus |
| 3 - Frontal lobe | 10 - Thalamus |
| 4 - Frontal horn of
lateral ventricle | 11 - Parieto-occipital fissure |
| 5 - Corpus callosum | 12 - Cuneus |
| 6 - Body of lateral ventricle | 13 - Internal carotid artery
(intracavernous part) |
| 7 - Precuneus | 14 - Tentorium cerebelli |
| | 15 - Cerebellum |

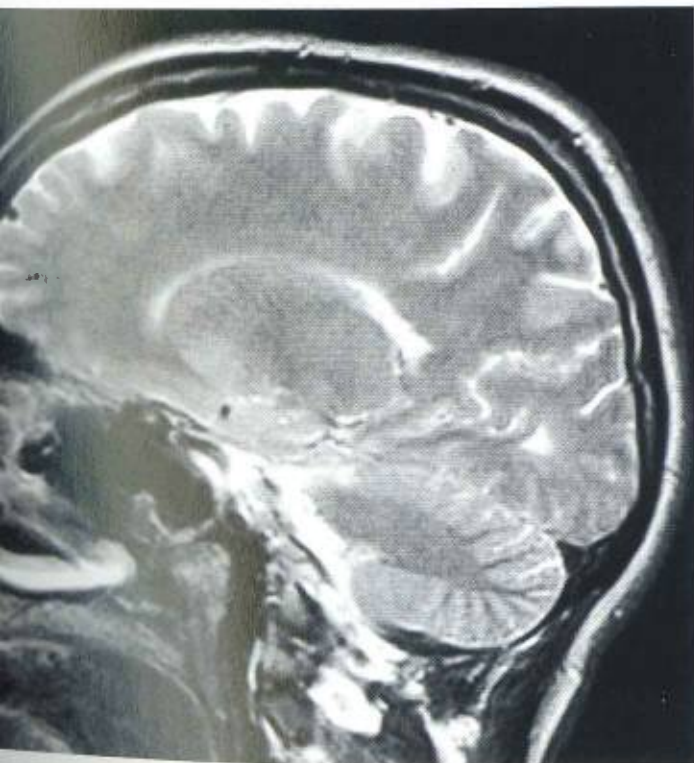

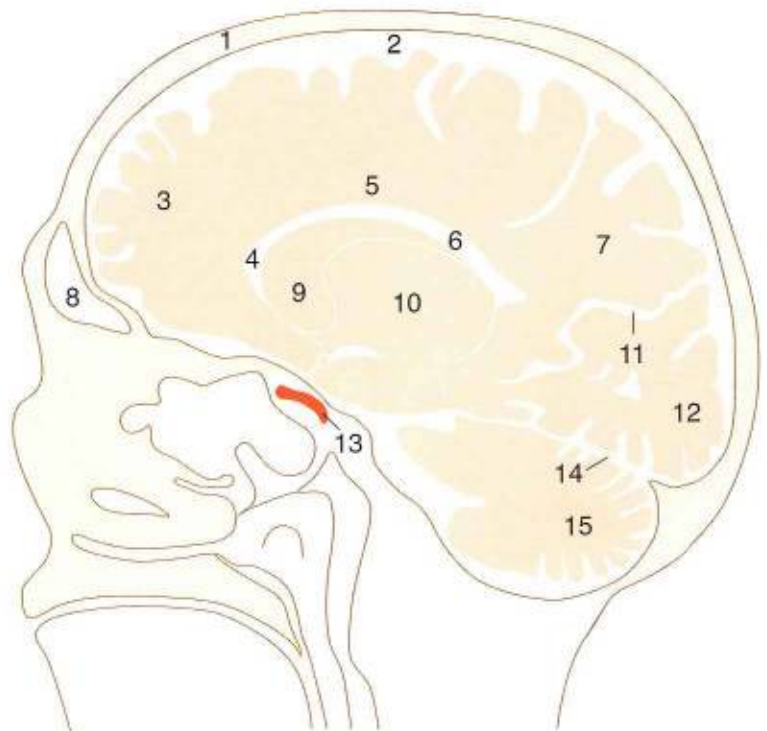

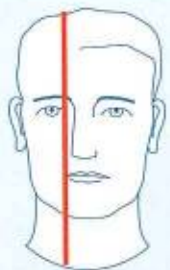

Sagittal MR of brain

- | | |
|---|--|
| 1 - Skull bone | 9 - Hippocampus |
| 2 - Subdural and
subarachnoid spaces | 10 - Choroid plexus of lateral
ventricle |
| 3 - Parietal lobe | 11 - Occipital lobe |
| 4 - Frontal lobe | 12 - White matter of
cerebellum (medulla) |
| 5 - Head of caudate nucleus | 13 - Gray matter of cerebellum
(cortex) |
| 6 - Body of lateral ventricle | |
| 7 - Orbit | |
| 8 - Temporal horn of lateral
ventricle | |

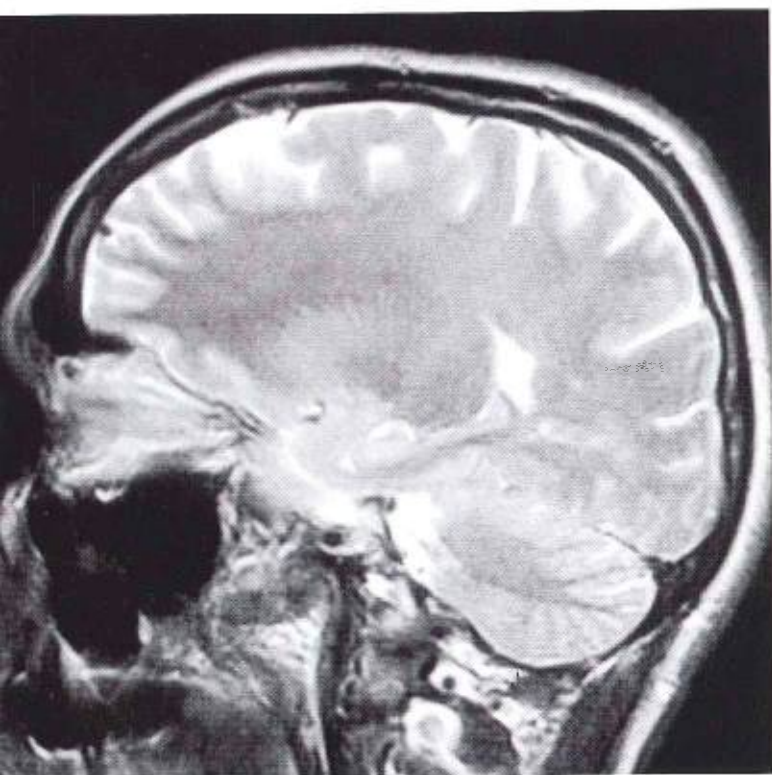

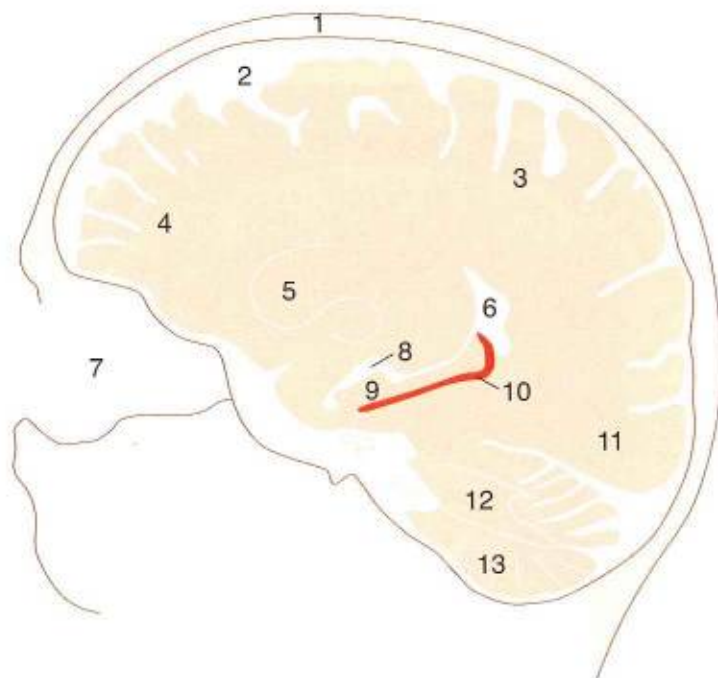

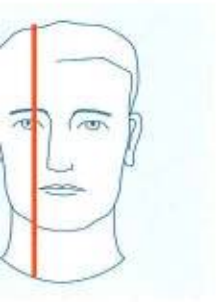

Sagittal MR of brain

- | | |
|---|---|
| 1 - Skull bone | 10 - Temporal pole |
| 2 - Subdural and
subarachnoid spaces | 11 - Temporal horn of lateral
ventricle |
| 3 - Parietal lobe | 12 - Hippocampus |
| 4 - Frontal lobe | 13 - Occipital horn of lateral
ventricle |
| 5 - Lentiform nucleus | 14 - Tentorium cerebelli |
| 6 - Tail of caudate nucleus | 15 - Cerebellum (cortex) |
| 7 - Eyeball | 16 - Cerebellum (medulla) |
| 8 - Rectus inferior muscle | |
| 9 - Optic nerve | |





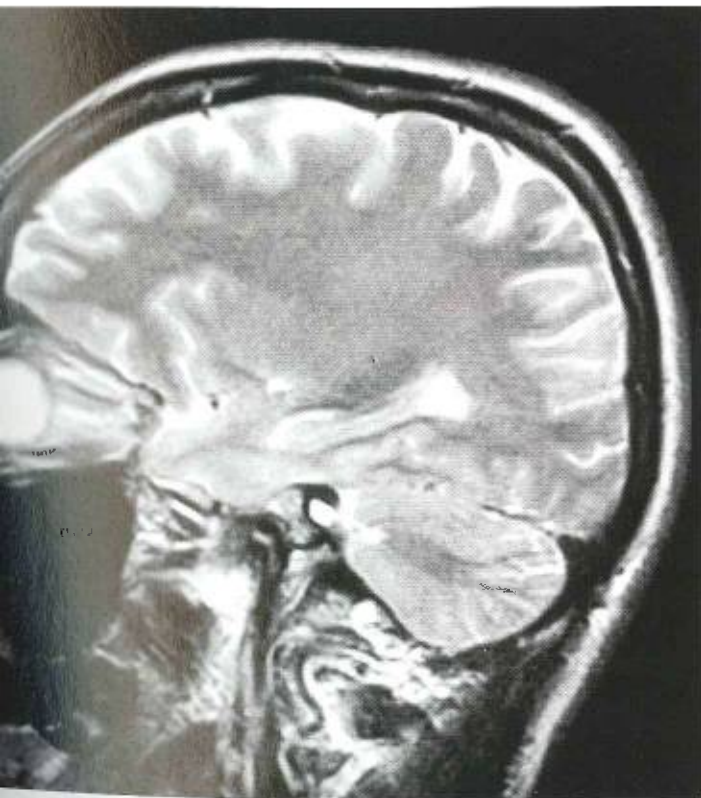

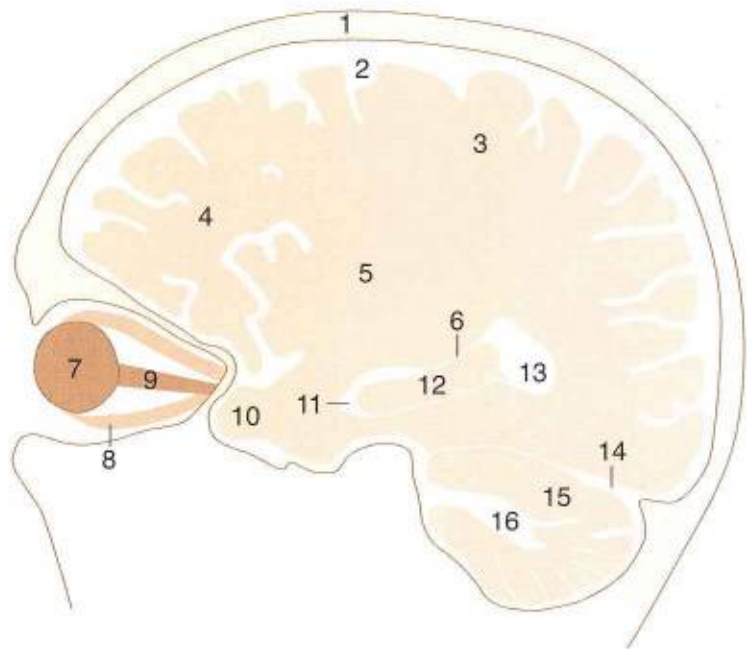

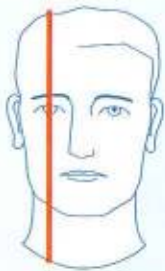

Sagittal MR of brain

- | | |
|---|--------------------------|
| 1 - Skull bone | 7 - Parietal lobe |
| 2 - Subdural and
subarachnoid spaces | 8 - Eyeball |
| 3 - Frontal lobe | 9 - Orbit (maxilla) |
| 4 - Frontal operculum | 10 - Temporal lobe |
| 5 - Lateral (Sylvian) sulcus | 11 - Occipital lobe |
| 6 - Insular gyri | 12 - Tentorium cerebelli |
| | 13 - Cerebellum |





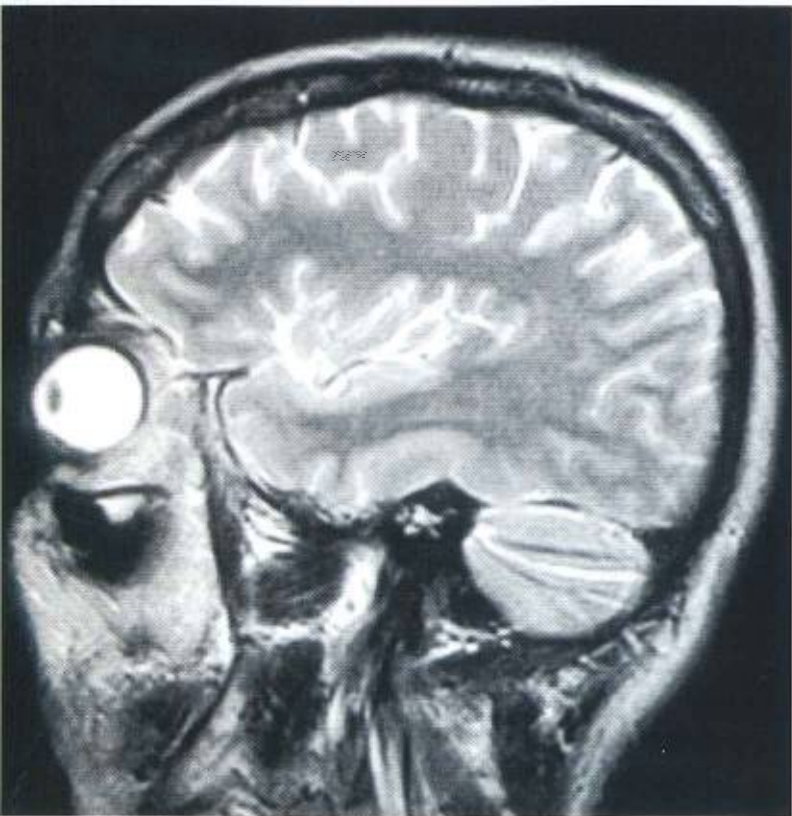

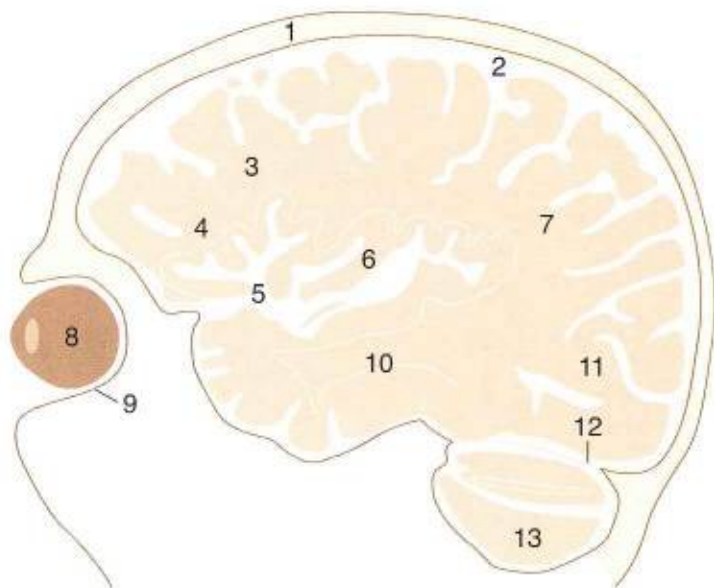

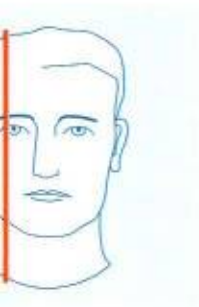

Sagittal MR of brain

- | | |
|---|------------------------------|
| 1 - Skull bone | 5 - Eyeball |
| 2 - Subdural and
subarachnoid spaces | 6 - Lateral (Sylvian) sulcus |
| 3 - Frontal lobe | 7 - Temporal lobe |
| 4 - Parietal lobe | 8 - Occipital lobe |
| | 9 - Cerebellum |

